



Examination By Physician

Name: RAM KRISHNA DHIRAJ

AGE:-40/M

Reg.No:20220311282

Doe:26/03/22

Physical Examination:

Height: 168/CM

Weight:90/KG

PULSE: 90/MIN

Temperature: NORMAL

BP:136/94

BMI: 31.09

Chif Complaint: NAD

Past Histiry: NAD

General Examination: NAD

Systemic Examination: NAD

Investigation: NAD

Others: NAD

Advice: WEIGHT LOSS

Dr ABHISHEK SHARMA





Examination by E.N.T

Name : RAM KRISHNA DHIRAJ

Age/Sex: 40/M

Reg No:20220311293

DOE:26/03/2022

Presenting Complaint: NAD

Medical History : NAD

Examination:

Nose: NORMAL

Throat: NORMAL

Others: NORMAL

Impression: NAD

Advice: NAD

DR DHAVAL SHAH





Examination By Ophthalmologist

Name: RAM KRISHNA DHIRAJ

Age/Sex: 40/M

Reg No: 20220311293

DOE: 26/03/22

Present Complaints: NILL

Medical History: NILL

Examination Of Eye:	<u>Right</u>	<u>LEFT</u>
External Examination :	WNL	WNL
Applanation :	WNL	WNL
Fundus:		
Without Glass	Distant Vision: 6/6	6/6
	Near Vision: N6	N/6
With Glass	Distant Vision:	
	Near Vision: WNL	WNL
Colour Vision (With Ishihara Chart):	WNL	


Impression :NILL

Advice: NILL

DR CHETAN CHAUHAN





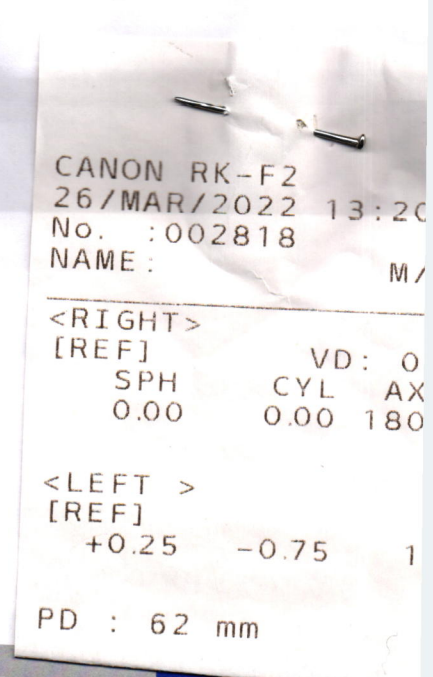

Patient Name :	RAM KRISHNA DHIRAJ	Sample No. :	20220320448 
Patient ID :	20220311293	Visit No. :	OPD20220324326
Age/Sex :	40y/Male	Call. Date :	26-Mar-2022 12:00
Consultant :	DR ABHISHEK G SHARMA	S. Coll. Date :	26-Mar-2022 12:25
Ward :	-	Report Date :	26-Mar-2022 14:43

CBC, ESR

Investigation	Result	Normal Value
Hemoglobin :	13.7 gm/dl	13.5 to 18.0 gm/dl
P.C.V. :	41.9 % [L]	42.0 to 52.0 %
M.C.V. :	86.4 fL	78 to 100 fL
M.C.H. :	28.2 pg	27 to 31 pg
M.C.H.C. :	32.7 g/dl	32 to 36 g/dl
RDW :	12.9 %	11.5 to 14.0 %
RBC Count :	4.85 X 10 ⁶ / cumm	4.7 to 6.0 X 10 ⁶ / cumm
Polymorphs :	72 % [H]	38 to 70 %
Lymphocytes :	24 %	15 to 48 %
Eosinophils :	02 %	0 to 6 %
Monocytes :	02 % [L]	3 to 11 %
Basophils :	00 %	0.0 to 1.0 %
Total :	100	< 100 > 100
WBC Count :	6600 /cmm	4000 to 10000 /cmm
Platelets Count :	139000 /cmm	1,50,000 to 4,50,000 /cmm
ESR - After One Hour :	35 mm/hr [H]	1 to 13 mm/hr
P/S :		


DR.KHUSHBU SHAH
M.D(PATHO)
G-28946



Patient Name :	RAM KRISHNA DHIRAJ	Sample No. :	20220320448 
Patient ID :	20220311293	Visit No. :	OPD20220324326
Age/Sex :	40y/Male	Call. Date :	26-Mar-2022 12:00
Consultant :	DR ABHISHEK G SHARMA	S. Coll. Date :	26-Mar-2022 12:25
Ward :	-	Report Date :	26-Mar-2022 14:43

Blood Group


Investigation	Result	Normal Value
BLOOD GROUP :		
ABO	B	
Rh	Positive	

LFT (Liver Function Test)

Investigation	Result	Normal Value
Total Bilirubin :	0.7 mg/dl	0.2 to 1.0 mg/dl
Direct Bilirubin :	0.3 mg/dl	0.0 to 0.2 mg/dl
Indirect Bilirubin :	0.4 mg/dl	0.0 to 0.8 mg/dl
AST (SGOT) :	33 U/L	5 to 34 U/L
ALT (SGPT) :	65 U/L [H]	0 to 55 U/L
Total Protein (TP) :	7.4 g/dL	6.4 to 8.3, g/dl
Albumin (ALB) :	4.5 g/dl	3.5 to 5.2 g/dl
Globulin :	2.9 g/dl	2.3 to 3.5 g/dl
A/G Ratio :	1.55	
Alkaline Phosphatase (ALP) :	125 U/L	40 to 150 U/L
GAMMA GT. :	42 U/L [H]	7 to 35 U/L

DR.KHUSHBU SHAH
M.D(PATHO)
G-28946



Patient Name :	RAM KRISHNA DHIRAJ	Sample No. :	20220320448 
Patient ID :	20220311293	Visit No. :	OPD20220324326
Age/Sex :	40y/Male	Call. Date :	26-Mar-2022 12:00
Consultant :	DR ABHISHEK G SHARMA	S. Coll. Date :	26-Mar-2022 12:25
Ward :	-	Report Date :	26-Mar-2022 14:43


HBA1C

Investigation	Result	Normal Value
Glycosylated Hb :	5.5 %	Near Normal Glycemia : 6 to 7 Excellent Control : 7 to 8 Good Control : 8 to 9 Fair Control : 9 to 10 Poor Control : > 10
Average Plasma Glucose of Last 3 Months :	111.15	



DR.KHUSHBU SHAH
M.D(PATHO)
G-28946



Patient Name :	RAM KRISHNA DHIRAJ	Sample No. :	20220320448 
Patient ID :	20220311293	Visit No. :	OPD20220324326
Age/Sex :	40y/Male	Call. Date :	26-Mar-2022 12:00
Consultant :	DR ABHISHEK G SHARMA	S. Coll. Date :	26-Mar-2022 12:25
Ward :	-	Report Date :	26-Mar-2022 14:43

TFT (Thyroid Function Test)

Investigation	Result	Normal Value
TSH :	2.20 uIU/ml	0.25 - 5

RENAL FUNCTION TEST

Investigation	Result	Normal Value
Creatinine :	0.8 mg/dl	0.6 - 1.4 mg/dl
Urea :	12 mg/dl	13 - 45 mg/dl
Uric Acid :	5.9 mg/dl	3.5 - 7.2 mg/dl
Calcium :	10.5 mg/dl	8.5 - 10.5
Phosphorus :	3.9 mg/dl	1.5 - 6.8


DR.KHUSHBU SHAH
M.D(PATHO)
G-28946



TEST REPORT

Name	: RAM KRISHNA DHIRAJ	Acc. ID	: 221006136
Age/Sex	: 40 Years / Male	Birthdate	: Regd. Dt : 26-Mar-2022 02:10 PM
Refd. By	: SAVITA SUPERSPECIALITY HOSPITAL	Status	: Final
Sample	: Serum	PassportNo:	: Coll Dt. TM. : 26-Mar-2022 02:05 PM
Client Details	: SAVITA SUPERSPECIALITY HOSPITAL	Mobile	: Recd. Dt. Tm. : 26-Mar-2022 02:10 PM
			: Report Dt. Tm. : 26-Mar-2022 03:06 PM

IMMUNOLOGY

Test Name	Result	Unit	Biological Ref. Interval
-----------	--------	------	--------------------------

T3 (Triiodothyronine) 1.69 ng/mL 0.97 - 1.69
CHEMILUMINESCENT MICROPARTICLE IMMUNOASSAY

- Thyroid function test is imperative to diagnose level of defect in thyroid dysfunction; primary/secondary or tertiary hypo or hyperthyroidism can be categorized leading to medical or surgical management accordingly.
- Mild elevation of TSH may be found in patients with subclinical hypothyroidism or non thyroidal illness.
- Significant elevation in TSH suggests inadequate thyroid hormone replacement if the dose has not been changed for at least six weeks and the patient has been taking medicines regularly.
- Thyroid antibody testing can be useful in subclinical hypothyroidism.

T4 (Thyroxine) 11.60 µg/dL 5.5 - 11.0
CHEMILUMINESCENT MICROPARTICLE IMMUNOASSAY

- Thyroid function test is imperative to diagnose level of defect in thyroid dysfunction; primary/secondary or tertiary hypo or hyperthyroidism can be categorized leading to medical or surgical management accordingly.
- Mild elevation of TSH may be found in patients with subclinical hypothyroidism or non thyroidal illness.
- Significant elevation in TSH suggests inadequate thyroid hormone replacement if the dose has not been changed for at least six weeks and the patient has been taking medicines regularly.
- Thyroid antibody testing can be useful in subclinical hypothyroidism.

----- End Of Report -----


This is an Electronically Authenticated Report.

Kinjal
Dr. Kinjal Patel
M. D. PATHOLOGY
GMC No. G-33123

Verified By
Auto

Dr. VIRAL A. PATEL
M. D. PATHOLOGY
GMC No. G-22658



Patient Name :	RAM KRISHNA DHIRAJ	Sample No. :	20220320448 
Patient ID :	20220311293	Visit No. :	OPD20220324326
Age/Sex :	40y/Male	Call. Date :	26-Mar-2022 12:00
Consultant :	DR ABHISHEK G SHARMA	S. Coll. Date :	26-Mar-2022 12:25
Ward :	-	Report Date :	26-Mar-2022 14:43

Lipid Profile

Investigation	Result	Normal Value
Cholesterol (Chol) :	160 mg/dl	Low risk : < 200 Moderate risk : 200 - 239 High risk : > or = 240
Triglyceride :	116 mg/dl	Normal : < 150.0 Borderline high : 150 - 199 High : 200 - 499 Very High : > or = 500
HDL Cholesterol :	57 mg/dl	Negative risk : >or = 60 High risk : < 40
LDL :	79.8 mg/dl [L]	131.0 to 159.0(N) < 130.0(L) > 159.0(H)
VLDL :	23.2 mg/dl	Up to 0 to 34 mg/dl
LDL/HDL Ratio :	1.4	Low risk : 0.5 to 3.0 Moderate risk : 3.0 to 6.0 Elevted level high > 6.0
Total Chol / HDL Ratio :	2.81	Low Risk : 3.3 to 4.4 Average Risk : 4.4 to 7.1 Moderate Risk : 7.1 to 11.0 High Risk : > 11.0
Total Lipids :	633 mg/dl	400 to 700 mg/dl


DR.KHUSHBU SHAH
M.D(PATHO)
G-28946

Rate 92

PR 160

QRSD 80

QT 348

QTc 431

--AXIS--

P 51

QRS 77

T 25

12 Lead; Standard Placement



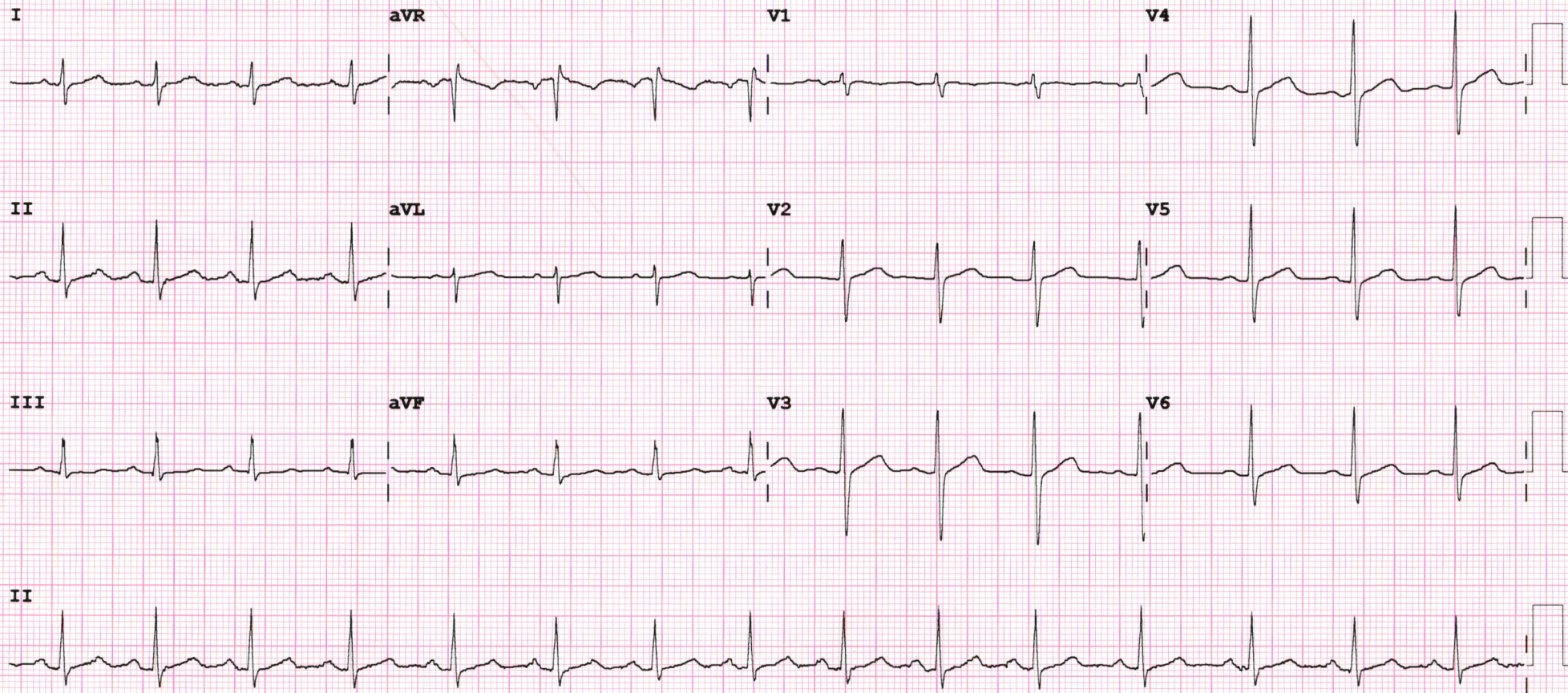

Device:

Speed: 25 mm/sec

Limb: 10 mm/mV

Chest: 10.0 mm/mV

F 50~ 0.50-150 Hz W

PH09

P?



26/03/2022

RAMKRISHNA DHIRAJ

40 YEARS/MALE

ULTRASONOGRAPHY OF ABDOMEN AND PELVIS

Liver shows normal size and bright echogenicity. No mass lesion detected.
PV, CBD and intrahepatic biliary radicals shows no dilatation.

The gall bladder is distended and show normal gall bladder wall thickness. There is no evidence of gallstones.

Pancreas appears normal in size and echotexture. No focal lesion.
Spleen appears normal in size and echo texture. SNo focal lesion.

Both kidneys show normal size, position and cortical echogenicity.
Corticomedullary differentiation is preserved on right side.
No calculus or hydronephrosis on either side.

The urinary bladder is distended and appears normal.
Prostate appears normal in size. No focal lesion.
No evidence of Lymphadenopathy or ascites seen.
No e/o dilated bowel loops seen.

CONCLUSION:

FATTY LIVER GRADE-I.


DR SARJAN VASAVA,DMRD



26/03/2022

RAMKRISHNA DHIRAJ

40 YEARS/MALE

CHEST X RAY PA VIEW

Both the lung fields appear normal.

Both costophrenic angles appear clear.

Cardiac silhouette appear normal.

Both hila appears normal.

Mediastinum and aorta appear normal.

Bony thorax appears normal.

No evidence of free gas seen under dome of diaphragm.

COMMENTS:

- **NORMAL BOTH LUNG FIELDS.**
- **NORMAL CARDIAC SIZE.**

Dr. Sarjan Vasava
DMRD