## **SUBURBAN DIAGNOSTICS - VASHI**



Patient Name:APURVA RAGHOJIWARPatient ID:2121127985

Date and Time: 30th Jul 21 10:05 AM

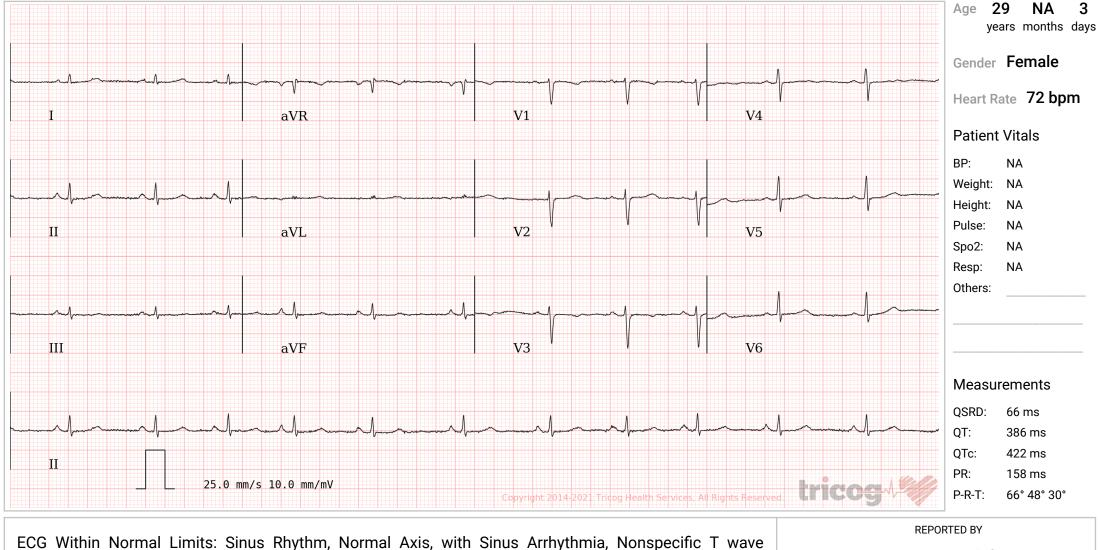

changes seen in leads V3 & V4. Kindly correlate clinically. Otherwise. Please correlate clinically.

Dr.Anand N Motwani M.D (General Medicine) Reg No 39329 M.M.C

Disclaimer: 1) Analysis in this report is based on ECG alone and should be used as an adjunct to clinical history, symptoms, and results of other invasive and non-invasive tests and must be interpreted by a qualified physician. 2) Patient vitals are as entered by the clinician and not derived from the ECG.