



HEALTH CHECKUP REPORT

Patient Name: NARSHINHBHAI MAKWANA
Age/Gender: 54/M
Reg. No: 390573
Package: MEDIWHEEL

DATE: 26/11/2022

COMPLAINTS (IF ANY):

- Asymptomatic

HISTORY OF HEALTH STATUS:

- DM

PRESENT MEDICATIONS:

- Attached rx

HYPERSENSITIVITY TO ANY DRUG: No

PERSONAL HISTORY:

- Bowel : Regular
 - Micturition : Normal
 - Sleep : Adequate
 - Appetite : Adequate

Diet : Veg
 Habits : No
 Physical Activity/Exercise: Activity

HISTORY OF ILLNESS (WITH PAST MEDICATIONS): No

FAMILY HISTORY: No

VITAL SIGNS:

- Height : 166 cms
 - Weight : 71.9 Kgs

Pulse : 78/min.
 B.P: 170/102mmHg





PHYSICIAN CONSULTATION:

1) Clinical Impression

- Essential ht
- Type 2 DM
- Subclinical hyperthyroidism

2) Recommendations

- 1 hr walk daily
- Salt restriction diet
- Free t3 , free t4 , anti TPO ab , anti thyroglobin ab
- FBS , PP2BS
- Healthy life style

(Dr. rashmi chovatia)

OPHTHALMO CONSULTATION:

Best corrected visual acuity

RE

6/6

LE

6/6

(Dr. Jignesh Shah)

DENTAL CONSULTATION:

Adv:

- Cleaning

(Dr. Parvin Chandarana)

Please take regular medicine as prescribed by the Doctor. (If given)





Patient ID 321891
Patient Name Mr. NARSINHBHAI K MAKWANA
Gender/Age Male/54
Ref Doctor

Dt: 26/11/2022

Rx

	Drug Name	Generic Name		Morning	Afternoon	Evening	Night	Duration
Tab.	OLMIZEST	-	(40 mg)	1	0	0	0	3 Month(s)
Tab.	SITAVEL-M before break fast and before dinner	SITAVEL-M	(50+500 mg)	1	0	0	1	2 Month(s)

Dr. HARDIK R SHAH



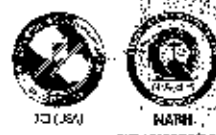

Reg. No : CIMS/A/2022/390573	Visit No : HC/261122/2 [HCV]
Patient Name : MR. NARSINHBHAI K MAKWANA	Age(Y-M-D)/Sex : 54 Y 5 M 25 D. / Male
Referring Doctor : Dr. CIMS DOCTOR	Doctor
Ward/Room :	Bed

ORD/261122/324 Lab No : 2022174533 LSN : 937157 (Whole Blood) Sample Quality : Normal
 Collection Time : 26/11/2022 8:18:39 Arrival : 26/11/2022 9:05:40 Validation Time : 26/11/2022 11:18:30AM

	Result	Unit	Reference Range
CBC With ESR			
TOTAL COUNT			
Hemoglobin <i>(SLS Hemoglobin Detection method)</i>	17.2	g/dl	13.5 - 18.0 g/dl
Total RBC Count <i>(Hydro Dynamic Focusing Method)</i>	6.05	mill/Cmm	4.7 - 6.0 mill/Cmm
HCT <i>(Hydro Dynamic Focusing Method)</i>	48.8	%	42 - 52 %
Total WBC Count <i>(Flow Cytometry)</i>	6100	/Cmm	4000 - 10500 /Cmm
Platelet Count <i>(Hydro Dynamic Focusing Method)</i>	188000	/Cmm	150000 - 450000 /Cmm
DIFFERENTIAL COUNT (by Flow Cytometry)			
Polymorphs	59	%	40 - 70 %
Lymphocytes	30	%	22 - 45 %
Eosinophils	02	%	01 - 04 %
Monocytes	09	%	01 - 06 %
Basophils	00	%	00 - 01 %
Immature Granulocytes	00	%	0 - 2 %
Smear Study	RBCs shows Erythrocytosis(+). Platelets are adequate in number. Malarial Parasites are not seen. No Premature cells are seen.		
BLOOD INDICES (by Calculated Method)			
M.C.V	80.3	fl	78 - 100 fl
M.C.H	28.4	pg	27 - 31 pg
M.C.H.C	35.4	gm/dl	32 - 35 gm/dl
RDW-CV	12.1	%	11.5 - 14.0 %
ESR (Red Cell Aggregation)			
After One Hour	06	mm	0 - 12 mm
Blood Group Rh			
ABO	"A"		

Dr. Manisha Shah
MD (Path & Bact)
Consultant Pathologist
Reg. No. : G-15496

Dr. Jitendra Nayak
MD (Path)
Consultant Pathologist
Reg. No. : G-14786


Dr. Sareya Patel
MD (Path)
Consultant Pathologist





**Marengo CIMS
Hospital**

CIMS Online

Reg. No : CIMS/A/2022/390573	Visit No : HC/261122/2 [HCV]
Patient Name : MR. NARSINHBHAI K MAKWANA	Age(Y-M-D)/Sex : 54 Y 5 M 25 D. / Male
Referring Doctor : Dr. CIMS DOCTOR	Doctor
Ward/Room :	Bed

ORD/261122/324 Lab No : 2022174533 LSN : 937167 (Whole Blood) Sample Quality : Normal
 Collection Time : 26/11/2022 8:18:39 Arrival : 26/11/2022 9:05:40 Validation Time : 26/11/2022 11:18:30AM

Rh POSITIVE

HbA1c (Glycosylated Haemoglobin)

TEST

HbA1c (Glyoco Hb)
(Immuno Turbidimetric)

8.63

%
 4.8-5.9% Normal
 5.8-7.0% Good diabetic control
 7.0-10.0% Fair diabetic control
 >10.0% Poor diabetic control

Mean Plasma Glucose

230

mg/dL

80 - 140 mg/dL

*** END OF REPORT ***

Lab Pathology Report

Dr. Manisha Shah
MD (Path & Bact)
Consultant Pathologist
Reg. No. : G-15496

Dr. Jitendra Nayak
MD (Path)
Consultant Pathologist
Reg. No. : G-14786


Dr. Shreya Patel
MD(Path)
Consultant Pathologist



CIMS Hospital Private Limited

Plot No 67/1, Opp. Panchamrut Sunglows. Near Shukan Mall, Off Science City Road, Sola, Ahmedabad - 380060, Gujarat

☎ 1800 309 9999 CIN No. U8510GJ2001PTC039962

Print By : ankita.raiput

Date & Time : 26/11/2022 11:44:44 Page No : 2



Reg. No : CIMS/A/2022/390573	VisitNo : HC/261122/2 [HCV]
Patient Name : MR. NARSINHBHAI K MAKWANA	Age(Y-M-D)/Sex : 54 Y 5 M 25 D. / Male
Referring Doctor : Dr. CIMS DOCTOR	Doctor : .
Ward/Room :	Bed :

ORD/261122/324 Lab No : 2022174534 LSN : 937167 (SERUM) Sample Quality : Normal
 Collection Time : 26/11/2022 8:18:39 Arrival : 26/11/2022 9:05:40 Validation Time: 26/11/2022 11:22:35AM

Liver Function Test

	<u>Result</u>	<u>Unit</u>	<u>Reference Range</u>
Alkaline Phosphatase <i>(BNPP, AMP Buffer Method, Colorimetric)</i>	116	U/L	40 - 125 U/L
Billirubin			
Total Billirubin <i>(Diazospectral Iazotum Iron with Blank)</i>	0.79	mg/dL	0.0 - 1.0 mg/dL
Direct Billirubin <i>(Diazo, Evelyn Malloy) with Blank)</i>	0.38	mg/dL	0.0 - 0.2 mg/dL
Indirect Billirubin <i>(Calculated from Total and Direct Billirubin)</i>	0.41	mg/dL	0.0 - 0.8 mg/dL
SGPT (ALT) <i>(IFCC without pyridoxal phosphate)</i>	36.8	U/L	0 - 41 U/L
SGOT (AST) <i>(IFCC without pyridoxal 5 phosphate)</i>	30.9	U/L	0- 40 U/L
Total Protein			
Total Proteins <i>(Biuret Method)</i>	7.55	gm/dl	6.4 - 8.3 gm/dl
Albumin <i>(Bromocresol Green Colorimetric)</i>	4.7	gm/dl	3.97 - 4.95 gm/dl
Globulin	2.85	gm/dl	2.2 - 3.5 gm/dl
A/G Ratio	1.65		0.9 - 2.1

MARENGO CIMS HOSPITAL

Dr. Shreya Patel
MD(Path)
Consultant Pathologist

Dr. Manisha Shah
MD (Path & Bact)
Consultant Pathologist
Reg. No. : G-15496

Dr. Jitendra Nayak
MD (Path)
Consultant Pathologist
Reg. No. : G-14786





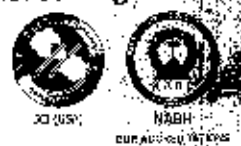

**Marengo CIMS
Hospital**

CIMS/REG

Reg. No : CIMS/A/2022/390573	Visit No : HC/261122/2 [HCV]
Patient Name : MR. NARSINHBHAI K MAKWANA	Age(Y-M-D)/Sex : 54 Y 5 M 25 D. / Male
Referring Doctor : Dr. CIMS DOCTOR	Doctor :
Ward/Room :	Bed :
ORD/261122/324 Lab No : 2022174534 LSN : 937167 (SERUM) Sample Quality : Normal	Collection Time : 26/11/2022 8:18:39 Arrival : 26/11/2022 9:05:40 Validation Time : 26/11/2022 11:22:35AM

FROM PANCHAMRUT BUNGLOWS

	Result	Unit	Reference Range
Creatinine (Buffered Jaffe Reaction Kinetic Compensated)	0.93	mg/dL	0.7 - 1.2 mg/dL
Estimated GFR	91.19	mL/min/1.73m2	67 - 109 mL/min/1.73m2
Fasting Glucose (Hexokinase)	167.5	mg/dL	70 - 100 mg/dL
PSA (ECLIA)	0.73	ng/ml	0 - 4 ng/ml
Thyroid Function Test			
TOTAL T3 (T3) * (Electrochemiluminescence Assay)	0.88	ng/ml	0.846 - 2.02 ng/ml
TOTAL T4 (T4) * (Electrochemiluminescence Assay)	5.18	µgm/dl	5.13 - 14.06 µgm/dl
TSH (Electrochemiluminescence Assay)	6.59	µIU/ml	0.27 - 4.20 µIU/ml
Advice : FT3,FT4			
Uric Acid (Uricase Colorimetric Enzymatic)	6.32	mg/dL	3.4 - 7.0 mg/dL

*** END OF REPORT ***

Dr. Manisha Shah
MD (Path & Bact)
Consultant Pathologist
Reg. No. : G-15496

Dr. Jitendra Nayak
MD (Path)
Consultant Pathologist
Reg. No. : G-14786


Dr. Shreya Patel
MD(Path)
Consultant Pathologist


Reg. No : CIMS/A/2022/390573	Visit No : HC/26/122/2 [HCV]
Patient Name : MR. NARSINHBHAI K MAKWANA	Age(Y-M-D)/Sex : 54 Y 5 M 25 D, / Male
Referring Doctor : Dr. CIMS DOCTOR	Doctor :
Ward/Room :	Bed :

ORD/261122/324 Lab No: 2022174534 LSN :937167 (SERUM) Sample Quality : Normal
 Collection : 26/11/2022 8:18:39AM Arrival: 26/11/2022 9:08:44 Validation Time 26/11/2022 11:01:39

<u>Lipid Profile (With Direct LDL)</u>	<u>Result</u>	<u>Unit</u>	<u>Reference Range</u>
Type of Sample	: Fasting		
Cholesterol <i>(Enzymatic/Colorimetric, Cholesterol Oxidase, Esterase, Peroxidase Gen.2)</i>	: 217.7	mg/dL	Less than 160 mg/dl Excellent Less than 200 mg/dl Desirable 200-239 mg/dl Borderline High 240 mg/dl & over High
Triglyceride <i>(Enzymatic Colorimetric without Glycerol Blank without Serum Blank)</i>	: 104.8	mg/dL	Less than 150 mg/dl Normal 150 - 199 mg/dl Borderline High 200-499 mg/dl High 500 mg/dl or greater Very High
HDL Cholesterol <i>(Direct Measured Homogenous Technique Modified Enzymatic Colorimetric Gen. 3)</i>	: 41	mg/dL	Less than 40 mg/dl Low 60 mg/dl or above Excellent
LDL Cholesterol (DIRECT) <i>(Homogenous Enzymatic colorimetric Assay)</i>	: 171.3	mg/dL	Less than 80 mg/dl Excellent Less than 100 mg/dl Optimal 100 - 129 mg/dl Near or above optimal 130 - 159 mg/dl Borderline High 160 - 189 mg/dl High 190 mg/dl & above Very High
VLDL Cholesterol <i>(Calculated)</i>	: 20.96	mg/dL	15 - 30 mg%
Cholesterol/HDL Ratio <i>(Calculated)</i>	: 5.31		Normal upto 4.5
LDL/HDL Ratio <i>(Calculated)</i>	: 4.18		Less than 3.5

Remarks :



Dr. Shreyas Patel
MD(Path)
Consultant Pathologist

Dr. Manisha Shañ
MD (Path & Bact)
Consultant Pathologist
Reg. No. : G-15496

Dr. Jitendra Nayak
MD (Path)
Consultant Pathologist
Reg. No. : G-14785





**Marengo CIMS
Hospital**

Reg. No : CIMS/A/2022/390573	Visit No : HC/261122/2 [HCV]
Patient Name : MR. NARSINHBHAI K MAKWANA	Age(Y-M-D)/Sex : 54 Y 5 M 25 D. / Male
Referring Doctor : Dr. CIMS DOCTOR	Doctor :
Ward/Room :	Bed :

ORD/261122/324 Lab No : 2022174535 LSN : 937167 (SERUM) Sample Quality : Normal
 Collection Time : 26/11/2022 8:18:39 Arrival : 26/11/2022 9:05:40 Validation Time : 26/11/2022 11:28:05AM

	<u>Result</u>	<u>Unit</u>	<u>Reference Range</u>
BUN * (Ureae with UV)	6.5	mg/dL	6 - 20 mg/dL

*** END OF REPORT ***

FOR TECHNOLOGY REPORT

Dr. Manisha Shah
MD (Path & Bact)
Consultant Pathologist
Reg. No. : G-15496

Dr. Jitendra Nayak
MD (Path)
Consultant Pathologist
Reg. No. : G-14786


Dr. Shreya Patel
MD (Path)
Consultant Pathologist





Marengo CIMS Hospital

CIMS S/N

Reg. No : CIMS/A/2022/390573	Visit No : HC/261122/2 (HCV)
Patient Name : MR. NARSINHBHAI K MAKWANA	Age(Y-M-D)/Sex : 54 Y 5 M 25 D. / Male
Referring Doctor : Dr. CIMS DOCTOR	Doctor
Ward/Room	Bed
ORD/261122/324 Lab No : 2022174625 LSN : 937167 (Urine)	Sample Quality : Normal
Collection Time : 26/11/2022 9:51:58	Arrival : 26/11/2022 9:55:57 Validation Time : 26/11/2022 11:09:30 AM

CIMS
 CLINICAL PATHOLOGY
 CHEMISTRY
 MICROBIOLOGY
 RADIOLOGY
 CYTOLOGY
 TRANSFUSION MEDICINE
 SPECIAL INVESTIGATIONS

	Result	Unit	Reference Range
Urine R & M			
PHYSICAL EXAMINATION			
Quantity	20 cc		
Colour	Pale Yellow		
Transparency	Clear		
Reaction (QDS-10 Strip)	6.0		
Sp. Gravity (QDS-10 Strip)	1.015		1.005 - 1.035
CHEMICAL EXAMINATION			
U. Albumin (QDS-10 Strip/Manual)	Nil		
U. Glucose (QDS-10 Strip/Manual)	Nil		
U. Acetone (QDS-10 Strip/Manual)	Absent		
BS/BP (QDS-10 Strip/Manual)	Absent		
MICROSCOPIC EXAMINATION			
Pus Cell	Occasional	/H.P.F.	/H.P.F.
Red Blood Cell	Nil	/H.P.F.	/H.P.F.
Epithelial Cell	1-2	/H.P.F.	/H.P.F.
Cast	Not Seen		
Crystals	Not Seen		
Amorphous	Absent		
Monilia	Absent		

*** END OF REPORT ***

Dr. Manisha Shah
MD (Path & Bact)
Consultant Pathologist
Reg. No. : G-15496

Dr. Jitendra Nayak
MD (Path)
Consultant Pathologist
Reg. No. : G-14786



Dr. Shreya Patel
MD (Path)
Consultant Pathologist



CIMS Hospital Private Limited

Plot No 67/1, Opp. Panchamrut Bungalows, Near Shukan Mall, Off Science City Road, SoJa, Ahmedabad - 380060, Gujarat.

© 1800 309 9999 CIN No. U8510GJ2001PTC039962

Name : MR. NARSINHBHA
MAKWANA
Reg No : CIMSIA/2022/39057-0
DOB/Sex : 01/06/1968 / Male

ECHO Report

Dt : 26/11/2022

Patient Details

Patient ID : 321891
Name : Mr. NARSINHBHA K MAKWANA
Age : 54 Years
Gender : Male
Blood Group
Referral Doctor

ECHO Identification Detail

Doctor Incharge : Dr. VIPUL KAPOOR

Clinical Status Of Patient

ECHO Code : RP

Finding Description

1. Normal cardiac chambers dimensions.
2. Normal LV systolic function, LVEF: 55-60%.
3. No significant RWMA.
4. Stage I diastolic dysfunction.
6. AV: Tricuspid, other cardiac valves are structurally normal.
7. Mild MR, Trivial TR, Trivial PR, Trivial AR.
8. No PAH, RVSP: 39 mmHg.
9. No clots/vegetation/pericardial effusion.

Dr. VIPUL KAPOOR



ID: 1088
Years

HR 73 bpm
 P 102 ms
 PR 145 ms
 QRS 73 ms
 QT/QTc 373/412 ms
 P/QRST 20/-3/14
 RV5:SV1 0.8730/0.80 mV

Diagnosis: Information

Name : MR. NARSINHBAIK
 MAKWANA
 Reg No : CIMS/A/2022/390575
 DoB /Sex : 01/06/1968 / Male

Report Confirmed by



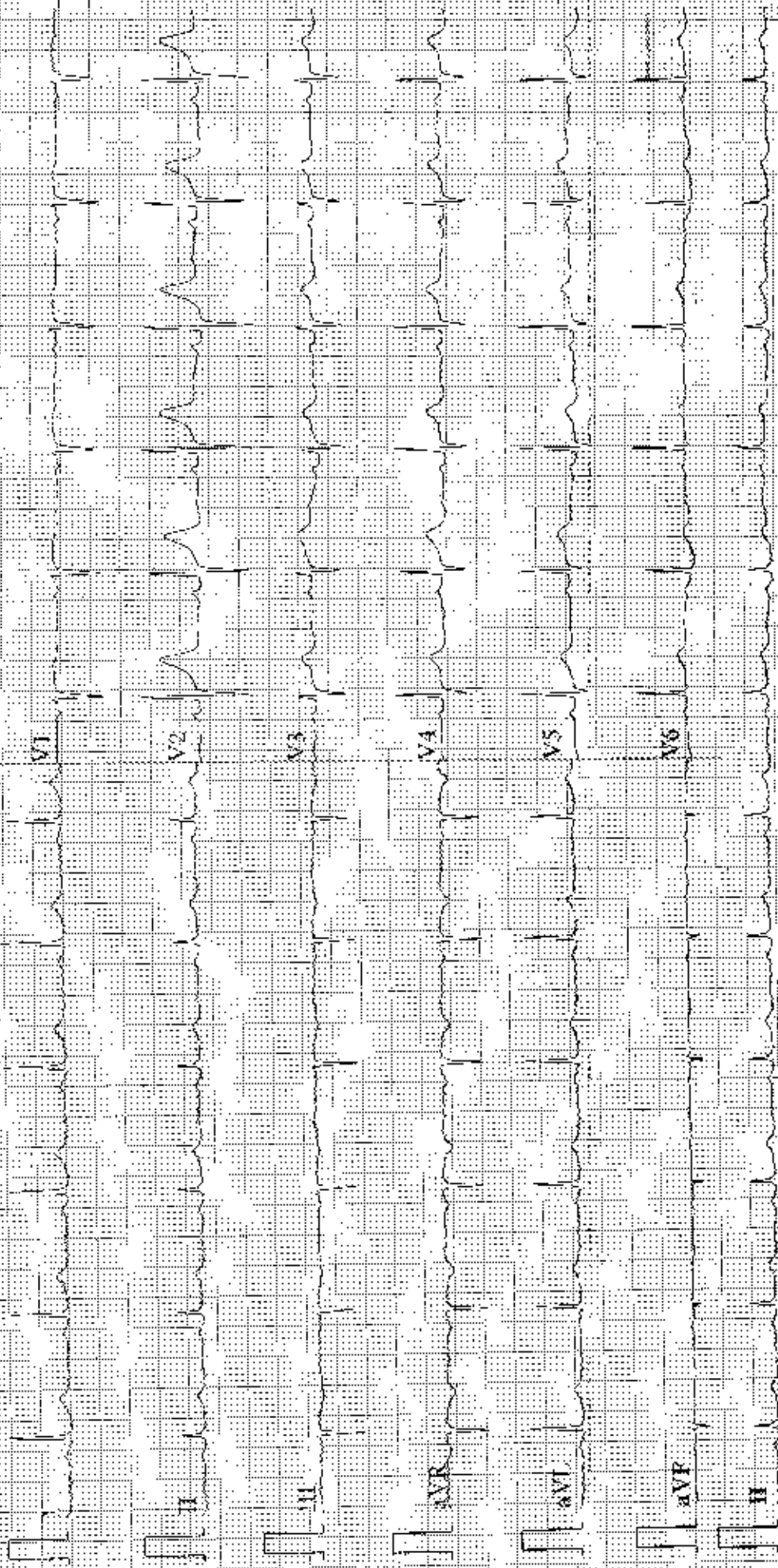

Patient's Name : NARSINHBHAI K MAKWANA	Age, Sex : 54Y/M
Reg. No. (IP/OP): HC-390573	Date : 26/11/2022
Referred By Dr. : CIMS	

USG OF ABDOMEN & PELVIS

LIVER: Liver shows bright echotexture and is normal in size. S/O Fatty liver (Grade-I). Focal fat sparing area noted in liver. Otherwise no evidence of focal SOL or dilatation of IHBR seen. Porta hepatis appear normal.

GALLBLADDER: Gallbladder appeared normal. No calculus or mass lesion seen.

PANCREAS: Visualised pancreas appeared normal in size and echotexture. No focal lesion, mass or pancreatitis.

SPLEEN: Spleen appears normal in size (11.3cm) and echotexture.

PARAAORTIC REGION: Aorta grossly appeared normal. No paraaortic lymphnodes seen.

KIDNEYS: Both kidneys appear normal in size, shape and in position.

Minimal upper pole right renal scarring noted.

Cortex and collecting system of both kidneys appeared normal.

No evidence of calculus or obstructive uropathy on either side.

Right kidney: 97x41mm. Left kidney: 111x50mm.

URINARY BLADDER: Bladder appeared normal. No calculus or mass lesion is seen.

PROSTATE: Prostate appears borderline enlarged.

Size of prostate: 36x33x43mm. Volume: 27cc.

No evidence of free fluid or collection is seen in peritoneal spaces.

Normal small bowel peristalsis noted.

COMMENTS: Appearance suggests

- Fatty liver (Grade-I) with areas of focal fatty sparring.
- Right upper pole renal scarring.
- Borderline prostatic enlargement.

Kindly correlate clinically.

DR KIRTAN SHAH M.D., RADIODIAG. CONS. RADIOLOGIST	DR DEEPA SHAH M.D., D.M.R.E CONS. RADIOLOGIST	DR UMA MEHTA D.M.R.D. F.R.C.R CONS. RADIOLOGIST	DR NIMISH SHARMA D.M.R.D. (D.N.B.) CONS. RADIOLOGIST	DR RAVINA CHAUHAN M.D., RADIODIAG. CONS. RADIOLOGIST	DR YASH PATEL M.D., D.N.B. CONS. RADIOLOGIST	DR SUNALI DESAI MD, DNB, DM, FRCR CONS. RADIOLOGIST NEURORADIOLOGIST
---	---	---	--	--	--	--

Note: This is only a radiological impression and not the final diagnosis. All diagnostic modalities have their own limitations. Therefore radiological modality report should be interpreted in correlation with clinical and pathological findings.

FOR RADIOLOGY REPORTS ONLY





Patient's Name :NARSINHBHAI K MAKWANA	Age, Sex :54Y/M
Reg. No. (IP/OP):HC-390573	Date :26/11/2022
Referred By Dr. :CIMS	

Plain Skiagram of Chest PA Standing View:
(Serial No-7290)

Both lung fields appear clear.

No evidence of pleural effusion or pneumothorax is seen on either side.

Mediastinal shadow appears normal.

Heart size appears normal.
Atheromatous aortic knuckle calcification noted.

Domes of diaphragm appear normal.

Bones under view appears normal.

Kindly correlate clinically.

DR KIRTAN SHAH DR DEEPA SHAH DR UMA MENTA DR NIMISH SHARMA DR RAVINA CHAUHAN DR YASH PATEL DR SUNALI DESAI
M.D. RADIOLOG. M.D., D.M.R.E D.M.R.D. F.R.C.R D.M.R.D. (D.N.B.) M.D. RADIOLOG. M.D., D.N.B. MD, DNB, DM, FRCR
CONS. RADIOLOGIST CONS. RADIOLOGIST CONS. RADIOLOGIST CONS. RADIOLOGIST CONS. RADIOLOGIST CONS. RADIOLOGIST NEURORADIOLOGIST

Note: This is only a radiological impression and not the final diagnosis. All diagnostic modalities have their own limitations. Therefore radiological modality report should be interpreted in correlation with clinical and pathological findings.

FOR RADIOLOGY REPORTS ONLY

