
Name: _____
_____ yrs _____ cm _____ Kg BP _____

Jaykar Gokant. 
33 M.

ECG
Heart Rate : 71 bpm



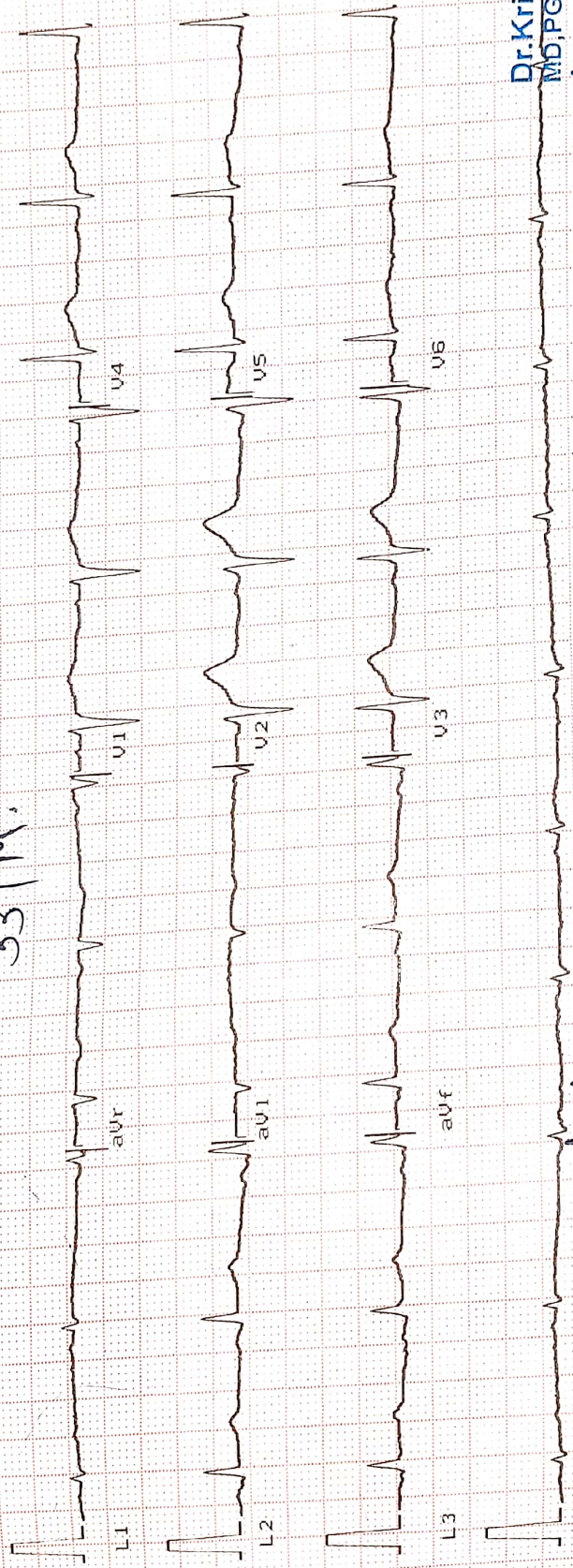

INTERVAL (ms)
PR: 135 QRS: 50
QT: 355 QTc: 392
ST: 202

AXIS (deg)
P : 71 QRS: 73
T : 80



Dr. Krish P. Vaidya
MD PGDSC
Associate Consultant-Cardiology
Reg.No.G-50510

13/11/2024

L1 Ver: 10mm/mV Time: _____
Date: _____



SHREEJI Multispeciality Hospital

Inspiring better health...

SHREEJI OCCUPATIONAL CENTRE SHREEJI PATHOLOGY LABORATORY

112F, Tower-A, Senate Square, Opp. Gangotri Apartment, Vuda Char rasta, Gotri, Vadodara-390021.
M. : 9157022510, Email : shreejihospital19@yahoo.com, smh31082015@gmail.com

NAME	Jaykaur Gokani.	DATE	13/11/21.
		SR. NO.	
		SEX.	M.
		AGE	33
		HEIGHT	69.95 171 CM
		WEIGHT	77 69.95 kg

HISTORY

Present History : *no*
 Past Hlness History : *no* Diabetes/Hypertension/Tuberculosis/Asthma/Epilepsy *no*
 Past Occupational History : *no*
 Family History : *no*
 Personal History : *no*
 Addiction : *no* Tobacco/Gutkha/Smoking/Alcohol *no*

GENERAL EXAMINATION

T.P.R. : *no* 74/26 B.P. : 122/82 mm Hg
 Pallor/Icterus/Cyanosis/Varicosity/Lymph Nodes/Thyroid/Oedema/NVE/Other : *normal*

SYSTEMIC EXAMINATION

R.S. : *no*
 C.V.S : *no*
 C.N.S : *no*
 A.S. : *no*
 Musculo-skelet System : *no*

E.N.T. Ex. <i>no</i>	ACUITY OF VISION		RT EYE		LT EYE	
	Without Glass	DISTANT	6/ -	6/ -	6/ -	6/ -
		Near	6/ -	6/ -	6/ -	6/ -
	With Glass	DISTANT	6/ 6	6/ 6	6/ 6	6/ 6
Near		6/ 6	6/ 6	6/ 6	6/ 6	
Dental Ex. <i>no</i>	COLOUR BLINDNESS <i>no</i>					
Skin Ex. <i>no</i>						
Psychic Ex. <i>no</i>						

REMARK *no*

ADVICE *nil*


The Worker is FIT/UNFIT for the assigned job.



Dr. Krish P. Vaidya
 MD, PGDCC
 Associate Consultant-Cardiology
 Reg. No. G-50510


DR. KRISH VAIDYA

MD G-50510, CIH


 **Government of Gujarat**
Certificate of Registration **(GJ) (NT)**

Reg. No. **GJ06JG9672** Date of Reg. **15.05.2015** Reg. Validity **14.05.2030**

Chassis No. **ME4JF504BFT101473**
 Engine No. **JF50ET2102448**
 Owner Name **CHANDAN**
 Owner Sr. No. **01**
 Ownership Tr. Date

Vehicle Class **SCOOTER**

 Fuel Used **PETROL**


Son/Daughter/Wife of **KISHORKUMAR GOKANI**
 Address **401 KUNJ 1 BH SURYA NAGAR GROUND, WAGHODIA
 ROA VADODARA 390019**


 **બંક ઝીલ બરોડા**
Bank of Baroda

જાણકાર **જયકર કિશોરકુમાર ગોકાની**
 Name **JAYKAR KISHORKUMAR GOKANI**

સંકલન ક્રમ નં. **113609**
 E.C. No. **113609**


સચિવ
 Branch Manager


જયકર
 યુનિટ ઓફિસર
 Department of Health









J K V LABORATORY

FF-5, Pancham Elite, Khodiyar Nagar, New V.I.P. Road, Vadodara-390 022.
8320343731 / 9601969303M jkvlaboratory2021@gmail.com



Patient's Name : JAYKAR GOKANI
Referred by : I Cure Heart & Diet Clinic
Date : 13/11/2021 18:29

Ref. No. : 5254
Age : 33 Years
Sex : Male

HBA1C [Glycosylated Haemoglobin]

Test Name	Result	Units	Biological Reference Interval
Glycosylated Haemoglobin : (HBA1C)	5.0	%	Excellent control: 4.2-6.2 Good Control : 6.3-7.2 Fair Control : 7.3-8.2 Poor Control : >8.3

Estimated Average glucose : 96.8 mg/dl

Comment : *As per the new 2009 update of American Diabetes Association regarding HbA1C & Mean Blood Glucose relationship.

NOTE: This test is used to monitor diabetic patients compliance with the therapeutic regimen and long term blood glucose control. It's level is proportional to both the average blood glucose concentration and the life span of the red blood cells (RBC) in circulation. HbA1c values are free of day to day glucose fluctuations and are unaffected by exercise or recent food intake.

DR K K PATEL

MD

CONSULTANT PATHOLOGIST





J K V LABORATORY

FF-5, Pancham Elite, Khodiyar Nagar, New V.I.P. Road, Vadodara-390 022.
8320343731 / 9601969303M jkvlaboratory2021@gmail.com



Patient's Name : JAYKAR GOKANI
Referred by : I Cure Heart & Diet Clinic
Date : 13/11/2021 18:29

Ref. No. : 5254
Age : 33 Years
Sex : Male

RENAL FUNCTION TEST

Test Name	Result	Units	Biological Reference Interval
Blood Urea :	23.5	mg/dl	[12.6 to 42.6]
Blood Urea Nitrogen :	12.1	mg/dl	[8 to 23]
Serum Creatinine :	0.69	mg/dl	[Male : 0.6 to 1.1] [Female : 0.5 to 0.9]

DR K K PATEL

MD

CONSULTANT PATHOLOGIST





J K V LABORATORY



FF-5, Pancham Elite, Khodiyar Nagar, New V.I.P. Road, Vadodara-390 022.
8320343731 / 9601969303 M jkvlaboratory2021@gmail.com

Patient's Name : JAYKAR GOKANI
Referred by : I Cure Heart & Diet Clinic
Date : 13/11/2021 18:29

Ref. No. : 5254
Age : 33 Years
Sex : Male

BIOCHEMICAL TESTS

Test Name	Result	Units	Biological Reference Interval
Uric Acid :	6.59	mg/dl	3.4 - 7.0

DR K K PATEL
MD
CONSULTANT PATHOLOGIST





J K V LABORATORY

FF-5, Pancham Elite, Khodiyar Nagar, New V.I.P. Road, Vadodara-390 022.
8320343731 / 9601969303M jkvlaboratory2021@gmail.com



Patient's Name : **JAYKAR GOKANI**
Referred by : I Cure Heart & Diet Clinic
Date : 13/11/2021 18:29

Ref. No. : 5254
Age : 33 Years
Sex : Male

LIVER FUNCTION TEST

Test Name	Result	Units	Biological Reference Interval
S.G.P.T. (ALT) :	23.6	U/L	30- 65
S.G.O.T. (AST) :	22.2	IU/L	[Female: 0 - 31] [Male: 0 - 35]
S. Alkaline Phosphatase :	89	IU/L	[upto 15 yrs Female 50-162] [>20 yrs Female 42 - 141] [>20 yrs Male 53 - 119]
S. Bilirubin (Total) :	0.83	mg/dl	[0.1 to 1.2]
S. Bilirubin (Direct) :	0.24	mg/dl	[0.0 to 0.3]
S. Bilirubin (Indirect) :	0.59	mg/dl	[0.0 to 0.9]
S. Proteins: (Total) :	7.93	gm/dl	[6.6 to 8.8]
S. Albumin :	3.86	gm/dl	[3.5 to 5.2]
S. Globulin :	4.07	gm/dl	[2.5 to 3.0]
A/G Ratio :	0.9		
G.G.T. : (Gamma-Glutamyl Transferase)	56.2	IU/L	[8 to 78]

DR K K PATEL

MD

CONSULTANT PATHOLOGIST





J K V LABORATORY



FF-5, Pancham Elite, Khodiyar Nagar, New V.I.P. Road, Vadodara-390 022.
8320343731 / 9601969303M jkvlaboratory2021@gmail.com

Patient's Name : JAYKAR GOKANI
Referred by : I Cure Heart & Diet Clinic
Date : 13/11/2021 18:29

Ref. No. : 5254
Age : 33 Years
Sex : Male

LIPID PROFILE

Test Name	Result	Units	Biological Reference Interval
Cholesterol :	122.2	mg/dl	Desirable level/low risk : < 200 Borderline level/moderate risk : 200-250 Elevated level/ high risk : > 250
Triglyceride :	103.5	mg/dl	Normal : <150 Borderline high : 150-200 High : > 200
HDL Cholesterol :	60.1	mg/dl	Desirable level/low risk : >60 Borderline level/moderate risk : 35-60 Elevated level/ high risk : <35
LDL Cholesterol :	41.4	mg/dl	Desirable level/low risk : <130 Borderline level/moderate risk : 130-159 Elevated level/ high risk : >159
VLDL :	20.7	mg/dl	Upto 34
Chol./HDL Ratio :	2		
LDL/HDL Ratio :	0.7		Desirable level/low risk : 0.5-3.0 Borderline level/moderate risk : 3.0-6.0 Elevated level/ high risk : >6.0
Total Lipids :	547.9	mg/dl	400 - 1000

DR K K PATEL

MD

CONSULTANT PATHOLOGIST





J K V LABORATORY

FF-5, Pancham Elite, Khodiyar Nagar, New V.I.P. Road, Vadodara-390 022.
8320343731 / 9601969303 jkvlaboratory2021@gmail.com



Patient's Name : JAYKAR GOKANI
Referred by : I Cure Heart & Diet Clinic
Date : 13/11/2021 18:29

Ref. No. : 5254
Age : 33 Years
Sex : Male

HEMOGRAM

Test Name	Result	Units	Biological Reference Interval
Hemoglobin :	14.1	g/dl	[13.0-18.0]
Total RBC Count :	5.12	mill/cmm	[4.7-6.0]
<u>Blood Indices</u>			
P.C.V :	43.5	%	[42-52]
M.C.V. :	84.96	femtolitre	[78-100]
M.C.H. :	27.54	pg	[27-31]
M.C.H.C. :	32.4	g/dl	[32-36]
R.D.W. :	13.1	%	[11.5-14.0]
Total WBC Count :	6540	/cmm	[4000-10000]
Platelet Count :	273000	/cmm	150000-450000
<u>Differential WBC Count</u>			
Polymorphs :	60	%	[60 - 70]
Lymphocytes :	33	%	[20 - 40]
Eosinophils :	03	%	[1 - 4]
Monocytes :	04	%	[2 - 6]
Basophils :	00	%	[0 - 1]
MPV :	10.0		
PDW-CV :	12.6		
PDW-SD :	14.8		
PCT :	0.27		
P-LCR :	27.6		
<u>Erythrocyte Sedimentation Rate</u> [Modified Westergren]			
After 1 hour :	04	mm	[M: 1 - 7 / F: 3 - 12]

DR K K PATEL

MD

CONSULTANT PATHOLOGIST





J K V LABORATORY

FF-5, Pancham Elite, Khodiyar Nagar, New V.I.P. Road, Vadodara-390 022.
8320343731 / 9601969303M jkvlaboratory2021@gmail.com



Patient's Name : JAYKAR GOKANI Ref. No. : 5254
Referred by : I Cure Heart & Diet Clinic Age : 33 Years
Date : 13/11/2021 18:29 Sex : Male

THYROID FUNCTION TEST

Test Name	Result	Units	Biological Reference Interval
Serum T3 :	0.89	ng/ml	[0.60 - 1.81]
Serum T4 :	6.39	µg/dl	[4.50 - 10.90]
Serum TSH : (CHEMILUMINESCENCE)	2.260	µIU/ml	[0.55 - 4.78]

Thyroid stimulating hormone (TSH) is synthesized and secreted by the anterior pituitary in response to a negative feedback mechanism involving concentrations of FT3 (free T3) and FT4 (free T4). Additionally, the hypothalamic tripeptide, thyrotropin-releasing hormone (TRH), directly stimulates TSH production. TSH stimulates thyroid cell production and hypertrophy, also stimulate the thyroid gland to synthesize and secrete T3 and T4. Quantification of TSH is significant to differentiate primary (thyroid) from secondary (pituitary) and tertiary (hypothalamus) hypothyroidism. In primary hypothyroidism, TSH levels are significantly elevated, while in secondary and tertiary hypothyroidism, TSH levels are low.

TSH levels During Pregnancy :

- First Trimester : 0.1 to 2.5 µIU/mL
- Second Trimester : 0.2 to 3.0 µIU/mL
- Third trimester : 0.3 to 3.0 µIU/mL

Referance : Carl A.Burtis,Edward R.Ashwood,David E.Bruns. Tietz Textbook of Clinical Chemistry and Molecular Diagnostics. 5th Eddition. Philadelphia: WB Saunders,2012:2170

DR K K PATEL

MD

CONSULTANT PATHOLOGIST




Heart & General Clinic

2D Echocardiography & Color Doppler Report

iCure Hear care, 402, Epsilon tower, opp Pasha bhai park, Race course, Vadodara

Name :Mr. Jaykar Gokani		Age/ Sex : 33yrs/male	Date: 15/11/2021
MEASUREMENTS		OBSERVED	
AORTIC ROOT	[22-33]	28	
LEFT ATRIUM	[29-40]	30	
LEFT VENTRICLE [ES]	[22-37]	31	
LEFT VENTRICLE [ED]	[39-51]	44	
RIGHT VENTRICLE [ED]	[13-24]	21	
I.V.S THICKNESS	[8 – 10]	10	
L.V.P.WALL THICKNESS [ED]	[8 – 10]	09	
I.V.S / L.V.P.W RATIO		-	
L V EJECTION FRACTION	[50-70]	60%	
FRACTIONAL SHORTENING	[27- 43]	40%	

MOTION:

I.V.S.: Normal

L.V.P.W: Normal

VALVES:

ANTERIOR MITRAL

POSTERIOR MITRAL

LEAFLET : NORMAL

LEAFLET : NORMAL

EF – SLOPE : NORMAL

STRUCTURE : NORMAL

DE EXCN : NORMAL

MOTION : NORMAL

EPSS : NORMAL

SUB VAL FUSION : NORMAL

AORTIC VALVE : NORMAL

TRICUSPID VALVE : NORMAL

PULMONARY VALVE : NORMAL

RVOT : NORMAL

OTHER ABNORMALITIES : NIL

CALCIFICATION: NIL


DOPPLER EVALUATION:

Structure	Flow Velocity	
MV	E - 1.96	A- 1.15
AV	1.2	
TV	1.5	
PV	1.7	
SHUNT	NIL	



Dr. Krish P. Vaidya
MD, PGCC
Associate Consultant-Cardiolo
Reg.No.G-50510

Dr. Krish Vaidya
MD. G-50510

 icure™
Heart & General Clinic

CONCLUSION:

Normal LV systolic function. [LV EF – 60%]
No RWMA
Normal Cardiac Chambers
NO LVDD
No MR, No MS
No AR, No AS
Normal values & blood flow velocities.
No TR, NO PAH
No e/o PE / PAH / clot / shunt.

Dr. Krish P. Vaidya
MD, PGDCC
Associate Consultant-Cardiology
Reg. No. G-50510

Dr. Krish Vaidya
MD. G-50510



  **iCure™**
Heart & General Clinic

iCure Heart & Diet Clinic, 402, Epsilon tower, opp Pasha bhai park, Race course, Vadodara

NAME : Mr Jaykar Gokani	AGE: 33 Y/M	DATE : 13/11/2021
--------------------------------	--------------------	--------------------------

ULTRASOUND WHOLE ABDOMEN
(Screening Only)

Liver is normal in size and shows normal parenchymal reflectivity. No focal lesion is seen. Hepatic veins appear normal. There is no evidence of any dilated intra hepatic biliary radicals.

Portal Vein appears normal in diameter. **Common Bile Duct** is of normal diameter.

Gallbladder is distended with normal wall thickness. There is no evidence of gallstones. No evidence of peri-cholecystic fluid or probe tenderness.

Pancreas is normal in size and shows homogenous reflectivity. There is no evidence of any calcification or ductal dilatation.

Spleen is normal size and shows a homogenous echotexture. There is no evidence of any focal lesion.

Both Kidneys are normal in position and size. They show normal cortical reflectivity and cortico-medullary distinction. Right kidney measures 103x45mm. Left kidney measures 102x55mm. There is no evidence of renal calculi, hydronephrosis or mass seen.

Bladder is well distended and shows normal wall thickness. No evidence of intra-luminal mass or calculi.

Prostate gland is normal in size. It has smooth outlines and normal reflectivity.

There is no evidence of ascites.

No evidence of any gross bowel mass seen.

No evidence of any aorto-caval or mesenteric root lymphadenopathy.

Appendix cannot be imaged. No mass or collection in right iliac fossa.

CONCLUSION: No sonographic abnormality is seen.



DR. MEHUL PRAJAPATI
CONSULTANT RADIOLOGIST




Heart & General Clinic

iCure Heart & Diet Clinic, 402, Epsilon tower, opp Pasha bhai park, Race course, Vadodara

Patient ID		Patient Name	JAYKAR GOKANI
Age	33	Date	13-11-2021
Gender	MALE	Ref Doctor	Icure heart & diet clinic

X RAY- CHEST PA VIEW.

BOTH LUNG FIELDS APPEAR CLEAR.

NO CONSOLIDATION OR MASS LESION IS SEEN.

BOTH CP ANGLES ARE CLEAR.

CARDIAC SIZE APPEARS WITHIN NORMAL LIMIT.

TRACHEA IS CENTRAL IN POSITION.

MEDIASTINAL SHADOW IS NORMAL.

BOTH DOMES OF DIAPHRAGM ARE NORMAL.

BONY THORAX UNDER VISION APPEARS NORMAL.

IMPRESSIONS : NO SIGNIFICANT ABNORMALITY DETECTED



Dr. Heny Viral Gandhi DMRE
Consultant Radiologist





JKV LABORATORY



Name : JAYKAR GOKANI
Ref By : ICURE HEART & DIET CLINIC

Age/Sex : 33 Yrs./M
Date : 13/11/2021
Report ID. : 5

HAEMOGRAM PROFILE

<u>TEST</u>	<u>RESULT</u>
Blood Group	: " B "
Rh Factor (Anti D.)	: " POSITIVE "

BIOCHEMISTRY

FASTING (FBS)

Blood Glucose	: 91.0	mg/dL	70 - 110 mg/dL
Urine Glucose	: NIL		

POST-PRANDIAL

Blood Glucose	: 103.0	mg/dL	80 - 140 mg/dL
Urine Glucose	: NIL		

Done By Fully Auto Analyzer MIURA. A-1004

EXAMINATION OF URINE

Sample : FASTING
PHYSICAL EXAMINATION

Colour	: YELLOW
Specific Gravit	: 1.030
Deposits	: ABSENT

Quantity	: 10	ml
Transparency	: CLEAR	
Reaction	: ACIDIC	

CHEMICAL EXAMINATION

Sugar	: NIL
Bile Salts	: ABSENT
Urobilinogen	: NORMAL : ~ < 1.0 mg/dL
Nitrate	: ABSENT

Albumin	: NIL
Aceone	: ABSENT
Bile Pigments	: ABSENT
Occult Blood	: ABSENT

MICROSCOPIC EXAMINATION

RBC	: NIL
Crystals	: NIL
Cast	: NIL

Pus Cells	: 0-1 / hpf
Epithelial Cell	: NIL
Amorphous Phosp	: NIL

END OF REPORT



DR KRISH VAIDYA
MD, PGDCC
G-50510

Time : 7 a.m. to 9.00 p.m. • Emergency 24 Hrs.

FF-5, Pancham Elite, Khodiyar Nagar, New V.I.P. Road, Vadodara-390 022
www.icureheartanddietclinic.com

Scanned with CamScanner

Free Home Service