



Patient Name	: Mrs.VIJAYA POUNIKAR	Collected	: 22/Mar/2023 10:58AM
Age/Gender	: 56 Y 6 M 0 D/F	Received	: 22/Mar/2023 04:30PM
UHID/MR No	: CKHA.0000065350	Reported	: 22/Mar/2023 05:43PM
Visit ID	: CKHAOPV95436	Status	: Final Report
Ref Doctor	: Dr.SELF	Sponsor Name	: ARCOFEMI HEALTHCARE LIMITED
Emp/Auth/TPA ID	: 48596		

## DEPARTMENT OF HAEMATOLOGY

## ARCOFEMI - MEDIWHEEL - FULL BODY ANNUAL PLUS CHECK ADVANCED - FEMALE - 2D ECHO - PAN INDIA - FY2324

## PERIPHERAL SMEAR, WHOLE BLOOD-EDTA

RBCs ARE NORMOCYTIC NORMOCHROMIC.ANISOCYTOSIS+.

TLC , DLC WITHIN NORMAL LIMIT. NO IMMATURE CELLS ARE SEEN. PLATELETS ARE ADEQUATE. NO HEMOPARASITES SEEN

Apollo Health and Lifestyle Limited (CIN - U85110TG2000PLC115819)

Regd. Office: 1-10-60/62, Ashoka Raghupathi Chambers, 5th Floor, Begumpet, Hyderabad, Telangana - 500 016 | www.apollohl.com | Email ID: enguiry@apollohl.com, Ph No: 040-4904 7777, Fax No: 4904 7744 APOLLO CLINICS NETWORK IN NO: BED230072738

Apollo Clinic Kharadi Sr.No 8/3,9/1/1Part, 1st Floor, OFFICE No .102, B Wing, Shops & Offices, KUL SCAPES, Opp. Reliance Mall, Kharadi, Pune-411014

Page 1 of 12



Telangana: Hyderabad (AST hiskigsti has beun; performed; atllApollo; Health | and | bifestyle\_itd\_nSad ashiv; Peths Princs; Diagnostics: Isaba: Bangalore (Basavanagudi | Bellandur | Electronics; Parks; A. S. R. Layout | Indira Nagar | Jr Nagar | Jr Nagar | Jangar | Kundalhalli | Koramangala | Sarjapur Road) Mysore (VV Mohalla) Tamilnadu: Chennai (Annanagar | Koturpuram | Mogappair | T Nagar | Valasaravakkam | Velachery ) Maharashtra: Pune (Aundh | Nigdi Pradhikaran | Viman Nagar | Wanowrie) Uttar Pradesh: Ghaziabad (Indrapuram) Gujarat: Ahmedabad (Satellite) Punjab: Amritsar (Court Road) Haryana: Faridabad (Railway Station Road)





Emp/Auth/TPA ID	: 48596				
Ref Doctor	: Dr.SELF	Sponsor Name	: ARCOFEMI HEALTHCARE LIMITED		
Visit ID	: CKHAOPV95436	Status	: Final Report		
UHID/MR No	: CKHA.0000065350	Reported	: 22/Mar/2023 05:43PM		
Age/Gender	: 56 Y 6 M 0 D/F	Received	: 22/Mar/2023 04:30PM		
Patient Name	: Mrs.VIJAYA POUNIKAR	Collected	: 22/Mar/2023 10:58AM		

### DEPARTMENT OF HAEMATOLOGY

ARCOFEMI - MEDIWHEEL - FULL BODY	ANNUAL PLUS CHE	CK ADVANCED	- FEMALE - 2D ECHO	PAN INDIA - FY2324
Test Name	Result	Unit	Bio, Ref, Range	Method

HAEMOGLOBIN	10.6	g/dL	12-15	Spectrophotometer
PCV	32.30	%	36-46	Electronic pulse & Calculation
RBC COUNT	3.99	Million/cu.mm	3.8-4.8	Electrical Impedence
MCV	80.9	fL	83-101	Calculated
MCH	26.6	pg	27-32	Calculated
MCHC	32.9	g/dL	31.5-34.5	Calculated
R.D.W	18.2	%	11.6-14	Calculated
TOTAL LEUCOCYTE COUNT (TLC)	5,410	cells/cu.mm	4000-10000	Electrical Impedanc
DIFFERENTIAL LEUCOCYTIC COUNT (D	LC)			
NEUTROPHILS	58.9	%	40-80	Electrical Impedanc
LYMPHOCYTES	30.6	%	20-40	Electrical Impedanc
EOSINOPHILS	2.2	%	1-6	Electrical Impedanc
MONOCYTES	8.3	%	2-10	Electrical Impedanc
BASOPHILS	0	%	<1-2	Electrical Impedanc
ABSOLUTE LEUCOCYTE COUNT				
NEUTROPHILS	3186.49	Cells/cu.mm	2000-7000	Electrical Impedanc
LYMPHOCYTES	1655.46	Cells/cu.mm	1000-3000	Electrical Impedanc
EOSINOPHILS	119.02	Cells/cu.mm	20-500	Electrical Impedanc
MONOCYTES	449.03	Cells/cu.mm	200-1000	Electrical Impedanc
PLATELET COUNT	191000	cells/cu.mm	150000-410000	Electrical impedenc
ERYTHROCYTE SEDIMENTATION RATE (ESR)	16	mm at the end of 1 hour	0-20	Modified Westergre
ERIPHERAL SMEAR				

TLC , DLC WITHIN NORMAL LIMIT. NO IMMATURE CELLS ARE SEEN. PLATELETS ARE ADEQUATE. NO HEMOPARASITES SEEN

Apollo Health and Lifestyle Limited (CIN - U85110TG2000PLC115819) Regd. Office: 1-10-60/62, Ashoka Raghupathi Chambers, 5th Floor, Begumpet, Hyderabad, Telangana - 500 016 | www.apollohl.com | Email ID:enguiry@apollohl.com, Ph No:040-4904 7777, Fax No: 4904 7744 APOLLO CLINICS NETWORS IN NO:BED230072738 Apollo Clinic Kharadi Sr.No 8/3,9/1/IPart, 1st Floor, OFFICE No .102, B Wing, Shops & Offices, KUL SCAPES, Opp. Reliance Mall, Kharadi, Pune-4110/4

Page 2 of 12



APOLLO CLINICS NETWOR: IN NO: BED 2500 / 2 / 38 Telangana: Hyderabad (As Thisitest) has been performed at IA poll (N Health | and K bifestyle 1td. Sad ashiw: Peth Prines Diagnostics Laba: Bangalore (Basavanagudi | Bellandur | Electures ), inc. com Nagar | JP Nagar | Kundalahalli | Koramangala | Sarjapur Road) Mysore (VV Mohalla) Tamilnadu: Chennai (Annanagar | Kotturpuram | Mogappair | T Nagar | Valasaravakkam | Velachery ) Maharashtra: Pune (Aundh | Nigdi Pradhikaran | Viman Nagar | Wanowrie) Uttar Pradesh: Ghaziabad (Indrapuram) Gujarat: Ahmedabad (Satellite) Punjab: Amritsar (Court Road) Haryana: Faridabad (Railway Station Road)





ARCOFEMI - MEDIWHEEL - FULL BODY ANNUAL PLUS CHECK ADVANCED - FEMALE - 2D ECHO - PAN INDIA - FY2324         Test Name       Result       Unit       Bio. Ref. Range       Method							
	DEPARTMENT OF HAEMATOLOGY						
Emp/Auth/TPA ID	: 48596						
Ref Doctor	: Dr.SELF		Sponsor Name	: ARCOFEMI HEALTHCA	RE LIMITED		
Visit ID	: CKHAOPV95436		Status	: Final Report			
UHID/MR No	: CKHA.0000065350		Reported	: 22/Mar/2023 06:52PM			
Age/Gender	: 56 Y 6 M 0 D/F		Received	: 22/Mar/2023 04:30PM			
Patient Name	: Mrs.VIJAYA POUNIKAR		Collected	: 22/Mar/2023 10:58AM			

BLOOD GROUP ABO AND RH FACTOR, WHOLE BLOOD-EDTA					
BLOOD GROUP TYPE	0	Microplate Hemagglutination			
Rh TYPE	Positive	Microplate Hemagglutination			

Apollo Health and Lifestyle Limited (CIN - U85110TG2000PLC115819) Regd. Office: 1-10-60/62, Ashoka Raghupathi Chambers, 5th Floor, Begumpet, Hyderabad, Telangana - 500 016 | www.apollohl.com | Email ID: enguiry@apollohl.com, Ph No: 040-4904 7777, Fax No: 4904 7744 APOLLO CLINICS NETWORK IN NO: BED230072738

Apollo Clinic Kharadi Sr.No 8/3,9/1/1Part, 1st Floor, OFFICE No .102, B Wing, Shops & Offices, KUL SCAPES, Opp. Reliance Mall, Kharadi, Pune 411014

Page 3 of 12



Telangana: Hyderabad (As Thisitest) has been performed at Apollo Health and bifestyle at da Sadashiw Peth Prace Diagnostics Isaba: Bangalore (Basavanagudi | Bellandur | Electrons a) is on the second data and the second data an







: Mrs.VIJAYA POUNIKAR		Collected	: 22/Mar/2023 10:58AN	1	
: 56 Y 6 M 0 D/F		Received	: 22/Mar/2023 04:30PM	1	
: CKHA.0000065350		Reported	: 22/Mar/2023 08:28PM	1	
: CKHAOPV95436		Status	: Final Report		
: Dr.SELF		Sponsor Name	: ARCOFEMI HEALTHO	CARE LIMITED	
: 48596					
	DEPARTMENT (	OF BIOCHEMISTR	Y		
DIWHEEL - FULL BODY AI	NNUAL PLUS CH	IECK ADVANCED	- FEMALE - 2D ECHC	) - PAN INDIA - FY2324	
est Name	Result	Unit	Bio. Ref. Range	Method	
ING , NAF PLASMA	124	mg/dL	70-100	HEXOKINASE	
an Diabetes Guidelines					
e Values in mg/d L	Interpretati	0 <b>n</b>			
	Normal	Normal			
	Prediabetes	Prediabetes			
	CKHA.0000065350 CKHAOPV95436 Dr.SELF 48596 CIWHEEL - FULL BODY AN est Name CING , NAF PLASMA CING , NAF PLASMA CING L	: 56 Y 6 M 0 D/F : CKHA.0000065350 : CKHAOPV95436 : Dr.SELF : 48596 DEPARTMENT C DIWHEEL - FULL BODY ANNUAL PLUS CH est Name Result ING , NAF PLASMA 124 ING , NAF PLASMA 124	: 56 Y 6 M 0 D/F : CKHA.0000065350 : CKHAOPV95436 : Dr.SELF : 48596 DEPARTMENT OF BIOCHEMISTR DIWHEEL - FULL BODY ANNUAL PLUS CHECK ADVANCED est Name Result Unit TING , NAF PLASMA 124 mg/dL m Diabetes Guidelines e Values in mg/d L Interpretation Normal	Solution is a second state of the image o	

GLUCOSE, POST PRANDIAL (PP), 2	361	mg/dL	70-140	HEXOKINASE
HOURS , NAF PLASMA				

## **Comment:**

It is recommended that FBS and PPBS should be interpreted with respect to their Biological reference ranges and not with each other.

Conditions which may lead to lower postprandial glucose levels as compared to fasting glucose levels may be due to reactive hypoglycemia, dietary meal content, duration or timing of sampling after food digestion and absorption, medications such as insulin preparations, sulfonylureas, amylin analogues, or conditions such as overproduction of insulin.

Ref: Marks medical biochemistry and clinical approach

Page 4 of 12

1860 500 7788

Apollo Health and Lifestyle Limited (CIN - U85110TG2000PLC115819) Regd. Office: 1-10-60/62, Ashoka Raghupathi Chambers, 5th Floor, Begumpet, Hyderabad, Telangana - 500 016 | www.apollohl.com | Email ID: enquiry@apollohl.com, Ph No: 040-4904 7777, Fax No: 4904 7744

Apollo Clinic Kharadi Sr.No 8/3,9/1/1Part, 1st Floor, OFFICE No .102, B Wing, Shops & Offices, KUL SCAPES, Opp. Reliance Mall, Kharadi, Pune-411014

APOLLO CLINICS NETWORK
Telangana: Hyderabad (AS Rao Nagar | Chanda Nagar | Kondapur | Nallakunta | Nizampet | Manikonda | Uppal ) Andhra Pradesh: Vizag (Seethamma Peta) Karnataka: Bangalore (Basavanagudi | Bellandur | Electronics City | Fraser Town | HSR Layout | Indira
Nagar | JP Nagar | Kundalahalli | Koramangala | Sarjapur Road) Mysore (VV Mohalla) Taminadu: Chennai ( Annanagar | Kotturpuram | Mogappair | T Nagar | Valasaravakkam | Velachery ) Maharashtra: Pune (Aundh | Nigdi Pradhikaran | Viman Nagar | Wanowrie)
Uttar Pradesh: Ghaziabad (Indrapuram) Gujarat: Ahmedabad (Satellite) Punjab: Amritsar (Court Road) Haryana: Faridabad (Railway Station Road)









Patient Name	: Mrs.VIJAYA POUNIKAR		Collected	: 22/Mar/2023 10:58AM	
Age/Gender	: 56 Y 6 M 0 D/F		Received	: 22/Mar/2023 04:30PM	
UHID/MR No	: CKHA.0000065350		Reported	: 22/Mar/2023 08:28PM	
Visit ID	: CKHAOPV95436		Status	: Final Report	
Ref Doctor	: Dr.SELF		Sponsor Name	: ARCOFEMI HEALTHO	ARE LIMITED
Emp/Auth/TPA ID	: 48596				
	C	DEPARTMENT	OF BIOCHEMISTR	Y	
ARCOFEMI - ME	DIWHEEL - FULL BODY AN	NUAL PLUS C	HECK ADVANCED	- FEMALE - 2D ECHO	- PAN INDIA - FY2324
Т	est Name	Result	Unit	Bio. Ref. Range	Method
	ED HEMOGLOBIN ,	8.3	%		HPLC
NHOLE BLOOD-E					
E <b>STIMATED AVE</b> NHOLE BLOOD-E	RAGE GLUCOSE (eAG) ,	192	mg/dL		Calculated
Comment:					
	as per American Diabetes As	accipation (ADA	٠.		
	-	Sociation (ADA	HBA1C IN	J 0/	
				N /0	
	C ADULTS >18 YEARS		<5.7	4	
AT RISK (PREI	,		5.7 - 6.4	4	
DIAGNOSING	DIABETES		$\geq$ 6.5		
DIABETICS					
· EXCELL	ENT CONTROL		6 – 7		
· FAIR TO	GOOD CONTROL		7 - 8		
· UNSATIS	SFACTORY CONTROL		8-10		
· POOR CO	ONTROL		>10		
	paration or fasting is not requi	irad			

Note: Dietary preparation or fasting is not required.

1. A1C test should be performed at least two times a year in patients who are meeting treatment goals (and who have stable glycemic control).

- 2. Lowering A1C to below or around 7% has been shown to reduce microvascular and neuropathic complications of type 1 and type 2 diabetes. When mean annual HbA1c is <1.1 times ULN (upper limit of normal), renal and retinal complications are rare, but complications occur in >70% of cases when HbA1c is >1.7 times ULN.
- 3. Falsely low HbA1c (below 4%) may be observed in patients with clinical conditions that shorten erythrocyte life span or decrease mean erythrocyte age. HbA1c may not accurately reflect glycemic control when clinical conditions that affect erythrocyte survival are present. Fructosamine may be used as an alternate measurement of glycemic control

Apollo Health and Lifestyle Limited (CIN - U85110TG2000PLC115819) Regd, Office: 1-10-60/62, Ashoka Raghupathi Chambers, 5th Floor, Begumpet, Hyderabad, Telangana - 500 016

www.apollohl.com | Email ID: enguiry@apollohl.com, Ph No: 040-4904 7777, Fax No: 4904 7744 APOLLO CLINICS NETWORS IN NO: PLF01947863, PLP1313944, EDT230029892

Apollo Clinic Kharadi Sr.No 8/3,9/1/1Part, 1st Floor, OFFICE No .102, B Wing, Shops & Offices, KUL SCAPES, Opp. Re Kharadi, Pune-411014

Page 5 of 12



Telangana: Hyderabad (AS Thisitgst) has beun; performed; utild:poll(v:Health|andibite; tyle:htd=Sad ashis: Peth Pune; Diagnostics Hanba: Bangalore (Basavanagudi | Bellandur | Elect SR Layout | Indira Nagar | JP Nagar | Kundalahalli | Koramangala | Sarjapur Road) Mysore (VV Mohalla) Tamilnadu: Chennai (Annanagar | Kotturpuram | Mogappair | T Nagar | Valasaravakkam | Velachery ) Maharashtra: Pune (Aundh | Nigdi P Uttar Pradesh: Ghaziabad (Indrapuram) Gujarat: Ahmedabad (Satellite) Punjab: Amritsar (Court Road) Haryana: Faridabad (Railway Station Road) dhikaran | Viman Nagar | Wanowrie







DEPARTMENT OF BIOCHEMISTRY				
Emp/Auth/TPA ID	: 48596			
Ref Doctor	: Dr.SELF	Sponsor Name	: ARCOFEMI HEALTHCARE LIMITED	
Visit ID	: CKHAOPV95436	Status	: Final Report	
UHID/MR No	: CKHA.0000065350	Reported	: 22/Mar/2023 04:52PM	
Age/Gender	: 56 Y 6 M 0 D/F	Received	: 22/Mar/2023 04:12PM	
Patient Name	: Mrs.VIJAYA POUNIKAR	Collected	: 22/Mar/2023 10:58AM	

#### ARCOFEMI - MEDIWHEEL - FULL BODY ANNUAL PLUS CHECK ADVANCED - FEMALE - 2D ECHO - PAN INDIA - FY2324 Unit **Test Name** Result Bio. Ref. Range Method

## LIPID PROFILE . SFRUM

TOTAL CHOLESTEROL	118	mg/dL	<200	CHO-POD
TRIGLYCERIDES	110	mg/dL	<150	GPO-POD
HDL CHOLESTEROL	44	mg/dL	40-60	Enzymatic Immunoinhibition
NON-HDL CHOLESTEROL	74	mg/dL	<130	Calculated
LDL CHOLESTEROL	51.82	mg/dL	<100	Calculated
VLDL CHOLESTEROL	22.1	mg/dL	<30	Calculated
CHOL / HDL RATIO	2.69		0-4.97	Calculated

## **Comment:**

Reference Interval as per National Cholesterol Education Program (NCEP) Adult Treatment Panel III Report.

	Desirable	Borderline High	High	Very High
TOTAL CHOLESTEROL	< 200	200 - 239	$\geq$ 240	
TRIGLYCERIDES	<150	150 - 199	200 - 499	$\geq$ 500
LDL	Optimal < 100 Near Optimal 100-129	130 - 159	160 - 189	≥ 190
HDL	$\geq$ 60			
NON-HDL CHOLESTEROL	Optimal <130; Above Optimal 130-159	160-189	190-219	>220

Measurements in the same patient can show physiological and analytical variations. NCEP ATP III identifies non-HDL cholesterol as a secondary target of therapy in persons with high triglycerides.

Apollo Health and Lifestyle Limited (CIN - U85110TG2000PLC115819)

Apollo Clinic Kharadi Sr.No 8/3,9/1/1Part, 1st Floor, OFFICE No .102, B Wing, Shops & Offices, KUL SCAPES, Opp. Rel Kharadi, Pune-411014

Page 6 of 12



Telangana: Hyderabad (AS Thisitgeti hasibeen; performed; atil4poll(vHea)th; and ibitestyle; tdmSadashix: Peth Prine; Diagnostics: Laha: Bangalore (Basavanagudi | Bellandur | Electure); Angar | JP Nagar | Kundalahalli | Koramangala | Sarjapur Road) Mysore (VV Mohalla) Tamilnadu: Chennai ( Annanagar | Kotturpuram | Mogappair | T Nagar | Valasaravakkam | Velachery ) Maharashtra: Pune (Aundh | Nigdi P SR Layout | Indira dhikaran | Viman Nagar | Wanowrie Uttar Pradesh: Ghaziabad (Indrapuram) Guja dabad (Satellite) Puniab: Amritsar (Court Road) Harvana: Faridabad (Raily av Station Road rat: Ah









DEPARTMENT OF BIOCHEMISTRY			
Emp/Auth/TPA ID	: 48596		
Ref Doctor	: Dr.SELF	Sponsor Name	: ARCOFEMI HEALTHCARE LIMITED
Visit ID	: CKHAOPV95436	Status	: Final Report
UHID/MR No	: CKHA.0000065350	Reported	: 22/Mar/2023 04:52PM
Age/Gender	: 56 Y 6 M 0 D/F	Received	: 22/Mar/2023 04:12PM
Patient Name	: Mrs.VIJAYA POUNIKAR	Collected	: 22/Mar/2023 10:58AM

ARCOFEMI - MEDIWHEEL - FULL BODY	ANNUAL PLUS CHE	CK ADVANCED	- FEMALE - 2D ECHO	- PAN INDIA - FY2324
Test Name	Result	Unit	Bio, Ref, Range	Method

LIVER FUNCTION TEST (LFT), SERUM				
BILIRUBIN, TOTAL	0.44	mg/dL	0.3–1.2	DPD
BILIRUBIN CONJUGATED (DIRECT)	0.12	mg/dL	<0.2	DPD
BILIRUBIN (INDIRECT)	0.32	mg/dL	0.0-1.1	Dual Wavelength
ALANINE AMINOTRANSFERASE (ALT/SGPT)	39.94	U/L	<35	IFCC
ASPARTATE AMINOTRANSFERASE (AST/SGOT)	40.9	U/L	<35	IFCC
ALKALINE PHOSPHATASE	61.61	U/L	30-120	IFCC
PROTEIN, TOTAL	7.15	g/dL	6.6-8.3	Biuret
ALBUMIN	4.45	g/dL	3.5-5.2	BROMO CRESOL GREEN
GLOBULIN	2.70	g/dL	2.0-3.5	Calculated
A/G RATIO	1.65	•	0.9-2.0	Calculated

Apollo Health and Lifestyle Limited (CIN - U85110TG2000PLC115819) Regd. Office: 1-10-60/62, Ashoka Raghupathi Chambers, 5th Floor, Begumpet, Hyderabad, Telangana - 500 016 | www.apollohl.com | Email ID: enguiry@apollohl.com, Ph No: 040-4904 7777, Fax No: 4904 7744 APOLLO CLINICS NETWORK IN No: SE04328029

Apollo Clinic Kharadi Sr.No 8/3,9/1/1Part, 1st Floor, OFFICE No .102, B Wing, Shops & Offices, KUL SCAPES, Opp. Reliance Mall, Kharadi, Pune 411014

Page 7 of 12



APOLLO CLINICS NETWORK 11 TO SDLOT 526027 Telangana: Hyderabad (AS Ehisitest) has been performed at Apollo Health and Difestyle at da Sadashiw Peth Prines Diagnostics Isaba: Bangalore (Basavanagudi | Bellandur | Electron Sul, Kort, SR Layout | Indira Nagar | JP Nagar | Kundalahalli | Koramangala | Sarjapur Road) Mysore (W Mohalla) Tamilnadu: Chennai (Annanagar | Kotturpuram | Mogappair | T Nagar | Valasaravakkam | Velachery ) Maharashtra: Pune (Aundh | Nigdi Pradhikaran | Viman Nagar | Wanowrie) Utar Pradesh: Ghaziabad (Indrapuram) Gujarat: Ahmedabad (Satellite) Punjab: Amritsar (Court Road) Haryana: Faridabad (Railway Station Road)









Patient Name	: Mrs.VIJAYA POUNIKAR	Collected	: 22/Mar/2023 10:58AM	
Age/Gender	: 56 Y 6 M 0 D/F	Received	: 22/Mar/2023 04:12PM	
UHID/MR No	: CKHA.0000065350	Reported	: 22/Mar/2023 04:52PM	
Visit ID	: CKHAOPV95436	Status	: Final Report	
Ref Doctor	: Dr.SELF	Sponsor Name	: ARCOFEMI HEALTHCARE LIMITED	
Emp/Auth/TPA ID	: 48596			
DEPARTMENT OF BIOCHEMISTRY				
ARCOFEMI - MEDIWHEEL - FULL BODY ANNUAL PLUS CHECK ADVANCED - FEMALE - 2D ECHO - PAN INDIA - FY2324				

Test Name	Result	Unit	Bio. Ref. Range	Method

RENAL PROFILE/RENAL FUNCTION TEST (RFT/KFT), SERUM				
CREATININE	0.56	mg/dL	0.55-1.02	Modified Jaffe, Kinetic
UREA	38.82	mg/dL	17-43	GLDH, Kinetic Assay
BLOOD UREA NITROGEN	18.1	mg/dL	8.0 - 23.0	Calculated
URIC ACID	4.89	mg/dL	2.6-6.0	Uricase PAP
CALCIUM	9.45	mg/dL	8.8-10.6	Arsenazo III
PHOSPHORUS, INORGANIC	3.13	mg/dL	2.5-4.5	Phosphomolybdate Complex
SODIUM	138.14	mmol/L	136–146	ISE (Indirect)
POTASSIUM	4.1	mmol/L	3.5–5.1	ISE (Indirect)
CHLORIDE	101.88	mmol/L	101–109	ISE (Indirect)

Apollo Health and Lifestyle Limited (CIN - U85110TG2000PLC115819) Regd. Office: 1-10-60/62, Ashoka Raghupathi Chambers, 5th Floor, Begumpet, Hyderabad, Telangana - 500 016 | www.apollohl.com | Email ID: enguiry@apollohl.com, Ph No: 040-4904 7777, Fax No: 4904 7744 APOLLO CLINICS NETWORS IN NO: SE04328029

Apollo Clinic Kharadi Sr.No 8/3,9/1/1Part, 1st Floor, OFFICE No .102, B Wing, Shops & Offices, KUL SCAPES, Opp. Reliance Mall, Kharadi, Pune 411014

Page 8 of 12





APOLLO CLINICS NEI WORK AT TAXABLE TO A DE DATO 2 DO 2 DATO 2 DA









Те	est Name	Result	Unit	Bio. Ref. Range	Method
ARCOFEMI - MEDIWHEEL - FULL BODY ANNUAL PLUS CHECK ADVANCED - FEMALE - 2D ECHO - PAN INDIA - FY2324					
DEPARTMENT OF BIOCHEMISTRY					
Emp/Auth/TPA ID	: 48596				
Ref Doctor	: Dr.SELF		Sponsor Name	: ARCOFEMI HEALTHCA	RE LIMITED
Visit ID	: CKHAOPV95436		Status	: Final Report	
UHID/MR No	: CKHA.0000065350		Reported	: 22/Mar/2023 04:52PM	
Age/Gender	: 56 Y 6 M 0 D/F		Received	: 22/Mar/2023 04:12PM	
Patient Name	: Mrs.VIJAYA POUNIKAR		Collected	: 22/Mar/2023 10:58AM	

GAMMA GLUTAMYL TRANSPEPTIDASE	44.28	U/L	<38	IFCC
(GGT), SERUM				

Apollo Health and Lifestyle Limited (CIN - U85110TG2000PLC115819) Regd. Office: 1-10-60/62, Ashoka Raghupathi Chambers, 5th Floor, Begumpet, Hyderabad, Telangana - 500 016 | www.apollohl.com | Email ID: enguiry@apollohl.com, Ph No: 040-4904 7777, Fax No: 4904 7744 APOLLO CLINICS NETWORS IN NO: SE04328029

Apollo Clinic Kharadi Sr.No 8/3,9/1/1Part, 1st Floor, OFFICE No .102, B Wing, Shops & Offices, KUL SCAPES, Opp. Reliance Mall, Kharadi, Pune 411014

Page 9 of 12



APOLLO CLINICS NETWORK IN INCOSECU-526029 Telangana: Hyderabad (AS Thistics(t) hashbeun; performed; atilApollo; Health | and i Lifes(tyle:htdn:Sadashiw: Peths?nee; Diagnostics:Isaba: Bangalore (Basavanagudi | Bellandur | Electronics: S), user: S. M. & R Layout | Indira Nagar | JP Nagar | Kundalahalli | Koramangala | Sarjapur Road) Mysore (VW Mohalla) Tamilnadu: Chennai (Annanagar | Kotturpuram | Mogappair | T Nagar | Valasaravakkam | Velachery ) Maharashtra: Pune (Aundh | Nigdi Pradhikaran | Viman Nagar | Wanowrie) Utar Pradesh: Ghaziabad (Indrapuram) Gujarat: Ahmedabad (Satellite) Punjab: Amritsar (Court Road) Haryana: Faridabad (Railway Station Road)









Method

ARCOFEMI - MEDIWHEEL - FULL BODY ANNUAL PLUS CHECK ADVANCED - FEMALE - 2D ECHO - PAN INDIA - FY2324				
DEPARTMENT OF IMMUNOLOGY				
Emp/Auth/TPA ID	: 48596			
Ref Doctor	: Dr.SELF	Sponsor Name	: ARCOFEMI HEALTHCARE LIMITED	
Visit ID	: CKHAOPV95436	Status	: Final Report	
UHID/MR No	: CKHA.0000065350	Reported	: 22/Mar/2023 05:07PM	
Age/Gender	: 56 Y 6 M 0 D/F	Received	: 22/Mar/2023 04:11PM	
Patient Name	: Mrs.VIJAYA POUNIKAR	Collected	: 22/Mar/2023 10:58AM	

Test Name Result Unit Bio. Ref. Range
---------------------------------------

THYROID PROFILE (TOTAL T3, TOTAL T4, TSH), SERUM				
TRI-IODOTHYRONINE (T3, TOTAL)	1.13	ng/mL	0.7-2.04	CLIA
THYROXINE (T4, TOTAL)	9.86	µg/dL	6.09-12.23	CLIA
THYROID STIMULATING HORMONE (TSH)	3.908	µIU/mL	0.34-5.60	CLIA

## **Comment:**

Serum TSH concentrations exhibit a diurnal variation with the peak occurring during the night and the nadir occurring between 10 a.m. and 4 p.m.In primary hypothyroidism, thyroid-stimulating hormone (TSH) levels will be elevated. In primary hypothyroidism,TSH levels will be low. Elevated or low TSH in the context of normal free thyroxine is often referred to as subclinical hypo- or hyperthyroid-ism, respectively. Physiological rise in Total T3 / T4 levels is seen in pregnancy and in patients on steroid therapy.

Recommended test for T3 and T4 is unbound fraction or free levels as it is metabolically active. Note:

For pregnant females	Bio Ref Range for TSH in uIU/ml (As per American Thyroid Association)
First trimester	0.1 - 2.5
Second trimester	0.2 - 3.0
Third trimester	0.3 - 3.0

Apollo Health and Lifestyle Limited (CIN - U85110TG2000PLC115819)

Regd. Office: 1-10-60/62, Ashoka Raghupathi Chambers, 5th Floor, Begumpet, Hyderabad, Telangana - 500 016 | www.apollohl.com | Email ID:enguiry@apollohl.com, Ph No: 040-4904 7777, Fax No: 4904 7744 APOLLO CLINICS NETWORS IN NO: SPL23047881 Apollo Clinic Kharadi Sr.No 8/3,9/1/1Part, 1st Floor, OFFICE No .102, B Wing, Shops & Offices, KUL SCAPES, Opp. Reliance Mall, Kharadi, Pune-411014

Page 10 of 12



Telangana: Hyderabad (AS This istest has been performed at #Apoll ov Health and bifestyle atd. Sadashis: Peth Pane); Diagnostics Laba: Bangalore (Basavanagudi | Bellandur | Electromed R), insertion of the second second







DEPARTMENT OF CLINICAL PATHOLOGY ARCOFEMI - MEDIWHEEL - FULL BODY ANNUAL PLUS CHECK ADVANCED - FEMALE - 2D ECHO - PAN INDIA - FY2324				
Emp/Auth/TPA ID	: 48596			
Ref Doctor	: Dr.SELF	Sponsor Name	: ARCOFEMI HEALTHCARE LIMITED	
Visit ID	: CKHAOPV95436	Status	: Final Report	
UHID/MR No	: CKHA.0000065350	Reported	: 22/Mar/2023 05:09PM	
Age/Gender	: 56 Y 6 M 0 D/F	Received	: 22/Mar/2023 04:16PM	
Patient Name	: Mrs.VIJAYA POUNIKAR	Collected	: 22/Mar/2023 10:58AM	

ARCOFEMI - MEDIWHEEL - FULL BODY	ANNUAL PLUS CHE	CK ADVANCED	- FEMALE - 2D ECHO -	• PAN INDIA - F 1232
Test Name	Result	Unit	Bio. Ref. Range	Method

COMPLETE URINE EXAMINATION , U	JRINE			
PHYSICAL EXAMINATION				
COLOUR	PALE YELLOW		PALE YELLOW	Visual
TRANSPARENCY	CLEAR		CLEAR	Visual
pН	<5.5		5-7.5	DOUBLE INDICATOR
SP. GRAVITY	>1.025		1.002-1.030	Bromothymol Blue
BIOCHEMICAL EXAMINATION				
URINE PROTEIN	NEGATIVE		NEGATIVE	PROTEIN ERROR OF
GLUCOSE	NEGATIVE		NEGATIVE	GLUCOSE OXIDASE
URINE BILIRUBIN	NEGATIVE		NEGATIVE	AZO COUPLING REACTION
URINE KETONES (RANDOM)	NEGATIVE	-	NEGATIVE	SODIUM NITRO PRUSSIDE
UROBILINOGEN	NORMAL		NORMAL	MODIFED EHRLICH REACTION
BLOOD	NEGATIVE		NEGATIVE	Peroxidase
NITRITE	NEGATIVE		NEGATIVE	Diazotization
LEUCOCYTE ESTERASE	NEGATIVE		NEGATIVE	LEUCOCYTE ESTERASE
CENTRIFUGED SEDIMENT WET MO	DUNT AND MICROSCOPY	(		
PUS CELLS	3 - 4	/hpf	0-5	Microscopy
EPITHELIAL CELLS	1 - 2	/hpf	<10	MICROSCOPY
RBC	NIL	/hpf	0-2	MICROSCOPY
CASTS	NIL		0-2 Hyaline Cast	MICROSCOPY
CRYSTALS	ABSENT		ABSENT	MICROSCOPY

Apollo Health and Lifestyle Limited (CIN - U85110TG2000PLC115819) Regd. Office: 1-10-60/62, Ashoka Raghupathi Chambers, 5th Floor, Begumpet, Hyderabad, Telangana - 500 016 | www.apollohl.com | Email ID: enguiry@apollohl.com, Ph No: 040-4904 7777, Fax No: 4904 7744 APOLLO CLINICS NETWORK IN NO: UR2083034

Apollo Clinic Kharadi Sr.No 8/3,9/1/1Part, 1st Floor, OFFICE No .102, B Wing, Shops & Offices, KUL SCAPES, Opp. Reliance Mall, Kharadi, Pune 411014

Page 11 of 12



APOLLO CLINICS NEI WORK 11 TO, OT 2000000-T Telangana: Hyderabad (AS Thisitest) has been performed at Apoll (A Health | and | Lifestyle.itdn Sadashix: Petb Prine) Diagnostits haba: Bangalore (Basavanagudi | Bellandur | Electronics | India Nagar | JP Nagar | Kundalahalli | Koramangala | Sarjapur Road) Mysore (VW Mohala) Tamilnadu: Chennai (Annanagar | Kotturpuram | Mogappair | T Nagar | Valasaravakkam | Velachery ) Maharashtra: Pune (Aundh | Nigdi Pradhikaran | Viman Nagar | Wanowrie) Utar Pradesh: Ghaziabad (Indrapuram) Gujarat: Ahmedabad (Satellite) Punjab: Amritsar (Court Road) Haryana: Faridabad (Railway Station Road)







Patient Name : Mrs.VIJAYA POUNIKAR		Collected	: 22/Mar/2023 10:58AM		
Age/Gender : 56 Y 6 M 0 D/F		Received	: 22/Mar/2023 04:16PM		
UHID/MR No : CKHA.0000065350 F		Reported	: 22/Mar/2023 05:41PM		
Visit ID : CKHAOPV95436		Status	: Final Report		
Ref Doctor	: Dr.SELF		Sponsor Name	: ARCOFEMI HEALTHCA	RE LIMITED
Emp/Auth/TPA ID	: 48596				
	C	EPARTMENT OF CI	LINICAL PATHOL	.OGY	
ARCOFEMI - ME	DIWHEEL - FULL BODY	ANNUAL PLUS CH	ECK ADVANCED	- FEMALE - 2D ECHO -	PAN INDIA - FY2324
Т	est Name	Result	Unit	Bio. Ref. Range	Method
			-		
	(POST PRANDIAL)	POSITIVE ++		NEGATIVE	Dinstick

······ ·······························				
URINE GLUCOSE(FASTING)	NEGATIVE	NEGATIVE	Dipstick	

\*\*\* End Of Report \*\*\*

ghat Svella Dr Sneha Shah MBBS, MD (Pathology) Consultant Pathologist

APO. Dr.Sanjay Ingle

M.B.B.S, MD(Pathology) **Consultant Pathologist** 

Apollo Health and Lifestyle Limited (CIN - U85110TG2000PLC115819)

Regd. Office: 1-10-60/62, Ashoka Raghupathi Chambers, 5th Floor, Begumpet, Hyderabad, Telangana - 500 016 | www.apollohl.com | Email ID:enguiry@apollohl.com, Ph No: 040-4904 7777, Fax No: 4904 7744 APOLLO CLINICS NETWORS IN NO: UPP014412, UF008127

Apollo Clinic Kharadi Sr.No 8/3,9/1/1Part, 1st Floor, OFFICE No .102, B Wing, Shops & Offices, KUL SCAPES, Opp. Reliance Mall, Kharadi, Pune 411014

Page 12 of 12



SR Layout | Indira Telangana: Hyderabad (AS Thisitasti has been, performed atllApoll (v Health | and bifestyle atd. Sad ashiv: Peth. Prine; Diagnostics Laba: Bangalore (Basavanagudi | Bellandur | Electronic S. J. As. SR Layout | Indira Nagar | Jr Nagar | Jwndalahalli | Koramangala | Sarjapur Road) Mysore (VV Mohalla) Tamilnadu: Chennai (Annanagar | Koturpuram | Mogappair | T Nagar | Valasaravakkam | Velachery ) Maharashtra: Pune (Aundh | Nigdi Pradhikaran | Viman Nagar | Wanowrie) Uttar Pradesh: Ghaziabad (Indrapuram) Gujarat: Ahmedabad (Satellite) Punjab: Amritsar (Court Road) Haryana: Faridabad (Railway Station Road)



Patient Name	: Mrs. Vijaya Pounikar	Age/Gender	: 56 Y/F
UHID/MR No.	: CKHA.0000065350	<b>OP</b> Visit No	: CKHAOPV95436
Sample Collected on	:	<b>Reported on</b>	: 23-03-2023 10:12
LRN#	: RAD1955932	Specimen	:
<b>Ref Doctor</b>	: SELF		
Emp/Auth/TPA ID	: 48596		

## DEPARTMENT OF RADIOLOGY

## X-RAY CHEST PA

Both lung fields and hila are normal.

No obvious active pleuro-parenchymal lesion seen .

Both costophrenic and cardiophrenic angles are clear.

Both diaphragms are normal in position and contour.

Thoracic wall and soft tissues appear normal.

## **CONCLUSION :**

No obvious abnormality seen

Dr. SANKET KASLIWAL MBBS DMRE Radiology



# CERTIFICATE OF MEDICAL FITNESS

at I have conducted the clinical examination

er reviewing the medical history and on clinical exam	Tick
t he/she is	
Medically Fit	
• Fit with restrictions/recommendations	
The with reserves	in my opinion, these are
Though following restrictions have been reveale	a, in my open
not impediments to the job.	
1. Right Renal Calculi 2. H.B. V. I. SLOT, SGP	
1. crugue	17 1
HR J Shot, SGP	
2	1
2 Blood Glucose le	D CZ
3. <u>HI3AIC</u> However the employee should follow the advice	elmedication that has been
However the employee should follow the advic	20/medicality
communicated to him/her.	
Review after	
• Currently Unfit.	recommended
Currently Unit.     Review after	Iccomment
Review alter	1
• Unfit	
Unit	//

This certificate is not meant for medico-legal purposes

# Apollo Health and Lifestyle Limited

+

Regd. Office: 1-10-60/62, Ashoka Raghupathi Chambers, 5th Floor, Begumpet, Hyderabad, Telangana - 500 016. Ph No: 040-4904 7777, Fax No: 4904 7744 | Email ID: enquiry@apollohl.com | www.apollohl.com





# **Apollo Clinic**

# **CONSENT FORM**

Patient Name: VITAVA PAUNIKAR	Age: 56	3	
UHID Number:	Company Name:	Bank	of Bauda

I Mr./Mrs./M	ls	 	 	

(Company) Want to inform you that I am not interested / Postpone in getting

1) UBC PAP Test - sleip

2) 20 echo (POStPone)

3) ..... 4) ..... 5) .....

Tests done which is a part of my routine health check package.

And I claim the above statement in my full consciousness.

Patient Signature: VIJala Date: 22/03/23

Apollo Health and Lifestyle Limited (CIN - BESTIDIG2000PLC115819) Regcl. Office: 1-16-60/62, Ashoka Raghupathi Chambers, 5th Floor, Begumpet, Hyderabad, Telangana - 500 016 [ www.apollohi.com | Email ID: enquiry@apollohi.com, Ph No: 040-4904 7777, Fax No: 4904 7744 APOLLO CLINICS NETWORK

\*

ADDress & D No.30 F - Block 2nd Americe, Anna Negar East, Chennal 600 102, Phone 044 2022ards (ch.



Telangana: Hyderabad (AS Fao Nagar | Chanda Nagar | Kondapur | Natikunta | Nicamport | Maniconda | Uppal | Andhra Pra de lo: Vicag (Sectionena Picta Karnstaka: Bangalore (Basevanajudi | Bellandur | Er Nagar | JP Nagar | Kundalohafi | Konamangela | Sarjapur Road) Mysore (VV Mohallo: Tamilisado: Chennal (Annanagar | Kotionparoni | Asgonovi | Tinope) Valestavaka.om | Velochevy | Maharashtra: Pune (Au Uttar Pradesh: Ghaziabad dinirapuram) Gujarat: Alsmedabad (Sacelitte) Punjali: Amritisar (Court Road) Heryana: Faridabad (Bohour Station Road) nics City | Fraser Town | HSR Layout | Indira nan Nagar (V



Hip 108

Waist Circum :

Apollo	0		Expertise. Clo
Date	: 22-03-2023	Department	GENERAL
MR NO	: CKHA.0000065350	Doctor	:
Name	: Mrs. Vijaya Pounikar	Registration No	:
Age/ Gender	: 56 Y / Female	Qualification	:

# Consultation Timing: 10:23 Height: 151CM Weight: 58.8Kg BMI: 26

Temp :	Pulse :	Resp: 20/min.	B.P: 100 1-70 ·
General Examination / Allerg History	ies Clinical Diagnosis & M	anagement Plan	
	Present complains - m Comorbidity - D M Allergies - Nad	o complains on Ry	at present.
	Surgical H/O NJ		
	Addiction - Maid		
	OE CVS-		
	CNS- P/A- Chest-		
	H/O covid infection - $\uparrow$	n 2021	
	Vaccinated with - Coc	risheld both	dos-er.
	Follow up date:		Doctor Signature

## Apollo Clinic, Kharadi

•

#102, B Wing, 1st Floor, Kul Scapes, Magarpatta Road, Opp. Reliance Smart, Kharadi, Pune, Pin: 411014 | Phone: (020) 2701 3333/4444

Follow us ApolloClinicIndia CApolloClinics



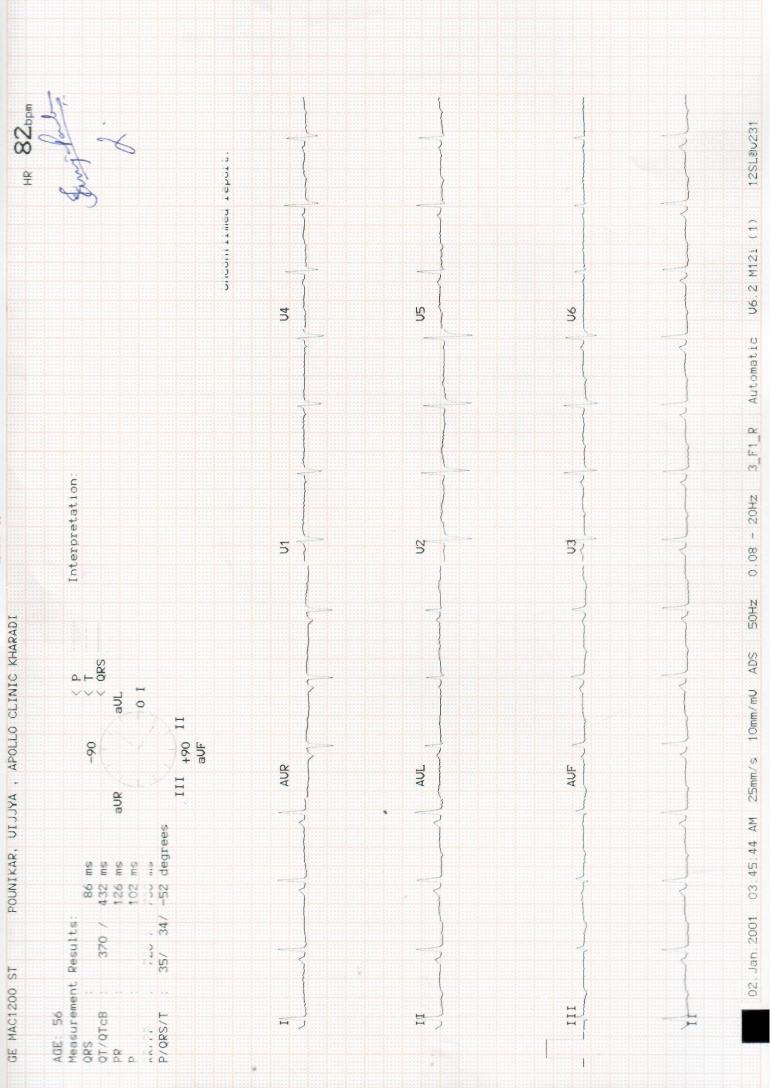

Amew CE

\*





# **POWER PRESCRIPTION**

NAME: Me Vijaya Poumilkos

GENDER: M/F

DATE: 22-3-23

VISION

5/0

AGE: 56

UHID: 65350

**RIGHT EYE** 

## LEFT EYE

	SPH	CYL	AXIS	VISION		SPH	CYL	AXIS
DISTANCE	f 1.50	+ 0.50	180	6/ 5)		+	t 0.75	180.
NEAR 7 [	+ 2:50				ATZ	+ 2.50		

## **INSTRUCTIONS:**



TO BOOK AN APPOINTMENT

1860 <mark>500</mark> 7788

#### **Apollo Health and Lifestyle Limited**

(CIN - U85110TG2000PLC115819)

\*\*

Regd. Office: 1-10-60/62, Ashoka Raghupathi Chambers, 5th Floor, Begumpet, Hyderabad, Telangana - 500 016. Ph No: 040-4904 7777, Fax No: 4904 7744 | Email ID: enquiry@apollohl.com | www.apollohl.com

APOLLO CLINICS NETWORK MAHARASHTRA

Pune (Aundh | Kharadi | Nigdi Pradhikaran | Viman Nagar | Wanowrie)

Online appointments: www.apolloclinic.com 👒



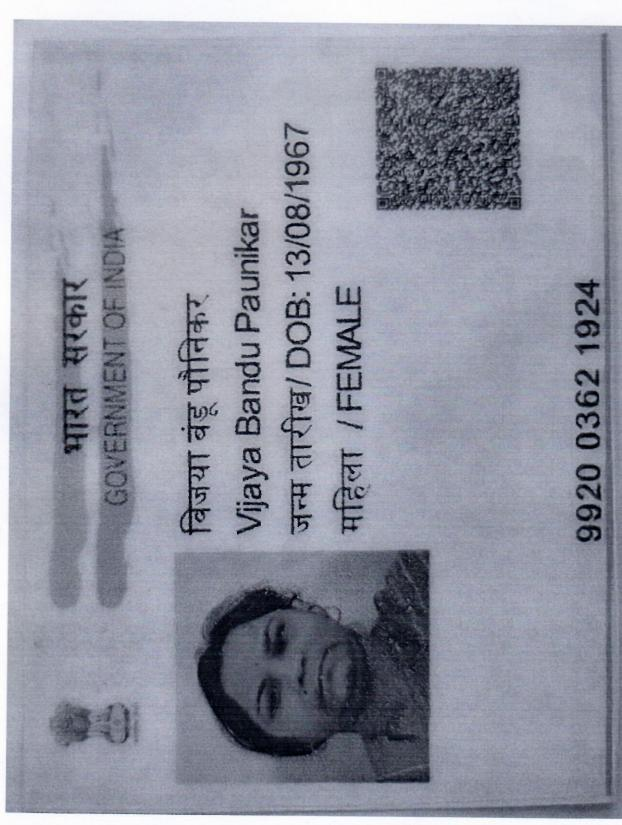

\*\*



To,

The Coordinator, Mediwheel (Arcofemi Healthcare Limited) Helpline number: 011- 41195959

Dear Sir / Madam,

## Sub: Annual Health Checkup for the employees of Bank of Baroda

This is to inform you that the following spouse of our employee wishes to avail the facility of Cashless Annual Health Checkup provided by you in terms of our agreement.

PARTICULARS OF HEALTH CHECK UP BENEFICIARY		
NAME	VIJAYA PAUNIKAR BANDU	
DATE OF BIRTH	13-08-1967	
PROPOSED DATE OF HEALTH CHECKUP FOR EMPLOYEE SPOUSE	22-03-2023	
BOOKING REFERENCE NO.	22M154413100049508S	
SPOUSE DETAILS		
EMPLOYEE NAME	MR. POUNIKAR BANDU	
EMPLOYEE EC NO.	154413	
EMPLOYEE DESIGNATION	DIGI CHAMP	
EMPLOYEE PLACE OF WORK	YEOTMAL MAIN	
EMPLOYEE BIRTHDATE	23-09-1963	

This letter of approval / recommendation is valid if submitted along with copy of the Bank of Baroda employee id card. This approval is valid from **16-03-2023** till **31-03-2023**. The list of medical tests to be conducted is provided in the annexure to this letter. Please note that the said health checkup is a **cashless facility** as per our tie up arrangement. We request you to attend to the health checkup requirement of our employee's spouse and accord your top priority and best resources in this regard. The EC Number and the booking reference number as given in the above table shall be mentioned in the invoice, invariably.

We solicit your co-operation in this regard.

Yours faithfully,

1

Sd/-

Chief General Manager HRM Department Bank of Baroda

(Note: This is a computer generated letter. No Signature required. For any clarification, please contact Mediwheel (Arcofemi Healthcare Limited))



Patient Name	: Mrs. Vijaya Pounikar	Age/Gender	: 56 Y/F
UHID/MR No.	: CKHA.0000065350	OP Visit No	: CKHAOPV95436
Sample Collected on	:	<b>Reported on</b>	: 22-03-2023 12:01
LRN#	: RAD1955932	Specimen	:
<b>Ref Doctor</b>	: SELF		
Emp/Auth/TPA ID	: 48596		

## DEPARTMENT OF RADIOLOGY

## SONO MAMOGRAPHY - SCREENING

Both breast parenchyma shows normal echoanatomy.

No solid / cystic lesion noted.

Visualized vessels appears normal.

No obvious lymphadenopathy noted.

**IMPRESSION:** 

NORMAL STUDY.

Clinical correlation suggested

Dr. SANKET KASLIWAL <u>MBBS DMRE</u> Radiology



/ijaya Pounikar	Age/Gender	: 56 Y/F
.0000065350	OP Visit No	: CKHAOPV95436
	Reported on	: 22-03-2023 10:51
955932	Specimen	:
	.0000065350	.0000065350 OP Visit No Reported on

## DEPARTMENT OF RADIOLOGY

#### **ULTRASOUND - WHOLE ABDOMEN**

**Liver:** It appears normal in size, shape and shows **raised echotexture.** No focal lesion is noted. No e/o IHBR dilatation is seen. Portal vein and CBD appear normal in dimensions at porta hepatis.

Gall bladder: It is well distended. No calculus or sludge noted.

Spleen : It appears normal in size, shape and echotexture. No focal lesion is noted.

Pancreas : It appears normal in size, shape and raised echotexture. No focal lesion / pancreatic ductal dilatation / calcification noted.

**Right kidney** : Normal in size ms 8.8 x 3.9 cms, shape, location with smooth outlines and normal echotexture. CM differentiation is well maintained. No hydronephrosis seen. E/o 3.4 mm non obstructive calculus at lower pole with tiny concretions noted.

Left kidney : Normal in size ms 8.6 x 4.0 cms, shape, location with smooth outlines and normal echotexture. CM differentiation is well maintained. No calculus or hydronephrosis seen.

No retroperitoneal lymphadenopathy is seen. Aorta and I.V.C. appear normal. Urinary bladder: It is partially distended and appears normal. No echoreflective calculus or soft tissue mass noted. Both U-V junction appear normal.

Uterus : post menopausal status.

Visualised bowel loops appear normal.

### **IMPRESSION**:

- Grade I fatty changes in liver.
- Right renal non obstructive calculus.

Clinical correlation suggested.....

(The sonography findings should always be considered in correlation with the clinical and other investigation finding where applicable.) It is only a professional opinion, Not valid for medico legal purpose.

Dr. SANKET KASLIWAL <u>MBBS DMRE</u> Radiology