



Aakriti Labs

3 Mahatma Gandhi Marg, Gandhi Nagar Mod
Tonk Road, Jaipur (Raj.) Ph.: 0141-2710661
www.aakritilabs.com
CIN NO.: U85195RJ2004PTC019563

Kamla

Self

Scaly required

By

X-Tar paste

Ultrasoft toothbrush

Warm saline rinse

Dr. Ashish Manocha

BDS

MED-0001000062



Name : **Ms. KAMLA YADAV**

Age/Gender: 27 Y/Female

Patient ID : 012202260055

BarcodeNo : 10037818

Referred By : Self

Registration No: 24890

Registered : 26/Feb/2022 10:09AM

Analysed : 27/Feb/2022 09:00AM

Reported : 27/Feb/2022 09:00AM

Panel : Medi Wheel (ArcoFemi
Healthcare Ltd)

DIGITAL X-RAY CHEST PA VIEW

Soft tissue shadow and bony cages are normal.

Trachea is central.

Bilateral lung field and both CP angle are clear.

Domes of diaphragm are normally placed.

Transverse diameter of heart appears with normal limits.

IMPRESSION:- NO OBVIOUS ABNORMALITY DETECTED.

*** End Of Report ***




Dr. Neera Mehta
M.B.B.S.,D.M.R.D.
RMCNO.005807/14853

PATIENT NAME: MRS KAMLA YADAV	AGE & SEX: 27Y/Female
REF. BY : MEDI WHEEL	DATE: 26.02.2022

USG: WHOLE ABDOMEN (Female)

- LIVER** : Is normal in size, shape and echogenecity.
The IHBR and hepatic radicals are not dilated.
No evidence of focal echopoor/echorich lesion seen.
Portal vein diameter and Common bile duct normal in size
- GALL** : Is normal in size, shape and echotexture. Walls are smooth and
BLADDER regular with normal thickness. There is no evidence of cholelithiasis.
- PANCREAS**: Is normal in size, shape and echotexture. Pancreatic duct is not dilated.
SPLEEN : Is normal in size, shape and echogenecity. Splenic hilum is not dilated.
- KIDNEYS** : Right Kidney:- Size: 102x37 mm, Left Kidney:- Size: 101x40 mm.
Bilateral Kidneys are normal in size, shape and echotexture,
corticomedullary differentiation is fair and ratio appears normal.
Pelvi calyceal system is normal. No evidence of hydronephrosis/ nephrolithiasis.
- URINARY** : Bladder walls are smooth, regular and normal thickness.
BLADDER : No evidence of mass or stone in bladder lumen.
- UTERUS** : Uterus is anteverted with normal in size shape & echotexture.
Uterine muscular shadows normal echopattern.
Endometrium is normal and centrally placed with size: 2 mm.
No evidence of mass lesion is seen. Size of uterus: 61x43x36 mm.
- ADNEXA** : Both the ovaries are normal in size shape and echotexture.
No mass lesion/ polycystic ovarian cyst is seen.
- SPECIFIC** : No evidence of retroperitoneal mass or free fluid seen in peritoneal cavity.
: NO evidence of lymphadenopathy or mass lesion in retroperitoneum.
: Visualized bowel loop appear normal. Great vessels appear normal.

IMPRESSION: Ultra Sonography findings are suggestive of: **NORMAL STUDY.**


DR NEERA MEHTA
MBBS, DMRD
RMCNO.005807/14853



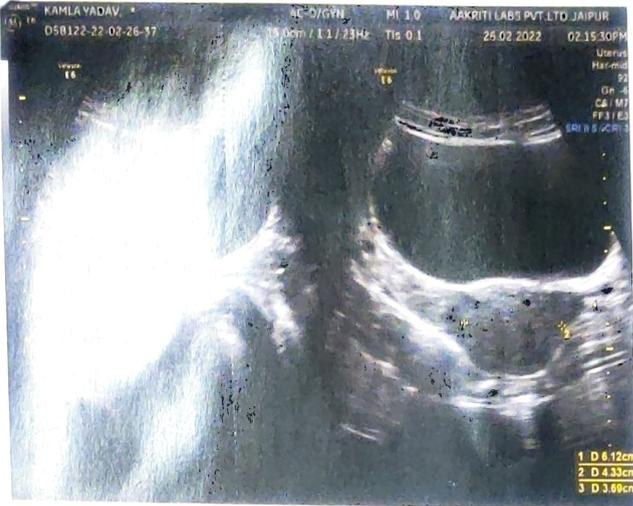

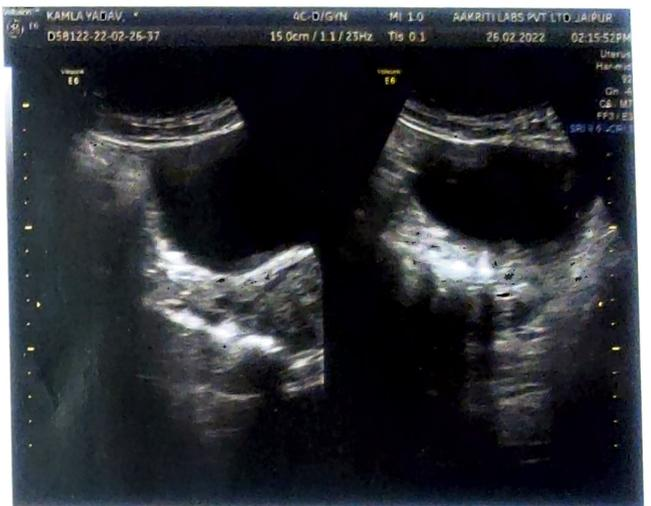

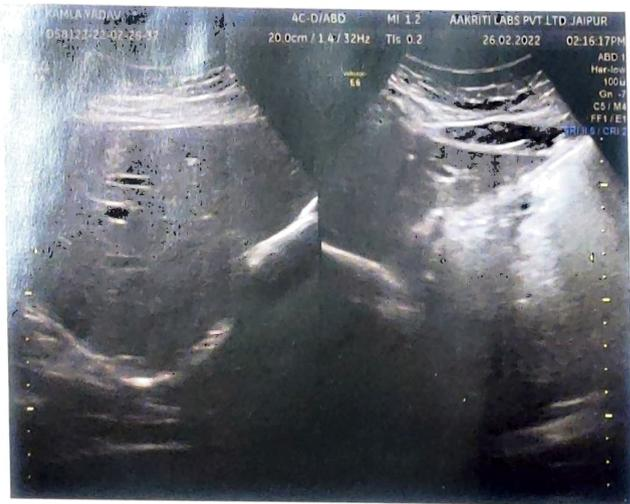

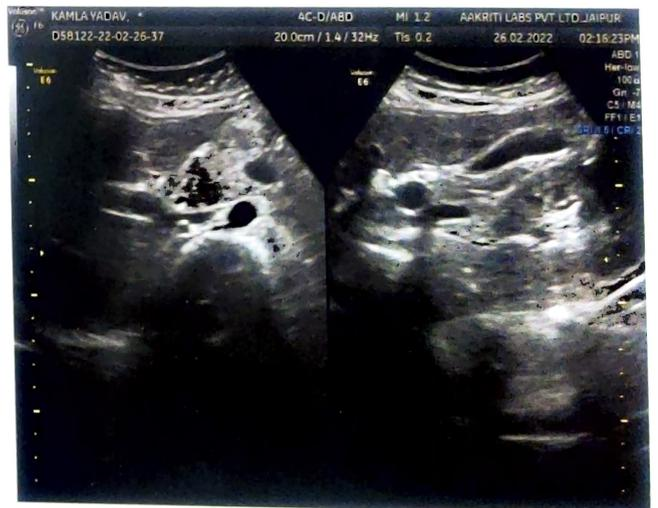

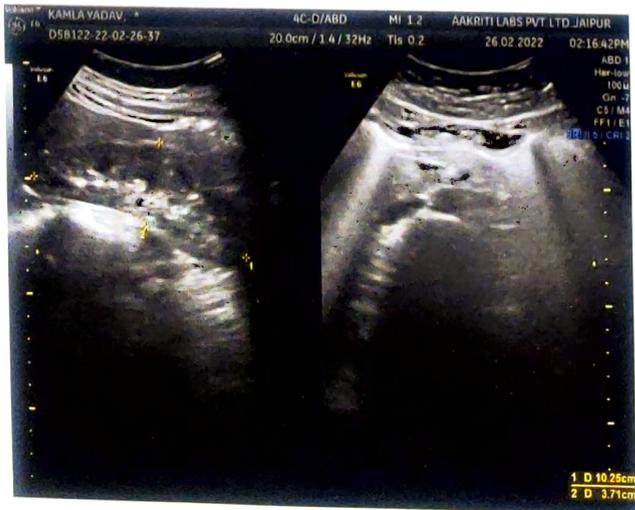

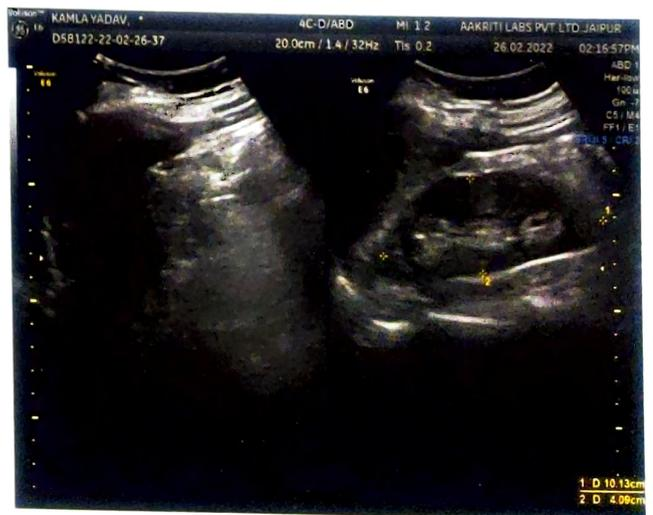

CHIEF MEDICAL & HEALTH OFFICER JAIPUR-I,

CM&HO Campus, Sethi Colony, Jaipur.

Mob. No- 0141-2609792

FORM-B [See Rules 6(2), 6(5) and 8(2)]

CERTIFICATE OF REGISTRATION

1	In exercise of the powers conferred under section 19 (1) of the pre-natal Diagnostic Techniques (Regulation and prevention of Misuse) act, 1994 (57 of 1994), SUB DIVISION APPROPRIATE AUTHORITY (PCPNDT) & CHIEF MEDICAL & HEALTH OFFICER, JAIPUR-I, JAIPUR hereby grants registration to the Ultrasound Clinic*/Imaging Centre* named below for purpose of carrying out genetic counseling/Prenatal diagnostic procedures*/Pre-natal diagnostic test/Ultrasonography under the aforesaid act for a period of five years ending on 20-02-2025	
2	This registration is granted subject to the aforesaid Act and any Contravention thereof shall result in suspension or cancellation of this certificate of registration before the expiry of the said period of five years apart from prosecution.	
3	A-Name and address of the Genetic counseling centre*/Genetic laboratory*/ Genetic clinic/Ultrasound clinic*/Imaging centre.	Aakriti Labs Pvt. Ltd., 03, Mahatma Gandhi Marg, Tonk Road, Jaipur. Mr. Amit Bhargava.
4	B-Pre-natal diagnostic procedures* approved for (Genetic clinic). Non-invasive (i)Ultrasound Invasive (ii)Amniocentesis (iii)Chronic villi biopsy (iv)Foetoscopy (v)Foetal skin or organ biopsy (vi)Cordocentesis (vii)Any other (specify)	Non- Invasive
5	C-Pre-natal diagnostic tests* approved(for Genetic laboratory) (i) Chromosomal studies (ii)Biochemical studies (iii)Molecular studies	Not Approved Wipro GE, Model No- Versima Balance S.No- 6051230 WX0. W
6	D- Any other purpose (please specify)	No
7	Model and make of equipments being used (any change is to be intimated to the appropriate authority rule 13)	1. Wipro GE, Model No- Logic P3, S.No- 56388WS2. Buy Back 2. Wipro GE, Model No- Voluson E6 BT-13, S.No- D58122. 3. Toshiba, Model No- SSA-320A, S.No- E4614036. (Machine Sealed)
8	Registration no. allotted	CM&HO-I/PCPNDT Act/35
9	Period of validity of earlier certificate of registration.(for renewed certificate of registration only)	22-02-2015 to 21-02-2020

Sub Dist. Appropriate Authority (P.C.P.N.D.T.) &
Chief Medical & Health Officer, Jaipur-I
Jaipur

Date :

DISPLAY ONE COPY OF THIS CERTIFICATE AT A CONSPICUOUS PLACE AT THE PLACE OF BUSINESS



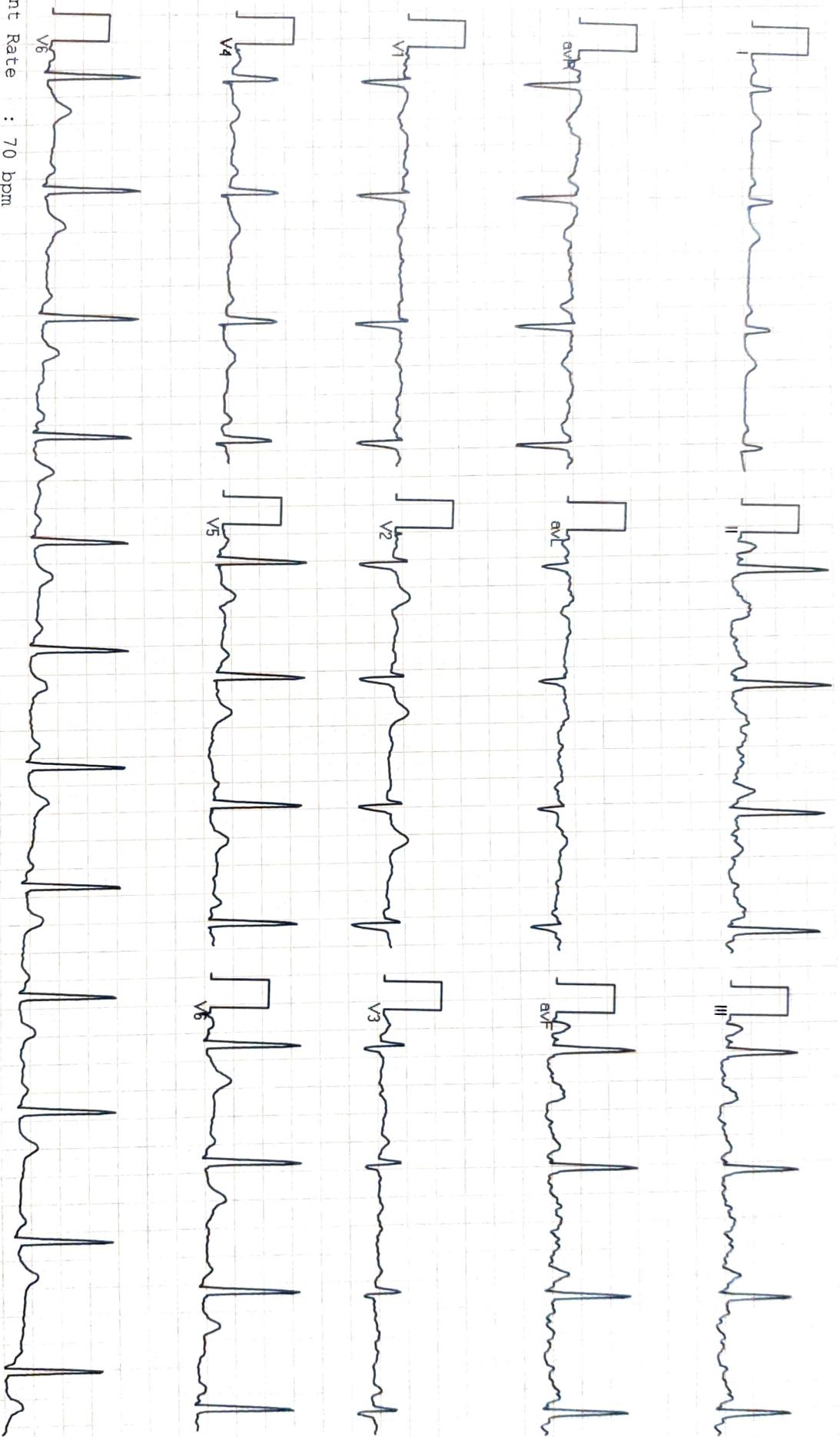

Vent Rate : 70 bpm
PR Interval : 162 ms
QRS Duration: 78 ms
QT/QTc Int : 384/403 ms
P-QRS-T axis: 72.00 • 77.00 • 29.00

TUNZ

Dr. NITIZ GOYAL
M.B.B.S., M.D.
RMC - 0233319
Reported By: DR. NITIZ GOYAL

NAME	MRS KAMLA YADAV	AGE	27Y	SEX	FEMALE
REF BY	MEDIWHEEL	DATE	26/02/2022	REG NO	

ECHOCARDIOGRAM REPORT

WINDOW- POOR/ADEQUATE/GOODVALVE

MITRAL	NORMAL	TRICUSPID	NORMAL
AORTIC	NORMAL	PULMONARY	NORMAL

2D/M-MOD

IVSD mm	7.8	IVSS mm	8.5	AORTA mm	22.0
LVID mm	38.9	LVIS mm	27.4	LA mm	21.0
LVPWD mm	8.8	LVPWS mm	9.1	EF%	60%

CHAMBERS

LA	NORMAL	RA	NORMAL
LV	NORMAL	RV	NORMAL
PERICARDIUM	NORMAL		

DOPPLER STUDY MITRAL

PEAK VELOCITY m/s E/A	1.00/0.55	PEAK GRADIANT MmHg	
MEAN VELOCITY m/s		MEAN GRADIANT MmHg	
MVA cm2 (PLANIMETERY)		MVA cm2 (PHT)	
MR	MILD ECCENTRIC		

AORTIC

PEAK VELOCITY m/s	1.67	PEAK GRADIANT MmHg	
MEAN VELOCITY m/s		MEAN GRADIANT MmHg	
AR			

TRICUSPID

PEAK VELOCITY m/s	0.66	PEAK GRADIANT MmHg	
MEAN VELOCITY m/s		MEAN GRADIANT MmHg	
TR		PASP mmHg	

PULMONARY

PEAK VELOCITY m/s	1.29	PEAK GRADIANT MmHg	
MEAN VELOCITY m/s		MEAN GRADIANT MmHg	
PR		RVEDP mmHg	

IMPRESSION

- NORMAL LV SYSTOLIC & DIASTOLIC FUNCTION
- NO RWMA LVEF 60%
- MILD ECCENTRIC MR
- NORMAL CHAMBER DIMENSIONS
- NORMAL VALVULAR ECHO
- INTACT IAS / IVS
- NO THROMBUS, NO VEGETATION, NORMAL PERICARDIUM.
- IVC NORMAL

CONCLUSION : MILD ECCENTRIC MR, FAIR LV FUNCTION.



