



**Dr. MEHTA .Y**  
 MBBS, DNB (Family Medicine)  
 Senior Consultant Physician  
 Reg. No. : ANP20010000845KTK

Place Label Here  
**Mr Jeyaraj Ratappan**  
**AttB. 0001103681**  
**38/M**  
 If label not available, write Pt. Name, UHID No.,  
 Age, Sex, Date, Name of Treating Physician

Allergies :  NIL.	<b>Fall Risk Assessment</b>		Wt: <u>82.8</u>	Ht: <u>169</u>	T: _____	P: <u>61</u>	BP: <u>115/99</u>
	H/o fall (within 1 year)	Yes No					
Mobility Aid	Yes No						
Gait	Dep. Indet	Pain <u>0</u> /10	<input checked="" type="checkbox"/> Psychological & Social Assessment done				

- ① LDL-C - 190 mg/dl
- ② Mild Hypertension
- ③

Adv

**Medicine Reconciliation Dose & Frequency  
 Advice & Plan**

Rx

1. Tab. ROZAVEL 10 mg after dinner  
 x 3 months

Repeat lipid profile after 3 months

Kindly get this document scanned at the counter for the record purpose

**Signature and Date**





# APOLLO HOSPITALS

**Patient Details**

Date: 08-Oct-22  
 Name: JEYARAJ RAJAPPAN ID: AHB1103681  
 Age: 38 y Sex: M

Time: 11:05:30

Height: 169 cms  
 Weight: 82 Kgs



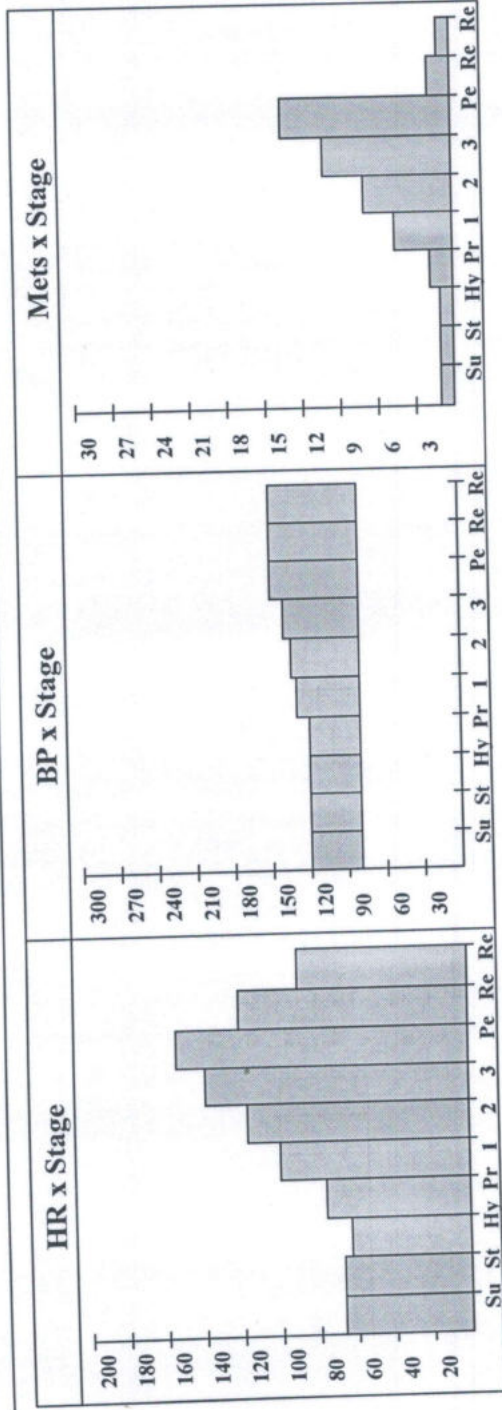

**Interpretation**

GOOD EFFORT TOLERANCE  
 NORMAL HR AND BP RESPONSE  
 NO ANGINA OR ARRHYTHMIAS  
 NO SIGNIFICANT ST-T CHANGES NOTED  
 IMP:- STRESS TEST NEGATIVE FOR INDUCIBLE ISCHAEMIA.

Ref. Doctor: AHC

(Summary Report edited by user)

Doctor: DR K M NAIR

Schiller CS-20 V 1.9

## YOUR CLINICAL TEST RESULTS

**Mr. JEYARAJ RAJAPPAN**

MALE / 38 Yrs / AHB.0001103681 / AHBHC109797

2022 MEDIWHEEL FULL BODY HEALTH CHECK UP MALE BELOW 40 YEARS

Date : 08/10/2022

### HEMOGRAM

Test Name	Result	Unit	Level	Range
Hemoglobin :Oxyhemoglobin method(Photometric measurement)	14.7	g/dL	●	13-17
RBC Count (Impedance)	5.11	x(10) <sup>12</sup> /l	●	4.5 - 5.5
Packed cell volume (Calculated)	43	%	●	40 - 50
MCV (Derived from RBC histogram)	85	fl	●	83 - 101
MCH (Calculated)	29	pg	●	27 - 32
MCHC (Calculated)	34	g/dl	●	31.5 - 34.5
RDW (Calculated)	13.5	%	●	11.60-14.00
Platelet Count (Impedance)	325	x(10) <sup>9</sup> /l	●	150 - 450
WBC Count (Impedance)	6.6	x(10) <sup>9</sup> /l	●	4 - 11
Neutrophils	59	%	●	40 - 80
Lymphocytes	24	%	●	8.6 -23.8
Monocytes	10	%	●	2 - 10
Monocytes	10	%	●	2 - 10
Eosinophils	7 *	%	●	1 - 6
Basophils	0	%	●	0 - 2
ERYTHROCYTE SEDIMENTATION RATE (ESR) (Teflon Capillary Photometry)	8	mm/1st hr	●	Adult Male- 0 - 10

### URINE ROUTINE (CUE)

● Within Normal Range      ● Boderline High/Low      ● Outside Range

## YOUR CLINICAL TEST RESULTS

**Mr. JEYARAJ RAJAPPAN**

MALE / 38 Yrs / AHB.0001103681 / AHBHC109797

2022 MEDIWHEEL FULL BODY HEALTH CHECK UP MALE BELOW 40 YEARS

Date : 08/10/2022

Test Name	Result	Unit	Level	Range
Color :	Yellow			Yellow
Volume :	30	ml		
Appearance	Clear			Clear
pH	5.5			
Specific Gravity	1.015 *		●	1.016 - 1.022
Protein :	NEGATIVE			NEGATIVE
Glucose:	NEGATIVE			NEGATIVE
Ketone	NEGATIVE			NEGATIVE
Bile Salts :	NEGATIVE			NEGATIVE
Bile Pigments:	NEGATIVE			NEGATIVE
Urobilinogen	0.2	E.U./dL	●	0.2 - 1.0
Blood :	NEGATIVE			NEGATIVE
Nitrate:	NEGATIVE			NEGATIVE
Leucocyte Esterases	NEGATIVE			NEGATIVE
RBC	Nil	Cells/hpf		0 - 2
Pus Cells	1-2 /h.p.f	/HPF		0 - 5
Epithelial Cells	Occasional			Occasional - Few

### LIVER FUNCTION TEST (PACKAGE)

Test Name	Result	Unit	Level	Range
ALT(SGPT) - SERUM	19	U/L	●	<= 50
	● Within Normal Range	● Boderline High/Low	● Outside Range	



## YOUR CLINICAL TEST RESULTS

**Mr. JEYARAJ RAJAPPAN**

MALE / 38 Yrs / AHB.0001103681 / AHBHC109797

2022 MEDIWHEEL FULL BODY HEALTH CHECK UP MALE BELOW 40 YEARS

Date : 08/10/2022

Test Name	Result	Unit	Level	Range
GLOBULIN - SERUM - CALCULATED	2.9	g/dL	●	Adult 2.0 - 4.0
ALBUMIN:GLOBULIN (RATIO) - CALCULATED	1.5		●	0.8 - 2.0
ALBUMIN - SERUM	4.4	g/dL	●	Adult- 3.5-5.2

Test Name	Result	Unit	Level	Range
ALKALINE PHOSPHATASE - SERUM	121 *	U/L	●	Adult: 30 - 120

Test Name	Result	Unit	Level	Range
AST (SGOT) - SERUM	20	U/L	●	<= 50

Test Name	Result	Unit	Level	Range
BILIRUBIN, TOTAL - SERUM	0.85	mg/dL	●	0.30-1.20

### NEPHROLOGY RENAL PROFILE (RANDOM)

Test Name	Result	Unit	Level	Range
CHLORIDE - SERUM	104	mmol/L	●	98 - 107

### LIPID PROFILE TEST (PACKAGE)

● Within Normal Range      ◐ Boderline High/Low      ● Outside Range

## YOUR CLINICAL TEST RESULTS

**Mr. JEYARAJ RAJAPPAN**

MALE / 38 Yrs / AHB.0001103681 / AHBHC109797

2022 MEDIWHEEL FULL BODY HEALTH CHECK UP MALE BELOW 40 YEARS

Date : 08/10/2022

Test Name	Result	Unit	Level	Range
Total Cholesterol	254 *	mg/dL	●	"Desirable : <200 Borderline : 200 – 239 High Risk : >239 "

### NEPHROLOGY RENAL PROFILE (RANDOM)

Test Name	Result	Unit	Level	Range
CREATININE - SERUM	1.00	mg/dL	●	Male : 0.9 -1.3

### LIVER FUNCTION TEST (PACKAGE)

Test Name	Result	Unit	Level	Range
GGTP: GAMMA GLUTAMYL TRANSPEPTIDASE - SERUM	33	U/L	●	<= 55

### GLUCOSE - SERUM / PLASMA (FASTING)

Test Name	Result	Unit	Level	Range
Glucose - Plasma (Fasting)	77	mg/dL	●	"Non-Diabetic :<=100 Impaired Fasting Glucose:100-125 Diabetic :>=126 "

### GLUCOSE - SERUM / PLASMA (POST PRANDIAL)

Test Name	Result	Unit	Level	Range
Glucose - Plasma (POST PRANDIAL)	94	mg/dL	●	"Non-Diabetic :<=140 Impaired Glucose Tolerance : 140-199 Diabetic :>=200 "

### NEPHROLOGY RENAL PROFILE (RANDOM)

Test Name	Result	Unit	Level	Range
	● Within Normal Range		● Boderline High/Low	● Outside Range

## YOUR CLINICAL TEST RESULTS

**Mr. JEYARAJ RAJAPPAN**

MALE / 38 Yrs / AHB.0001103681 / AHBHC109797

2022 MEDIWHEEL FULL BODY HEALTH CHECK UP MALE BELOW 40 YEARS

Date : 08/10/2022

GLUCOSE - SERUM / PLASMA (RANDOM/CASUAL)	77	mg/dL	●	70-140
---	----	-------	---	--------

### GLYCOSYLATED HEMOGLOBIN (HBA1C) - WHOLE BLOOD

Test Name	Result	Unit	Level	Range
Glycosylated Hemoglobin (HbA1c)	5.4	%	●	"NON-DIABETICS<=5.6PRE-DIABETIC: 5.7-6.4DIABETIC>=6.5"

### LIPID PROFILE TEST (PACKAGE)

Test Name	Result	Unit	Level	Range
HDL CHOLESTEROL - SERUM	50	mg/dL	●	"Low : <40High: >59"

Test Name	Result	Unit	Level	Range
LDL Cholesterol (Direct LDL)	190 *	mg/dL	●	"Optimal : <100Near/Above Optimal: 100 – 129Borderline High: 130 – 159High: 160 – 189Very High: > 189"

### NEPHROLOGY RENAL PROFILE (RANDOM)

Test Name	Result	Unit	Level	Range
POTASSIUM - SERUM	5.0	mmol/L	●	3.5-5.1

### LIVER FUNCTION TEST (PACKAGE)

Test Name	Result	Unit	Level	Range
PROTEIN TOTAL - SERUM	7.3	g/dL	●	ADULT: 6.0 - 8.5

● Within Normal Range    ● Boderline High/Low    ● Outside Range



## YOUR CLINICAL TEST RESULTS

**Mr. JEYARAJ RAJAPPAN**

MALE / 38 Yrs / AHB.0001103681 / AHBHC109797

2022 MEDIWHEEL FULL BODY HEALTH CHECK UP MALE BELOW 40 YEARS

Date : 08/10/2022

### NEPHROLOGY RENAL PROFILE (RANDOM)

Test Name	Result	Unit	Level	Range
SODIUM - SERUM	135 *	mmol/L	●	135 - 145

### THYROID PROFILE - I(T3,T4 AND TSH)

Test Name	Result	Unit	Level	Range
TOTAL T3: TRI IODOTHYRONINE - SERUM	90.17	ng/dL	●	Adults: 87 - 178

Test Name	Result	Unit	Level	Range
TOTAL T4: THYROXINE - SERUM	8.1	µg/dL	●	5.93 - 13.29

### LIPID PROFILE TEST (PACKAGE)

Test Name	Result	Unit	Level	Range
Triglycerides - Serum	135	mg/dL	●	"Normal: < 150 Borderline High: 150 - 199 High: 200 - 499 Very High: > 499"
TOTAL CHOLESTEROL/HDL CHOLESTEROL RATIO(Calculated)	5.1 *		●	< 5.0

### THYROID PROFILE - I(T3,T4 AND TSH)

Test Name	Result	Unit	Level	Range
THYROID STIMULATING HORMONE [TSH]	3.97	µIU/mL	●	0.34 - 5.6

### NEPHROLOGY RENAL PROFILE (RANDOM)

● Within Normal Range    ● Boderline High/Low    ● Outside Range

## YOUR CLINICAL TEST RESULTS

**Mr. JEYARAJ RAJAPPAN**

MALE / 38 Yrs / AHB.0001103681 / AHBHC109797

2022 MEDIWHEEL FULL BODY HEALTH CHECK UP MALE BELOW 40 YEARS

Date : 08/10/2022

Test Name	Result	Unit	Level	Range
UREA - SERUM	18	mg/dL	●	15 - 45

Test Name	Result	Unit	Level	Range
URIC ACID - SERUM	7.3 *	mg/dL	●	Adult Male: 3.0 - 7.0

### LIPID PROFILE TEST (PACKAGE)

Test Name	Result	Unit	Level	Range
VLDL CHOLESTEROL - SERUM	27	mg/dl	●	Desirable: <30

### LIVER FUNCTION TEST (PACKAGE)

Test Name	Result	Unit	Level	Range
BILIRUBIN DIRECT - SERUM	0.14	mg/dL	●	upto 0.4
BILIRUBIN INDIRECT - SERUM - CALCULATED	0.71	mg/dL	●	0.1 - 1.0

### NEPHROLOGY RENAL PROFILE (RANDOM)

Test Name	Result	Unit	Level	Range
BICARBONATE (HCO <sub>3</sub> ) - SERUM	27		●	Healthy Adults: 22 - 29

● Within Normal Range    ● Boderline High/Low    ● Outside Range

## YOUR CLINICAL TEST RESULTS

**Mr. JEYARAJ RAJAPPAN**

MALE / 38 Yrs / AHB.0001103681 / AHBHC109797

2022 MEDIWHEEL FULL BODY HEALTH CHECK UP MALE BELOW 40 YEARS

Date : 08/10/2022

**INVESTIGATIONS NOT DONE / NOT YET REPORTED / NOT PART OF PACKAGE(LAB,RADIOLOGY & CARDIOLOGY)**

**Haematology**

STOOL ROUTINE

**Blood Bank - 2 Services**

BLOOD GROUPING AND TYPING (ABO and Rh)

**CARDIOLOGY**

ECHO/TMT - OPTIONAL

**Ultrasound Radiology**

ULTRASOUND - WHOLE ABDOMEN

**CARDIOLOGY**

ECG

**X Ray**

X-RAY CHEST PA

● Within Normal Range    ● Boderline High/Low    ● Outside Range



AH-QF-RD-04

**DEPARTMENT OF RADIOLOGY**

<b>Patient's Details</b> :	Mr. JEYARAJ RAJAPPAN				
<b>UHID</b> :	AHB.0001103681	<b>Ward/Bed No.</b> :	M		038Y
<b>I.P.No./Bill No.</b> :	AHBHC109771	<b>Scanned on</b> :			AHC / -
<b>Accession Number</b> :	10601.122106799	<b>Reported On</b> :			08-Oct-2022
<b>Referring Doctor</b> :	Dr. MHC				12:01
					08-Oct-2022

**X-RAY CHEST PA VIEW**

Lung fields appear clear bilaterally with normal bronchovascular markings.

Prominent cardia noted.

Costophrenic angles appear normal on both sides.

Domes of the diaphragm appear normal.

Underlying bony and soft tissue shadows appear normal.



DR. MEDIPALLY MADHUKAR  
REGISTRAR

---END OF THE REPORT---

N.B. : This is only a professional opinion and not the final diagnosis. Radiological investigations are subject to variations due to technical limitations. Hence, correlation with clinical findings and other investigations should be carried out to know true nature of illness.



**DEPARTMENT OF RADIOLOGY**

<b>Patient's Details</b> : Mr. JEYARAJ RAJAPPAN	M   038Y
<b>UHID</b> : AHB.0001103681	<b>Ward/Bed No.</b> : AHC /
<b>I.P.No./Bill No.</b> : AHBHC109771	<b>Scanned on</b> : 08-Oct-2022 10:56
<b>Accession Number</b> : 10601.222087160	<b>Reported On</b> :
<b>Referring Doctor</b> : Dr. MHC	

**ULTRASOUND WHOLE ABDOMEN**

**Clinical Information: - Health checkup.**

Liver appears normal in size, shape and echopattern. No focal parenchymal lesions identified. No evidence of intra/extrahepatic biliary tree dilatation noted. Portal vein appears to be of normal size.

Gall bladder is -Partially distended.

Spleen appears normal in size, shape and echopattern. No focal parenchymal lesions identified.

Pancreas – Head and body appear normal. Tail obscured by bowel gas.

Both kidneys appear normal in size, shape and echopattern. Corticomedullary differentiation appears maintained. No evidence of calculi or hydronephrosis seen on either side.

Urinary bladder is distended and appears normal. No evidence of abnormal wall thickening noted.

Prostate appears normal in size. Normal echopattern noted within the gland

No evidence of ascites or pleural effusion seen.

**Impression:**

*USG study of the abdomen shows no definite abnormality.*

- *Suggested clinical correlation.*

(Enclose reports) LM

  
**DR. SALIM SHAIKH**  
**RADIOLOGIST**

N.B. : This is only a professional opinion and not the final diagnosis. Radiological investigations are subject to variations due to technical limitations. Hence, correlation with clinical findings and other investigations should be carried out to know true nature of illness.



38 Years

Male

Rate 54  
 PR 168  
 QRSD 106  
 QT 417  
 QTc 396  
 --AXIS--  
 P 53  
 QRS 71  
 T 47

AHB 0001103881  
 MR. JEYARAJ RAJAPPAN  
 Age: 38Year(s) Year(s)/Male  
 8 Oct 2022 9:03:28 AM



12 Lead; Standard Placement



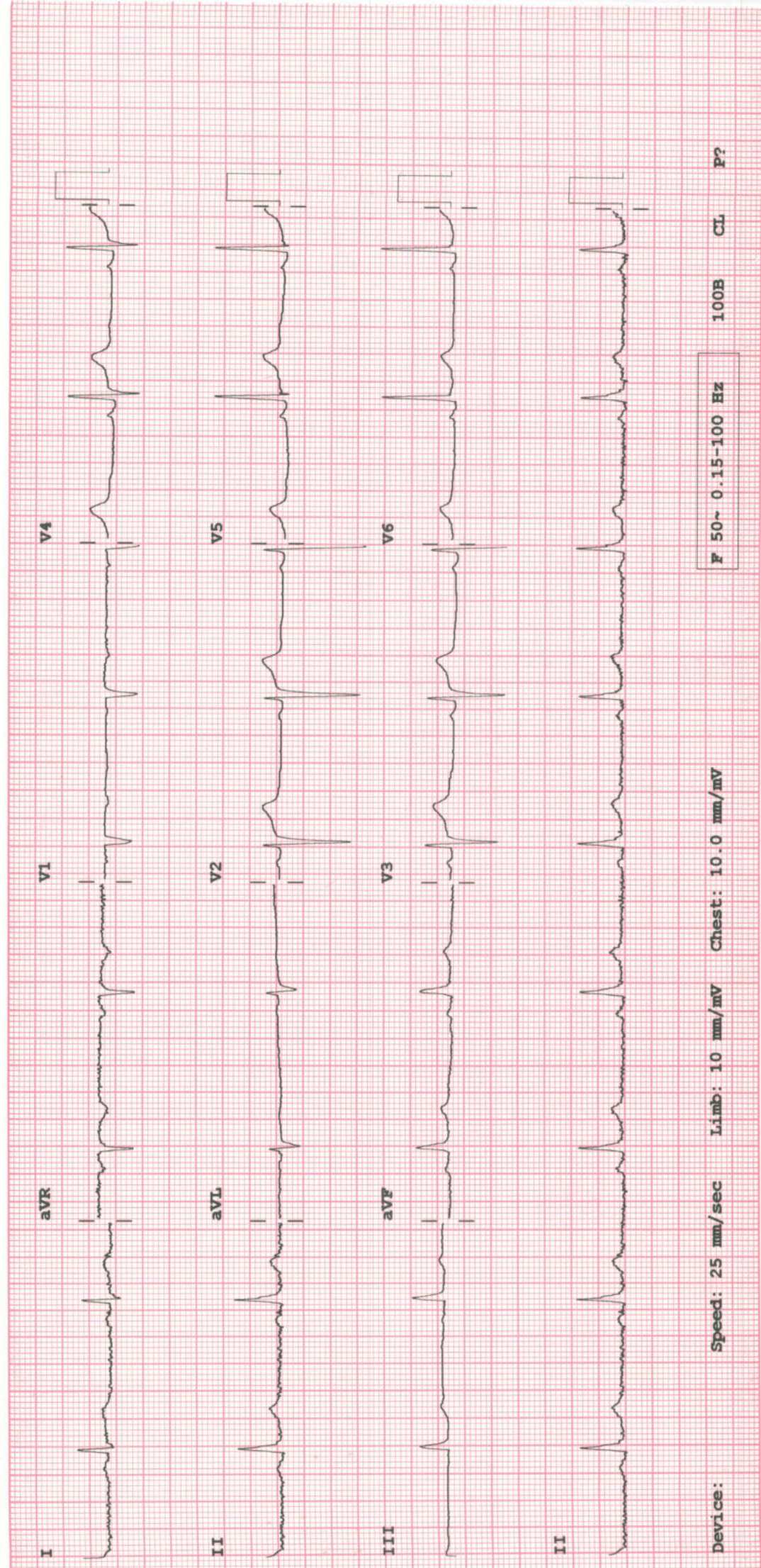

Device: Speed: 25 mm/sec Limb: 10 mm/mV Chest: 10.0 mm/mV F 50~ 0.15-100 Hz 100B CL P?