

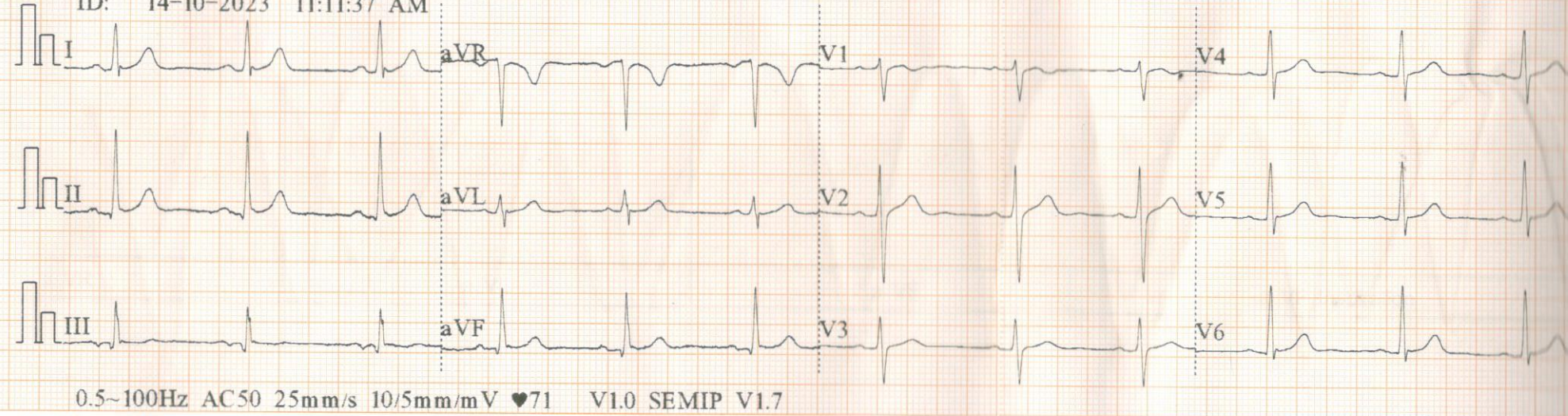
Standard	L I	L II	L III	L III Inspiration
	<p data-bbox="313 590 761 630">ID: 14-10-2023 11:11:37 AM</p>  <p data-bbox="313 1093 1209 1133">0.5~100Hz AC50 25mm/s 10/5mm/mV ♥71 V1.0 SEMIP V1.7</p> <p data-bbox="246 1133 414 1165">ARROW CE</p>			

ID: VIJIL
 Male / mmHg
 28Years / kg
 cm

HR : 70 bpm
 P : 112 ms
 PR : 151 ms
 QRS : 84 ms
 QT/QTc : 350/379 ms
 P/QRS/T : 28/48/31 °
 RV5/SV1 : 1.939/1.028 mV

ARROW CE



within normal limits

Dr. INDUSARATH. S MBBS, MD, DNB
 Reg. No: 41964
 DDRC agilus , Kannur

V1		V3	V4
	V6	Standard	


ഭാരത സർക്കാർ
GOVERNMENT OF INDIA

വിജിൽ കെ സി
 Vijil K C

ജനന വർഷം/Year of Birth: 1995
 പുരുഷൻ / Male

9731 7447 2796

ആധാർ - സാധാരണക്കാരന്റെ അവകാശം



9995421817

[Handwritten Signature]

15-04-1995




ഭാരതീയ സവിശേഷ തിരിച്ചറിയൽ അതോറിറ്റി
UNIQUE IDENTIFICATION AUTHORITY OF INDIA

ആധാർ

മേൽവിലാസം: S/O: ശശി കെ സി
 കാപ്പാട്ടിൽ വീട്, കുന്നോത്ത്
 പട്ടാമ്പുർ, പട്ടാമ്പുർ, കണ്ണൂർ
 കേരളം, 670595

Address: S/O: Sasi K C,
 Kappattil Veedu, Kunnoth,
 Pattannur, Kannur, Pattanur,
 Kerala, 670595

1800 180 1947 help@udal.gov.in www.udal.gov.in P.O. Box No.1947, Bengaluru-560 001

MEDICAL EXAMINATION REPORT (MER)

If the examinee is suffering from an acute life threatening situation, you may be obliged to disclose the result of the medical examination to the examinee.

1. Name of the examinee	:	Mr./Mrs./Ms. <u>VIJIL.K.C</u>
2. Mark of Identification	:	(Mole/Scar/any other (specify location)): <u>on left arm</u>
3. Age/Date of Birth	:	<u>27y, 15-4-1995</u> Gender: <u>F/M</u>
4. Photo ID Checked	:	(Passport/Election Card/PAN Card/Driving Licence/Company ID)

PHYSICAL DETAILS:

a. Height <u>1.71</u> (cms)	b. Weight <u>65</u> (Kgs)	c. Girth of Abdomen <u>85</u> (cms)
d. Pulse Rate (/Min)	e. Blood Pressure:	Systolic <u>120</u> Diastolic <u>80</u>
	1 st Reading	<u>120</u> <u>80</u>
	2 nd Reading	<u>120</u> <u>80</u>

FAMILY HISTORY:

Relation	Age if Living	Health Status	If deceased, age at the time and cause
Father	<u>59</u>	<u>Healthy</u>	
Mother	<u>48</u>	<u>Hypothyroidism</u>	
Brother(s)			
Sister(s)			



HABITS & ADDICTIONS: Does the examinee consume any of the following?

Tobacco in any form	Sedative	Alcohol
<u>No</u>	<u>No</u>	<u>No</u>

PERSONAL HISTORY

- | | |
|---|---|
| a. Are you presently in good health and entirely free from any mental or Physical impairment or deformity. If No, please attach details. <u>Y/N</u> | c. During the last 5 years have you been medically examined, received any advice or treatment or admitted to any hospital? <u>Y/N</u> |
| b. Have you undergone/been advised any surgical procedure? <u>Y/N</u> | d. Have you lost or gained weight in past 12 months? <u>Y/N</u> |

Have you ever suffered from any of the following?

- | | |
|--|---|
| • Psychological Disorders or any kind of disorders of the Nervous System? <u>Y/N</u> | • Any disorder of Gastrointestinal System? <u>Y/N</u> |
| • Any disorders of Respiratory system? <u>Y/N</u> | • Unexplained recurrent or persistent fever, and/or weight loss <u>Y/N</u> |
| • Any Cardiac or Circulatory Disorders? <u>Y/N</u> | • Have you been tested for HIV/HBsAg / HCV before? If yes attach reports <u>Y/N</u> |
| • Enlarged glands or any form of Cancer/Tumour? <u>Y/N</u> | • Are you presently taking medication of any kind? <u>Y/N</u> |
| • Any Musculoskeletal disorder? <u>Y/N</u> | |

• Any disorders of Urinary System?

Y/N

• Any disorder of the Eyes, Ears, Nose, Throat or Mouth & Skin

Y/N

FOR FEMALE CANDIDATES ONLY

a. Is there any history of diseases of breast/genital organs?

Y/N

d. Do you have any history of miscarriage/abortion or MTP

Y/N

b. Is there any history of abnormal PAP Smear/Mammogram/USG of Pelvis or any other tests? (If yes attach reports)

Y/N

e. For Parous Women, were there any complication during pregnancy such as gestational diabetes, hypertension etc

Y/N

c. Do you suspect any disease of Uterus, Cervix or Ovaries?

Y/N

f. Are you now pregnant? If yes, how many months?

Y/N

CONFIDENTIAL COMMENTS FROM MEDICAL EXAMINER

- Was the examinee co-operative? Y/N
- Is there anything about the examinee's health, lifestyle that might affect him/her in the near future with regard to his/her job? Y/N
- Are there any points on which you suggest further information be obtained? Y/N
- Based on your clinical impression, please provide your suggestions and recommendations below;



➤ Do you think he/she is **MEDICALLY FIT** or UNFIT for employment.

medically fit

MEDICAL EXAMINER'S DECLARATION

I hereby confirm that I have examined the above individual after verification of his/her identity and the findings stated above are true and correct to the best of my knowledge.

Name & Signature of the Medical Examiner :

[Handwritten Signature]

Seal of Medical Examiner :

Dr. INDUSARATH. S MBBS, MD, DNB
Reg. No: 41964
DDRC agilus , Kannur

Name & Seal of DDRC SRL Branch :



Date & Time :

14/10/23

DDRC SRL Diagnostics Limited

Corp. Office: DDRC SRL Tower, G- 131, Panampilly Nagar, Ernakulam - 682 036
Ph No. 0484-2318223, 2318222, e-mail: info@ddrcsrl.com, web: www.ddrcsrl.com

Regd. Office: 4th Floor, Prime Square, Plot No.1, Gaiwadi Industrial Estate, S.V. Road, Goregaon (West), Mumbai - 400062.

OPHTHALMOLOGY REPORT

TO WHOM-SO-EVER IT MAY CONCERN

This is to certify that I have examined **Mr. VIJIL . K .C** , 28 years Male on 14.10.2023 and his visual standards are as follows:

	OD	OS
UNCORRECTED DISTANCE VISUAL ACUITY	6/6(P)	6/6(P)
UNCORRECTED NEAR VISUAL ACUITY	N6	N6
BEST CORRECTED VISUAL ACUITY	6/6 , N6	6/6 , N6
COLOUR VISION	NORMAL	NORMAL

NOTE :

- NO HISTORY OF SPECS .
- NO RELEVANT MEDICAL HISTORY .
- NO HISTORY OF ALLERGY .


SHEHZIYA V P
OPTOMETRIST

DATE : 14.10.2023



Name	Mr. VIJIL.K.C	Age/Sex	28/Male
Ref: By:	MEDI WHEEL	Date	14.10.2023

ULTRASOUND SCAN OF ABDOMEN AND PELVIS

(With relevant image copies)

LIVER: Normal in size and echotexture. No e/o focal parenchymal lesions / IHBD. PV, HV & IVC are within normal limits.

GB: Partially distended, normal wall thickness. No e/o calculi/polyps/ pericholecystic collections.

CBD: Normal

PANCREAS: Head and body visualized, and are of normal size and echotexture. No e/o focal/diffuse parenchymal lesions/ductal dilatation/calculi. Tail could not be visualized due to poor acoustic window.

SPLEEN: Normal in size and echotexture. Splenic vein shows normal diameter.

KIDNEYS: Both kidneys are normal in size and echotexture. No e/o calculi/ hydronephrosis/ focal lesions/ perinephric collections.

RIGHT KIDNEY: Measures 103 x 47 mms

LEFT KIDNEY: Measures 106 x 39 mms


UB: Partially distended, shows normal wall thickness. No e/o calculi/ growth/ diverticulae. Both UV junctions are within normal limits.

PROSTATE: 10.5 cc, normal in size and echotexture.

No e/o intraperitoneal free fluid/ abdominal lymphadenopathy /mass lesion.

IMPRESSION:

- **NO SONOLOGICALLY DETECTED ABNORMALITY IN THE ABDOMEN AND PELVIS.**



Dr. P.NIYAZI NASIR
MBBS, DMRD

(Because of technical and technological limitation complete diagnosis cannot be assured on imaging sonography. Clinical correlation, consultation if required repeat imaging required in the event of controversies. This document is not for legal purposes).

Dr. P. NIYAZI NASIR, MBBS, DMRD
 REG. No. 41419
CONSULTANT RADIOLOGIST
DDRC Agilus Pathlabs Limited
KANNUR

PATIENT NAME : MR. VIJIL K C
REF. DOCTOR : DR. MEDIWHEEL
CODE/NAME & ADDRESS : CA00010147 -

 MEDIWHEEL ARCOFEMI HEALTHCARE LIMITED
 F701A, LADO SARAI, NEW DELHI,SOUTH DELHI,
 DELHI,
 SOUTH DELHI 110030
 8800465156

ACCESSION NO : 4053WJ001251
PATIENT ID : VIJIM060419950
CLIENT PATIENT ID:
ABHA NO :
AGE/SEX : 28 Years Male
DRAWN :
RECEIVED : 14/10/2023 09:52:48
REPORTED : 07/12/2023 11:47:18

Test Report Status	Final	Results	Biological Reference Interval	Units
--------------------	-------	---------	-------------------------------	-------

MEDIWHEEL HEALTH CHEKUP BELOW 40(M)TMT
OPHTHAL

OPTHAL COMPLETED

TREADMILL TEST

TREADMILL TEST COMPLETED

PHYSICAL EXAMINATION

PHYSICAL EXAMINATION COMPLETED


DR.INDUSARATH S
CONSULTANT PATHOLOGIST

Page 1 Of 9



View Details



View Report

PERFORMED AT :

DDRC AGILUS PATHLABS LIMITED

 KANNUR
 KERALA, INDIA
 Tel : 93334 93334
 Email : customercare.ddrc@agilus.in

Patient Ref. No. 66600006341929

PATIENT NAME : MR. VIJIL K C

REF. DOCTOR : DR. MEDIWHEEL

CODE/NAME & ADDRESS : CA00010147 -

MEDIWHEEL ARCOFEMI HEALTHCARE LIMITED
F701A, LADO SARAI, NEW DELHI,SOUTH DELHI,
DELHI,
SOUTH DELHI 110030
8800465156ACCESSION NO : **4053WJ001251**

PATIENT ID : VIJIM060419950

CLIENT PATIENT ID:

ABHA NO :

AGE/SEX : 28 Years Male

DRAWN :

RECEIVED : 14/10/2023 09:52:48

REPORTED : 07/12/2023 11:47:18

Test Report Status **Final**

Results

Units

MEDIWHEEL HEALTH CHEKUP BELOW 40(M)TMT**ECG WITH REPORT****REPORT**

COMPLETED

USG ABDOMEN AND PELVIS**REPORT**

COMPLETED

CHEST X-RAY WITH REPORT**REPORT**

COMPLETED

HAEMATOLOGY**MEDIWHEEL HEALTH CHEKUP BELOW 40(M)TMT****GLYCOSYLATED HEMOGLOBIN(HBA1C), EDTA WHOLE BLOOD**

HBA1C	5.8	Normal	: 4.0 -	%
		5.6%.		
		Non-diabetic level	: < 5.7%.	
		Diabetic	: >6.5%	

Glycemic control goal

More stringent goal : < 6.5 %.

General goal : < 7%.

Less stringent goal : < 8%.

Glycemic targets in CKD :-

If eGFR > 60 : < 7%.

If eGFR < 60 : 7 - 8.5%.

MEAN PLASMA GLUCOSE

119.8 High

< 116.0

mg/dL

SREENA A
LAB TECHNOLOGISTDR.INDUSARATH.S , MBBS, MD,
DNB (Reg.No:41964)
CONSULTANT PATHOLOGISTDR.HARI SHANKAR, MBBS MD
(Reg No - TCMC:62092)
HEAD - Biochemistry &
Immunology

View Details



View Report

PERFORMED AT :

DDRC AGILUS PATHLABS LIMITED

KANNUR
KERALA, INDIA
Tel : 93334 93334
Email : customercare.ddrc@agilus.in

Patient Ref. No. 66600006341929

PATIENT NAME : MR. VIJIL K C

REF. DOCTOR : DR. MEDIWHEEL

CODE/NAME & ADDRESS : CA00010147 -

MEDIWHEEL ARCOFEMI HEALTHCARE LIMITED
F701A, LADO SARAI, NEW DELHI,SOUTH DELHI,
DELHI,
SOUTH DELHI 110030
8800465156

ACCESSION NO : 4053WJ001251

PATIENT ID : VIJIM060419950

CLIENT PATIENT ID:

ABHA NO :

AGE/SEX : 28 Years Male

DRAWN :

RECEIVED : 14/10/2023 09:52:48

REPORTED : 07/12/2023 11:47:18

Test Report Status	Final	Results	Units
--------------------	-------	---------	-------

BLOOD COUNTS,EDTA WHOLE BLOOD

HEMOGLOBIN	16.3	13.0 - 17.0	g/dL
RED BLOOD CELL COUNT	5.46	4.5 - 5.5	mil/ μ L
WHITE BLOOD CELL COUNT	5.59	4.0 - 10.0	thou/ μ L
PLATELET COUNT	263	150 - 410	thou/ μ L

RBC AND PLATELET INDICES

HEMATOCRIT	47.2	40 - 50	%
MEAN CORPUSCULAR VOL	86.4	83 - 101	fL
MEAN CORPUSCULAR HGB.	29.8	27.0 - 32.0	pg
MEAN CORPUSCULAR HEMOGLOBIN CONCENTRATION	34.5	31.5 - 34.5	g/dL
RED CELL DISTRIBUTION WIDTH	12.0	11.6 - 14.0	%
MENTZER INDEX	15.8		
MEAN PLATELET VOLUME	8.2	6.8 - 10.9	fL

WBC DIFFERENTIAL COUNT

SEGMENTED NEUTROPHILS	35 Low	40 - 80	%
LYMPHOCYTES	57 High	20 - 40	%
MONOCYTES	2	2 - 10	%
EOSINOPHILS	4	1 - 6	%
BASOPHILS	2	0 - 2	%
ABSOLUTE NEUTROPHIL COUNT	1.96 Low	2.0 - 7.0	thou/ μ L
ABSOLUTE LYMPHOCYTE COUNT	3.19 High	1 - 3	thou/ μ L
ABSOLUTE MONOCYTE COUNT	0.11 Low	0.20 - 1.00	thou/ μ L
ABSOLUTE EOSINOPHIL COUNT	0.22	0.02 - 0.50	thou/ μ L
NEUTROPHIL LYMPHOCYTE RATIO (NLR)	0.6		


SREENA A
LAB TECHNOLOGIST

DR.INDUSARATH.S , MBBS, MD,
DNB (Reg.No:41964)
CONSULTANT PATHOLOGIST

DR.HARI SHANKAR, MBBS MD
(Reg No - TCMC:62092)
HEAD - Biochemistry &
Immunology

Page 3 Of 9



View Details



View Report

PERFORMED AT :

DDRC AGILUS PATHLABS LIMITED

KANNUR
KERALA, INDIA
Tel : 93334 93334
Email : customercare.ddrc@agilus.in

Patient Ref. No. 66600006341929

PATIENT NAME : MR. VIJIL K C

REF. DOCTOR : DR. MEDIWHEEL

CODE/NAME & ADDRESS : CA00010147 -

MEDIWHEEL ARCOFEMI HEALTHCARE LIMITED
F701A, LADO SARAI, NEW DELHI,SOUTH DELHI,
DELHI,
SOUTH DELHI 110030
8800465156ACCESSION NO : **4053WJ001251**

PATIENT ID : VIJIM060419950

CLIENT PATIENT ID:

ABHA NO :

AGE/SEX : 28 Years Male

DRAWN :

RECEIVED : 14/10/2023 09:52:48

REPORTED : 07/12/2023 11:47:18

Test Report Status	Final	Results	Units
--------------------	-------	---------	-------

ERYTHROCYTE SEDIMENTATION RATE (ESR),WHOLE BLOOD

SEDIMENTATION RATE (ESR)	6	0 - 14	mm at 1 hr
--------------------------	---	--------	------------

SUGAR URINE - POST PRANDIAL

SUGAR URINE - POST PRANDIAL	NOT DETECTED	NOT DETECTED
-----------------------------	--------------	--------------

IMMUNOHAEMATOLOGY**MEDIWHEEL HEALTH CHEKUP BELOW 40(M)TMT****ABO GROUP & RH TYPE, EDTA WHOLE BLOOD**

ABO GROUP	TYPE B
RH TYPE	POSITIVE

Interpretation(s)

ABO GROUP & RH TYPE, EDTA WHOLE BLOOD-Blood group is identified by antigens and antibodies present in the blood. Antigens are protein molecules found on the surface of red blood cells. Antibodies are found in plasma. To determine blood group, red cells are mixed with different antibody solutions to give A,B,O or AB.

Disclaimer: "Please note, as the results of previous ABO and Rh group (Blood Group) for pregnant women are not available, please check with the patient records for availability of the same."

The test is performed by both forward as well as reverse grouping methods.

BIO CHEMISTRY**MEDIWHEEL HEALTH CHEKUP BELOW 40(M)TMT****BUN/CREAT RATIO**

BUN/CREAT RATIO	20	5.00 - 15.00
-----------------	----	--------------



DR. HARI SHANKAR, MBBS MD
(Reg No - TCMC:62092)
HEAD - Biochemistry &
Immunology



JINSHA KRISHNAN
LAB TECHNOLOGIST



NIMISHA K
LAB TECHNOLOGIST

Page 4 Of 9



View Details



View Report

PERFORMED AT :

DDRC AGILUS PATHLABS LIMITED

KANNUR
KERALA, INDIA
Tel : 93334 93334
Email : customercare.ddrc@agilus.in



Patient Ref. No. 66600006341929

PATIENT NAME : MR. VIJIL K C

REF. DOCTOR : DR. MEDIWHEEL

CODE/NAME & ADDRESS : CA00010147 -
MEDIWHEEL ARCOFEMI HEALTHCARE LIMITED
F701A, LADO SARAI, NEW DELHI,SOUTH DELHI,
DELHI,
SOUTH DELHI 110030
8800465156

ACCESSION NO : **4053WJ001251**
PATIENT ID : VIJIM060419950
CLIENT PATIENT ID:
ABHA NO :

AGE/SEX : 28 Years Male
DRAWN :
RECEIVED : 14/10/2023 09:52:48
REPORTED : 07/12/2023 11:47:18

Test Report Status	Final	Results	Units
--------------------	-------	---------	-------

CREATININE, SERUM

CREATININE 0.80 18 - 60 yrs : 0.9 - 1.3 mg/dL

GLUCOSE, POST-PRANDIAL, PLASMA

GLUCOSE, POST-PRANDIAL, PLASMA 102 Diabetes Mellitus : > or = 200. mg/dL
Impaired Glucose tolerance/
Prediabetes : 140 - 199.
Hypoglycemia : < 55.

GLUCOSE FASTING,FLUORIDE PLASMA

FBS (FASTING BLOOD SUGAR) 95 Diabetes Mellitus : > or = 126. mg/dL
Impaired fasting Glucose/
Prediabetes : 101 - 125.
Hypoglycemia : < 55.

LIVER FUNCTION TEST WITH GGT

BILIRUBIN, TOTAL 0.40 General Range : < 1.1 mg/dL
BILIRUBIN, DIRECT 0.13 General Range : < 0.3 mg/dL
BILIRUBIN, INDIRECT 0.27 0.00 - 0.90 mg/dL
TOTAL PROTEIN 8.3 Ambulatory : 6.4 - 8.3 g/dL
Recumbant : 6 - 7.8
ALBUMIN 4.9 20-60yrs : 3.5 - 5.2 g/dL
GLOBULIN 3.4 General Range : 2 - 3.5 g/dL
Premature Neonates : 0.29 - 1.04
ALBUMIN/GLOBULIN RATIO 1.4 1.0 - 2.0 RATIO
ASPARTATE AMINOTRANSFERASE (AST/SGOT) 30 Adults : < 40 U/L



DR.HARI SHANKAR, MBBS MD
(Reg No - TCMC:62092)
HEAD - Biochemistry & Immunology



JINSHA KRISHNAN
LAB TECHNOLOGIST



View Details



View Report

PERFORMED AT :
DDRC AGILUS PATHLABS LIMITED

KANNUR
KERALA, INDIA
Tel : 93334 93334
Email : customercare.ddrc@agilus.in



Patient Ref. No. 66600006341929

PATIENT NAME : MR. VIJIL K C		REF. DOCTOR : DR. MEDIWHEEL	
CODE/NAME & ADDRESS : CA00010147 - MEDIWHEEL ARCOFEMI HEALTHCARE LIMITED F701A, LADO SARAI, NEW DELHI,SOUTH DELHI, DELHI, SOUTH DELHI 110030 8800465156	ACCESSION NO : 4053WJ001251	AGE/SEX : 28 Years	Male
	PATIENT ID : VIJIM060419950	DRAWN :	
	CLIENT PATIENT ID :	RECEIVED : 14/10/2023 09:52:48	
	ABHA NO :	REPORTED : 07/12/2023 11:47:18	

Test Report Status	Final	Results	Units
--------------------	-------	---------	-------

ALANINE AMINOTRANSFERASE (ALT/SGPT)	60	Adults : < 45	U/L
ALKALINE PHOSPHATASE	75	Adult(<60yrs) : 40 - 130	U/L
GAMMA GLUTAMYL TRANSFERASE (GGT)	51	Adult(male) : < 60	U/L

TOTAL PROTEIN, SERUM

TOTAL PROTEIN	8.3	Ambulatory : 6.4 - 8.3 Recumbant : 6 - 7.8	g/dL
---------------	-----	---	------

URIC ACID, SERUM

URIC ACID	6.4	Adults : 3.4-7	mg/dL
-----------	-----	----------------	-------

BLOOD UREA NITROGEN (BUN), SERUM

BLOOD UREA NITROGEN	16	Adult(<60 yrs) : 6 to 20	mg/dL
---------------------	----	--------------------------	-------

BIOCHEMISTRY - LIPID

MEDIWHEEL HEALTH CHEKUP BELOW 40(M)TMT

LIPID PROFILE, SERUM

CHOLESTEROL	177	Desirable : < 200 Borderline : 200-239 High : >or= 240	mg/dL
TRIGLYCERIDES	108	Normal : < 150 High : 150-199 Hypertriglyceridemia : 200-499 Very High : > 499	mg/dL
HDL CHOLESTEROL	40	General range : 40-60	mg/dL
LDL CHOLESTEROL, DIRECT	122	Optimum : < 100 Above Optimum : 100-139 Borderline High : 130-159	mg/dL

DR. HARI SHANKAR, MBBS MD
(Reg No - TCMC:62092)
HEAD - Biochemistry & Immunology

JINSHA KRISHNAN
LAB TECHNOLOGIST



View Details



View Report

PERFORMED AT :
DDRC AGILUS PATHLABS LIMITED

KANNUR
KERALA, INDIA
Tel : 93334 93334
Email : customercare.ddrc@agilus.in



Patient Ref. No. 66600006341929

PATIENT NAME : MR. VIJIL K C

REF. DOCTOR : DR. MEDIWHEEL

CODE/NAME & ADDRESS : CA00010147 -
MEDIWHEEL ARCOFEMI HEALTHCARE LIMITED
F701A, LADO SARAI, NEW DELHI,SOUTH DELHI,
DELHI,
SOUTH DELHI 110030
8800465156

ACCESSION NO : **4053WJ001251**
PATIENT ID : VIJIM060419950
CLIENT PATIENT ID:
ABHA NO :

AGE/SEX : 28 Years Male
DRAWN :
RECEIVED : 14/10/2023 09:52:48
REPORTED : 07/12/2023 11:47:18

Test Report Status	Final	Results	Units
NON HDL CHOLESTEROL		137 High	mg/dL
VERY LOW DENSITY LIPOPROTEIN CHOL/HDL RATIO		21.6	mg/dL
LDL/HDL RATIO		3.1 High	

High : 160-189
Very High : >or= 190
Desirable-Less than 130
Above Desirable-130-159
Borderline High-160-189
High-190-219
Very High- >or =220
</= 30.0
3.3 - 4.4 Low Risk
4.5 - 7.0 Average Risk
7.1 - 11.0 Moderate Risk
> 11.0 High Risk
0.5-3 Desirable/Low risk
3.1-6 Borderline/Moderate risk
>6.0 High Risk

SPECIALISED CHEMISTRY - HORMONE

MEDIWHEEL HEALTH CHEKUP BELOW 40(M)TMT

THYROID PANEL, SERUM

T3	117.90	80.0 - 200.0	ng/dL
T4	10.04	5.10 - 14.10	µg/dl
TSH 3RD GENERATION	1.440	21-50 yrs : 0.4 - 4.2	µIU/mL

CLINICAL PATH - URINALYSIS

MEDIWHEEL HEALTH CHEKUP BELOW 40(M)TMT

PHYSICAL EXAMINATION, URINE

COLOR	PALE YELLOW
APPEARANCE	CLEAR



NIMISHA K
LAB TECHNOLOGIST



JINSHA KRISHNAN
LAB TECHNOLOGIST



DR.INDUSARATH S
CONSULTANT PATHOLOGIST



View Details



View Report

Page 7 Of 9

PERFORMED AT :
DDRC AGILUS PATHLABS LIMITED

KANNUR
KERALA, INDIA
Tel : 93334 93334
Email : customercare.ddrc@agilus.in



Patient Ref. No. 66600006341929

PATIENT NAME : MR. VIJIL K C

REF. DOCTOR : DR. MEDIWHEEL

CODE/NAME & ADDRESS : CA00010147 -
MEDIWHEEL ARCOFEMI HEALTHCARE LIMITED
F701A, LADO SARAI, NEW DELHI,SOUTH DELHI,
DELHI,
SOUTH DELHI 110030
8800465156

ACCESSION NO : 4053WJ001251
PATIENT ID : VIJIM060419950
CLIENT PATIENT ID:
ABHA NO :

AGE/SEX : 28 Years Male
DRAWN :
RECEIVED : 14/10/2023 09:52:48
REPORTED : 07/12/2023 11:47:18

Test Report Status	Final	Results	Units
--------------------	-------	---------	-------

CHEMICAL EXAMINATION, URINE

PH	5.0	4.7 - 7.5
SPECIFIC GRAVITY	1.020	1.003 - 1.035
PROTEIN	NOT DETECTED	NOT DETECTED
GLUCOSE	NOT DETECTED	NOT DETECTED
KETONES	NOT DETECTED	NOT DETECTED
BILIRUBIN	NOT DETECTED	NOT DETECTED
UROBILINOGEN	NORMAL	NORMAL

MICROSCOPIC EXAMINATION, URINE

RED BLOOD CELLS	0 - 1	NOT DETECTED	/HPF
WBC	3-5	0-5	/HPF
EPITHELIAL CELLS	DETECTED (OCCASIONAL)	NOT DETECTED	/HPF
CASTS	NOT DETECTED		
CRYSTALS	NOT DETECTED		
BACTERIA	NOT DETECTED	NOT DETECTED	

CLINICAL PATH - STOOL ANALYSIS

MEDIWHEEL HEALTH CHEKUP BELOW 40(M)TMT

PHYSICAL EXAMINATION,STOOL

COLOUR	SAMPLE NOT RECEIVED	
CONSISTENCY	SAMPLE NOT RECEIVED	
MUCUS	SAMPLE NOT RECEIVED	NOT DETECTED
VISIBLE BLOOD	SAMPLE NOT	ABSENT

NIMISHA K
LAB TECHNOLOGIST

SREENA A
LAB TECHNOLOGIST

DR.INDUSARATH S
CONSULTANT PATHOLOGIST



View Details



View Report

PERFORMED AT :
DDRC AGILUS PATHLABS LIMITED

KANNUR
KERALA, INDIA
Tel : 93334 93334
Email : customercare.ddrc@agilus.in



Patient Ref. No. 66600006341929

PATIENT NAME : MR. VIJIL K C

REF. DOCTOR : DR. MEDIWHEEL

CODE/NAME & ADDRESS : CA00010147 -
 MEDIWHEEL ARCOFEMI HEALTHCARE LIMITED
 F701A, LADO SARAI, NEW DELHI,SOUTH DELHI,
 DELHI,
 SOUTH DELHI 110030
 8800465156

ACCESSION NO : 4053WJ001251
PATIENT ID : VIJIM060419950
CLIENT PATIENT ID:
ABHA NO :

AGE/SEX : 28 Years Male
DRAWN :
RECEIVED : 14/10/2023 09:52:48
REPORTED : 07/12/2023 11:47:18

Test Report Status	Final	Results	Units
--------------------	-------	---------	-------

ADULT PARASITE	RECEIVED	SAMPLE NOT RECEIVED	
----------------	----------	---------------------	--

CHEMICAL EXAMINATION,STOOL

STOOL PH	SAMPLE NOT RECEIVED		
OCCULT BLOOD	SAMPLE NOT RECEIVED	NOT DETECTED	

MICROSCOPIC EXAMINATION,STOOL

RED BLOOD CELLS	SAMPLE NOT RECEIVED	NOT DETECTED	/HPF
CYSTS	SAMPLE NOT RECEIVED	NOT DETECTED	
OVA	SAMPLE NOT RECEIVED		
LARVAE	SAMPLE NOT RECEIVED	NOT DETECTED	
TROPHOZOITES	SAMPLE NOT RECEIVED	NOT DETECTED	
REMARK	SAMPLE NOT RECEIVED		

SREENA A
LAB TECHNOLOGIST



View Details



View Report

PERFORMED AT :
 DDRC AGILUS PATHLABS LIMITED

KANNUR
 KERALA, INDIA
 Tel : 93334 93334
 Email : customercare.ddrc@agilus.in



Patient Ref. No. 66600006341929

Name	Mr. VIJIL.K.C	Age/Sex	28/Male
Ref: By:	MEDI WHEEL	Date	14.10.2023

Thanks for referral

CHEST X-RAY – PA VIEW

Trachea is central. Carina and principal bronchi are normal.

Cardio-thoracic ratio is within normal limits.

Both lungs show normal Broncho-vascular markings. No definite focal opacities noted.

No volume loss in either hemithorax.

No definite mediastinal widening or other abnormalities noted.

CP angles, diaphragm, bony cage and soft tissue shadows - not remarkable.

IMPRESSION:

- Normal X-ray chest



**DR. P. NIYAZI NASIR,
MBBS, DMRD**

(Because of technical and technological limitation complete diagnosis cannot be assured on imaging sonography. Clinical correlation, consultation if required repeat imaging required in the event of controversies. This document is not for legal purposes).



Dr. P. NIYAZI NASIR, MBBS, DMRD
 REG. No. 41419
CONSULTANT RADIOLOGIST
 DDRC Agilus Pathlabs Limited
 KANNUR