Chandan Diagnostic Centre, Heera Nagar, Haldwani 1

Age / Gender: 32/Male

Date and Time: 27th Aug 22 9:41 AM

Patient ID: CHL20146192223

Patient Name: AJAY SINGH CHAUHAN ECG



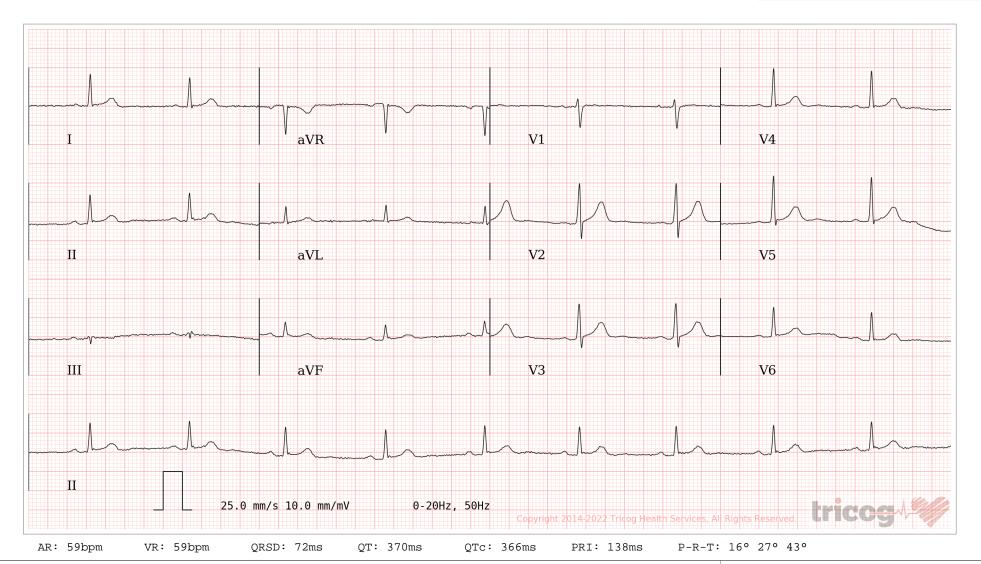

ECG Within Normal Limits: Sinus Bradycardia. Baseline artefacts. Please correlate clinically.

AUTHORIZED BY

ant

Dr. Charit MD, DM: Cardiology

63382

REPORTED BY

Dr Surekha B

Disclaimer: Analysis in this report is based on ECG alone and should only be used as an adjunct to clinical history, symptoms and results of other invasive and non-invasive tests and must be interpreted by a qualified physician.