

Patient's name : VIRAL KAPADIA
Referred by : Self
Date : 01/03/2022
Patient's Id : VK77

Age/Sex : 29 Years/Female
Reg. No : 7512
Mobile : 9033523086
Ref ID. :

Fitness Certificate

GENERAL EXAMINATION

Height (cms) : 155

Weight (kgs) : 59.8

Blood Pressure : 110/70mmHg

Pulse: 92 /Min

No Clubbing/Cynosis/Pallor/Pedel Oedem

Systemic Examination:

Cardio vascular System - S1,S2 Normal, No Murmur

Respiratory system - AEBE

Central Nervous System - No FND

Abdomen - Soft, Non Tender, No Organomegaly



Dr Jinen M Shah
DNB (Medicine)FCCS (USA)

This is an electronically authenticated report.
Note:((LL-Very Low, L-Low, HH-Very High)

Approved On : 01/03/2022 3:35:00 PM
Generated On : 01/03/2022 15:43

 		
नाम Name	Viral Kapadia	 धारक के हस्ताक्षर Signature of Holder
कर्मचारी कोड नं. Employee Code No.	126025	
जारीकर्ता प्राधिकारी Issuing Authority		

Viral Kapadia

9033523086

Age: 29.

Dr. Jinesh M. Shah
 DNB (Medicine) FCCS (USA)
 Reg. No. G-20693

Patient's name : VIRAL KAPADIA	Age/Sex : 29 Years/Female
Referred by : Self	Reg. No : 7512
Date : 01/03/2022	Mobile : 9033523086
Patient's Id : VK77	Ref ID. :

HEMOGRAM REPORT

Performed on 5-Part Fully Auto Hematology Analyzer SIEMENS ADVIA 2120i)

Test	Result	Unit	Biological Reference Interval
Sample Type:	EDTA		
Haemoglobin:	7.5	gm/dL	12.5 - 16.0
Total WBC Count:	6900	/microlitre	4000 - 10500
Platelets Count:	248000	/microlitre	1,50,000 - 4,50,000
Differential Count:			
Neutrophils:	61	%	40-80
Lymphocytes:	35	%	20-40
Eosinophils:	02	%	Upto 6
Monocytes:	02	%	2-10
Basophils:	00	%	<1-2
RBC indices:			
RBC Count:	2.10	*10 ⁶ /microL	3.8 - 4.8
HCT:	23.0	%	36 - 46
MCV:	110	fL	83 - 101
MCH:	35.7	pg	27-32
MCHC:	32.6	%	31.5-34.5
RDW:	22.6	%	11.6 - 14.0
Erythrocytes Sedimentation Rate(ESR): (By AUTO ESR-10, USA)			
ESR 1st Hr:	06	mm	2 - 20 mm in 1Hr.
Thick Smear Preparation:			
Haemoparasite:	Malarial parasites are not seen.		
Peripheral Smear Examination:			
RBCs:	Mild Macrocytic.		
Platelet:	Platelet adequate & normal on smear.		



J. Panchal

Dr. Jaimin Panchal

MBBS, MD(Pathology)

This is an electronically authenticated report.
Note:((LL-Very Low, L-Low, HH-Very High)

Patient's name : VIRAL KAPADIA
Referred by : Self
Date : 01/03/2022
Patient's Id : VK77

Age/Sex : 29 Years/Female
Reg. No : 7512
Mobile : 9033523086
Ref ID. :

Approved On : 01/03/2022 3:00:00 PM
Generated On : 01/03/2022 15:11



Patient's name : VIRAL KAPADIA
Referred by : Self
Date : 01/03/2022
Patient's Id : VK77

Age/Sex : 29 Years/Female
Reg. No : 7512
Mobile : 9033523086
Ref ID. :

BLOOD GROUP

Sample Type: EDTA
ABO Group : "A"
Rh Type : Positive

BLOOD GLUCOSE LEVEL

Test	Result	Unit	Biological Reference Interval
Sample Type:	Flouride		
Fasting Blood Glucose (Hexokinase)	82.2	mg/dl	70-110
Collection Time:			
Post Prandial Blood Glucose (2 Hrs) (Hexokinase)	86.0	mg/dl	80-140

Tests Performed on Fully Auto DRY Chemistry Analyzer VITROS-250

J. Panchal

Dr. Jaimin Panchal

MBBS,MD(Pathology)

-----End of Report-----

This is an electronically authenticated report.

Note:((LL-Very Low, L-Low, HH-Very High)

Approved On : 01/03/2022 3:00:00 PM

Generated On : 01/03/2022 15:11



Patient's name : VIRAL KAPADIA
Referred by : Self
Date : 01/03/2022
Patient's Id : VK77

Age/Sex : 29 Years/Female
Reg. No : 7512
Mobile : 9033523086
Ref ID. :

LIPID PROFILE

(Performed on Semi Auto Chemistry Analyzer BeneSphera)

Test	Result	Unit	Biological Reference Interval
Sample Type: Fasting Serum			
S.Cholesterol (Oxidase Peroxidase)	170	mg/dL	< 200 Desirable 200-239 Boderline High > 240 High
S.HDLC (Direct) (Phosphotungsstic Acid)	48.7	mg/dL	< 40 Low > 60 High
S.Triglyceride (GPO-POD)	100.9	mg/dL	< 150 mg/dl Normal 150-199 Boderline High 200-499 High > 500 Very High
S.VLDL (Calculated)	20.18	mg/dL	10-40 Normal
S.LDLC (Calculated)	101.12	mg/dL	< 100 Optimal 100-129 Near to above optimal 130-159 Boderline high 160-189 High >190 Very High
S.Cholesterol / HDLC Ratio (Calculated)	3.49		< 4 Normal 4-6 Borderline 6-8 Risklevel > 8 High Risk
S.LDLC / HDLC Ratio (Calculated)	2.08		< 3 Normal 3-4 Borderline 4-6 Risk Level > 6 High Risk
Cholesterol / HDLC Ratio (Calculated)	3.49		< 3.5 Normal
Triglyceride / HDLC Ratio (Calculated)	2.07		< 2 Normal > 4 Risk Level > 6 High Risk
Non HDLC (Calculated)	121.3		< 130 Normal 130 - 159 Near Normal 160 - 189 Borderline 190 - 219 Risklevel > 220 High Risk

J.Panchal

Dr. Jaimin Panchal

MBBS,MD(Pathology)

End of Report

This is an electronically authenticated report.
Note:(LL-Very Low, L-Low, HH-Very High)

Approved On : 01/03/2022 2:59:00 PM
Generated On : 01/03/2022 15:11



'B' Block, Mondeal Business Park, Near Gurudwara, Bodakdev, S.G. Highway, Ahmedabad-380054, Gujarat.

Patient's name : VIRAL KAPADIA
Referred by : Self
Date : 01/03/2022
Patient's Id : VK77

Age/Sex : 29 Years/Female
Reg. No : 7512
Mobile : 9033523086
Ref ID. :

LIVER FUNCTION TEST

(Performed on Fully Auto DRY Chemistry Analyzer VITROS-250)

Test	Result	Unit	Biological Reference Interval
Sample Type: Serum			
S.Bilirubin			
Total Bilirubin (Azobilirubin)	3.06	mg/dl	0 - 1.2
Conjugated Bilirubin (Dual Wavelength spectrophotometric)	0.83	mg/dl	0 - 0.4
Unconjugated Bilirubin (Dual Wavelength spectrophotometric)	2.23	mg/dl	0.0 - 1.1
S.G.P.T. (ALT) (Kinetic with Pyridoxal 5-Phosphate)	58.7	IU/L	0 - 49
S.G.O.T. (AST) (Kinetic with Pyridoxal 5-Phosphate)	101.4	IU/L	Up to 46
S.ALP (Alkaline Phosphatase) (4-Nitrophenyl phosphate)	99.3	U/L	64 - 306
S.Protein			
Total Protein (Biuret)	7.02	gm/dl	6.3 - 8.2
Albumin (BCG)	5.06	gm/dl	3.5 - 5.2
Globulin (Calculated)	1.96	gm/dl	1.9 - 3.5
Albumin Globulin Ratio	2.58		
S.GammaGT (L-Gamma Glutamyl-4-Nitroanalide)	49.3	IU/L	12-43

SERUM LDH LEVEL

Test	Result	Unit	Biological Reference Interval
Sample Type: Serum			
LDH Activity (Lactate Dehydrogenase): Pyruvate to lactate Kinetic Method	4591.96	U/L	120 - 246

#Tests Performed on Fully Auto DRY Chemistry Analyzer VITROS-250



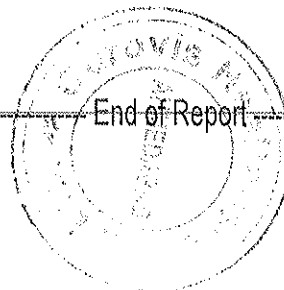

J. Panchal

Dr. Jaimin Panchal

MBBS,MD(Pathology)

This is an electronically authenticated report.
Note:(LL-Very Low, L-Low, HH-Very High)

Approved On : 01/03/2022 3:00:00 PM
Generated On : 01/03/2022 15:11

'B' Block, Mondeal Business Park, Near Gurudwara, Bodakdev, S.G. Highway, Ahmedabad-380054, Gujarat.

Patient's name : VIRAL KAPADIA
Referred by : Self
Date : 01/03/2022
Patient's Id : VK77

Age/Sex : 29 Years/Female
Reg. No : 7512
Mobile : 9033523086
Ref ID. :

RENAL FUNCTION TEST

(Performed on Fully Auto DRY Chemistry Analyzer VITROS-250)

Test	Result	Unit	Biological Reference Interval
Sample Type: Serum			
S.Urea (Urease with indicator dye)	13.3	mg/dl	Male: 19.6-43.6 Female: 15.2-37.0
S.Creatinine (Enzymatic)	0.42	mg/dL	0.55 - 1.30
S.Uric Acid (Uricase)	2.65	mg/dL	Male: 3.5-8.5 Female: 2.5-6.2

J. Panchal

Dr. Jaimin Panchal

MBBS,MD(Pathology)

-----End of Report-----

This is an electronically authenticated report.
Note:(LL-Very Low, L-Low, HH-Very High)

Approved On : 01/03/2022 2:59:00 PM
Generated On : 01/03/2022 15:12



Patient's name : VIRAL KAPADIA
Referred by : Self
Date : 01/03/2022
Patient's Id : VK77

Age/Sex : 29 Years/Female
Reg. No : 7512
Mobile : 9033523086
Ref ID. :

URINE ROUTINE ANALYSIS

Sample Type: Fresh Urine

Physical Examination

(Naked Eye Observation)

	Result	Biological Ref. Value
Amount	20 ml	>10 ml
Colour	Pale Yellow	Pale Yellow
Appearance	Clear	Clear

Chemical Examination

pH (Dip stick)	8.0	4.5-8.0
Specific Gravity (Bromothymol Blue)	1.000	1.002-1.030
Albumin (Tetrabromophenol)	Absent	Absent
Glucose (Specific Glucose Oxidase/Peroxidase)	Absent	Absent
Bilirubin (Azo-coupling reaction)	Absent	Absent
Acetone (Sodium Nitroprusside Reaction)	Absent	Absent
Urobilinogen (Modified Ehrlich Reaction)	Absent	Absent
Nitrites (Diazotization Reaction)	Absent	Absent

Microscopic Examination

(After centrifugation at 1500 RPM for 10min./hpf)

Pus Cells(WBCs)	1-2	Absent
Red Blood Cells(RBCs)	2-3	Absent
Epithelial cells	Occasional	
T.Vaginals	Absent	Absent
Spermatozoa	Absent	Absent
Casts	Absent	Absent
Crystals	Absent	Absent
Amorphous Material	Absent	Absent

J. Panchal

Dr. Jaimin Panchal

MBBS,MD(Pathology)

End of Report

This is an electronically authenticated report.

Note:((LL-Very Low, L-Low, HH-Very High)

Approved On : 01/03/2022 2:59:00 PM

Generated On : 01/03/2022 15:11



'B' Block, Mondeal Business Park, Near Gurudwara, Bodakdev, S.G. Highway, Ahmedabad-380054, Gujarat.

Patient's name : VIRAL KAPADIA	Age/Sex : 29 Years/Female
Referred by : Self	Reg. No : 7512
Date : 01/03/2022	Mobile : 9033523086
Patient's Id : VK77	Ref ID. :

Electrocardiogram

Findings

Normal Sinus Rhythm.

Within Normal Limit.

----- End of Report -----

This is an electronically authenticated report.
Note:((LL-Very Low, L-Low, HH-Very High)

Approved On : 01/03/2022 3:35:00 PM
Generated On : 01/03/2022 15:44




Dr Jinen M Shah
DNB (Medicine)FCCS (USA)

Viral
Kapadia
27
29 years / 60 kg
Female

HR 92/min
Raxis: P 51°
Intervals: QRS 39°
RR 655 ms T 27°
P 98 ms
PR 120 ms P (II) 0.13 mV
QRS 68 ms S (V1) -0.69 mV
QT 344 ms R (V5) 1.00 mV
QTc 430 ms Sokol. 1.69 mV
(Bazett)
10 mm/mV



10 mm/mV
25 mm/s

SCHILLER

0.05=25 Hz FS0 SSF 585 01.03.2022 11:42:19

CURIOUS HEALTHCARE

W. P. S. S. S.

Part No. 2157017M
AI-102plus 1.24 C

Patient's name : VIRAL KAPADIA	Age/Sex : 29 Years/Female
Referred by : Self	Reg. No : 7512
Date : 01/03/2022	Mobile : 9033523086
Patient's Id : VK77	Ref ID. :

2D Echo Colour Doppler

OBSERVATION:

2 D Echo and color flow studies were done in long and short axis, apical and Sub coastal views.

1. Normal LV size. No RWMA at rest.
2. Normal RV and RA. No Concentric LVH.
3. All Four valves are structurally normal.
4. Good LV systolic function. LVEF = 60%.
5. Normal LV Compliance.
6. Trivial TR. Mild MR. No AR.
7. Mild PAH. RVSP = 38 mmHG.
8. Intact IAS and IVS.
9. No Clot, No Vegetation.
10. No pericardial effusion.

CONCLUSION

1. Normal LV size with Good LV systolic function.
2. No Concentric LVH . Normal LV Compliance
3. Trivial TR with Mild PAH. Mild MR. No AR
4. No RWMA at rest.

This echo doesn't rule out any kind of congenital cardiac anomalies.



This is an electronically authenticated report.
Note: (LL-Very Low, L-Low, HH-Very High)


Dr Jinen M Shah
DNB (Medicine) FCCS (USA)

Approved On : 01/03/2022 3:35:00 PM
Generated On : 01/03/2022 15:44

Patient's name : VIRAL KAPADIA	Age/Sex : 29 Years/Female
Referred by : Self	Reg. No : 7512
Date : 01/03/2022	Mobile : 9033523086
Patient's Id : VK77	Ref ID. :

X RAY CHEST PA

Both lung fields appear clear.

No evidence of any active infiltrations or consolidation.

Cardiac size appears within normal limits.

Both costo-phrenic angles appear free of fluid.

Both domes of diaphragm appear normal.

COMMENT: No significant abnormality is detected.

----- End of Report -----

Atul Patel

Dr. Atul Patel

MD Radio-Dignosis

This is an electronically authenticated report.

Note:((LL-Very Low, L-Low, HH-Very High)

Approved On : 01/03/2022 4:04:00 PM

Generated On : 01/03/2022 16:04



Patient's name : VIRAL KAPADIA
Referred by : Self
Date : 01/03/2022
Patient's Id : VK77

Age/Sex : 29 Years/Female
Reg. No : 7512
Mobile : 9033523086
Ref ID. :

USG ABDOMEN

Liver appears normal in size , show homogenous parenchymal echo. No evidence of focal solid or cystic lesion seen. No evidence of dilatation of intra-hepatic biliary or portal radicals. PV is normal in caliber.

Gall bladder is normally distended. No evidence of calculus or mass seen. Gall bladder wall thickness appears normal.

Pancreas Visualized portion appears normal in size and echopattern. No evidence of focal lesions.

Spleen appears normal in size & echopattern. No evidence of focal lesions.

Both kidney are normal in size, shape and position. C.M. differentiation on both sides is maintained. No evidence of hydronephrosis, calculus or solid mass seen.

Urinary bladder contour is normal, no calculus or wall thickening seen.

Uterus appears normal. No adnexal mass is seen.

No evidence of free fluid in peritoneal cavity.

No evidence of para-aortic lymph adenopathy.

No evidence of dilated small bowel loops,

COMMENTS :

Normal study.

----- End of Report -----

Atul Patel

Dr. Atul Patel

MD Radio-Dignosis

This is an electronically authenticated report.

Note:((LL-Very Low, L-Low, HH-Very High)

Approved On : 01/03/2022 4:04:00 PM

Generated On : 01/03/2022 16:04



Patient's name : VIRAL KAPADIA
Referred by : Self
Date : 01/03/2022
Patient's Id : VK77

Age/Sex : 29 Years/Female
Reg. No : 7512
Mobile : 9033523086
Ref ID. :

Eye Check - Up

RIGHT EYE

SP: +0.25
CY: -3.50
AX: 26

LEFT EYE

SP: +0.25
CY: -2.50
AX: 166

	Without Glasses	With Glasses
Right Eye	6/9	6/5
Left Eye	6/9	6/5

Near Vision: Right Eye -N/6, Left Eye - N/6

Fundus Examination: Within Normal Limits.

Colour Vision: Normal

Comments: Normal

Dr.Kejal Patel
MB,DO(Ophth)

Approved On : 01/03/2022 3:15:00 PM

Generated On : 01/03/2022 15:44

CLIENT NAME: - VIRAL KAPADIA.

AGE:- 29Y/ F

DATE:- 01/03/2022.

AUDIOGRAM



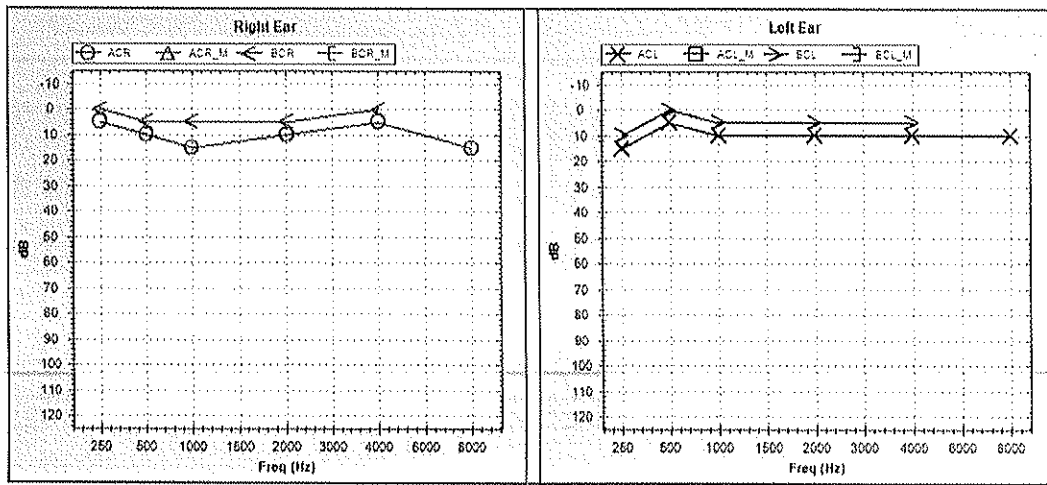

EAR	MODE	Air Conduction		Bone Conduction		Colour Code	Threshold In dB	RIGHT	LEFT
		Masked	UnMasked	Masked	UnMasked				
LEFT		□	×	⌋	>	Blue	AIR CONDUCTION	10.5	10.5
RIGHT		△	○	⌈	<	Red	BONE CONDUCTION		
NO RESPONSE : Add ↓ below the respective symbols							SPEECH		

Comments:-

Bilateral Hearing Sensitivity Within Normal Limits.

