

HEALTH CHECKUP REPORT

Patient Name: MR. VK HADA

Age/Gender: 49/M

Reg. No: 387703

Package: MEDIWHEEL

DATE: 31/10/2022

COMPLAINTS (IF ANY):

- Asymptomatic

HISTORY OF HEALTH STATUS: No

PRESENT MEDICATIONS: No

HYPERSENSITIVITY TO ANY DRUG: No

PERSONAL HISTORY:

- Bowel : Regular
- Micturition : Normal
- Sleep : Adequate
- Appetite : Adequate

Diet : Veg
Habits : No
Physical Activity/Exercise: Walking

HISTORY OF ILLNESS (WITH PAST MEDICATIONS): NO

FAMILY HISTORY: NO

VITAL SIGNS:

- Height : 170cms
- Weight : 74 Kgs

Pulse : 90/min.
B.P: 178/108mmHg

FOR OFFICE USE ONLY

PHYSICIAN CONSULTATION:

1) Recommendations

- Healthy life style

(Dr. AMIT PATEL)

OPHTHALMO CONSULTATION:

	RE	LE
Best corrected visual acuity	6/6	6/6

Please take regular medicine as prescribed by the Doctor. (If given)

FOR OFFICE USE ONLY



Dr. Amit H. Patel

MD (Chest), DTCD

Consultant Pulmonologist

(Specialist in Respiratory Diseases, Fiberoptic Bronchoscopy,
Critical Pulmonary Medicine & Sleep Disorders)

Reg. No. : G-8980

For Emergency: +91-9824310150

Email : amit.patel@cimshospital.org

Name : V. K. Huder

Age : 69 yrs Weight: 76 kg

Past History : Know to not taking any medicines

History of Addiction :

Nil

3/10/22

Occupation : Bank of Baroda

Ach

Family History : NAD

① > TAB LOSAR H (50)
1-0-0
2/3/25

Sub Amit Patel

No any complains

T(2) P-90mm BP-178/108mmHg

2s - clear

vs f s i s 2 w a

FOR OPD CONSULTATION ONLY



Reg. No : CIMS/A/2022/387703	VisitNo : HC/311022/42 [HCV]
Patient Name : MR. V K HADA	Age(Y-M-D)/Sex : 49 Y 5 M 16 D. / Male
Referring Doctor : Dr. CIMS DOCTOR	Doctor :
Ward/Room :	Bed :

ORDI/311022/762 Lab No : 2022161417 LSN : 930089 (Whole Blood) Sample Quality : Normal
 Collection Time : 31/10/2022 11:00:02 Arrival : 31/10/2022 12:02:03 Validation Time : 31/10/2022 2:12:57PM

	Result	Unit	Reference Range
CBC With ESR			
TOTAL COUNT			
Hemoglobin <i>(SLS Hemoglobin Detection method)</i>	14.5	g/dl	13.5 - 18.0 g/dl
Total RBC Count <i>(Hydro Dynamic Focusing Method)</i>	5.18	mill/Cmm	4.7 - 6.0 mill/Cmm
HCT <i>(Hydro Dynamic Focusing Method)</i>	41.9	%	42 - 52 %
Total WBC Count <i>(Flow Cytometry)</i>	8110	/Cmm	4000 - 10500 /Cmm
Platelet Count <i>(Hydro Dynamic Focusing Method)</i>	313000	/Cmm	150000 - 450000 /Cmm
DIFFERENTIAL COUNT (by Flow Cytometry)			
Polymorphs	52	%	40 - 70 %
Lymphocytes	34	%	22 - 45 %
Eosinophils	06	%	01 - 04 %
Monocytes	08	%	01 - 06 %
Basophils	00	%	00 - 01 %
Immature Granulocytes	00	%	0 - 2 %
Smear Study			

RBCs are Normochromic & Normocytic.
 Platelets are adequate in number.
 Malarial Parasites are not seen.
 No Premature cells are seen.

BLOOD INDICES (by Calculated Method)

M.C.V	80.9	fl	78 - 100 fl
M.C.H	28.0	pg	27 - 31 pg
M.C.H.C.	34.6	gm/dl	32 - 36 gm/dl
RDW-CV	13.20	%	11.5 - 14.0 %

ESR (Red Cell Aggregation)

After One Hour 8 mm 0 - 10 mm

Blood Group Rh
ABO "A"

Dr. Manisha Shah
MD (Path & Bact)
Consultant Pathologist
Reg. No. : G-15496

Dr. Jitendra Nayak
MD (Path)
Consultant Pathologist
Reg. No. : G-14786


Dr. Kazumi Gondalia
 M.D. (Path)
 Consultant Pathologist
 Reg. No. : G-21729



Reg. No : CIMS/A/2022/387703	VisitNo : HC/311022/42 [HCV]
Patient Name : MR. V K HADA	Age(Y-M-D)/Sex : 49 Y 5 M 16 D. / Male
Referring Doctor : Dr. CIMS DOCTOR	Doctor :
Ward/Room :	Bod :

ORD/311022/762 Lab No : 2022161417 LSN : 930089 (Whole Blood) Sample Quality : Normal
 Collection Time : 31/10/2022 11:00:02 Arrival : 31/10/2022 12:02:03 Validation Time : 31/10/2022 2:12:59PM

Rh POSITIVE

HbA1c (Glycosylated Haemoglobin)

TEST	4.88	%	4.8-5.9% Normal
HbA1c (Glyco Hb)			5.9-7.0% Good diabetic control
(Immuno Turbidimetric)			7.0-10.0% Fair diabetic control
			>10.0% Poor diabetic control

Mean Plasma Glucose	96.5	mg/dL	80 - 140 mg/dL
---------------------	------	-------	----------------

*** END OF REPORT ***

FOR PATHOLOGY REPORTS ONLY

Dr. Manisha Shah
MD (Path & Bact)
Consultant Pathologist
Reg. No. : G-15496

Dr. Jitendra Nayak
MD (Path)
Consultant Pathologist
Reg. No. : G-14786


Dr. Kazumi Gondalia
M.D. (Path)
Consultant Pathologist
Reg. No. : G-21729



Reg. No : CIMS/A/2022/387703
 Patient Name : MR. V K HADA
 Referring Doctor : Dr. CIMS DOCTOR
 Ward/Room :

VisitNo : : HC/311022/42 [HCV]
 Age(Y-M-D)/Sex : 49 Y 5 M 16 D. / Male
 Doctor :
 Bed :

ORD/311022/762 Lab No : 2022161418 LSN : 930089 (SERUM) Sample Quality : Normal
 Collection Time : 31/10/2022 11:00:02 Arrival : 31/10/2022 12:02:03 Validation Time: 31/10/2022 1:58:36PM

Liver Function Test

	<u>Result</u>	<u>Unit</u>	<u>Reference Range</u>
Alkaline Phosphatase (PNPP, AMP Buffer Method, Colorimetric)	62.5	U/L	40 - 129 U/L
Billirubin			
Total Billirubin (Diazospecial Iazonium Iron with Blank)	0.67	mg/dL	0.0 - 1.0 mg/dL
Direct Billirubin (Diazo, (Evelyn Malloy) with Blank)	0.25	mg/dL	0.0 - 0.2 mg/dL
Indirect Billirubin (Calculated from Total and Direct Billirubin)	0.42	mg/dL	0.0 - 0.8 mg/dL
SGPT (ALT) (IFCC without pyridoxal phosphate)	19.9	U/L	0 - 41 U/L
SGOT (AST) (IFCC without pyridoxal 5 phosphate)	18.6	U/L	0 - 40 U/L
Total Protein			
Total Proteins (Biuret Method)	8.01	gm/dl	6.4 - 8.3 gm/dl
Albumin (Bromocresol Green Colorimetric)	4.6	gm/dl	3.97 - 4.95 gm/dl
Globulin	3.41	gm/dl	2.2 - 3.5 gm/dl
A/G Ratio	1.35		0.9 - 2.1

Dr. Manisha Shah
 MD (Path & Bact)
 Consultant Pathologist
 Reg. No. : G-15496

Dr. Jitendra Nayak
 MD (Path)
 Consultant Pathologist
 Reg. No. : G-14786


 Dr. Kazumi Gondalia
 M.D. (Path)
 Consultant Pathologist
 Reg. No. : G-21729



FOR PATHOLOGY REPORTS

Reg. No : CIMS/A/2022/387703	VisitNo : HC/311022/42 [HCV]
Patient Name : MR. V K HADA	Age(Y-M-D)/Sex : 49 Y 5 M 16 D. / Male
Referring Doctor : Dr. CIMS DOCTOR	Doctor :
Ward/Room :	Bed :

ORDI/311022/762 Lab No : 2022161418 LSN : 930089 (SERUM) Sample Quality : Normal
 Collection Time : 31/10/2022 11:00:02 Arrival : 31/10/2022 12:02:03 Validation Time : 31/10/2022 1:58:30PM

	<u>Result</u>	<u>Unit</u>	<u>Reference Range</u>
Creatinine <i>(Buffered Jaffe Reaction Kinetic Compensated)</i>	1.02	mg/dL	0.7 - 1.2 mg/dL
Estimated GFR	92.93	mL/min/1.73m ²	76 - 120 mL/min/1.73m ²
Fasting Glucose <i>(Hexokinase)</i>	78.4	mg/dL	70 - 100 mg/dL
PSA <i>(ECLIA)</i>	0.71	ng/ml	0 - 4 ng/ml
Thyroid Function Test			
TOTAL T3 (T3) * <i>(Electrochemiluminescence Assay)</i>	1	ng/ml	0.846 - 2.02 ng/ml
TOTAL T4 (T4) * <i>(Electrochemiluminescence Assay)</i>	8.1	µgm/dl	5.13 - 14.06 µgm/dl
TSH <i>(Electrochemiluminescence Assay)</i>	2.65	µIU/ml	0.27 - 4.20 µIU/ml
Total Protein			
Total Proteins <i>(Buret Method)</i>	8.01	gm/dl	6.4 - 8.3 gm/dl
Albumin <i>(Bromocresol Green Colorimetric)</i>	4.6	gm/dl	3.97 - 4.95 gm/dl
Globulin	3.41	gm/dl	2.2 - 3.5 gm/dl
A/G Ratio	1.35		0.9 - 2.1
Uric Acid <i>(Uricase Colorimetric Enzymatic)</i>	5.8	mg/dL	3.4 - 7.0 mg/dL

*** END OF REPORT ***



Dr. Kazumi Gondalia
M.D. (Path)
Consultant Pathologist
Reg. No. : G-21729

Dr. Manisha Shah
 MD (Path & Bact)
 Consultant Pathologist
 Reg. No. : G-15496

Dr. Jitendra Nayak
 MD (Path)
 Consultant Pathologist
 Reg. No. : G-14786



Reg. No : CIMS/A/2022/387703	VisitNo : HC/311022/42 [HCV]
Patient Name : MR. V K HADA	Age(Y-M-D)/Sex : 49 Y 5 M 16 D. / Male
Referring Doctor : Dr. CIMS DOCTOR	Doctor :
Ward/Room :	Bed :

ORD/311022/762 Lab No : 2022161419 LSN : 930089 (SERUM) Sample Quality : Normal
 Collection Time : 31/10/2022 11:00:02 Arrival : 31/10/2022 12:02:03 Validation Time : 31/10/2022 1:58:00PM

	<u>Result</u>	<u>Unit</u>	<u>Reference Range</u>
BUN * (Ureas with UV)	8.1	mg/dL	6 - 20 mg/dL

*** END OF REPORT ***

FOR PATHOLOGY REPORTS ONLY

Dr. Kazumi Gondalia
 M.D. (Path)
 Consultant Pathologist
 Reg. No. : G-21729

Dr. Manisha Shah
 MD (Path & Bact)
 Consultant Pathologist
 Reg. No. : G-15496

Dr. Jitendra Nayak
 MD (Path)
 Consultant Pathologist
 Reg. No. : G-14786



Reg. No : CIMS/A/2022/387703	VisitNo : HC/311022/42 [HCV]
Patient Name : MR. V K HADA	Age(Y-M-D)/Sex : 49 Y 5 M 16 D. / Male
Referring Doctor : Dr. CIMS DOCTOR	Doctor : .
Ward/Room : .	Bed : .
ORDI/311022/762 Lab No : 2022161418	LSN : 930089 (SERUM) Sample Quality : Normal
Collection : 31/10/2022 11:00:02AM	Arrival: 31/10/2022 12:02:36 Validation Time 31/10/2022 13:49:09

<u>Lipid Profile (With Direct LDL)</u>	<u>Result</u>	<u>Unit</u>	<u>Reference Range</u>
Type of Sample	: Fasting	.	
Cholesterol <i>(Enzymatic/Colorimetric, Cholesterol Oxidase, Esterase, Peroxidase Gen.2)</i>	: 184.4	mg/dL	Less than 160 mg/dl Excellent Less than 200 mg/dl Desirable 200-239 mg/dl Borderline High 240 mg/dl & over High
Triglyceride <i>(Enzymatic Colorimetric without Glycerol Blank without Serum Blank)</i>	: 144.9	mg/dL	Less than 150 mg/dl Normal 150 - 199 mg/dl Borderline High 200-499 mg/dl High 500 mg/dl or greater Very High
HDL Cholesterol <i>(Direct Measured Homogenous Technique Modified Enzymatic Colorimetric Gen. 3)</i>	: 31.9	mg/dL	Less than 40 mg/dl Low 60 mg/dl or above Excellent
LDL Cholesterol (DIRECT) <i>(Homogenous Enzymatic colorimetric Assay)</i>	: 136.2	mg/dL	Less than 80 mg/dl Excellent Less than 100 mg/dl Optimal 100 - 129 mg/dl Near or above optimal 130 - 159 mg/dl Borderline High 160 - 189 mg/dl High 190 mg/dl & above Very High
VLDL Cholesterol <i>(Calculated)</i>	: 28.98	mg/dL	15 - 30 mg%
Cholesterol/HDL Ratio <i>(Calculated)</i>	: 5.78		Normal upto 4.5
LDL/HDL Ratio <i>(Calculated)</i>	: 4.27		Less than 3.5

Remarks :


Dr. Kazumi Gondalia,
M.D. (Path)
Consultant Pathologist
Reg. No. : G-21729

Dr. Manisha Shah
 MD (Path & Bact)
 Consultant Pathologist
 Reg. No. : G-15496

Dr. Jitendra Nayak
 MD (Path)
 Consultant Pathologist
 Reg. No. : G-14786



Reg. No : CIMS/A/2022/387703	VisitNo : HC/311022/42 [HCV]
Patient Name : MR. V K HADA	Age(Y-M-D)/Sex : 49 Y 5 M 16 D. / Male
Referring Doctor : Dr. CIMS DOCTOR	Doctor : .
Ward/Room : .	Bed : .

ORD/311022/762 Lab No : 2022161462 LSN : 930089 (Urine) Sample Quality : Normal
 Collection Time : 31/10/2022 12:22:39 Arrival : 31/10/2022 12:22:39 Validation Time : 31/10/2022 1:19:49PM

	Result	Unit	Reference Range
Urine R & M			
PHYSICAL EXAMINATION			
Quantity	20 cc		
Colour	Pale Yellow		
Transparency	Clear		
Reaction (QDS-10 Strip)	5.0		
Sp. Gravity (QDS-10 Strip)	1.015		1.005 - 1.035 .
CHEMICAL EXAMINATION			
U. Albumin (QDS-10 Strip/Manual)	Nil		
U. Glucose (QDS-10 Strip/Manual)	Nil		
U. Acetone (QDS-10 Strip/Manual)	Absent		
BS/BP (QDS-10 Strip/Manual)	Absent		
MICROSCOPIC EXAMINATION			
Pus Cell	Occasional	/H.P.F.	/H.P.F.
Red Blood Cell	Nil	/H.P.F.	/H.P.F.
Epithelial Cell	1-2	/H.P.F.	/H.P.F.
Cast	Not Seen		
Crystals	Not Seen		
Amorphous	Absent		
Monilia	Absent		
*** END OF REPORT ***			

FOR PATHOLOGY REPORTS ONLY

Dr. Manisha Shah
MD (Path & Bact)
Consultant Pathologist
Reg. No. : G-15496

Dr. Jitendra Nayak
MD (Path)
Consultant Pathologist
Reg. No. : G-14786


Dr. Kazumi Gondalia
M.D. (Path)
Consultant Pathologist
Reg. No. : G-21729



10-2022 14:24:59
: 699

Years

Diagnosis Information:

Name : MR. V K HADA
Reg No : CIMS/A/2022/387703
DoB/Sex : 15/05/1973 / Male

HR : 81 bpm
P : 7 ms
PR : 132 ms
QRS : 103 ms
QT/QTc : 383/446 ms
P/QRS/T : 59/11/73 °
RV5/SV1 : 1.020/0.885 mV

Report Confirmed by:



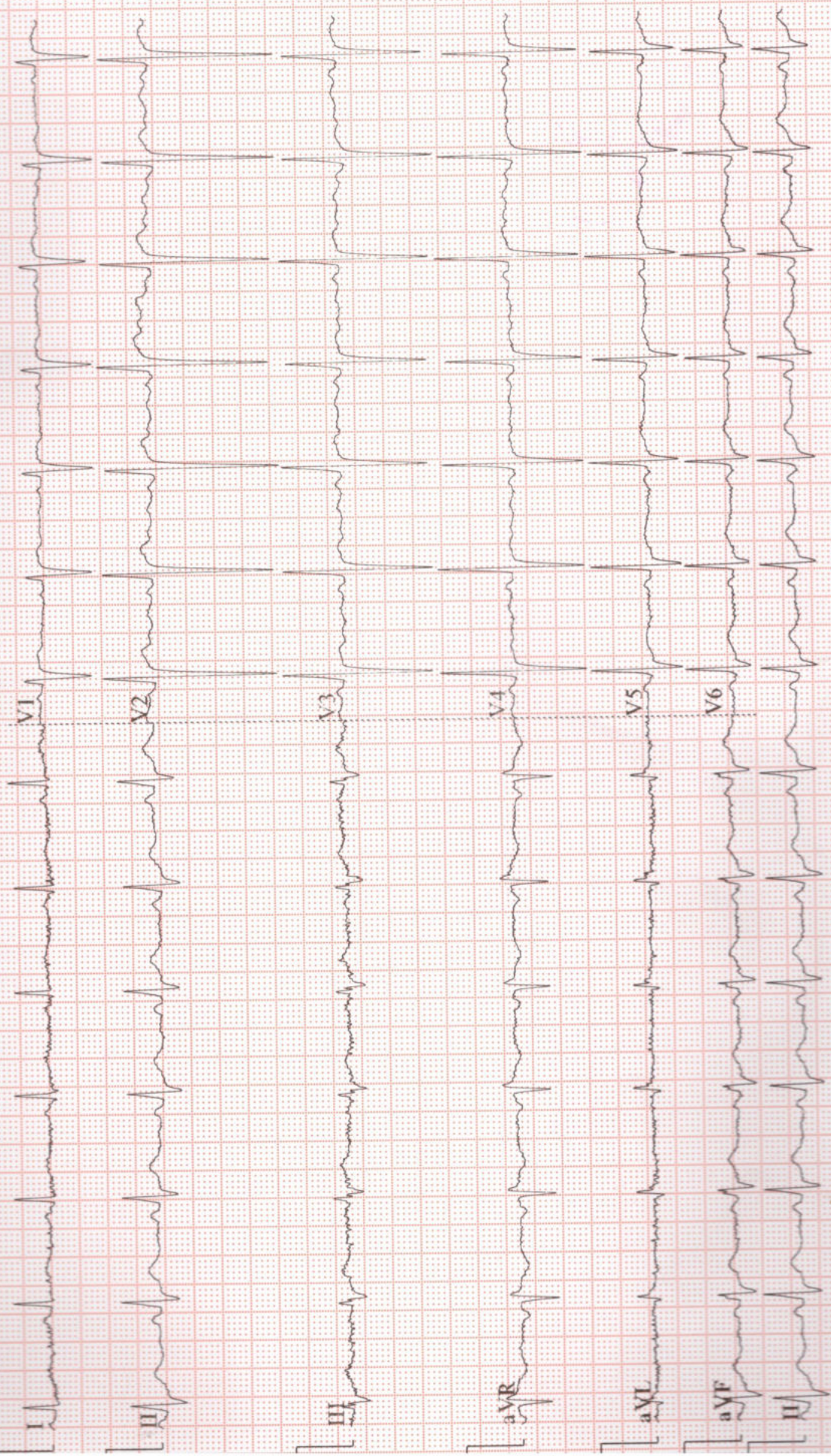

Patient's Name :V K HADA
Reg. No. (IP/OP):HC-387703
Referred By Dr. :CIMS

Age, Sex :51Y/M
Date :31/10/2022

Plain Skiagram of Chest PA Standing View:
(Serial No-6435)

Both lung fields show prominent broncho-vascular markings.

No evidence of pleural effusion or pneumothorax is seen on either side.

Mediastinal shadow appears normal.

Borderline cardiomegaly.
Unfolding of aorta noted.

Domes of diaphragm appear normal.

Mild osteopenia noted.

Kindly correlate clinically.



DR KIRTAN SHAH DR DEEPA SHAH DR UMA MEHTA DR NIMISH SHARMA DR RAVINA CHAUHAN DR YASH PATEL DR SUNALI DESAI
M.D. RADIODIAG. M.D., D.M.R.E D.M.R.D. F.R.C.R D.M.R.D. (D.N.B.) M.D. RADIODIAG. M.D., D.N.B. MD, DNB, DM, FRCR
CONS. RADIOLOGIST CONS. RADIOLOGIST CONS. RADIOLOGIST CONS. RADIOLOGIST CONS. RADIOLOGIST CONS. RADIOLOGIST NEURORADIOLOGIST
Note: This is only a radiological impression and not the final diagnosis. All diagnostic modalities have their own limitations. Therefore radiological modality report should be interpreted in correlation with clinical and pathological findings.

FOR RADIOLOGY REPORTS ONLY

Patient's Name : V K HADA
Reg. No. (IP/OP): HC-387703
Referred By Dr. : CIMS

Age, Sex : 51Y/M
Date : 31/10/2022

USG OF ABDOMEN & PELVIS

LIVER: Liver shows bright echotexture and is normal in size. S/O Fatty liver (Grade-I). No evidence of focal SOL or dilatation of IHBR seen. Porta hepatis appear normal.

GALLBLADDER: is not seen (H/O previous surgery).

CBD: appears normal for age and for post cholecystectomy status (5mm at porta). No evidence of calculus or mass lesion seen.

PANCREAS: Visualised pancreas appeared normal in size and echotexture. No focal lesion, mass or pancreatitis.

SPLEEN: Spleen appears borderline enlarged in size (measures 12cm) and shows multiple small echogenic foci in its parenchyma - granulomatous etiology.

PARAAORTIC REGION: Aorta grossly appeared normal. No paraaortic lymphnodes seen.

KIDNEYS: Both kidneys appear normal in size, shape and in position.

Multiple calculi are seen in both kidneys, measuring upto 5mm.

Few simple cysts are seen in both kidneys.

Cortex of both kidneys appeared normal.

No evidence of obstructive uropathy on either side.

Right kidney: 94x44mm. Left kidney: 107x45mm.

URINARY BLADDER: Bladder appeared normal. No calculus or mass lesion is seen.

PROSTATE: Prostate appears mildly enlarged in size and shows normal echotexture. Size of prostate: 39x34x40mm. Volume: 27.5cc.

No evidence of free fluid or collection is seen in peritoneal spaces.

Normal small bowel peristalsis noted.

COMMENTS: Appearance suggests,

- > Multiple bilateral renal calculi.
- > Few bilateral simple renal cysts.
- > Fatty liver (Grade-I)
- > Borderline splenomegaly.
- > Mild prostatomegaly.

Kindly correlate clinically.

DR KIRTAN SHAH M.D. RADIODIAG. CONS. RADIOLOGIST
DR DEEPA SHAH M.D., D.M.R.E. CONS. RADIOLOGIST
DR UMA MEHTA D.M.R.D. F.R.C.R CONS. RADIOLOGIST
DR NIMISH SHARMA D.M.R.D. (D.N.B.) CONS. RADIOLOGIST
DR RAVINA CHAUHAN M.D. RADIODIAG. CONS. RADIOLOGIST
DR YASH PATEL M.D. D.N.B. CONS. RADIOLOGIST
DR SUNALI DESAI MD, DNB, DM, FRCR CONS. RADIOLOGIST NEURORADIOLOGIST

Note: This is only a radiological impression and not the final diagnosis. All diagnostic modalities have their own limitations. Therefore radiological modality report should be interpreted in correlation with clinical and pathological findings.

FOR RADIOLOGY REPORTS ONLY

ECHO Report

Dt : 31/10/2022

Patient Details

Patient ID 320314
Name Mr. V K HADA
Age 49 Years
Gender Male
Blood Group
Referral Doctor

ECHO Identification Detail

Doctor Incharge Dr. ANISH CHANDARANA
Clinical Status Of Patient
ECHO Code JP
Finding Description

1. Mild concentric LVH
2. Normal sized LA, LV, RA, RV.
3. Normal LV systolic function, LVEF: 55%.
4. No significant RWMA.
5. Grade-I diastolic dysfunction.
6. AV: AV: Tricuspid, opens with Mild to moderate AR (Eccentric jet), Aortic annulus: 25 mm, Aortic root: 37 mm, Ascending aorta: 35 mm, other cardiac valves are structurally normal.
7. Mild MR, Mild TR, Trivial PR, Mild to moderate AR.
8. No PAH, RVSP: 30 mmHg.
9. Normal RV systolic function.
10. No clot/vegetation/pericardial effusion.

Dr. ANISH CHANDARANA

