Age / Gender: 32/Male  
Patient ID: IDC0109792122  
Patient Name: Mr.VEER BAHADUR KASHYAP

Date and Time: 15th May 21 11:11 AM



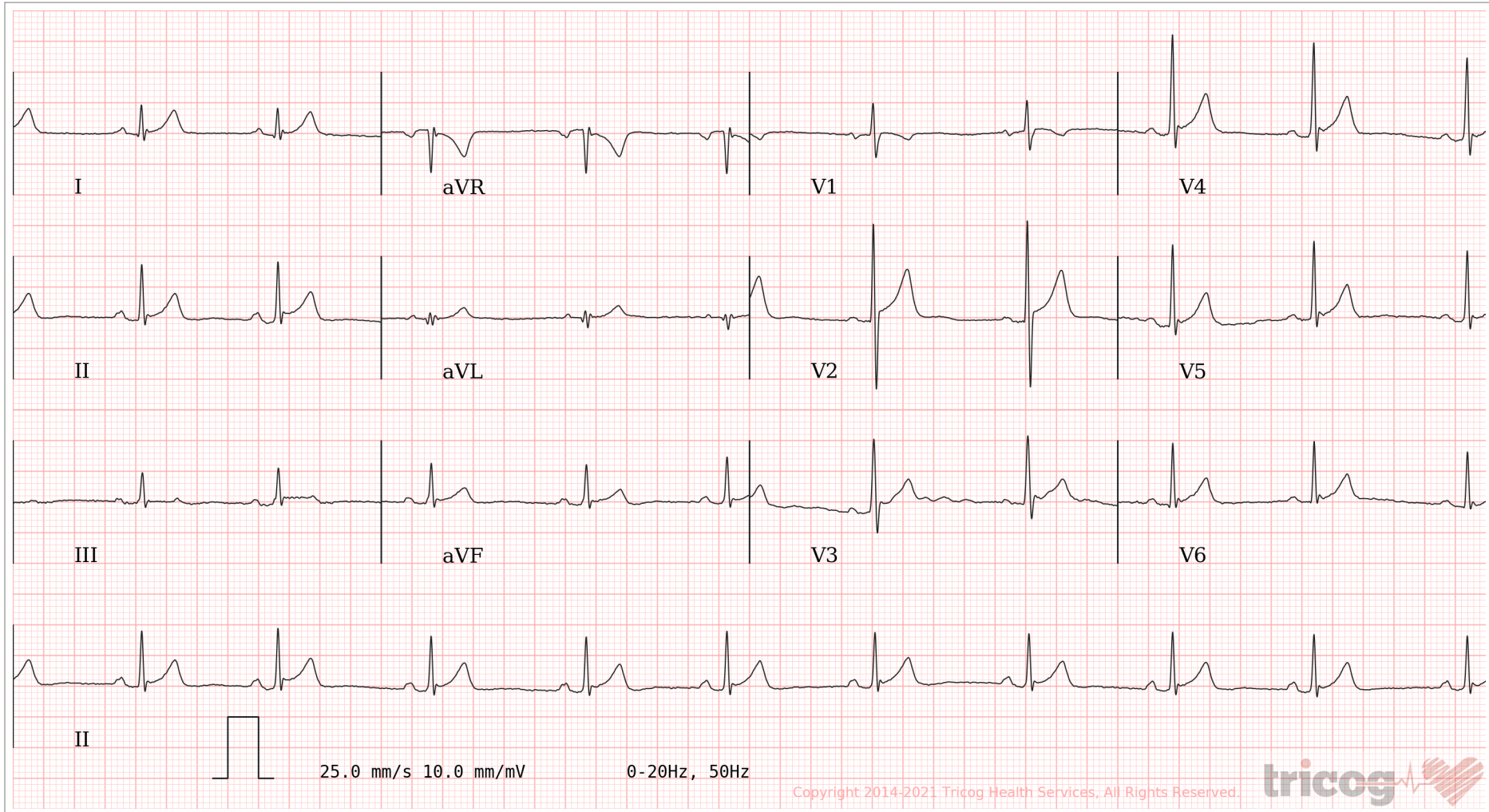

AR: 63 bpm    VR: 63 bpm    QRSD: 76 ms    QT: 338 ms    QTc: 345 ms    PRI: 144 ms    P-R-T: 49 60 37

ECG Within Normal Limits: Sinus Rhythm, Normal Axis.Early R wave transition in lead V1.Please correlate clinically.

AUTHORIZED BY

Dr. Charit  
MD, DM: Cardiology

REPORTED BY

Dr Nethra

63382