

Patient Name : Mr. SIVASENAPATHY S  
Age/Sex : 30 Y/M  
Ref.by : SELF

MR No : FCOI.0000089374  
Visit No : FCOIOPV62225  
Bill Date : 22-03-2023 09:13  
Report Date : 22-03-2023 12:53

**ULTRASOUND WHOLE ABDOMEN (MALE)**

**LIVER:** Liver is normal in echo pattern. No focal intra-hepatic lesion detected.  
Intra-hepatic biliary radicals are not dilated. Portal vein is normal in calibre.

**GALL BLADDER:** Gall bladder appears echo free with normal wall thickness.  
Common duct is not dilated. No gall stones.

**PANCREAS:** Pancreas is normal in size and echo pattern.

**SPLEEN:** Spleen is normal in size & echo pattern.

**KIDNEYS:** Both kidneys are normal in position, size and outline.  
Cortico-medullary differentiation of both kidneys is maintained.  
Central sinus echoes are compact.

Visualized parts of retro peritoneum do not reveal any lymphadenopathy.  
No significant free fluid is detected.

**URINARY BLADDER:** Urinary bladder is normal in wall thickness with clear contents.  
No significant intra or extra luminal mass seen.

**PROSTATE:** Prostate is normal in size and echo-pattern. It measures normal.

**IMPRESSION** : NORMAL STUDY.

*End of Report  
Results are to be correlated clinically.*



**Dr. B.VASANTHA GANESH**  
**MBBS, MD**  
Radiologist

Technician

Patient Name : Mr. SIVASENAPATHY S  
Age/Sex : 30 Y/M  
Ref.by : SELF

MR No : FCOI.0000089374  
Visit No : FCOIOPV62225  
Bill Date :22-03-2023 09:13  
Report Date : 22-03-2023 12:41

---

**X-RAY CHEST PA VIEW**

**Soft tissues & bones in view are normal.**

**Lung fields do not reveal any significant pulmonary parenchymal lesion.**

**Both costophrenic angles are clear.**

**Cardiac size is within normal limits.**

**IMPRESSION: NORMAL STUDY.**

*End of Report  
Results are to be correlated clinically.*



**Dr. B.VASANTHA GANESH**  
**MBBS, MD**  
Radiologist

Technician

**Patient Name** : Mr. SIVASENAPATHY S  
**UHID/MR No.** : FCOI.0000089374  
**Visit Date** : 22-03-2023 09:13  
**Sample Collected on** : 22-03-2023 09:55  
**Ref Doctor** : SELF  
**Emp/Auth/TPA ID** : \*\*\*  
**Sponsor Name** : ARCOFEMI HEALTHCARE LIMITED

**Age / Gender** : 30 Y / M  
**OP Visit No** : FCOIOPV62225  
**Reported on** : 22-03-2023 12:32  
**Specimen** : EDTA Blood  
**Doctor:** :

**DEPARTMENT OF LABORATORY MEDICINE**

<u>TEST NAME</u>	<u>RESULT</u>	<u>BIOLOGICAL REFERENCE INTERVALS</u>	<u>UNITS</u>
<b>BLOOD GROUP AND RH TYPE</b>			
BLOOD GROUP AND RH TYPE Method: AGGLUTINATION	O Positive	80 - 120 mg/dl	mg/dl
<b>HAEMOGRAM</b>			
TOTAL LEUKOCYTE COUNT Method: Non Cynmeth	6000	4000 - 11000 Cumm	
EOSINOPHIL Method: Non Cynmeth	5	1 - 6 %	
BASOPHIL Method: Non Cynmeth	0	0 - 2 %	
MCHC Method: Non Cynmeth	32.4	31 -36 pg	
PLATELET COUNT Method: Non Cynmeth	1.99	1.5 - 4.5 Lakhs/cmm	
ESR Method: Non Cynmeth	18	0 - 20 mm/1 Hr	
MCH Method: Non Cynmeth	27.5	26 - 34 pg	
HAEMOGLOBIN Method: Non Cynmeth	13.9	13 -17 g/dl (Male) 11 -15 g/dl (Female)	
PCV / HAEMATOCRIT Method: Non Cynmeth	42.8	40 - 50 % (Male) 36 - 46% (Female)	
RBC COUNT Method: Non Cynmeth	5.04	4.5 - 6.0 million / cumm (Male) 3.8 - 4.8 million/ cumm (Female)	
MCV Method: Non Cynmeth	85.1	80 - 100fl	
NEUTROPHIL Method: Non Cynmeth	57	40 - 80%	
LYMPHOCYTE Method: Non Cynmeth	35	20 - 40%	
MONOCYTE Method: Non Cynmeth	3	2 - 10%	

<u>TEST NAME</u>	<u>RESULT</u>	<u>BIOLOGICAL REFERENCE INTERVALS</u>	<u>UNITS</u>
------------------	---------------	---------------------------------------	--------------

**Patient Name** : Mr. SIVASENAPATHY S  
**UHID/MR No.** : FCOI.0000089374  
**Visit Date** : 22-03-2023 09:13  
**Sample Collected on** : 22-03-2023 09:55  
**Ref Doctor** : SELF  
**Emp/Auth/TPA ID** : \*\*\*  
**Sponsor Name** : ARCOFEMI HEALTHCARE LIMITED

**Age / Gender** : 30 Y / M  
**OP Visit No** : FCOIOPV62225  
**Reported on** : 22-03-2023 12:32  
**Specimen** : EDTA Blood  
**Doctor:** :

**LIPID PROFILE TEST (PACKAGE)**

VLDL	37.6	7 mg/dl -35mg/dl	mg/dl
Method: Calculated			
HDL	44	40-60	mg/dl
Method: Direct Enzymatic Assay			
Triglyceride	188	50-200	mg/dl
Method: GPO-PAP			
CHOLESTEROL.	190	Normal <200 mg/dl	mg/dl
Method: CHOD - PAP			
		Borderline high 200 - 239 mg/dl	
		High Risk > 240 mg/dl	
LDL.	108.4	60 - 150 mg/dl	
Method: Calculated.			

**KFT - RENAL PROFILE-SERUM**

Urea	16	10 - 50	mg/dl
Method: urease-GLDH			
Creatinine	0.70	0.5 - 1.3	mg/dl
Method: Jaffe			
Uric Acid	5.1	3.0 - 7.6	mg/dl
Method: TBHBA enzym.color			

**LIVER FUNCTION TEST (PACKAGE)**

BILIRUBIN - TOTAL	0.68	0.1 - 1.2	mg/dL
Method: Daizo			
BILIRUBIN - DIRECT.	0.20	0 - 0.2	mg/dl
Method: DCA			
ALBUMIN..	4.5	3.4 - 5.0	g/dl
Method: BCG			
A/G	1.66	1.0 - 2.0	
Method: Calculated			
SGOT /AST.	48		IU/I
Method: IFCC			
TOTAL-PROTIEN	7.2	6.4-8.2 gm/dl	gm/dL
Method: Biuret			
ALKA- PHOS	90	30 - 120 U/L	
Method: IFCC			
GGT.	45	<45 U/L	
Method: IFCC.			
SGPT/ALT	46		U/L
Method: IFCC.			
BILIRUBIN - INDIRECT.	0.48		mg/dl

<b>Patient Name</b>	: Mr. SIVASENAPATHY S	<b>Age / Gender</b>	: 30 Y / M
<b>UHID/MR No.</b>	: FCOI.0000089374	<b>OP Visit No</b>	: FCOIOPV62225
<b>Visit Date</b>	: 22-03-2023 09:13	<b>Reported on</b>	: 22-03-2023 12:32
<b>Sample Collected on</b>	: 22-03-2023 09:55	<b>Specimen</b>	: EDTA Blood
<b>Ref Doctor</b>	: SELF	<b>Doctor:</b>	:
<b>Emp/Auth/TPA ID</b>	: ***		
<b>Sponsor Name</b>	: ARCOFEMI HEALTHCARE LIMITED		

Method: Calculated.

**GGTP: GAMMA GLUTAMYL TRANSPEPTIDASE**

GGTP: GAMMA GLUTAMYL TRANSPEPTIDASE.                      45                                      0 - 49  
Method: IFCC.

**GLUCOSE - ( FASTING )**

GLUCOSE - ( FASTING )                                              103                                      70-110                                      mg/dl  
Method: GOD-PAP

**GLUCOSE - ( POST PRANDIAL )**

GLUCOSE - ( POST PRANDIAL )                                      180\*                                      70-140                                      mg/dl  
Method: GOD-PAP

**URINE GLUCOSE(POST PRANDIAL)**

URINE GLUCOSE(POST PRANDIAL).                                      Present(Trace)

**URINE ROUTINE EXAMINATION**

**Urine Routine & Microscopy**

Colour	Yellow
Appearance	Clear
Specific Gravity	1.020
pH	6.0

**Chemical Examination**

Protein	Nil
Sugar( Fus )	Nil
Ketone Bodies	Nil
Urobilinogen	Normal ( < 1mg/dl)
Bile Salts	Nil
Bile Pigments	Nil

**Microscopic Examination**

Pus Cells	Occasional
Red Blood Cells	Nil
Epithelial Cells	Occasional
Casts	Nil
Crystals	Nil
Others	Nil

Lab Technician / Technologist

**End of the report**

**Patient Name** : Mr. SIVASENAPATHY S

**Age / Gender** : 30 Y / M

**UHID/MR No.** : FCOI.0000089374

**OP Visit No** : FCOIOPV62225

**Visit Date** : 22-03-2023 09:13

**Reported on** : 22-03-2023 12:32

**Sample Collected on** : 22-03-2023 09:55

**Specimen** : EDTA Blood

**Ref Doctor** : SELF

**Doctor:** :

**Emp/Auth/TPA ID** : \*\*\*

**Sponsor Name** : ARCOFEMI HEALTHCARE LIMITED

---

*Results are to be correlated clinically*

0' positive

ARCOFEM

10

# The Apollo Health Check Flow Details

(Customer Copy)

Mr. S. Sivasenapathy

Customer Name : UHD

Age : 31/M Height : 170cm Weight : 73kg.

Date : 22-03-22 Time :  
BMI : 25.2 kg/m<sup>2</sup> Done?

**Measurements:**  
Weight .....Kg; Height .....cm; BP: 100/70 mmHg.

Lab Investigations	
Stool Sample	
Urine Sample	0
First Blood Sample (Fasting/Random) Tests Covered	0
Second Blood and Urine Sample (After 2 hours of taking Glucose)	0
Thyroid Test	
Others	

Diagnostics	
X-Ray Chest (For Females within 10 days of last menstruation period)	<input checked="" type="checkbox"/>
Ultrasound (on full bladder)	0
ECG	<input checked="" type="checkbox"/>
PFT	
TMT	
ECHO / Colour Doppler	<input checked="" type="checkbox"/>
Audiometry	
Others	

Consultations and Examination	
Physician Consultation	
Dietician Consultation	0
Dental Consultation	
Ophthalmologist Consultation (Basic)	0
Cardiologist Consultation	
Surgical Examination for Males	
Gynaecology Exam and Pap smear (for females)	
Orthopaedic Consultation	
Paediatrician Consultation	
Others Consultations	

Feedback Form (in the end)

A mole on right arm

Patient Name : Mr. SIVASENAPATHY S

Age/Sex : 30 Y/M

Pres Doctor :

Ref.by : SELF

MR No : FCOI.0000089374

Visit No : FCOIOPV62225

Bill Date : 22-03-2023 09:13

Report Date : 22-03-2023 12:53

### **ULTRASOUND WHOLE ABDOMEN (MALE)**

**LIVER:** Liver is normal in echo pattern. No focal intra-hepatic lesion detected. Intra-hepatic biliary radicals are not dilated. Portal vein is normal in calibre.

**GALL BLADDER:** Gall bladder appears echo free with normal wall thickness. Common duct is not dilated. No gall stones.

**PANCREAS:** Pancreas is normal in size and echo pattern.

**SPLEEN:** Spleen is normal in size & echo pattern.

**KIDNEYS:** Both kidneys are normal in position, size and outline. Cortico-medullary differentiation of both kidneys is maintained. Central sinus echoes are compact.

Visualized parts of retro peritoneum do not reveal any lymphadenopathy. No significant free fluid is detected.

**URINARY BLADDER:** Urinary bladder is normal in wall thickness with clear contents. No significant intra or extra luminal mass seen.

**PROSTATE:** Prostate is normal in size and echo-pattern. It measures normal.

**IMPRESSION : NORMAL STUDY.**

*End of Report*

*Results are to be correlated clinically.*



**Dr. B.VASANTHA GANESH**  
**MBBS, MD**  
Radiologist

Technician



Patient Name : Mr. SIVASENAPATHY S  
Age/Sex : 30 Y/M  
Pres Doctor :  
Ref.by : SELF

MR No : FCOI.0000089374  
Visit No : FCOIOPV62225  
Bill Date : 22-03-2023 09:13  
Report Date : 22-03-2023 12:41

**X-RAY CHEST PA VIEW**

**Soft tissues & bones in view are normal.**

**Lung fields do not reveal any significant pulmonary parenchymal lesion.**


**Both costophrenic angles are clear.**

**Cardiac size is within normal limits.**

**IMPRESSION: NORMAL STUDY.**

***End of Report***

***Results are to be correlated clinically.***



**Dr. B.VASANTHA GANESH**  
**MBBS, MD**  
**Radiologist**

Technician

## MEDICAL EXAMINATION

Name: Mr. S. Sivaseenapathy      Age/Sex: 30 / male  
Blood Group: 'O' - Positive      Date of Examination: 22/3/20  
Identification Mark: A mole on R- arm

## PHYSICAL EXAMINATION

### General

Height: 170 cm      Weight: 73 kg  
Blood Pressure: 100/70      BMI: 25.2 kg/m<sup>2</sup>      Pulse: 78 bpm


### SYSTEMIC EXAMINATION

Cardio vascular system: N  
Respiratory system: N  
Central nervous system: N  
Genito urinary system: N  
Muscular skeletal system: N

Abdomen: N  
Eyes: Left: 6/6 N6      Right: 6/6 N6      Colour vision: N  
Ears: Left N      Right N

Remarks: FIT

He / She is found to be medically Fit / Unfit.



Dr. R. Barakat MD (M)      147187

Doctor's Signature & Stamp

Patient Name : Mr. SIVASENAPATHY S  
 UHID/MR No. : FCOI.0000089374  
 Visit Date : 22-03-2023 09:13  
 Sample Collected on : 22-03-2023 09:55  
 Ref Doctor : SELF  
 Emp/Auth/TPA ID : \*\*\*  
 Sponsor Name : ARCOFEMI HEALTHCARE LIMITED

Age / Gender : 30Y/Male  
 OP Visit No : FCOIOPV62225  
 Reported on : 22-03-2023 12:32  
 Specimen : EDTA Blood  
 Pres Doctor :

DEPARTMENT OF LABORATORY MEDICINE

TEST NAME	RESULT	BIOLOGICAL REFERENCE INTERVALS	UNITS
<b>BLOOD GROUP AND RH TYPE</b>			
BLOOD GROUP AND RH TYPE Method: AGGLUTINATION	O Positive ✓	80 - 120 mg/dl	mg/dl
<b>HAEMOGRAM</b>			
TOTAL LEUKOCYTE COUNT Method: Non Cynmethe	6000	4000 - 11000 Cumm	
EOSINOPHIL Method: Non Cynmethe	5	1 - 6 %	
BASOPHIL Method: Non Cynmethe	0	0 - 2 %	
MCHC Method: Non Cynmethe	32.4	31 -36 pg	
PLATELET COUNT Method: Non Cynmethe	1.99 ✓	1.5 - 4.5 Lakhs/cmm	
ESR Method: Non Cynmethe	18	0 - 20 mm/1 Hr	
MCH Method: Non Cynmethe	27.5	26 - 34 pg	
HAEMOGLOBIN Method: Non Cynmethe	13.9 ✓	13 -17 g/dl (Male) 11 -15 g/dl (Female)	
PCV / HAEMATOCRIT Method: Non Cynmethe	42.8	40 - 50 % (Male) 36 - 46% (Female)	
RBC COUNT Method: Non Cynmethe	5.04 ✓	4.5 - 6.0 million / cumm (Male) 3.8 - 4.8 million/ cumm (Female)	
MCV Method: Non Cynmethe	85.1	80 - 100fl	
NEUTROPHIL Method: Non Cynmethe	57	40 - 80%	
LYMPHOCYTE Method: Non Cynmethe	35	20 - 40%	
MONOCYTE Method: Non Cynmethe	3	2 - 10%	
<b>TEST NAME</b>	<b>RESULT</b>	<b>BIOLOGICAL REFERENCE INTERVALS</b>	<b>UNITS</b>
<b>LIPID PROFILE TEST (PACKAGE)</b>			
VLDL Method: Calculated	37.6	7 mg/dl -35mg/dl	mg/dl
HDL Method: Direct Enzymatic Assay	44	40-60	mg/dl
Triglyceride	188 ✓	50-200	mg/dl

Patient Name : Mr. SIVASENAPATHY S  
 UHID/MR No. : FCOI.0000089374  
 Visit Date : 22-03-2023 09:13  
 Sample Collected on : 22-03-2023 09:55  
 Ref Doctor : SELF  
 Emp/Auth/TPA ID : \*\*\*  
 Sponsor Name : ARCOFEMI HEALTHCARE LIMITED

Age / Gender : 30Y/Male  
 OP Visit No : FCOIOPV62225  
 Reported on : 22-03-2023 12:32  
 Specimen : EDTA Blood  
 Pres Doctor :

Method: GPO-PAP CHOLESTEROL Method: CHOD - PAP	190 ✓	Normal <200 mg/dl Borderline high 200 - 239 mg/dl High Risk > 240 mg/dl	mg/dl
LDL Method: Calculated.	108.4 ✓	60 - 150 mg/dl	
<b>KFT - RENAL PROFILE-SERUM</b>			
Urea Method: urease-GLDH	16	10 - 50	mg/dl
Creatinine Method: Jaffe	0.70 ✓	0.5 - 1.3	mg/dl
Uric Acid Method: TBHBA enzym.color	5.1	3.0 - 7.6	mg/dl
<b>LIVER FUNCTION TEST (PACKAGE)</b>			
BILIRUBIN - TOTAL Method: Daizo	0.68	0.1 - 1.2	mg/dL
BILIRUBIN - DIRECT. Method: DCA	0.20	0 - 0.2	mg/dl
ALBUMIN. Method: BCG	4.5 ✓	3.4 - 5.0	g/dl
A/G Method: Calculated	1.66	1.0 - 2.0	
SGOT /AST. Method: IFCC	48 ✓	2 u 5	IU/l
TOTAL-PROTIEN Method: Biuret	7.2	6.4-8.2 gm/dl	gm/dL
ALKA- PHOS Method: IFCC	90 ✓	30 - 120 U/L	
GGT Method: IFCC	45	<45 U/L	
SGPT/ALT Method: IFCC	46 ✓	2 u 5	U/L
BILIRUBIN - INDIRECT. Method: Calculated.	0.48	20 - 60	mg/dl
<b>GGTP: GAMMA GLUTAMYL TRANSPEPTIDASE</b>			
GGTP: GAMMA GLUTAMYL TRANSPEPTIDASE Method: IFCC	45 ✓	0 - 49	
<b>GLUCOSE - ( FASTING )</b>			
GLUCOSE - ( FASTING ) Method: GOD-PAP	103	70-110	mg/dl
<b>GLUCOSE - ( POST PRANDIAL )</b>			
GLUCOSE - ( POST PRANDIAL ) Method: GOD-PAP	180* ✓	70-140	mg/dl
<b>URINE GLUCOSE(POST PRANDIAL)</b>			

Patient Name : Mr. SIVASENAPATHY S  
UHID/MR No. : FCOI.0000089374  
Visit Date : 22-03-2023 09:13  
Sample Collected on : 22-03-2023 09:55  
Ref Doctor : SELF  
Emp/Auth/TPA ID : \*\*\*  
Sponsor Name : ARCOFEMI HEALTHCARE LIMITED

Age / Gender : 30Y/Male  
OP Visit No : FCOIOPV62225  
Reported on : 22-03-2023 12:32  
Specimen : EDTA Blood  
Pres Doctor: :

URINE GLUCOSE(POST PRANDIAL). Present(Trace)

## URINE ROUTINE EXAMINATION

### Urine Routine & Microscopy

Colour	Yellow
Appearance	Clear
Specific Gravity	1.020
pH	6.0

### Chemical Examination

Protein	Nil
Sugar( Fus )	Nil
Ketone Bodies	Nil
Urobilinogen	Normal ( < 1mg/dl)
Bile Salts	Nil
Bile Pigments	Nil

### Microscopic Examination

Pus Cells	Occasional
Red Blood Cells	Nil
Epithelial Cells	Occasional
Casts	Nil
Crystals	Nil
Others	Nil

Lab Technician / Technologist



**End of the report**

*Results are to be correlated clinically*

# Cardiology



Name <b>SIVASENAPATHY</b>	Date <b>22.03.2023</b>
Age <b>31</b>	UHID No.
<input checked="" type="checkbox"/> Male <input type="checkbox"/> Female	Ref. Physician
Ref. Diagnosis	

## Echocardiogram Report

Echogenicity  Poor  Adequate  Good      Ht. \_\_\_\_\_ Wt. \_\_\_\_\_ BSA \_\_\_\_\_

DIMENSIONS	NORMAL	DIMENSIONS	NORMAL
Ao (ed) <u>3.0</u> cm	(1.5cm / m2)	IVS (Ed) <u>0.8</u> cm	(0.6 - 1.2 cm)
LA (es) <u>3.7</u> cm	(1.5cm / m2)	LVPW (Ed) <u>0.7</u> cm	(0.6 - 1.1 cm)
RVID (ed) <u>1.3</u> cm	(0.9 cm / m2)	EF <u>65%</u>	(0.62 - 0.85)
LVID (ed) <u>3.4</u> cm	(2.6 - 3.4 cm / m2)	% FD <u>38%</u>	(2.8% - 42%)
LVID (es) <u>2.1</u>			

### MORPHOLOGICAL DATA

Mitral Valve	AML _____	Interatrial septum _____
	PML <u>(A)</u>	Interventricular septum <u>Intact</u>
Aortic Valve	_____	Pulmonary artery _____
Tricuspid valve	_____	Aorta _____
Pulmonary valve	<u>(C)</u>	Right atrium <u>(C)</u>
Right ventricle	_____	Left atrium _____



**Left ventricle : LV WALL MOTION ANALYSIS**



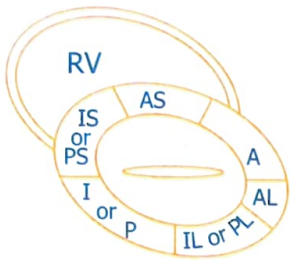

BASE



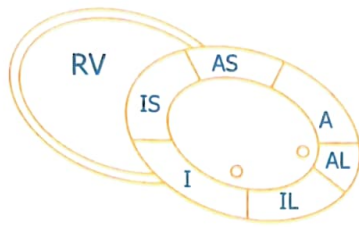

MID



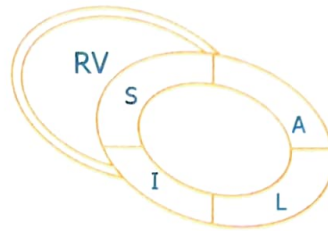

APEX

1. Normal
2. Hypokinesia
3. Akinesia
4. Dyskinesia
5. Aneurysmal

Pericardium

(H)

Doppler studies

(H)

Impression

Adequate w/bn bfr.

No RWMA seen

No PMT seen

Dr. P. MOHAN MBBS PGDCC  
Done by

Checked by

Dr. P. MOHAN MBBS PGDCC  
Signature  
Consultant - Cardiology

AGE:

Measurement Results:

QRS	:	96	ms
QT/QTcB	:	390 / 405	ms
PR	:	130	ms
P	:	98	ms
RR/PP	:	920 / 920	ms
P/QRS/T	:	137/ 122/ 135	degrees

Interpretation:



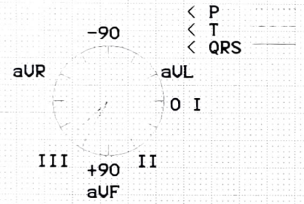

Mr.S. sivasenapathy 31M  
22/03/23

Unconfirmed report.

*Dr*

