



MURUGAN HOSPITALS

HEALING HANDS



LAB REPORT

NAME : MR. CHANDRASEKARAN RAJA (1748)
PIN : AND22380226834
AGE/GENDER : 65 Year(s)/Male
REFERRED BY : Dr. ARUN PRAKASH
CLIENT NAME : MURUGAN HOSPITAL

SAMPLE NO : 3822148776
COLLECTED ON : 24/01/2023 02:54 PM
RECEIVED ON : 24/01/2023 02:54 PM
REPORTED ON : 24/01/2023 05:25 PM
REPRINT DATE : 24/01/2023 05:26 PM

Test	Obtained Value	Units	Bio.Ref.Intervals
IMMUNOASSAY			
PSA(Prostate Specific Antigen) - Total, Serum (SERUM,ECLIA)	3.20	ng/mL	<= 4.1

-- End of Report --



T. Uma
Dr. T. Uma MD, DCP
Consultant Biochemist

Healing Hearts and Lives

264/125, Kilpauk Garden Road, Kilpauk, Chennai - 600 010.
Phone : +91 44 4644 8989 / 75500 53335 | Email : muruganhosp@gmail.com
Website : www.muruganhospitals.in



MURUGAN HOSPITALS

HEALING HANDS



SCAN REPORT

NAME	:MR.CHANDRASEKHARAN RAJA	PATIENT ID	:MH20230043368
AGE/SEX	:65Years / MALE	IP / OP NO	:OP21039966
CONSULTANT	:DR.ARUN PRAKASH	DATE	:24/01/2023

ULTRA SOUND SCAN OF ABDOMEN

LIVER: Enlarged in size and measures- 16.4 cm and increased in echotexture. No focal lesions are seen. No dilatation of intra-hepatic biliary radicals present. Hepatic veins and IVC appear normal. Portal vein is normal in caliber. Common bile duct is normal in caliber.

GALL BLADDER: Normal in size and wall thickness. No evidence of any calculus or mass present. No evidence of pericholecystic collections.

PANCREAS: Obscured by bowel gas.

PARA AORTIC AREAS: Aorta and IVC appear normal. No evidence of para aortic lymphadenopathy.

SPLEEN: Normal in size and measures-9.8 cm. Normal in echotexture. No evidence of focal lesions.

RIGHT KIDNEY: Measures 10.3 x 4.2 cm and is normal in size and echotexture. Cortico medullary differentiation is well maintained. There is no hydronephrosis or mass.

LEFT KIDNEY: Measures 9.9 x 4.5 cm and is normal in size and echotexture. Cortico medullary differentiation is well maintained. There is no calculus or hydronephrosis or mass.

Healing Hearts and Lives

about:blank

264/125, Kilpauk Garden Road, Kilpauk, Chennai - 600 010. Phone : +91 44 4644 8989 / 75500 53335
Email : muruganhosp@gmail.com | Website : www.muruganhospitals.in

URINARY BLADDER: Normal in size, contour and wall thickness. There is no evidence of calculus or mass. No vesical diverticulum present.

PROSTATE: Normal in size and measures- 3.1 x 3.2 x 3.2 cm echotexture. Volume- 18.0 cc.

Seminal vesicles appear normal.

No ascites present. No retroperitoneal lymphadenopathy present.

IMPRESSION:

- **Hepatomegaly with fatty infiltration.**
- **No other significant abnormality detected in the visualized abdominal organs.**



DR. SARAVANAN, MDRD.,

CONSULTANT RADIOLOGIST,

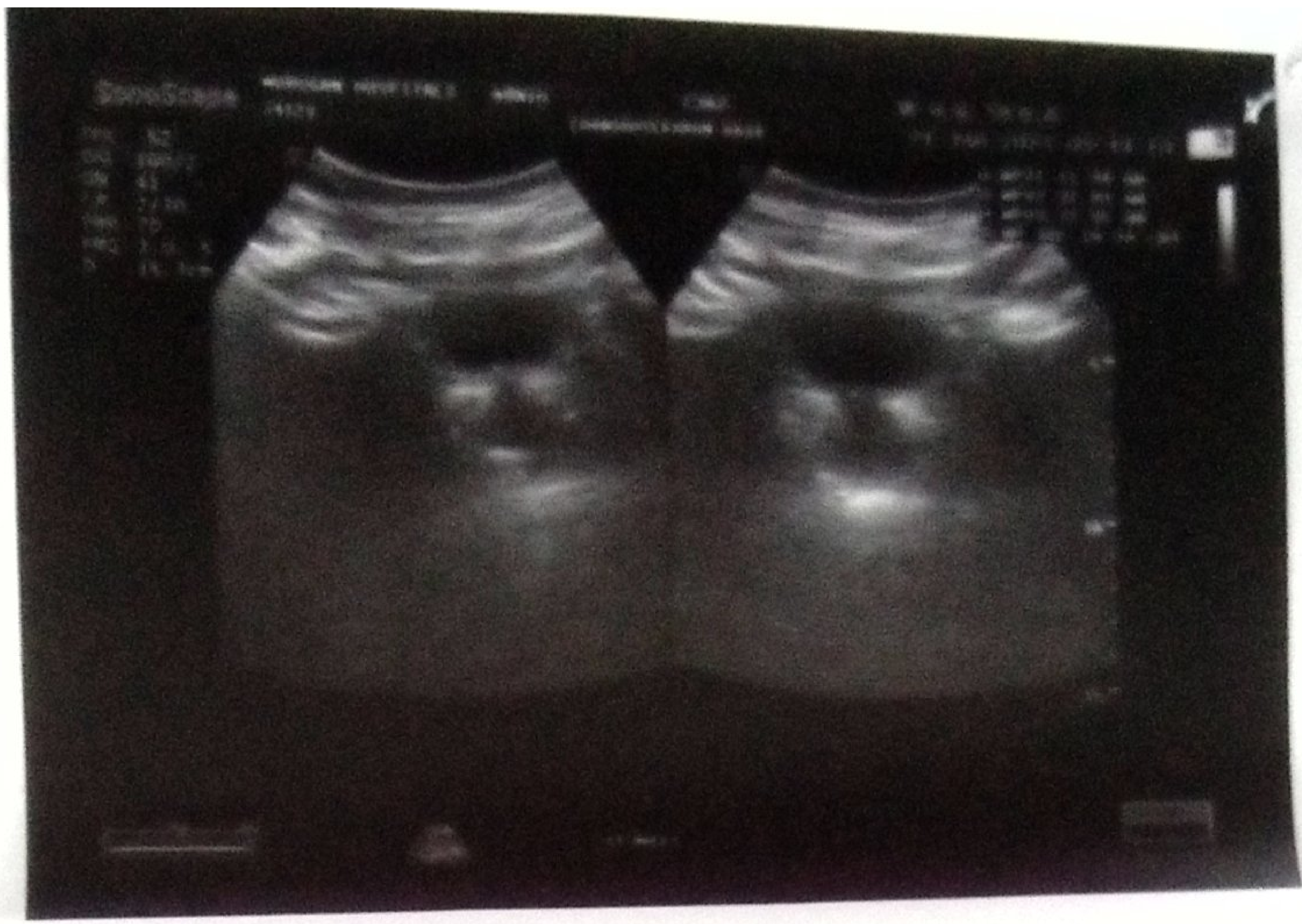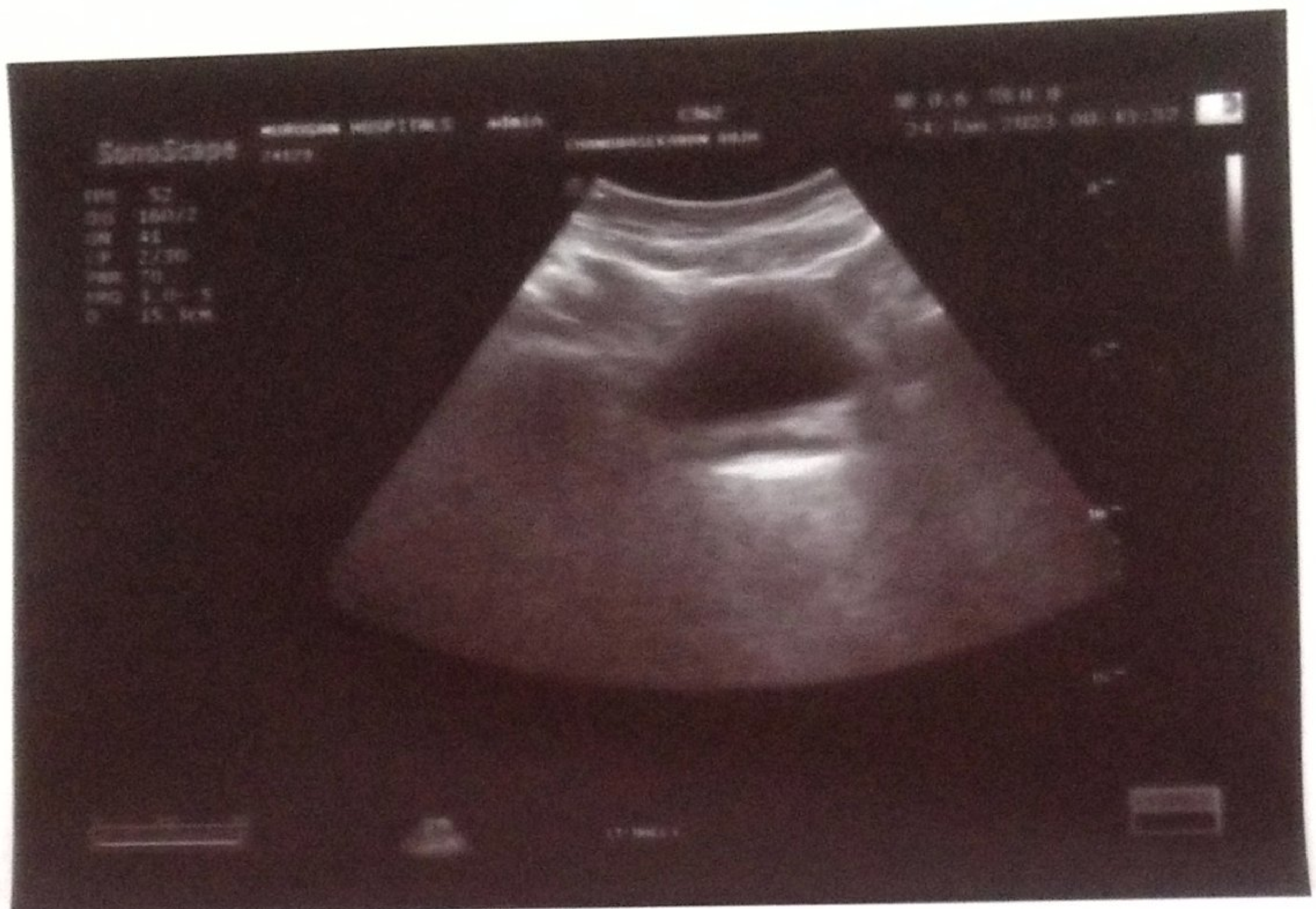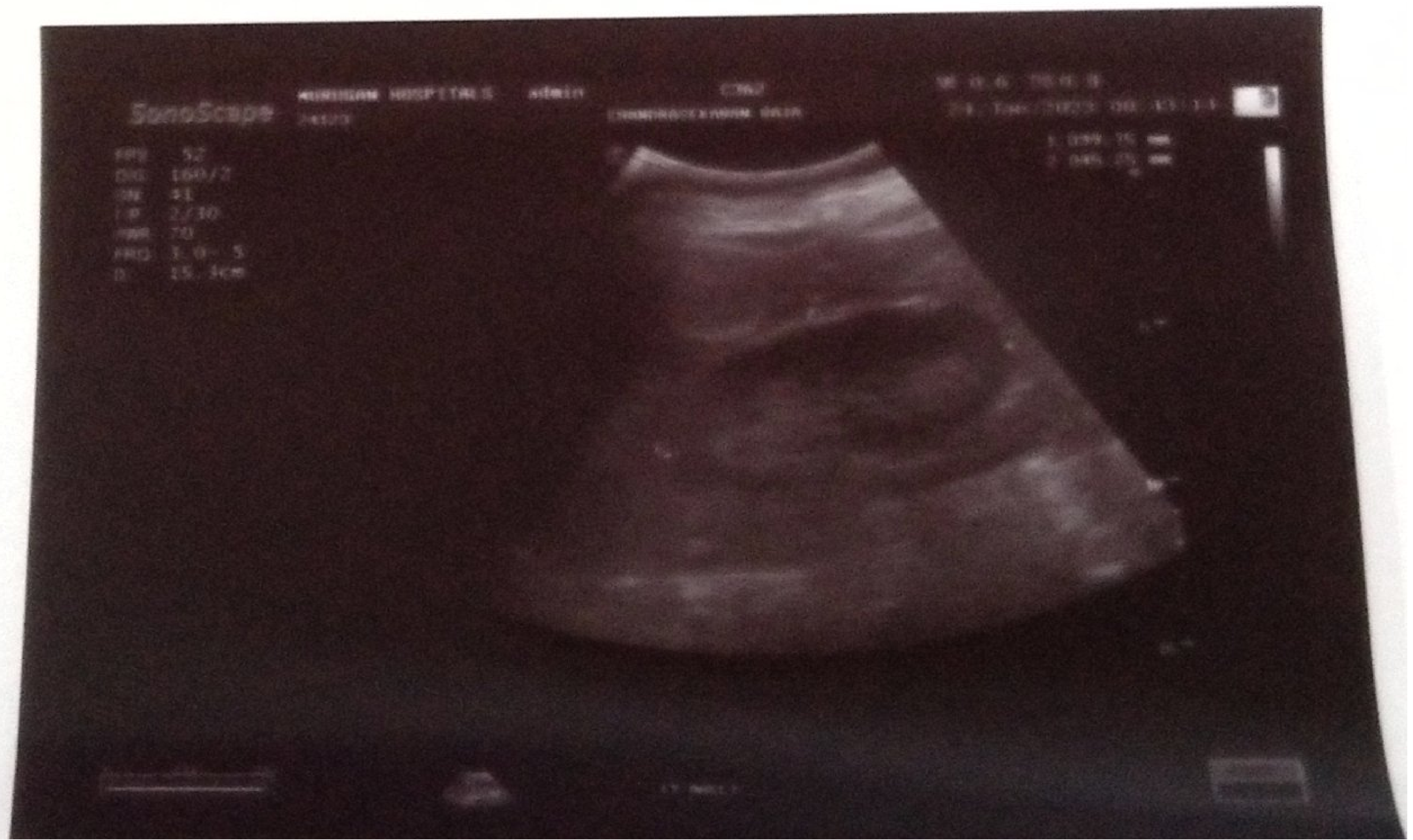

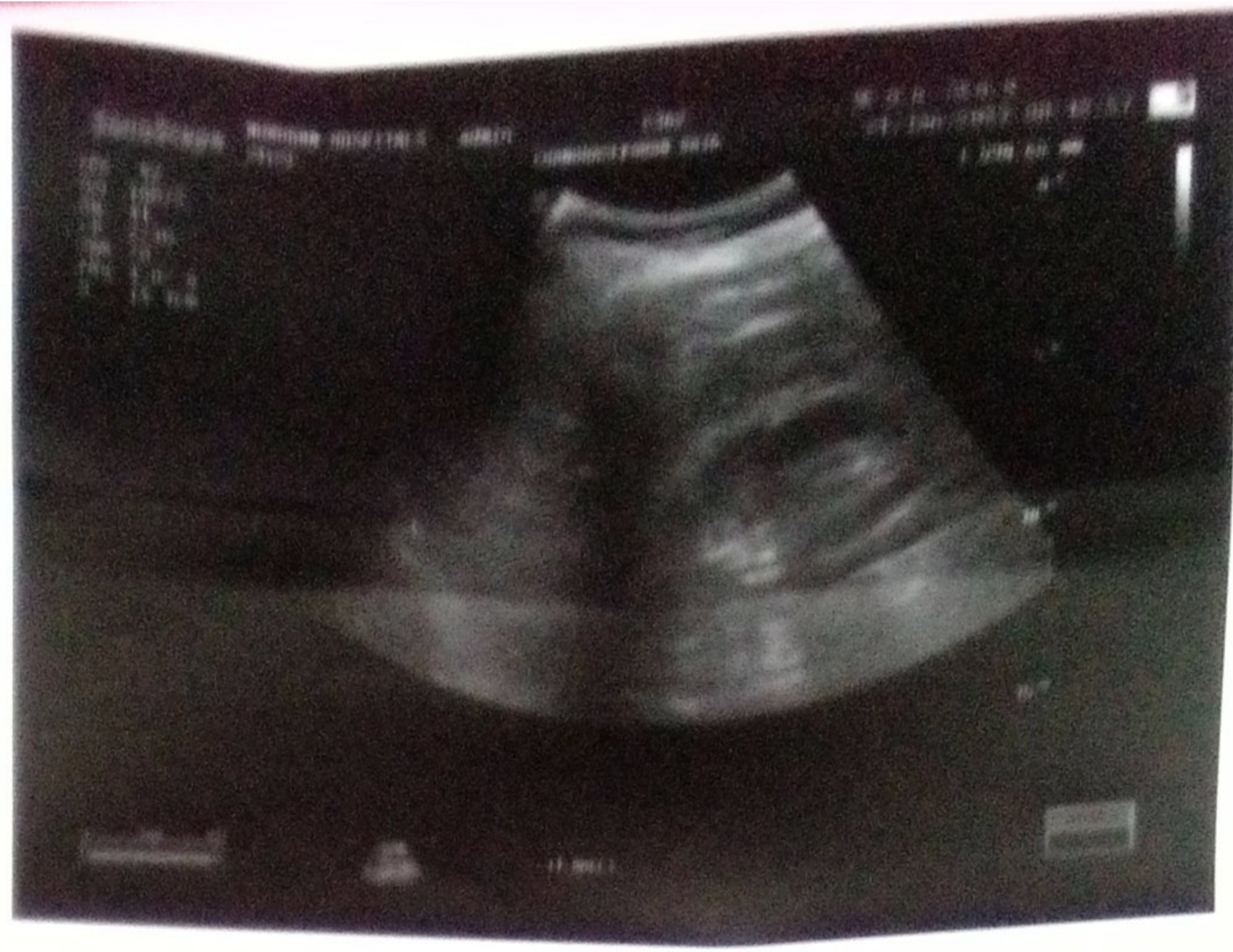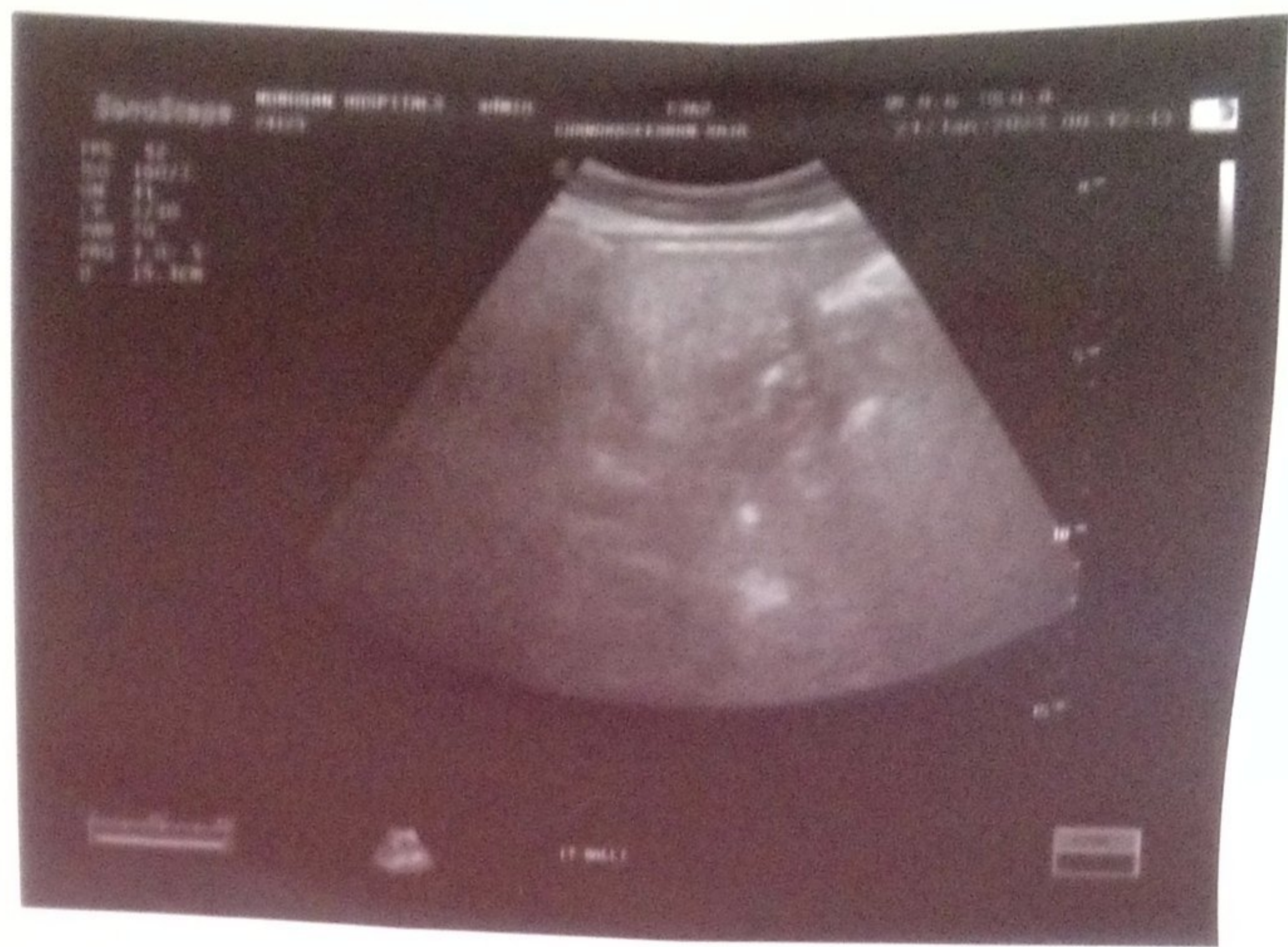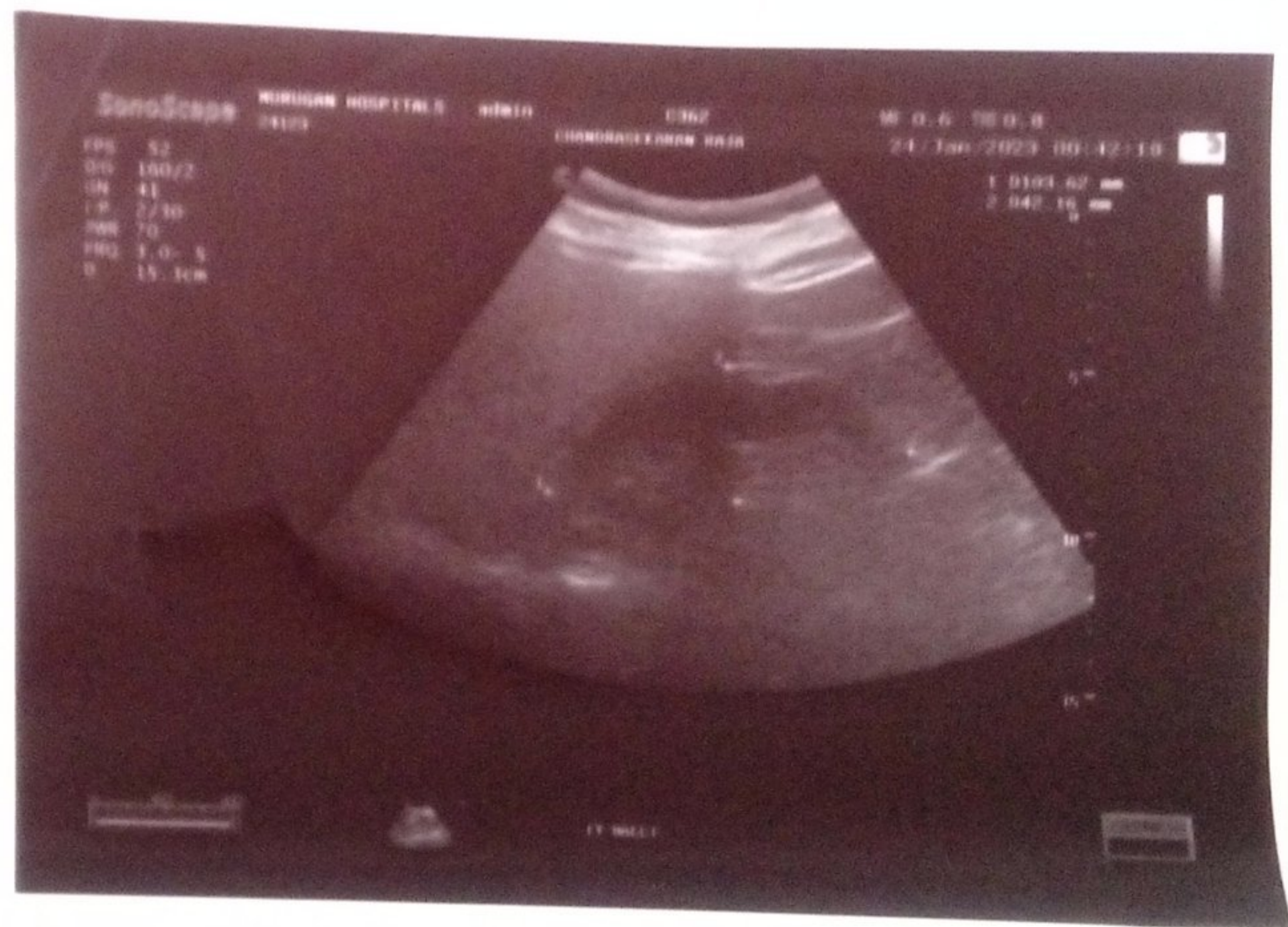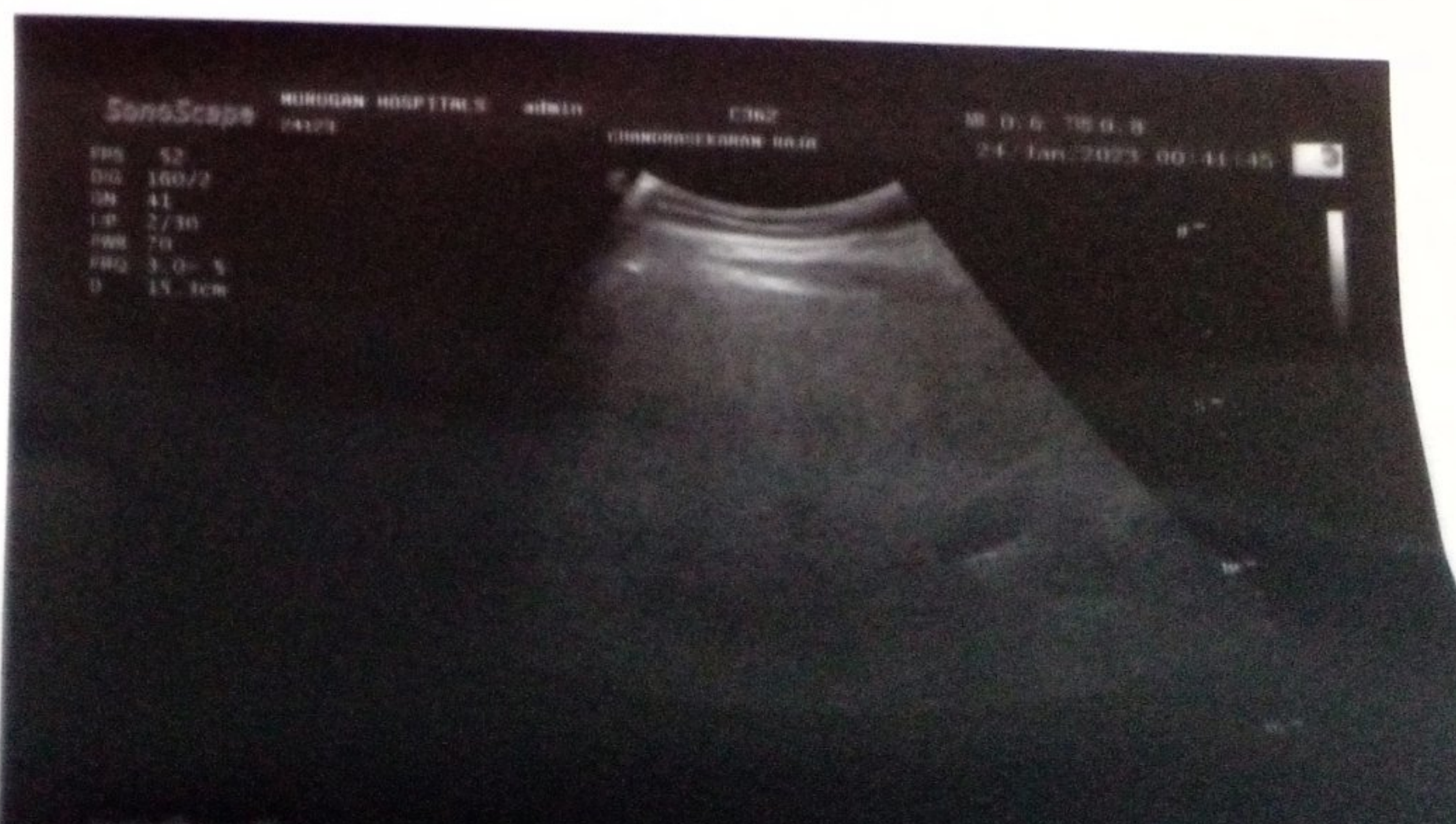



MURUGAN HOSPITALS

HEALING HANDS



ECHO CARDIOGRAM REPORT

NAME : MR. CHANDRASEKHARAN RAJA PATIENT ID : MH20230043368
 AGE/SEX : 65 Years / MALE IP / OP NO : OP21039966
 CONSULTANT : DR. ARUN PRAKASH DATE : 24/01/2023

2D PLAX (mm)

RV - 24 mm
 AO - 33 mm
 LA - 30 mm

M-Mode (mm)

IVS - 13 mm
 PW - 14 mm
 LVD - 41 mm
 LVS - 23 mm
 EF - 74 %
 FS - 43 %

COLOR DOPPLER

Normal

DOPPLER (m/sec)

MITRAL E - 0.4 m/s
 MITRAL A - 0.6 m/s
 PULMONARY - 0.9 m/s
 AORTIC - 0.9 m/s
 TRICUSPID - 0.6 m/s

IMPRESSION:

Concentric LVH mild

No RWMA

Normal LV Systolic function

Grade I left ventricular diastolic dysfunction

Normal RV function

No pulmonary hypertension

No pericardial effusion

No clot/ Vegetation.



DR. S. ARUN PRAKASH MD.DM.,
 CONSULTANT CARDIOLOGIST

Healing Hearts and Lives

about:blank

264/125, Kilpauk Garden Road, Kilpauk, Chennai - 600 010.
 Phone : +91 44 4644 8989 / 75500 53335 | Email : muruganhosp@gmail.com
 Website : www.muruganhospitals.in

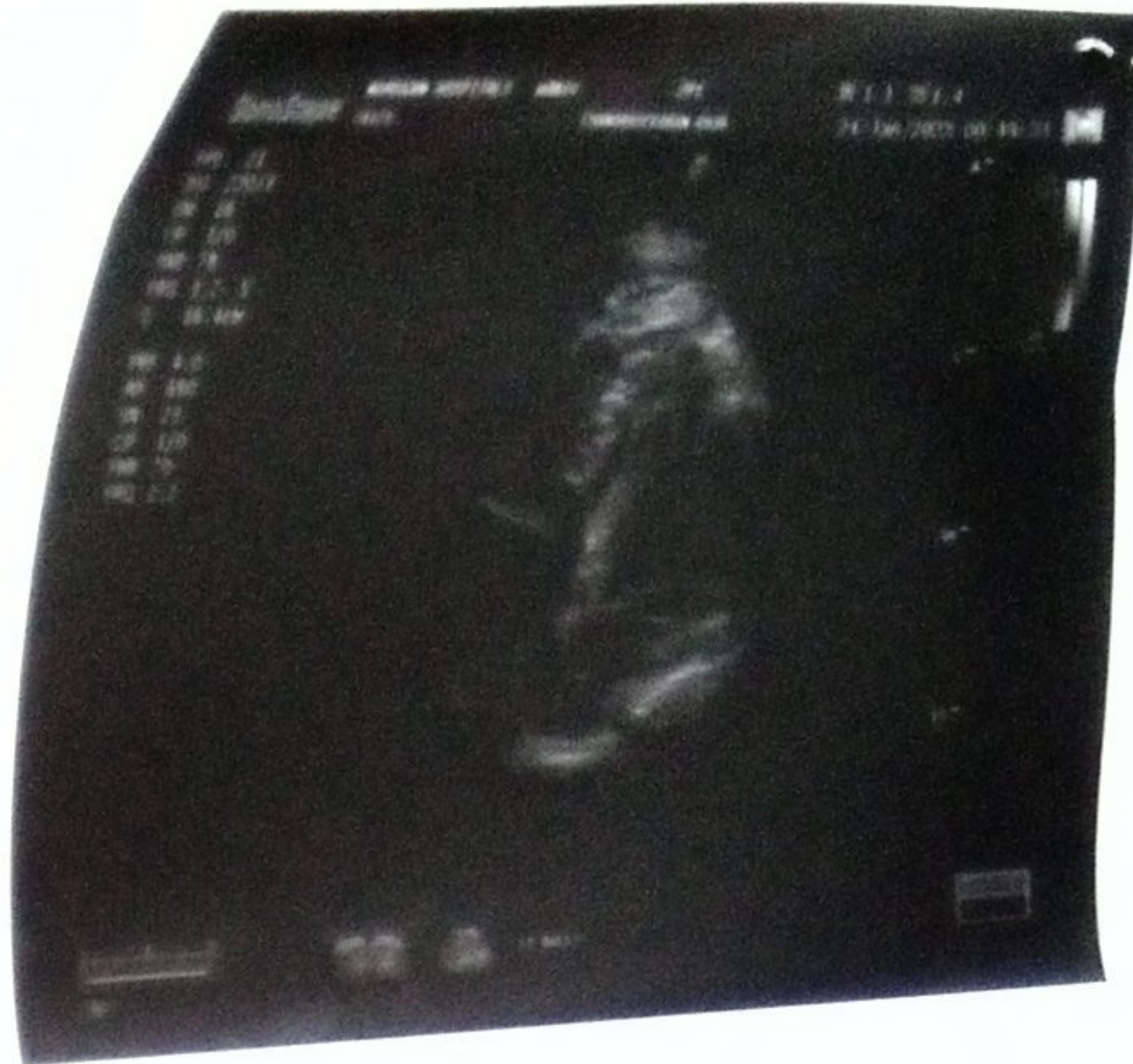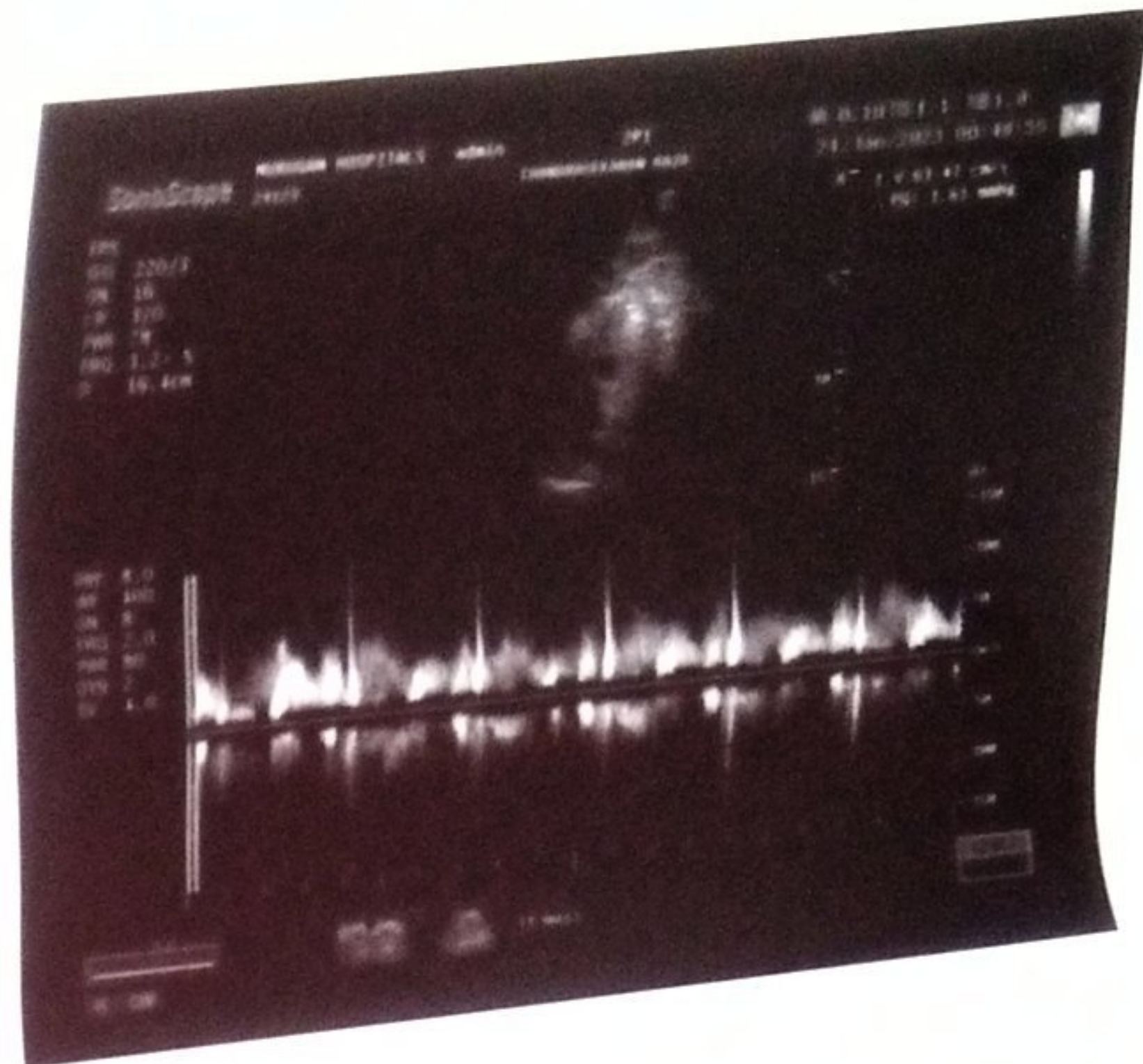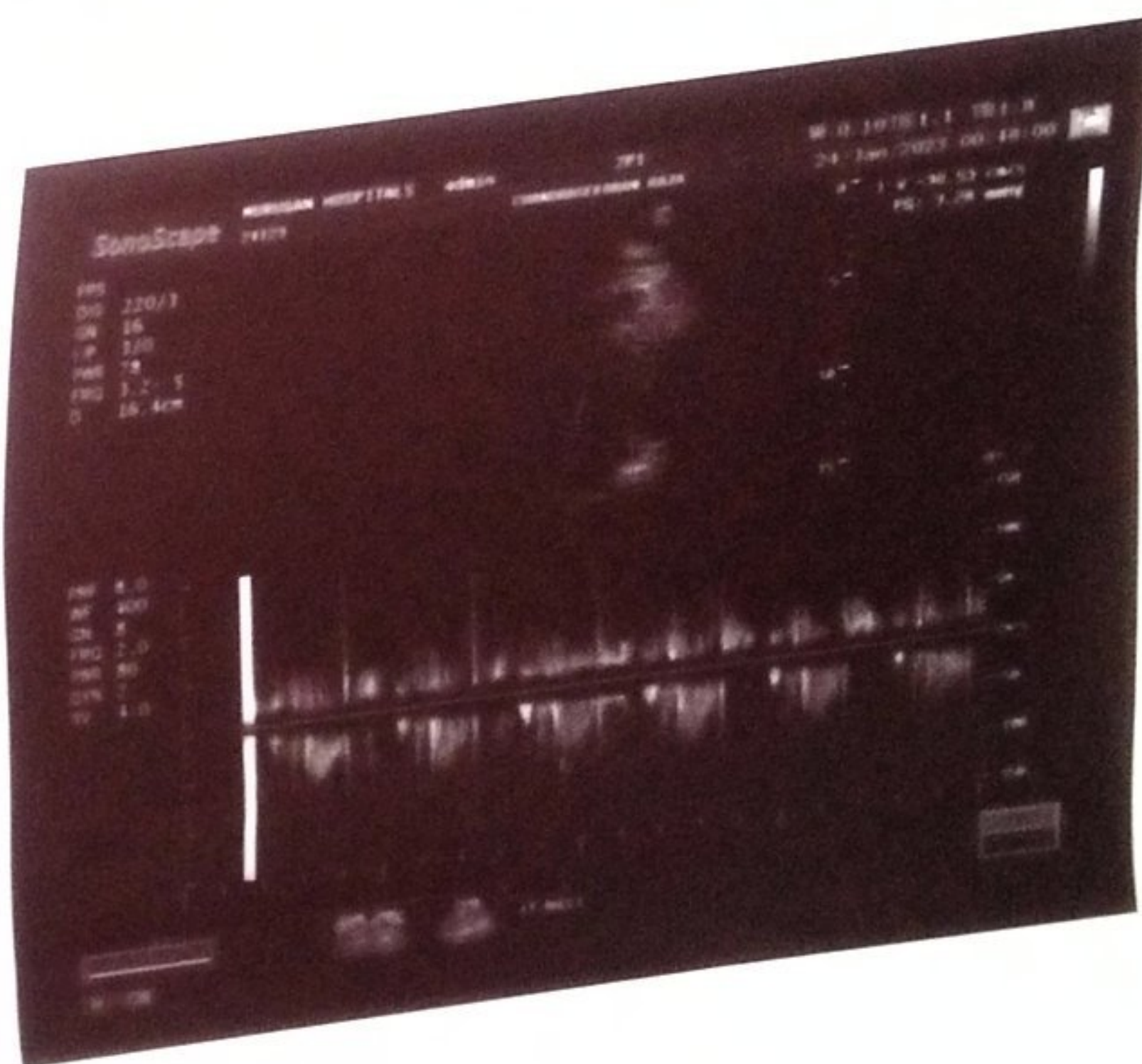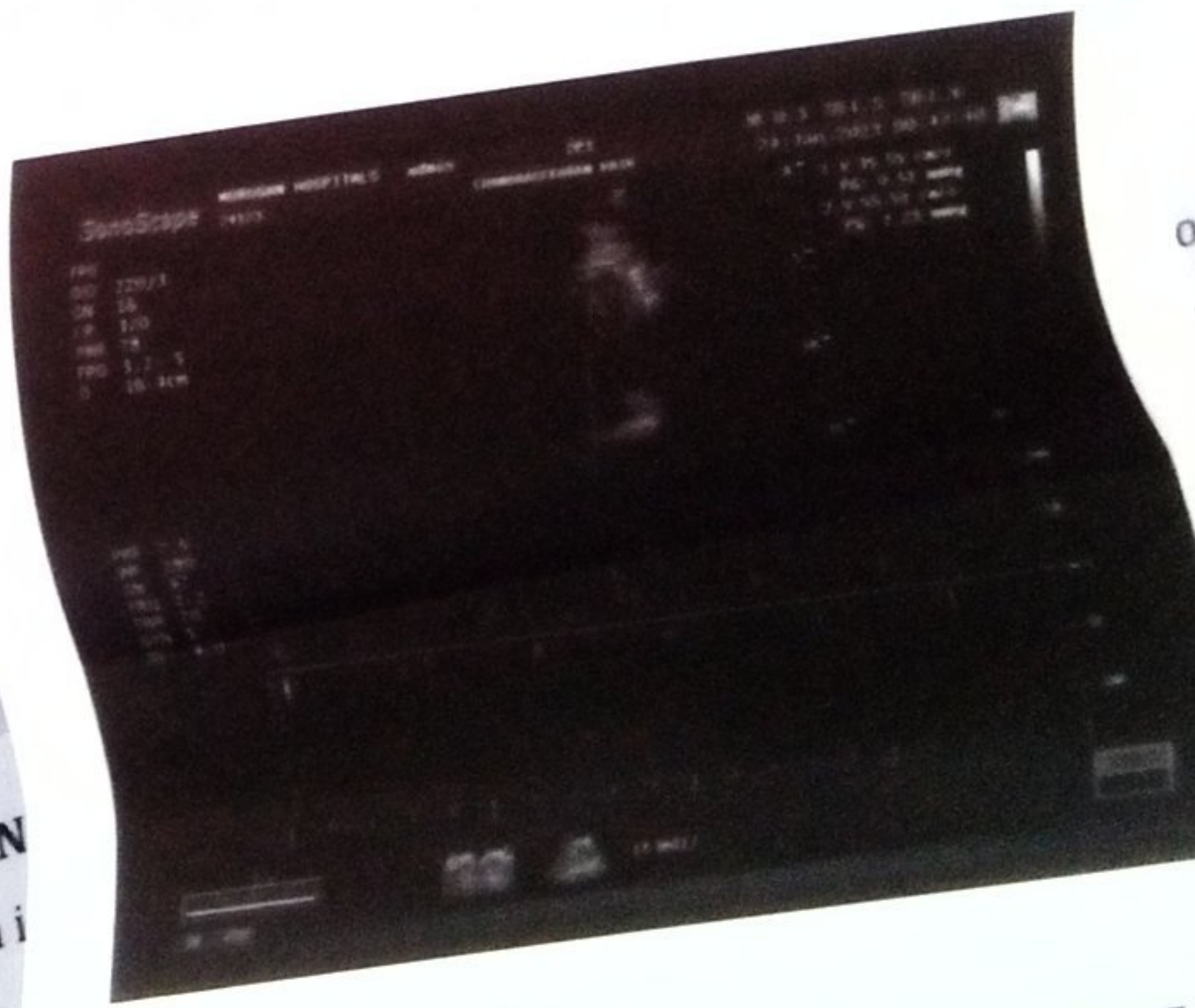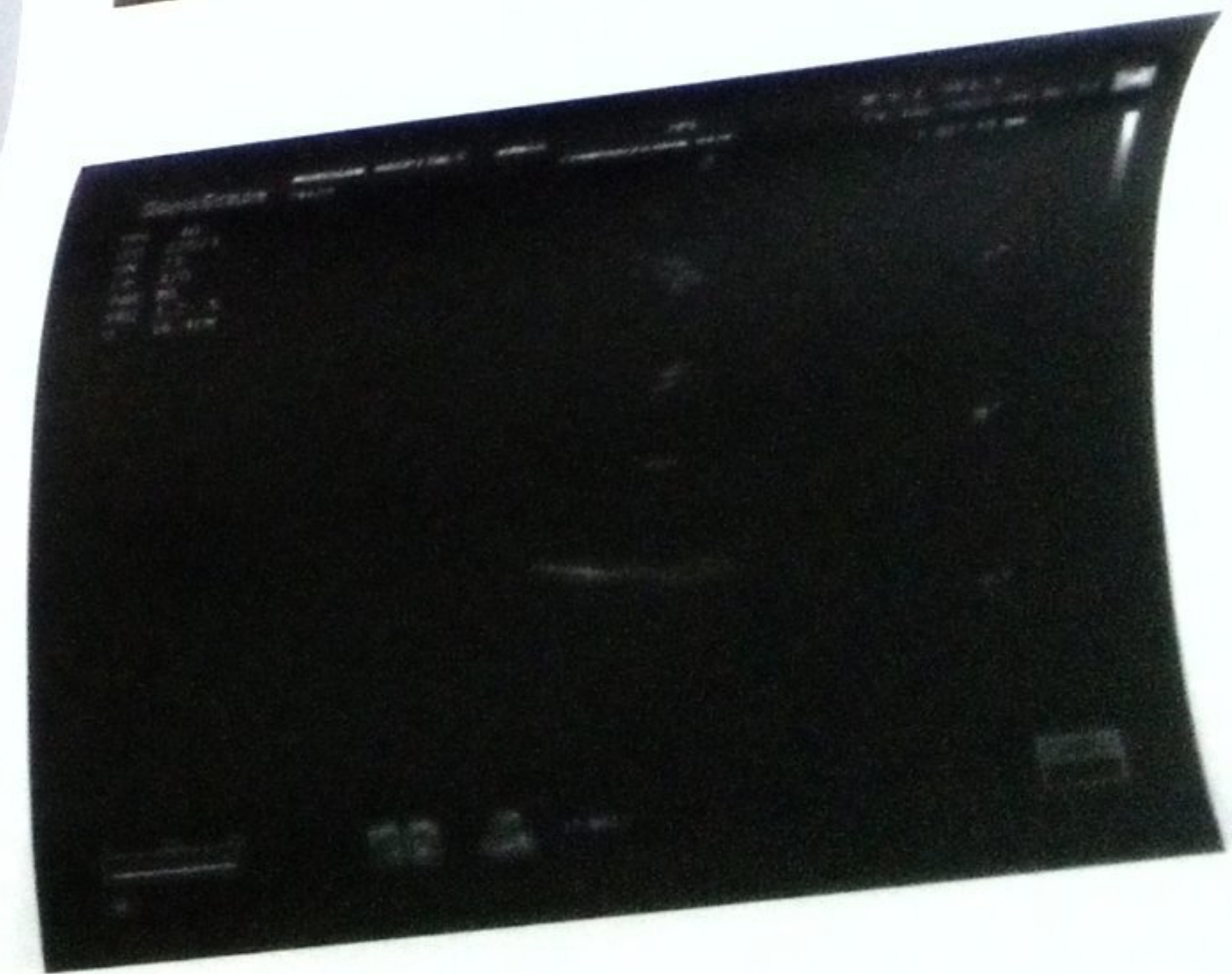

ffe
 KIDN
 tion i

8

1
is

ul

a 2

to

d

1

ID : 2301240005
Name: MR CHANDRASEKHARAN
Sex : Male
Divisions:
HR 97 bpm
P Dur/PR int 86 /140ms
QRS Dur 88 ms
QT/QTc int 333/426 ms
P/QRS/T axis 42/23/114°

Date Time: 2023-01-24 10:26
Age : 65
BP : 130/80 mmHg
Bed No. :
RV5-SV1 amp 1.138/1.031mV
RV5+SV1 amp 2.169mV
RV6-SV2 amp 1.124/1.814mV

Patient ID: : 169 cm
Height : 81 kg
Weight :
Hospital No. :
Minnesota Code
4-5-0 (I, V6)
5-5-0 (V4)
5-2-1 (aVL)

Hospital: MURUGAN HOSPITAL
Diagnosis Info
800: Sinus Rhythm
Normal ECG

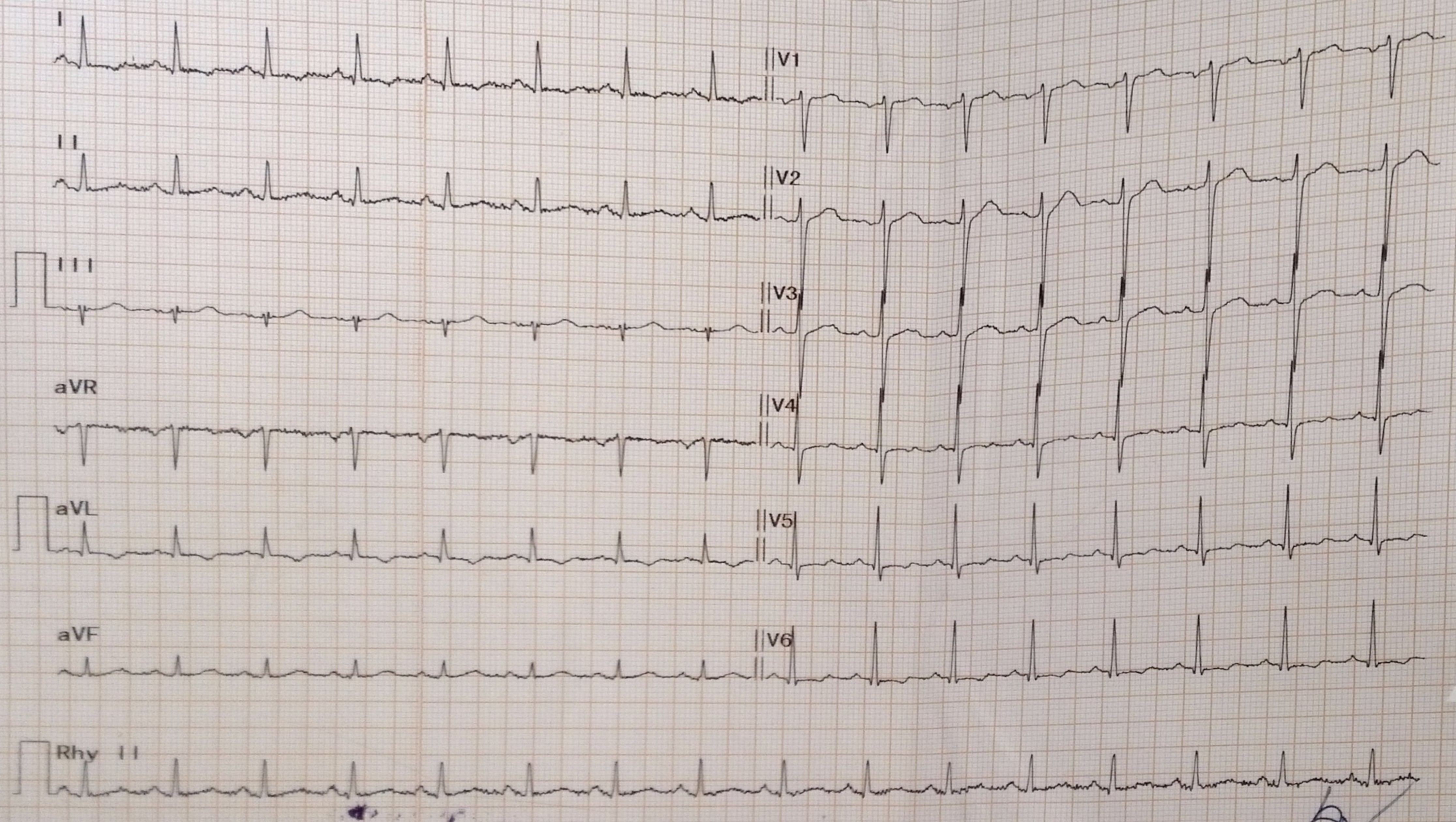

Diagnosis for reference. ask your doctor to confirm
AUTO PRINT 6X2+1R 97bpm 10 mm/mV 0.50Hz-45Hz AC 50Hz 25 mm/sec

Confirmed By: **SIDHARTHADITHYAN**
Consultant Cardiologist
Reg No 62979

Signature



MURUGAN HOSPITALS

HEALING HANDS



LAB REPORT

Patient Name : Mr. CHANDRASEKHARAN RAJA
Age / Gender : 65-Years / Male
UHID ID : MH20230043368
Doctor Name : Dr. ARUN PRAKASH

OP Report No. : INVA2108563
Bill No. : INV2207137
Sample Date : 24/01/2023 - 08:30 AM
Report Date : 24/01/2023 - 03:09 PM

Test Name	Result	Units	Reference Interval
HAEMATOLOGY			
Complete Blood Cell Count(CBC)			
HAEMOGLOBIN	15.7	gms/dl	male :13.0 - 17.0 female :12.0 - 15.0
PACKED CELL VOLUME	49.2	%	male : 40 - 50 female : 36 - 46
RBC COUNT	5.47	millions cells/cu.mm	female: 3.8 - 4.8 male : 4.5 - 5.5
TOTAL WBC	7,600	Cells/Cumm	4,000 - 11,000
Differential Count			
NEUTROPHILS	<u>71</u>	%	40 - 65
LYMPHOCYTES	<u>25</u>	%	30-50
EOSINOPHILS	04	%	01-06
MONOCYTES	<u>00</u>	%	1-10
BASOPHILS	00	%	0-2
ESR 60 MTS	05	mm	5 - 20
PLATELET COUNT	2.17	Lakhs/cumm	1.5 - 4.5
MCV	90.1	fL	76 - 96
MCH	28.7	pg	27 - 32
MCHC	31.9	gms/dl	30 - 36

INTERPRETATION: Test done on automated three part cell counter, all abnormal results are reviewed and confirmed microscopically.

BLOOD GROUPING & RH TYPING " A " positive

Page 1 of 5

Healing Hearts and Lives

264/125, Kilpauk Garden Road, Kilpauk, Chennai - 600 010.
Phone : +91 44 4644 8989 / 75500 53335 | Email : muruganhosp@gmail.com
Website : www.muruganhospitals.in



MURUGAN HOSPITALS

HEALING HANDS



LAB REPORT

Patient Name : Mr. CHANDRASEKHARAN RAJA
Age / Gender : 65-Years / Male
UHID ID : MH20230043368
Doctor Name : Dr. ARUN PRAKASH

OP Report No. : INVA2108563
Bill No. : INV2207137
Sample Date : 24/01/2023 - 08:30 AM
Report Date : 24/01/2023 - 03:09 PM

Test Name	Result	Units	Reference Interval
BIO CHEMISTRY			
BLOOD SUGAR FASTING	110	mgs/dl	70-110
BLOOD SUGAR POST PRANDIAL	142	mgs/dl	80- 160
SERUM CREATININE	1.0	mg/dl	0.6-1.4
SERUM URIC ACID	6.5	mg/dl	male 3.1-7.0 , female 2.5-5.6
LIPID PROFILE			
TOTALCHOLESTEROL	<u>235</u>	mg/dl	< 200
TRIGLYCERIDE	<u>223</u>	mg/dl	< 150
HDL	49	mg/dl	35 - 80
VLDL	<u>44</u>	mg/dl	2 to 30
LDL	<u>142</u>	mg/dl	<130
CHOLESTEROL/ HDL RATIO	4.7	mg/dl	

Healing Hearts and Lives

264/125, Kilpauk Garden Road, Kilpauk, Chennai - 600 010.
Phone : +91 44 4644 8989 / 75500 53335 | Email : muruganhosp@gmail.com
Website : www.muruganhospitals.in



MURUGAN HOSPITALS

HEALING HANDS



LAB REPORT

Patient Name : Mr. CHANDRASEKHARAN RAJA
 Age / Gender : 65-Years / Male
 UHID ID : MH20230043368
 Doctor Name : Dr. ARUN PRAKASH

OP Report No. : INVA2108563
 Bill No. : INV2207137
 Sample Date : 24/01/2023 - 08:30 AM
 Report Date : 24/01/2023 - 03:09 PM

Test Name	Result	Units	Reference Interval
LIVER FUNCTION TEST			
BILLIRUBIN(TOTAL)	0.5	mg/dl	0.0 -1.0
BILLIRUBIN(DIRECT)	0.2	mg/dl	0.1- 0.30
BILLIRUBIN(INDIRECT)	0.5	mg/dl	0.2-0.8
SGOT	19	IU/L	0-38
SGPT	20	IU/L	0.0-40
ALKALINE PHOSPHATASE	77	IU/L	40-140
			4-6Years 93-309
			13-15Years 74-390
TOTAL PROTEIN	7.7	gm/dl	6.6-8.7
ALBUMIN	4.7	gm/dl	3.5 - 5.5
GLOBULIN	3.0	gm/dl	2.0-3.5
AG RATIO	1.5		
BLOOD UREA NITROGEN	7.1	mg/dl	7-21
HBA1C	6.2	%	normal: <6.0 good control: 6.1-7.0 fair control: 7.1- 8.0 poor control:8.1 -10.0 unsatisfactory: >10.0

Healing Hearts and Lives

264/125, Kilpauk Garden Road, Kilpauk, Chennai - 600 010.

Phone : +91 44 4644 8989 / 75500 53335 | Email : muruganhosp@gmail.com

Website : www.muruganhospitals.in



MURUGAN HOSPITALS

HEALING HANDS



LAB REPORT

Patient Name : Mr. CHANDRASEKHARAN RAJA
Age / Gender : 65-Years / Male
UHID ID : MH20230043368
Doctor Name : Dr. ARUN PRAKASH

OP Report No. : INVA2108563
Bill No. : INV2207137
Sample Date : 24/01/2023 - 08:30 AM
Report Date : 24/01/2023 - 03:09 PM

Test Name	Result	Units	Reference Interval
<u>CLINICAL PATHOLOGY</u>			
URINE SUGAR (F)	Nil		
URINE SUGAR (PP)	Nil		
URINE ROUTINE			
COLOUR	Pale yellow		
APPEARANCE	Clear		
REACTION	Acidic		
SUGAR	Nil		
ALBUMIN	Nil		
DEPOSITES			
PUS CELLS	2 - 3	/ HPF	
EPI CELLS	2 - 3	/ HPF	
RBC COUNT	Nil	/ HPF	
CAST	Nil		
CRYSTALS	Nil		
OTHERS	Nil		
<u>ENDOCRINOLOGY</u>			
T3	0.883	ng/ml	0.52-1.85
T4	6.737	ug/dl	5.0 -13.0 ug/dl
TSH	1.736	uIU/ml	0.39 - 6.16 uiu/ml

Healing Hearts and Lives

264/125, Kilpauk Garden Road, Kilpauk, Chennai - 600 010.
Phone : +91 44 4644 8989 / 75500 53335 | Email : muruganhosp@gmail.com
Website : www.muruganhospitals.in



MURUGAN HOSPITALS

HEALING HANDS



LAB REPORT

Patient Name : Mr. CHANDRASEKHARAN RAJA
Age / Gender : 65-Years / Male
UHID ID : MH20230043368
Doctor Name : Dr. ARUN PRAKASH

OP Report No. : INVA2108563
Bill No. : INV2207137
Sample Date : 24/01/2023 - 08:30 AM
Report Date : 24/01/2023 - 03:09 PM

Test Name	Result	Units	Reference Interval
-----------	--------	-------	--------------------

MALATHI

Verified by

*** End of Report ***



PAVITHRA
Pathologist
Reg. No.: 78256

MH

Healing Hearts and Lives

264/125, Kilpauk Garden Road, Kilpauk, Chennai - 600 010.
Phone : +91 44 4644 8989 / 75500 53335 | Email : muruganhosp@gmail.com
Website : www.muruganhospitals.in



MURUGAN HOSPITALS

HEALING HANDS

NAME :MR.CHANDRASEKHARAN
AGE /GENDER:33YRS/ MALE
CONSULTANT: DR.ARUNPRAKASH

UHID : MH20220043368
IP/OP : OP
DATE : 24.01.2023

X-RAY CHEST (PA VIEW)

- The cardio thoracic ratio is normal
- The heart size and configuration are within normal limits
- The aortic arch is normal
- The lung fields show normal broncho- Vascular markings
- Both the pulmonary hila are normal in size
- The costophrenic and cardiophrenic recesses and the domes of diaphragm are normal
- The bones and soft tissues of the chest wall show no abnormality

IMPRESSION:

Normal Study



264/125, Kilpauk Garden Road, Kilpauk, Chennai - 600 010.

☎ : +91 44 4644 8989 / 75500 53335 email : muruganhosp@gmail.com

Website : www.muruganhospitals.in

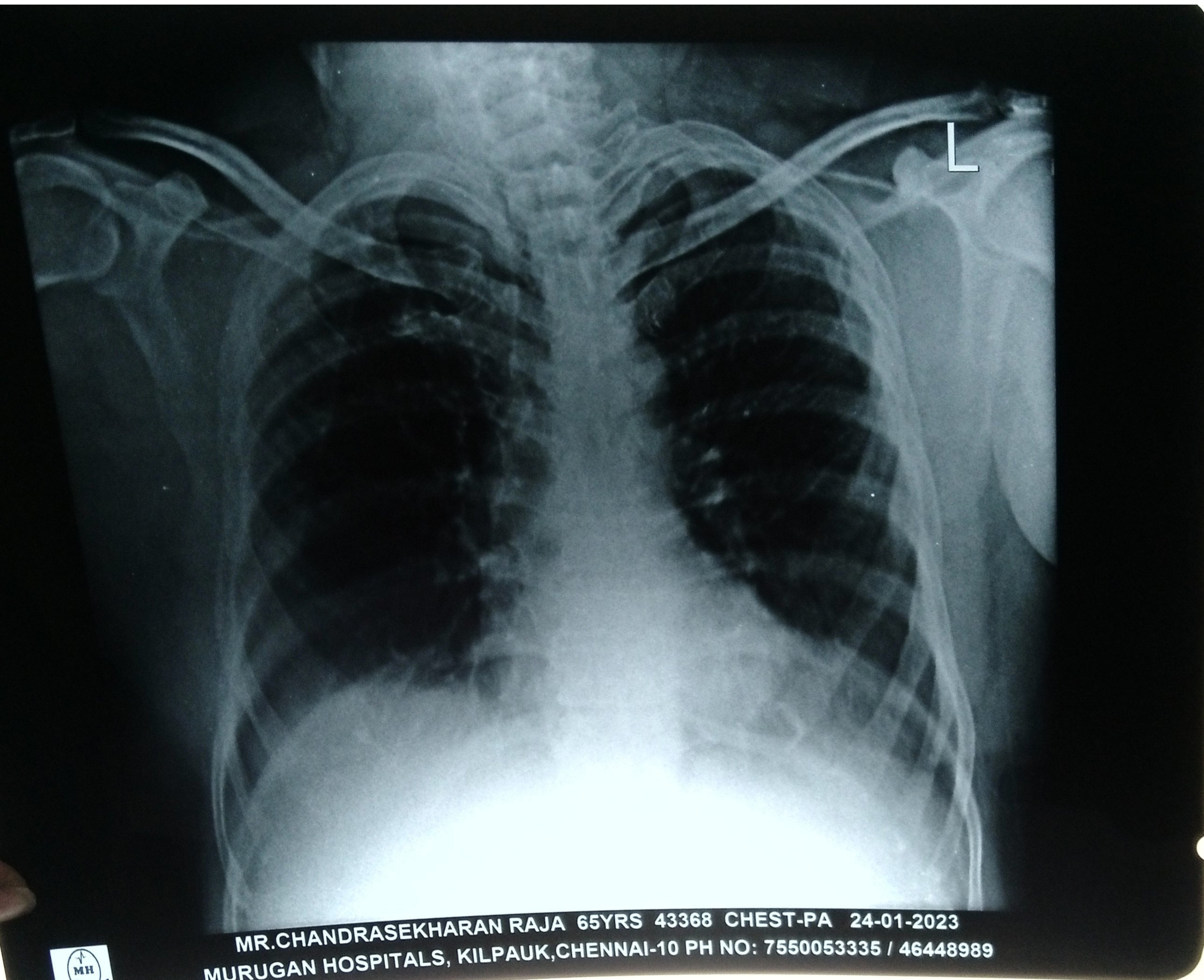

MR. CHANDRASEKHARAN RAJA 65YRS 43368 CHEST-PA 24-01-2023
MURUGAN HOSPITALS, KILPAUK, CHENNAI-10 PH NO: 7550053335 / 46448989

