

Age **29** **8** **1**  
years months days

Gender **Female**

Heart Rate **112 bpm**

**Patient Vitals**

BP: NA

Weight: NA

Height: NA

Pulse: NA

Spo2: NA

Resp: NA

Others: \_\_\_\_\_

**Measurements**

QSRD: 82 ms

QT: 330 ms

QTc: 450 ms

PR: 128 ms

P-R-T: 57° 41° 40°



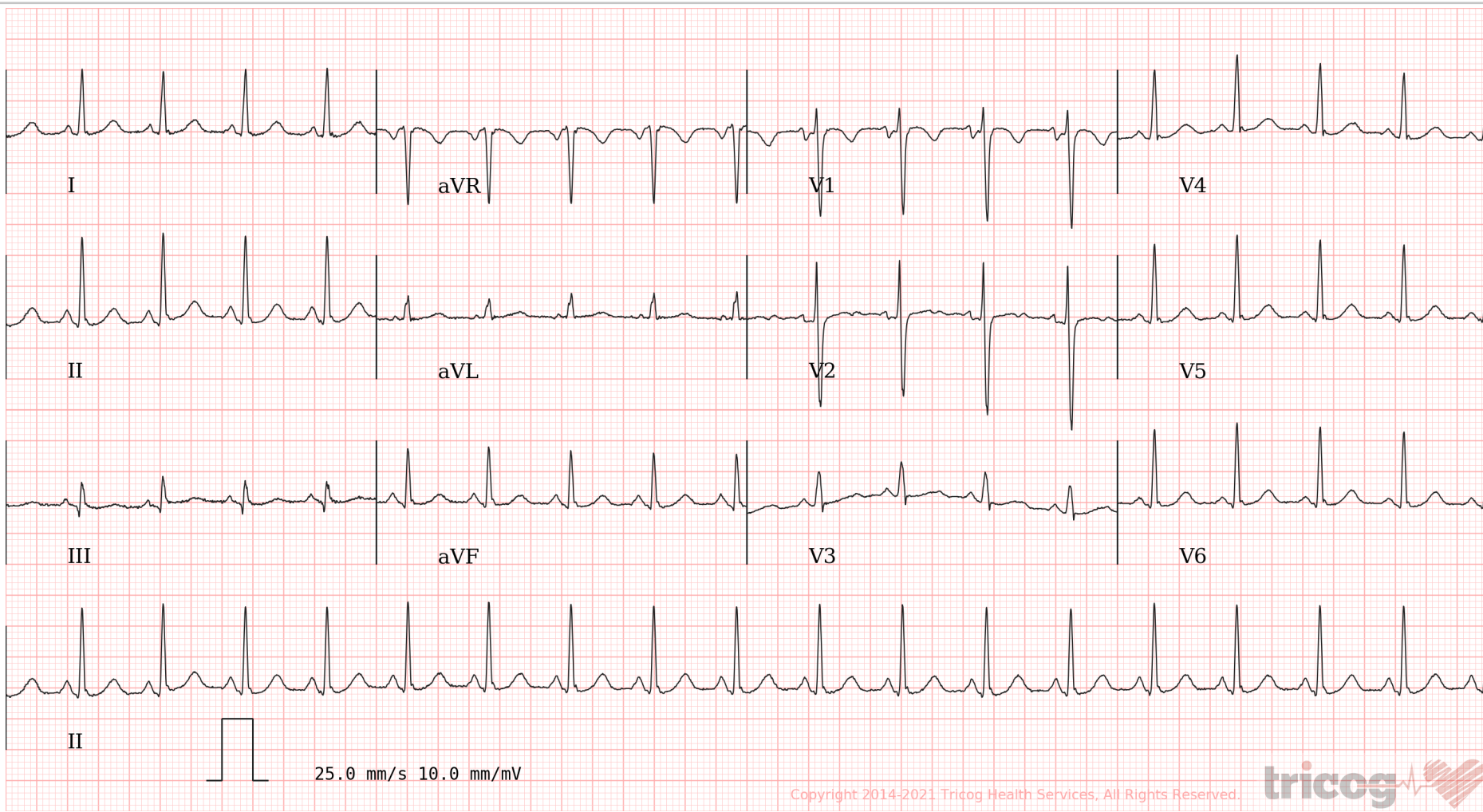

Copyright 2014-2021 Tricog Health Services, All Rights Reserved.



**ECG Within Normal Limits: Sinus Tachycardia. Otherwise. Please correlate clinically.**

REPORTED BY

*Dr. Anand N Motwani*

Dr. Anand N Motwani  
M.D (General Medicine)  
Reg No 39329 M.M.C