



LAB REPORT

Patient Name : Mr. JAYARAJ
Age / Gender : 36-Years / Male
UHID ID : MH20220040984
Doctor Name : Dr. ARUN PRAKASH

OP Report No. : INVA2107491
Bill No. : INV2204812
Sample Date : 23/10/2022 - 10:09 AM
Report Date : 23/10/2022 - 06:05 PM

Test Name	Result	Units	Reference Interval
HAEMATOLOGY			
Complete Blood Cell Count(CBC)			
HAEMOGLOBIN	14.4	gms/dl	male :13.0 - 17.0 female :12.0 - 15.0
PACKED CELL VOLUME	43.0	%	male : 40 - 50 female : 36 - 46
RBC COUNT	<u>4.85</u>	millions cells/cu.mm	female: 3.8 - 4.8 male : 4.5 - 5.5
TOTAL WBC	6,400	Cells/Cumm	4,000 - 11,000
Differential Count			
NEUTROPHILS	<u>67</u>	%	40 - 65
LYMPHOCYTES	<u>28</u>	%	30-50
EOSINOPHILS	05	%	01-06
MONOCYTES	<u>00</u>	%	1-10
BASOPHILS	00	%	0-2
ESR 60 MTS	05	mm	5 - 20
PLATELET COUNT	2.45	Lakhs/cumm	1.5 - 4.5
MCV	88.8	fL	76 - 96
MCH	29.6	pg	27 - 32
MCHC	32.4	gms/dl	30 - 36

INTERPRETATION: Test done on automated three part cell counter, all abnormal results are reviewed and confirmed microscopically.

BLOOD GROUPING & RH TYPING " O " POSITIVE

Healing Hearts and Lives

264/125, Kilpauk Garden Road, Kilpauk, Chennai - 600 010.
Phone : +91 44 4644 8989 / 75500 53335 | Email : muruganhosp@gmail.com
Website : www.muruganhospitals.in



LAB REPORT

Patient Name : Mr. JAYARAJ
Age / Gender : 36-Years / Male
UHID ID : MH20220040984
Doctor Name : Dr. ARUN PRAKASH

OP Report No. : INVA2107491
Bill No. : INV2204812
Sample Date : 23/10/2022 - 10:09 AM
Report Date : 23/10/2022 - 06:05 PM

Test Name	Result	Units	Reference Interval
BIO CHEMISTRY			
BLOOD SUGAR FASTING	84	mgs/dl	70-110
BLOOD SUGAR POST PRANDIAL	93	mgs/dl	80- 160
SERUM CREATININE	0.9	mg/dl	0.6-1.4
SERUM URIC ACID	7.0	mg/dl	male 3.1-7.0 , female 2.5-5.6
LIPID PROFILE			
TOTALCHOLESTEROL	151	mg/dl	< 200
TRIGLYCERIDE	65	mg/dl	< 150
HDL	41	mg/dl	35 - 80
VLDL	13	mg/dl	2 to 30
LDL	97	mg/dl	<130
CHOLESTEROL/ HDL RATIO	3.6	mg/dl	



MURUGAN HOSPITALS

HEALING HANDS



LAB REPORT

Patient Name : Mr. JAYARAJ
 Age / Gender : 36-Years / Male
 JHID ID : MH20220040984
 Doctor Name : Dr. ARUN PRAKASH

OP Report No. : INVA2107491
 Bill No. : INV2204812
 Sample Date : 23/10/2022 - 10:09 AM
 Report Date : 23/10/2022 - 06:05 PM

Test Name	Result	Units	Reference Interval
LIVER FUNCTION TEST			
BILLIRUBIN(TOTAL)	0.7	mg/dl	0.0 -1.0
BILLIRUBIN(DIRECT)	0.2	mg/dl	0.1- 0.30
BILLIRUBIN(INDIRECT)	0.5	mg/dl	0.2-0.8
SGOT	25	IU/L	0-38
SGPT	26	IU/L	0.0-40
ALKALINE PHOSPHATASE	78	IU/L	40-140 4-6Years 93-309 13-15Years 74-390
TOTAL PROTEIN	7.0	gm/dl	6.6-8.7
ALBUMIN	4.5	gm/dl	3.5 - 5.5
GLOBULIN	2.5	gm/dl	2.0-3.5
AG RATIO	1.6		
GAMMA G T	22	U/L	male<49 female<32
BLOOD UREA NITROGEN	8.8	mg/dl	7-21
HBA1C	5.2	%	normal: <6.0 good control: 6.1-7.0 fair control: 7.1- 8.0 poor control:8.1 -10.0 unsatisfactory: >10.0

Healing Hearts and Lives

264/125, Kilpauk Garden Road, Kilpauk, Chennai - 600 010.
 Phone : +91 44 4644 8989 / 75500 53335 | Email : muruganhosp@gmail.com
 Website : www.muruganhospitals.in



MURUGAN HOSPITALS

HEALING HANDS



LAB REPORT

Patient Name : Mr. JAYARAJ
 Age / Gender : 36-Years / Male
 UHID ID : MH20220040984
 Doctor Name : Dr. ARUN PRAKASH

OP Report No. : INVA2107491
 Bill No. : INV2204812
 Sample Date : 23/10/2022 - 10:09 AM
 Report Date : 23/10/2022 - 06:05 PM

Test Name	Result	Units	Reference Interval
CLINICAL PATHOLOGY			
URINE SUGAR (PP)	Nil		
URINE ROUTINE			
COLOUR	Yellow		
APPEARANCE	Clear		
REACTION	Acidic		
SUGAR	Nil		
ALBUMIN	Nil		
DEPOSITES			
PUS CELLS	2 - 3	/ HPF	
EPI CELLS	1 - 2	/ HPF	
RBC COUNT	Nil	/ HPF	
CAST	Nil		
CRYSTALS	Nil		
OTHERS	Nil		

NITHYALAB
 Verified by

*** End of Report ***



Healing Hearts and Lives



LAB REPORT

NAME	: MR. JAYARAJ	SAMPLE NO	: 3822101414
PIN	: AND22380153913	COLLECTED ON	: 23/10/2022 05:34 PM
AGE/GENDER	: 36 Year(s)/Male	RECEIVED ON	: 23/10/2022 05:35 PM
REFERRED BY	: Dr. ARUN PRAKASH	REPORTED ON	: 23/10/2022 07:12 PM
CLIENT NAME	: MURUGAN HOSPITAL	REPRINT DATE	: 23/10/2022 07:12 PM

Test	Obtained Value	Units	Bio.Ref.Intervals
CLINICAL PATHOLOGY			
Stool Routine			
General Examination (Stool)			
Colour	Brownish yellow		Yellow to Brown
Form & Consistency	Semi Liquid		Semi solid
Mucus	Present		Absent
Blood	Present		Absent
Chemical Examination (Stool)			
pH(pH strip test)	ACIDIC		Variable depending on food
Microscopy (Saline and Iodine mount) (Stool)			
Cyst	Not Present		Absent
Ova	Not Present		Absent
Trophozoites	Not Present		
Red Blood Cells	10-15 /Hpf	/hpf	Absent
Pus Cells	8-10	/hpf	0-5
Epithelial Cells	Not Present	/hpf	0-4
OTHER	Not present		

-- End of Report --

Malika
Dr. Malika Ravindran Ph.D
Chief Biochemist

Healing Hearts and Lives

264/125, Kilpauk Garden Road, Kilpauk, Chennai - 600 010.
Phone : +91 44 4644 8989 / 75500 53335 | Email : muruganhosp@gmail.com
Website : www.muruganhospitals.in



LAB REPORT

NAME	: MR. JAYARAJ	SAMPLE NO	: 3822101414
PIN	: AND22380153913	COLLECTED ON	: 23/10/2022 05:34 PM
AGE/GENDER	: 36 Year(s)/Male	RECEIVED ON	: 23/10/2022 05:35 PM
REFERRED BY	: Dr.ARUN PRAKASH	REPORTED ON	: 23/10/2022 07:12 PM
CLIENT NAME	: MURUGAN HOSPITAL	REPRINT DATE	: 23/10/2022 07:12 PM

Test	Obtained Value	Units	Bio.Ref.Intervals
IMMUNOASSAY			
PSA(Prostate Specific Antigen) - Total, Serum (SERUM,ECLIA)	0.364	ng/mL	<= 1.4



Mallika R.
Dr.Mallika Ravindran Ph.D
Chief Biochemist

Healing Hearts and Lives

264/125, Kilpauk Garden Road, Kilpauk, Chennai - 600 010.
Phone : +91 44 4644 8989 / 75500 53335 | Email : muruganhosp@gmail.com
Website : www.muruganhospitals.in

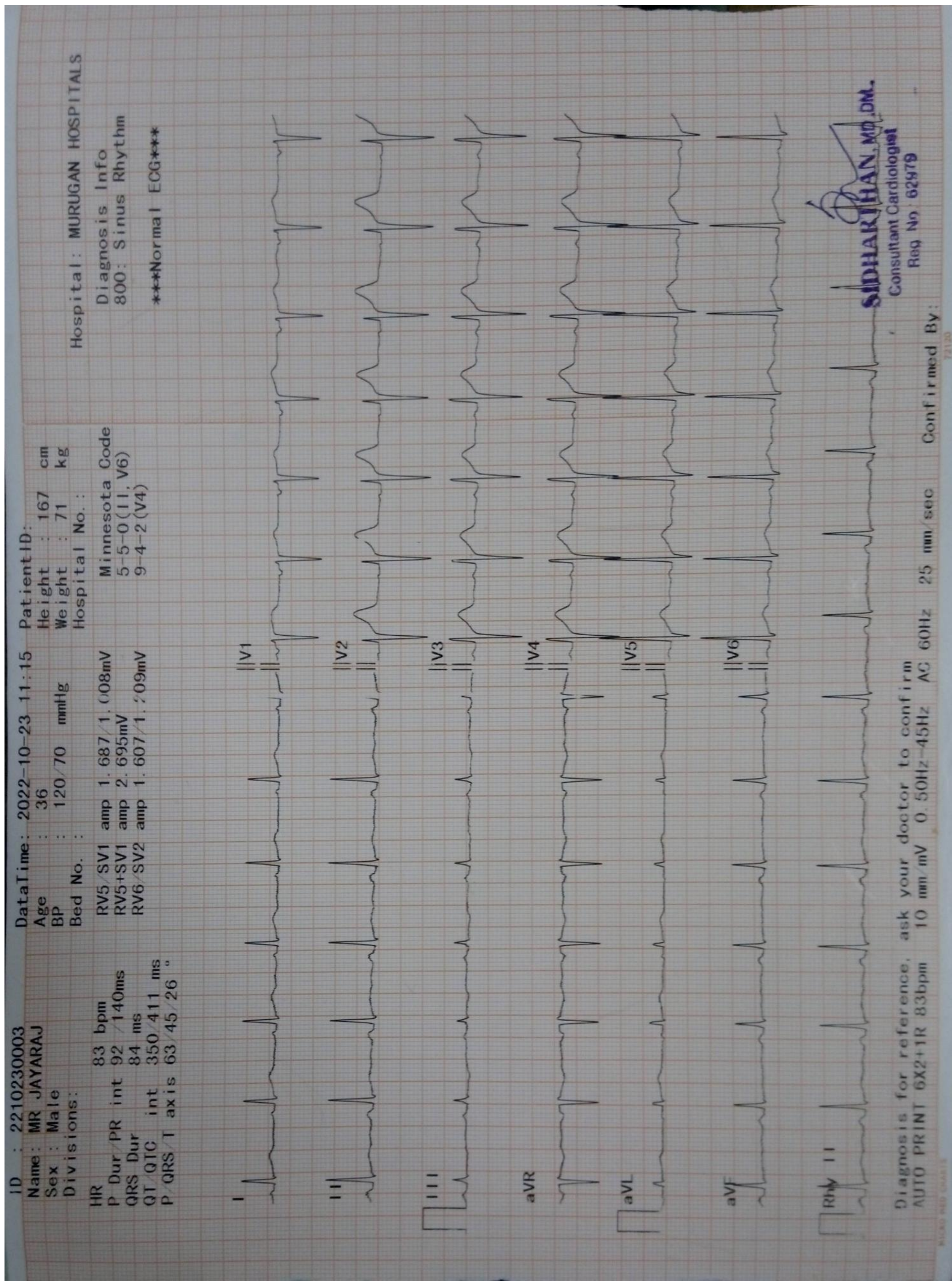



ECHO CARDIOGRAM REPORT

NAME : MR. JAYARAJ UHID NO: MH20220040984
AGE&SEX : 36Y/MALE IP/OP : OUTPATIENT
CONSULTANT: DR. ARUN PRAKASH DATE : 23-10-2022

2D PLAX (mm)

RV - 29 mm
AO - 26 mm
LA - 26 mm

COLOR DOPPLER

Normal

M-Mode (mm)

IVS - 09 mm
PW - 09 mm
LVD - 43 mm
LVS - 24 mm
EF - 68 %
FS - 38 %

DOPPLER (m/sec)

MITRAL E - 0.6 m/s
MITRAL A - 0.6 m/s
PULMONARY - 0.9 m/s
AORTIC - 0.9 m/s
TRICUSPID - 0.3 m/s

IMPRESSION:

No RWMA
Normal biventricular function
No pulmonary hypertension
No pericardial effusion
No clot/ Vegetation.

DR. SDHARTHA MD.,DM.,
CONSULTANT CARDIOLOGIST

Healing Hearts and Lives

264/125, Kilpauk Garden Road, Kilpauk, Chennai - 600 010.
Phone : +91 44 4644 8989 / 75500 53335 | Email : muruganhosp@gmail.com
Website : www.muruganhospitals.in



MURUGAN HOSPITALS

HEALING HANDS



SCAN REPORT

NAME	:MR.JAYARAJ	PATIENT ID	:MH20220040984
AGE/SEX	:36 Years / MALE	IP / OP NO	:OP21033307
CONSULTANT	:DR.ARUN PRAKASH	DATE	:23/10/2022

ULTRA SOUND SCAN OF ABDOMEN

LIVER: Normal in size and measures- 13.5 cm and normal in echotexture. No focal lesions are seen. No dilatation of intra-hepatic biliary radicals present. Hepatic veins and IVC appear normal. Portal vein is normal in caliber. Common bile duct is normal in caliber.

GALL BLADDER: Normal in size and wall thickness. No evidence of any calculus or mass present. No evidence of pericholecystic collections.

PANCREAS: Normal in size and echotexture. No focal lesions are seen. No evidence of calculi or calcifications. No evidence of pancreatic duct dilation.

PARA AORTIC AREAS: Aorta and IVC appear normal. No evidence of para aortic lymphadenopathy.

SPLEEN: Normal in size and measures-8.1 cm, Normal in echotexture. No evidence of focal lesions.

RIGHT KIDNEY: Measures 8.7 X 4.0 cm and is normal in size and echotexture. Cortico medullary differentiation is well maintained. There is no hydronephrosis or mass.

LEFT KIDNEY: Measures 9.7 X 4.7 cm and is normal in size and echotexture. Cortico medullary differentiation is well maintained. There is no calculus or hydronephrosis or mass.

Healing Hearts and Lives

264/125, Kilpauk Garden Road, Kilpauk, Chennai - 600 010. Phone : +91 44 4644 8989 / 75500 53335
Email : muruganhosp@gmail.com | Website : www.muruganhospitals.in

URINARY BLADDER: Normal in size, contour and wall thickness. There is no evidence of calculus or mass. No vesical diverticulum present.

PROSTATE: Normal in size and measures- 2.3 X 2.6 X 3.3 cm echotexture. Volume- 10.9 cc.

Seminal vesicles appear normal.

No ascites present. No retroperitoneal lymphadenopathy present.

IMPRESSION:

No significant abnormality detected in the visualized abdominal organs.


DR. SAKTHI MDRD.,
CONSULTANT RADIOLOGIST,



MURUGAN HOSPITALS
HEALING HANDS



NAME : MR.JAYARAJ
AGE /GENDER:36YRS/ MALE
CONSULTANT: DR.ARUNPRAKASH

UHID : MH20220040984
IP/OP : OP
DATE : 23.10.2022

X-RAY CHEST (PA VIEW)

- The cardio thoracic ratio is normal
- The heart size and configuration are within normal limits
- The aortic arch is normal
- The lung fields show normal broncho- Vascular markings
- Both the pulmonary hila are normal in size
- The costophrenic and cardiophrenic recesses and the domes of diaphragm are normal
- The bones and soft tissues of the chest wall show no abnormality

IMPRESSION:

Normal Study



264/125, Kilpauk Garden Road, Kilpauk, Chennai - 600 010.

☎ : +91 44 4644 8989 / 75500 53335 email : muruganhosp@gmail.com

Website : www.muruganhospitals.in



MURUGAN HOSPITALS
HEALING HANDS

NAME: MR. JAYARAJ
AGE / SEX : 36 Y/MALE
CONSULTAN: DR.ARUN PRAKASH

UHID : MH20220040984
OP/IP : OP
DATE :23.10.2022

ENT

Bilateral Ear :

Normal; no obvious reduction in conduction of sound or any other pathology.

Bilateral Nose :

No nasal deviation / septal defect.

Throat :

Clear and malampati class I.





MURUGAN HOSPITALS
HEALING HANDS

NAME: MR.JAYARAJ
AGE / SEX : 36Y/MALE
CONSULTAN: DR.ARUN PRAKASH

UHID : MH20220040984
OP/IP : OP
DATE : 23.10.2022

DENTAL

- Maxilla – No abnormal defecit.
- Sinus – No abnormal defecit.
- Nasal Cavity – No abnormal defecit.
- Air spaces not included in the limited volume.
- Otherwise normal .



CONSULTANT DENTISIT

264/125, Kilpauk Garden Road, Kilpauk, Chennai - 600 010.

☎ : +91 44 4644 8989 / 75500 53335 email : muruganhosp@gmail.com

Website : www.muruganhospitals.in

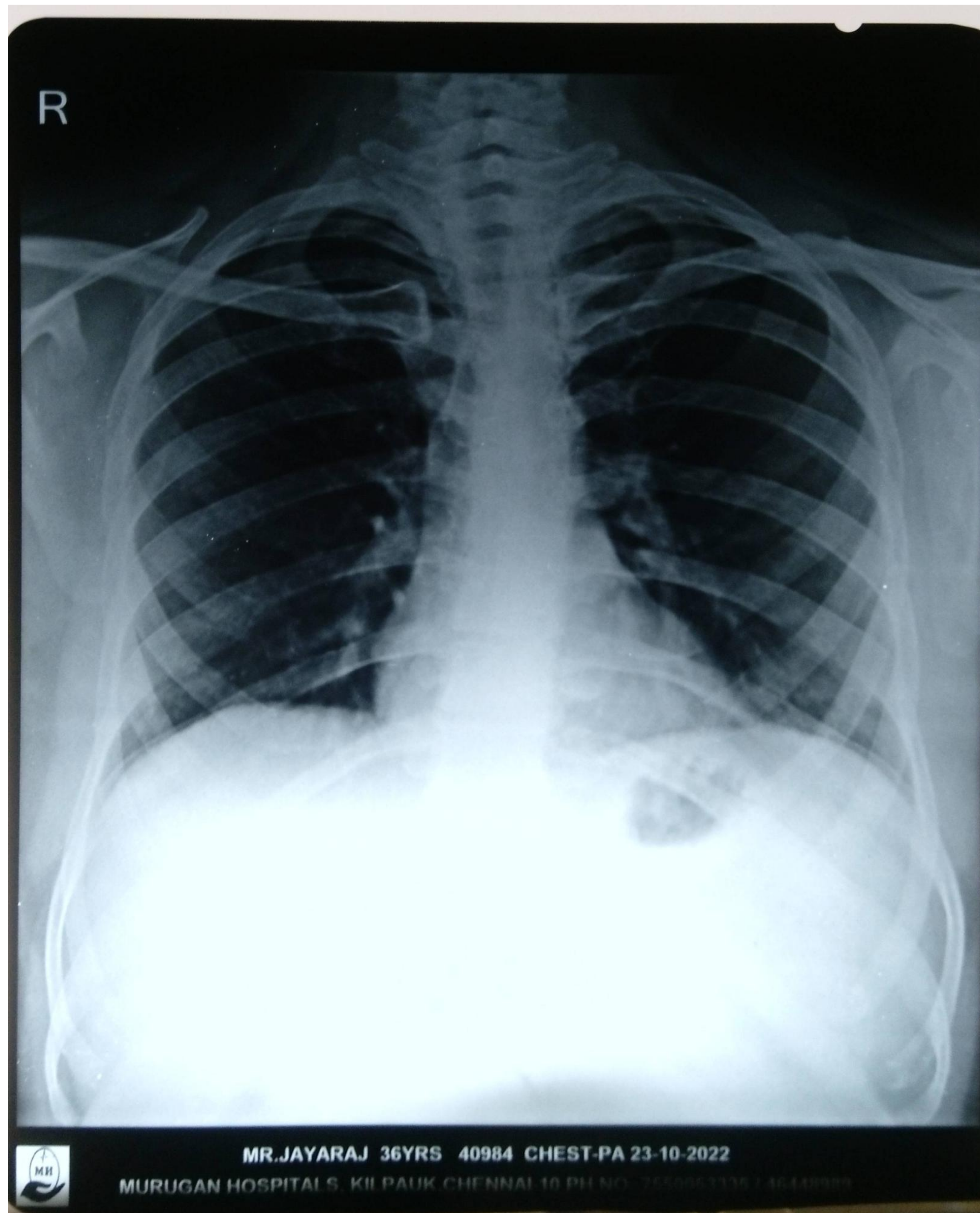

Scanned by TapScanner