

Patient

ID 09122022-012640PM
Name DILESWAR, SAHOO 49
Birth Date
Gender Male

Exam

Accession #
Exam Date 09-12-2022
Description
Operator



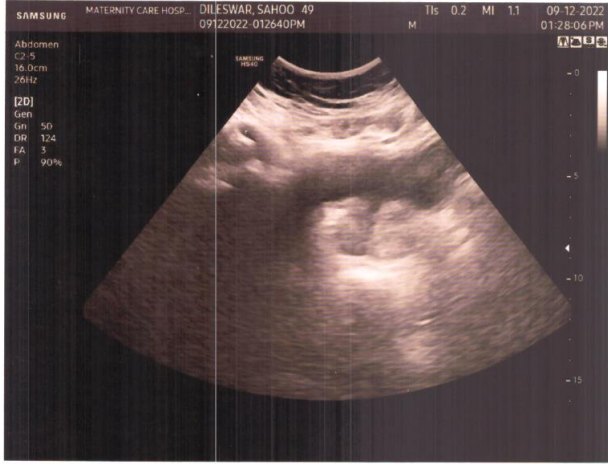

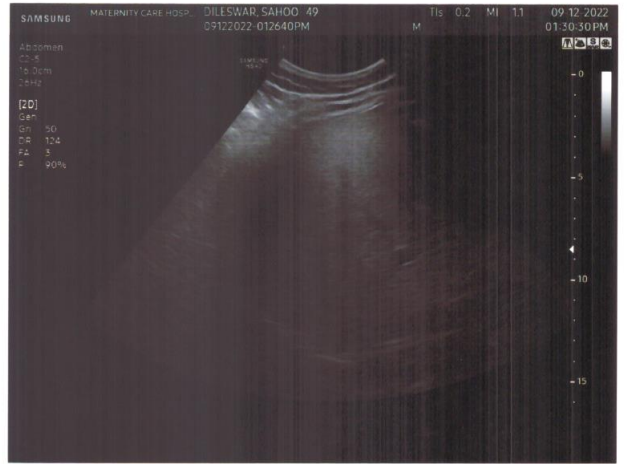

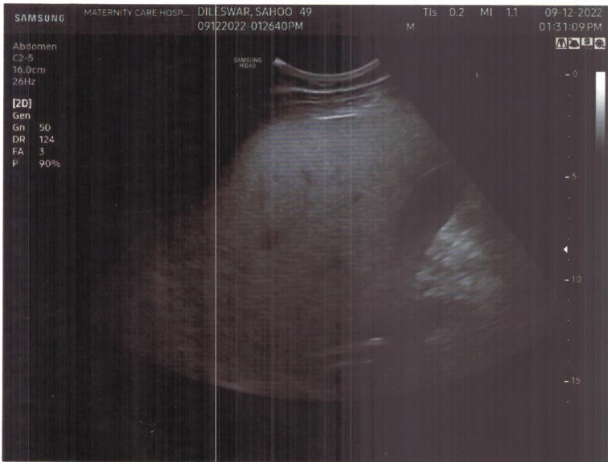

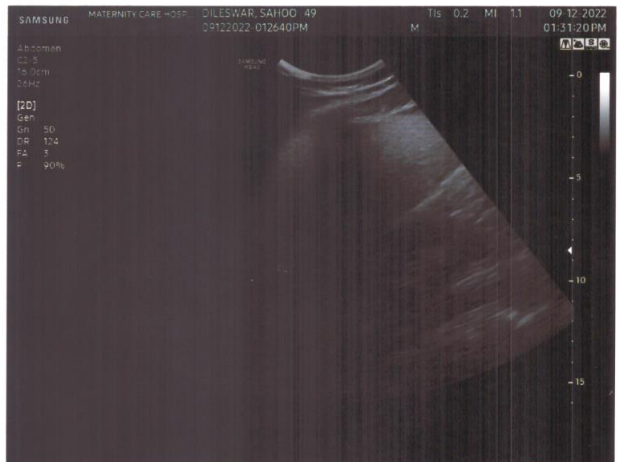

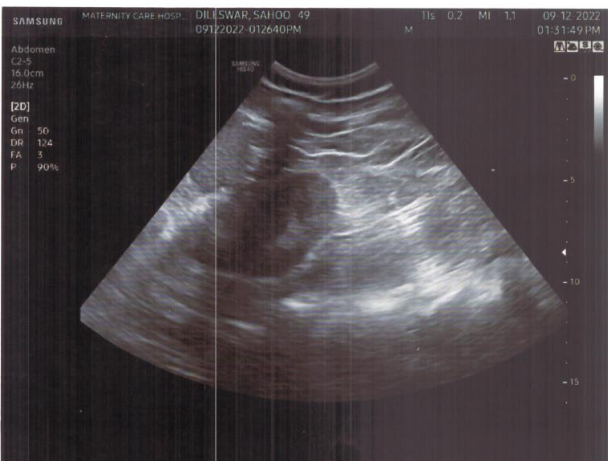

MATERNITY CARE HOSPITAL

NAME : DILESWAR SAHOO

DATE : 09/12/2022

AGE-49 Y/M

SONOGRAPHER : DR. PARUL PATI

USG OF WHOLE ABDOMEN

LIVER: Normal in size, shape and parenchymal echotexture. No. SOL seen. Intrahepatic biliary channels normal in caliber and contains no echogenic structure. Portal and hepatic vascular systems within normal limits. P. V. measures 9.0 mm,

GALL BLADDER: normal in shape and size no sol ,no calculi seen **C.B.D.:** Common duct bile normal in calibre (3.2 mms).

SPLEEN : Normal in size, shape and parenchymal echotexture.

PANCREAS: Normal in size, shape and parenchymal echotexture. Pancreatic duct not dilated.

KIDNEYS: Both the kidneys are normal in size, shape and position. Renal cortical echotexture is within normal limits. Cortico medullary differentiation maintained. No evidence of my calculus or hydronephrosis on both sides. Pelvi-calyceal systems appear normal. No focal lesion seen.

- Right kidney measures : 9.9 x 3.4cms.
- Left kidney measures: 9.7 x 3.5cms.

URETERS: Both ureters not visualized (normal).

URINARY BLADDER: Symmetrical and normal in outline. Lumen clear. Walls normal in thickness

Prostrate-normal in size shape and echosructure .

Impression:Normal study of abdomen

Parul pati

DR. PARUL PATI (O&G MD)
Regd. No: 5569
MATERNITY CARE HOSPITAL & IVF CENTER
A-142/A-143, Sahic Nagar, Bhubaneswar
Khordna, Odisha
Phone No-(0674) 2542020, 2541010
Toll Free: 18003132126