

Patient Name: PRAVIN TALNIKAR

Date and Time: 14th May 22 11:25 AM

Patient ID: 2213423065

Age **38 10 15**
years months days

Gender **Male**

Heart Rate **67bpm**

Patient Vitals

BP: NA

Weight: NA

Height: NA

Pulse: NA

Spo2: NA

Resp: NA

Others: _____

Measurements

QSRD: 92ms

QT: 396ms

QTc: 418ms

PR: 162ms

P-R-T: 50° 55° 32°



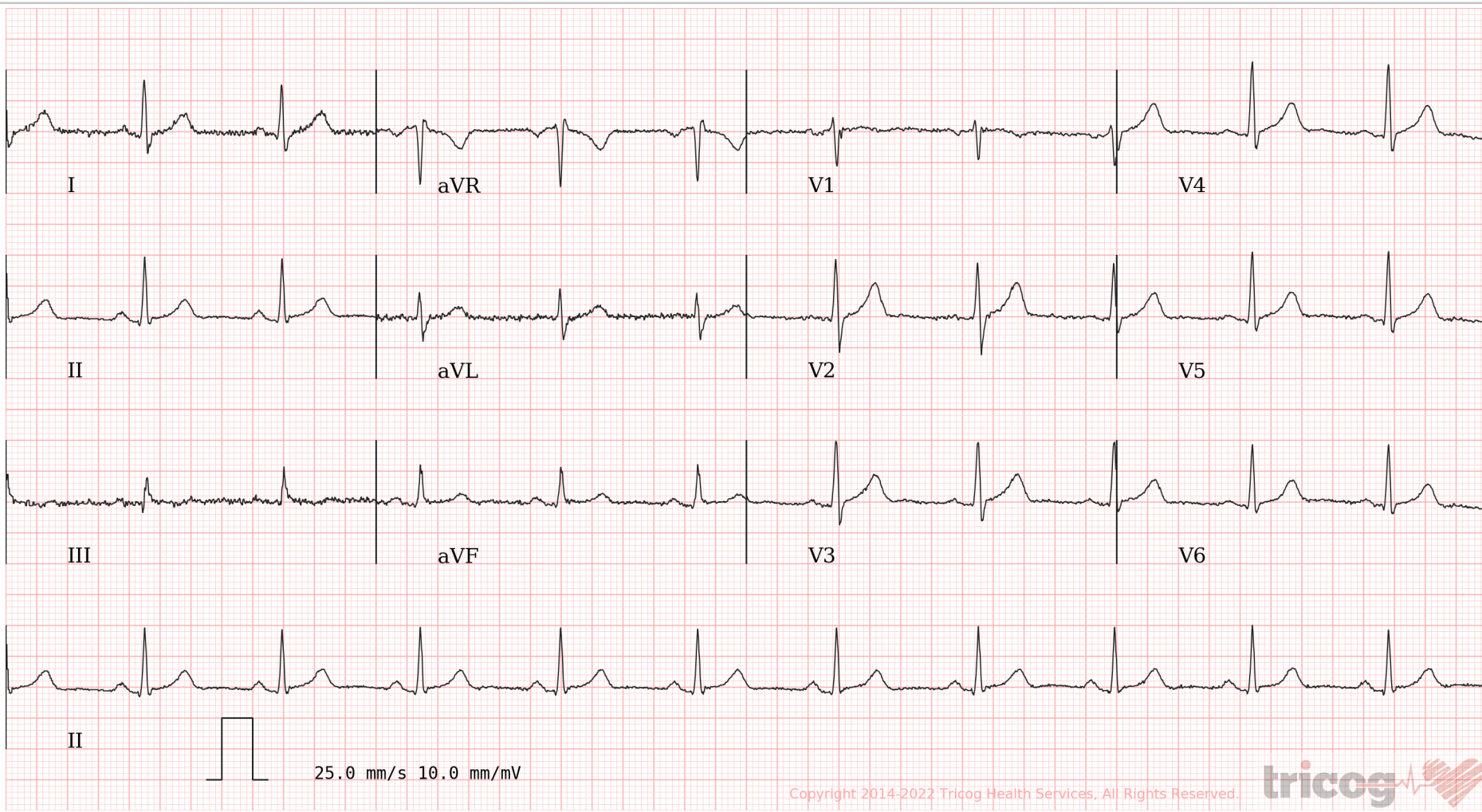

Copyright 2014-2022 Tricog Health Services, All Rights Reserved.



ECG Within Normal Limits: Sinus Rhythm, Normal Axis. Please correlate clinically.

REPORTED BY

DR SHAILAJA PILLAI
MBBS, MD Physican
MD Physican
49972