

Patient Name: ANTORA DUTTA

Date and Time: 31st Jul 21 9:38 AM

Patient ID: 2121234574

Age **26** **5** **25**  
years months days

Gender **Female**

Heart Rate **75 bpm**

**Patient Vitals**

BP: NA

Weight: NA

Height: NA

Pulse: NA

Spo2: NA

Resp: NA

Others: \_\_\_\_\_

**Measurements**

QSRD: 66 ms

QT: 374 ms

QTc: 417 ms

PR: 154 ms

P-R-T: 78° 73° 61°



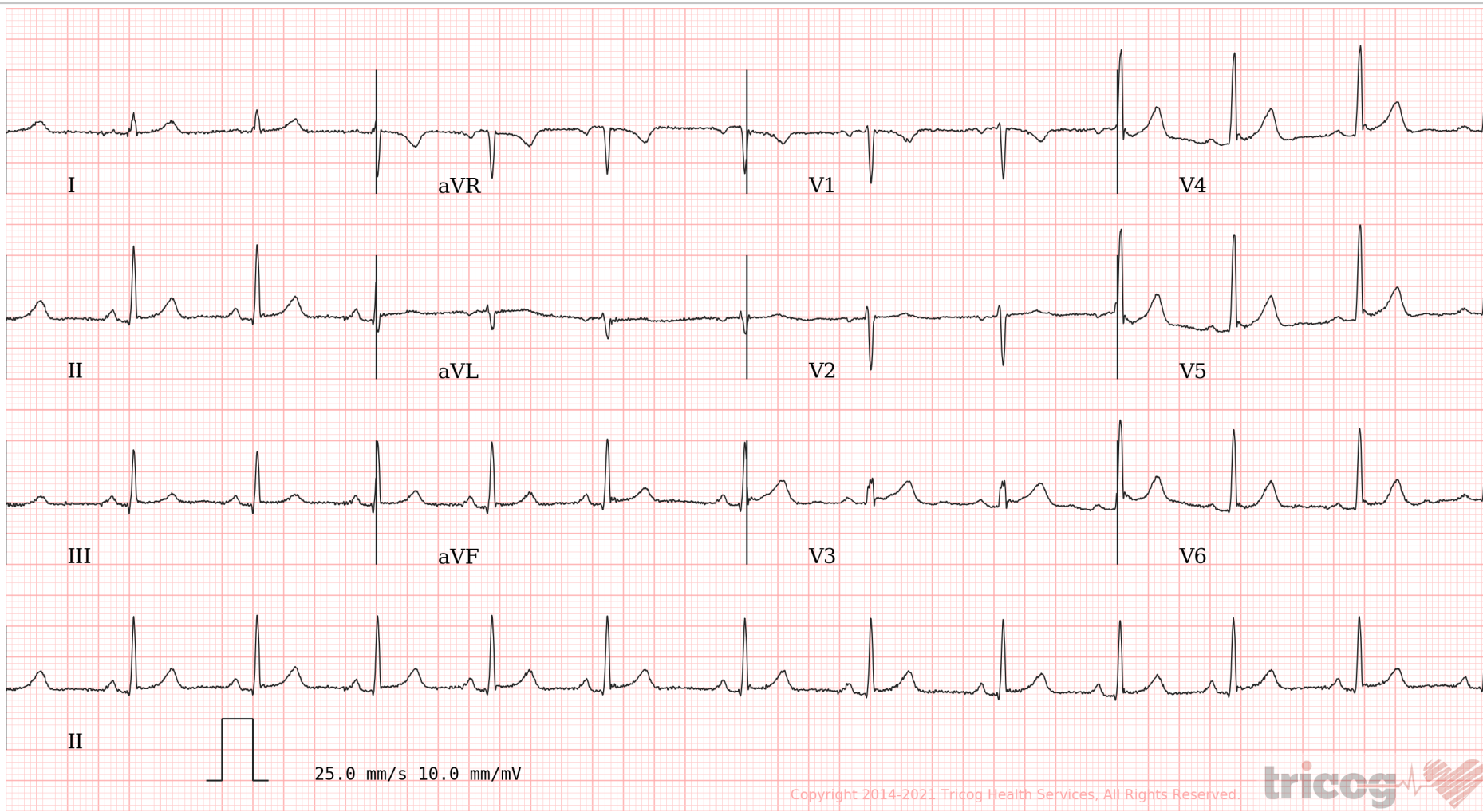

**ECG Within Normal Limits: Sinus Rhythm, Normal Axis. Please correlate clinically.**

REPORTED BY

*Adrita Banerjee*

Dr. Adrita Banerjee  
MBBS,MD (Medicine)

Reg.G-54078