

Patient's name : VIPUL A SHAH
Referred by : Self
Date : 24/03/2022
Patient's Id : VS212

Age/Sex : 42 Years/Male
Reg. No : 7945
Mobile : 8000536275
Ref ID. :

Fitness Certificate

GENERAL EXAMINATION

Height (cms) : 161

Weight (kgs) : 47.1

Blood Pressure : 130/90 mmHg

Pulse : 68/Min

No Clubbing/Cynosis/Pallor/Pedel Oedem

Systemic Examination:

Cardio vascular System - S1,S2 Normal, No Murmur

Respiratory system - AEBE

Central Nervous System - No FND

Abdomen - Soft, Non Tender, No Organomegaly

Comments : He is clinically fit on examination

End of Report


This is an electronically authenticated report.
Note:((LL-Very Low, L-Low, HH-Very High)

Approved On : 24/03/2022 3:15:00 PM
Generated On : 24/03/2022 15:28



Dr Jinen M Shah
DNB (Medicine) FCCS (USA)

UNION OF INDIA Driving Licence GJ NT
 GUJARAT STATE
 GJ01 20160335010



Date of First Issue: 20-10-2016
 Validity: 18-07-2029
 CD01: 20-10-2016
 Date of Birth: 18-07-1979
 Sex: Male
 Blood Group: O+ve

Name: VIPUL A SHAH
 Spouse (Daughter/Wife of): ARVINDKUMAR

61072010099293694

Handwritten:
 m: 8000536275
 Age: 42

Handwritten Signature:
 Dr. Jinen M. Shah
 BNB (Medicine) FCCS (USA)
 Reg. No.: G-20693



Patient's name : VIPUL A SHAH
Referred by : Self
Date : 24/03/2022
Patient's Id : VS212

Age/Sex : 42 Years/Male
Reg. No : 7945
Mobile : 8000536275
Ref ID. :

HEMOGRAM REPORT

Performed on 5-Part Fully Auto Hematology Analyzer SIEMENS ADVIA 2120i)

Test	Result	Unit	Biological Reference Interval
Sample Type:	EDTA		
Haemoglobin:	12.1	gm/dL	13.5 - 18.0
Total WBC Count:	4350	/microlitre	4000 - 10500
Platelets Count:	208000	/microlitre	1,50,000 - 4,50,000
Differential Count:			
Neutrophils:	55	%	40-80
Lymphocytes:	37	%	20-40
Eosinophils:	04	%	Upto 6
Monocytes:	04	%	2-10
Basophils:	00	%	<1-2
RBC indices:			
RBC Count:	6.41	*10 ⁶ /microL	4.5 - 5.5
HCT:	41.1	%	40 - 50
MCV:	64.1	fL	83-101
MCH:	18.9	pg	27-32
MCHC:	29.4	%	31.5-34.5
RDW:	16.9	%	11.6 - 14.0
Erythrocytes Sedimentation Rate(ESR): (By AUTO ESR-10, USA)			
ESR 1st Hr:	04	mm	2 - 15 mm in 1Hr.
Thick Smear Preparation:			
Haemoparasite:	Malarial parasites are not seen.		
Peripheral Smear Examination:			
RBCs:	Mild Microcytic & Hypochromic.		
Platelet:	Platelet adequate & normal on smear.		



Dr. Jaimin Panchal
 MBBS, MD(Pathology)

----- End of Report -----

This is an electronically authenticated report.
 Note:((LL-Very Low, L-Low, HH-Very High)



Patient's name : VIPUL A SHAH
Referred by : Self
Date : 24/03/2022
Patient's Id : VS212

Age/Sex : 42 Years/Male
Reg. No : 7945
Mobile : 8000536275
Ref ID. :

Approved On : 24/03/2022 15:57:00
Generated On : 24/03/2022 16:43



Patient's name : VIPUL A SHAH
Referred by : Self
Date : 24/03/2022
Patient's Id : VS212

Age/Sex : 42 Years/Male
Reg. No : 7945
Mobile : 8000536275
Ref ID. :

GLYCOSYLATED HAEMOGLOBIN (HbA1C) ESTIMATION

Test	Result	Unit	Biological Reference Interval
Sample Type: EDTA			
Glycosylated Haemoglobin (HbA1C)	5.50	%	Pre-Diabetic (Adult): 5.7 - 6.4 Diabetic (Adult): >6.5 Therapeutic goal for glycemic control: <7.0
Mean Blood Glucose Level (An average of 2 -3 Months)	111.15		

Method : HPLC on D-10, Bio-Rad,USA

INTERPRETATION:

- * Blood sample can be drawn at any time. Fasting is not required.
- * Reflects average blood sugar levels for the 2 to 3 months period before the test.
- * Provides information for evaluating diabetic treatment modalities and tracks control of blood glucose of particular value in diabetic children, diabetics in whom the renal threshold for glucose is abnormal, unstable insulin dependent diabetics where blood sugars vary markedly from day to day.
- * High value in poorly controlled DM and moves towards normal in patients with optimal control.

Dr. Jaimin Panchal

MBS,MD(Pathology)

----- End of Report -----

This is an electronically authenticated report.
Note:(LL-Very Low, L-Low, HH-Very High)

Approved On : 24/03/2022 15:57:00
Generated On : 24/03/2022 16:43



'B' Block, Mondeal Business Park, Near Gurudwara, Bodakdev, S.G. Highway, Ahmedabad-380054, Gujarat.

Patient's name : VIPUL A SHAH
Referred by : Self
Date : 24/03/2022
Patient's Id : VS212

Age/Sex : 42 Years/Male
Reg. No : 7945
Mobile : 8000536275
Ref ID. :

BLOOD GROUP

Sample Type: EDTA
ABO Group : "O"
Rh Type : Positive

BLOOD GLUCOSE LEVEL

Test	Result	Unit	Biological Reference Interval
Sample Type:	Flouride		
Fasting Blood Glucose (Hexokinase) Collection Time:	84.0	mg/dl	70-110
Collection Time: Post Prandial Blood Glucose (2 Hrs) (Hexokinase)	94.6	mg/dl	80-140

Tests Performed on Fully Auto DRY Chemistry Analyzer VITROS-250

Dr. Jaimin Panchal

MBBS, MD(Pathology)

----- End of Report -----

This is an electronically authenticated report.
Note:((LL-Very Low, L-Low, HH-Very High)

Approved On : 24/03/2022 15:57:00
Generated On : 24/03/2022 16:44



Patient's name : VIPUL A SHAH
Referred by : Self
Date : 24/03/2022
Patient's Id : VS212

Age/Sex : 42 Years/Male
Reg. No : 7945
Mobile : 8000536275
Ref ID. :

LIPID PROFILE

(Performed on Semi Auto Chemistry Analyzer BeneSphera)

Test	Result	Unit	Biological Reference Interval
Sample Type: Fasting Serum			
S.Cholesterol (Oxidase Peroxidase)	158	mg/dL	< 200 Desirable 200-239 Boderline High > 240 High
S.HDLC (Direct) (Phosphotungstic Acid)	37.1	mg/dL	< 40 Low > 60 High
S.Triglyceride (GPO-POD)	233.6	mg/dL	< 150 mg/dl Normal 150-199 Boderline High 200-499 High > 500 Very High
S.VLDL (Calculated)	46.72	mg/dL	10-40 Normal
S.LDLC (Calculated)	74.18	mg/dL	< 100 Optimal 100-129 Near to above optimal 130-159 Boderline high 160-189 High >190 Very High
S.Cholesterol / HDLC Ratio (Calculated)	4.26		< 4 Normal 4-6 Borderline 6-8 Risklevel > 8 High Risk
S.LDLC / HDLC Ratio (Calculated)	2		< 3 Normal 3-4 Borderline 4-6 Risk Level > 6 High Risk
Cholesterol / HDLC Ratio (Calculated)	4.26		< 3.5 Normal
Triglyceride / HDLC Ratio (Calculated)	6.3		< 2 Normal > 4 Risk Level > 6 High Risk
Non HDLC (Calculated)	120.9		< 130 Normal 130 - 159 Near Normal 160 - 189 Borderline 190 - 219 Risklevel > 220 High Risk

J. Panchal

Dr. Jaimin Panchal

MBBS,MD(Pathology)

End of Report

This is an electronically authenticated report.
Note:((LL-Very Low, L-Low, HH-Very High)

Approved On : 24/03/2022 15:56:00
Generated On : 24/03/2022 16:44



Patient's name : VIPUL A SHAH
Referred by : Self
Date : 24/03/2022
Patient's Id : VS212

Age/Sex : 42 Years/Male
Reg. No : 7945
Mobile : 8000536275
Ref ID. :

LIVER FUNCTION TEST

(Performed on Fully Auto DRY Chemistry Analyzer VITROS-250)

Test	Result	Unit	Biological Reference Interval
Sample Type: Serum			
S.Bilirubin			
Total Bilirubin (Azobilirubin)	0.74	mg/dl	0 - 1.2
Conjugated Bilirubin (Dual Wavelength spectrophotometric)	0.11	mg/dl	0 - 0.4
Unconjugated Bilirubin (Dual Wavelength spectrophotometric)	0.63	mg/dl	0.0 - 1.1
S.G.P.T. (ALT) (Kinetic with Pyridoxal 5-Phosphate)	41.5	IU/L	0 - 49
S.G.O.T. (AST) (Kinetic with Pyridoxal 5-Phosphate)	52.3	IU/L	Up to 46
S.ALP (Alkaline Phosphatase) (4-Nitrophenyl phosphate)	170.1	U/L	80 - 306
S.Protein			
Total Protein (Biuret)	6.50	gm/dl	6.3 - 8.2
Albumin (BCG)	4.26	gm/dl	3.5 - 5.2
Globulin (Calculated)	2.24	gm/dl	1.9 - 3.5
Albumin Globulin Ratio	1.9		
S.GammaGT (L-Gamma Glutamyl-4-Nitroanalide)	31.4	IU/L	15-73

SERUM LDH LEVEL

Test	Result	Unit	Biological Reference Interval
Sample Type: Serum			
LDH Activity (Lactate Dehydrogenase): Pyruvate to lactate Kinetic Method	216.7	U/L	120 - 246

#Tests Performed on Fully Auto DRY Chemistry Analyzer VITROS-250

J. Panchal

Dr. Jaimin Panchal

MBBS, MD(Pathology)

End of Report

This is an electronically authenticated report.
 Note:((LL-Very Low, L-Low, HH-Very High)

Approved On : 24/03/2022 15:57:00
 Generated On : 24/03/2022 16:44



'B' Block, Mondeal Business Park, Near Gurudwara, Bodakdev, S.G. Highway, Ahmedabad-380054, Gujarat.

Patient's name : VIPUL A SHAH
Referred by : Self
Date : 24/03/2022
Patient's Id : VS212

Age/Sex : 42 Years/Male
Reg. No : 7945
Mobile : 8000536275
Ref ID. :

RENAL FUNCTION TEST

(Performed on Fully Auto DRY Chemistry Analyzer VITROS-250)

Test	Result	Unit	Biological Reference Interval
Sample Type: Serum			
S.Urea (Urease with indicator dye)	19.3	mg/dl	Male: 19.6-43.6 Female: 15.2-37.0
S.Creatinine (Enzymatic)	0.54	mg/dL	0.55 - 1.30
S.Uric Acid (Uricase)	5.79	mg/dL	Male: 3.5-8.5 Female: 2.5-6.2

Prostate Specific Antigen

(Carried out on miniVIDAS, Biomerieux)

Test	Result	Unit	Reference Interval
S.PSA : (Prostate Specific Antigen)	0.620	ng/ml	M : Healthy Male upto 4.00

Dr. Jaimin Panchal

MBBS,MD(Pathology)

----- End of Report -----

This is an electronically authenticated report.
Note:((LL-Very Low, L-Low, HH-Very High)

Approved On : 24/03/2022 15:57:00
Generated On : 24/03/2022 16:44



Patient's name : VIPUL A SHAH
Referred by : Self
Date : 24/03/2022
Patient's Id : VS212

Age/Sex : 42 Years/Male
Reg. No : 7945
Mobile : 8000536275
Ref ID. :

THYROID FUNCTION TEST
(by CLIA on SIEMENS ADVIA Centaur XP)

Test	Result	Unit	Biological Reference Interval
Sample Type: Serum			
S.T3 (Total Triiodothyronine by CLIA)	1.21	ng/mL	1 - 23 Months: 1.17 - 2.39 2 - 12 Years: 1.05 - 2.07 13 - 20 Years: 0.86 - 1.92 Adult: 0.6 - 1.81
S.T4 (Total Thyroxine by CLIA)	7.80	mcg/dL	3.2 - 12.6
S.TSH (Thyroid Stimulating Hormone by CLIA)	1.285	microU/mL	0 -12 Yrs: 0.77 - 5.64 12-19 Yrs: 0.75-3.69 19-100 Yrs: 0.35 -5.50

J. Panchal

Dr. Jaimin Panchal
MBBS,MD(Pathology)

-----End of Report-----

This is an electronically authenticated report.
Note:((LL-Very Low, L-Low, HH-Very High)

Approved On : 24/03/2022 15:57:00
Generated On : 24/03/2022 16:44



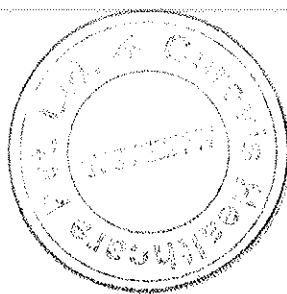

Patient's name : VIPUL A SHAH
Referred by : Self
Date : 24/03/2022
Patient's Id : VS212

Age/Sex : 42 Years/Male
Reg. No : 7945
Mobile : 8000536275
Ref ID. :

URINE ROUTINE ANALYSIS

Sample Type: Fresh Urine

Physical Examination

(Naked Eye Observation)

	Result	Biological Ref. Value
Amount	20 ml	>10 ml
Colour	Pale Yellow	Pale Yellow
Appearance	Clear	Clear

Chemical Examination

pH (Dip stick)	7.0	4.5-8.0
Specific Gravity (Bromothymol Blue)	1.010	1.002-1.030
Albumin (Tetrabromophenol)	Absent	Absent
Glucose (Specific Glucose Oxidase/Peroxidase)	Absent	Absent
Bilirubin (Azo-coupling reaction)	Absent	Absent
Acetone (Sodium Nitroprusside Reaction)	Absent	Absent
Urobilinogen (Modified Ehrlich Reaction)	Absent	Absent
Nitrites (Diazotization Reaction)	Absent	Absent

Microscopic Examination

(After centrifugation at 1500 RPM for 10min./hpf)

Pus Cells(WBCs)	1 - 2	Absent
Red Blood Cells(RBCs)	Occasional	Absent
Epithelial cells	Absent	
T.Vaginals	Absent	Absent
Spermatozoa	Absent	Absent
Casts	Absent	Absent
Crystals	Absent	Absent
Amorphous Material	Absent	Absent

J. Panchal

Dr. Jaemin Panchal

MBBS,MD(Pathology)

End of Report

This is an electronically authenticated report.

Note:((LL-Very Low, L-Low, HH-Very High)

Approved On : 24/03/2022 15:56:00

Generated On : 24/03/2022 16:44



'B' Block, Mondeal Business Park, Near Gurudwara, Bodakdev, S.G. Highway, Ahmedabad-380054, Gujarat.

Patient's name : VIPUL A SHAH
Referred by : Self
Date : 24/03/2022
Patient's Id : VS212

Age/Sex : 42 Years/Male
Reg. No : 7945
Mobile : 8000536275
Ref ID. :

Electrocardiogram

Findings

Normal Sinus Rhythm.

Within Normal Limit.

----- End of Report -----

This is an electronically authenticated report.
Note:((LL-Very Low, L-Low, HH-Very High)



Dr Jinen M Shah
DNB (Medicine)FCCS (USA)

Approved On : 24/03/2022 3:15:00 PM
Generated On : 24/03/2022 15:28



Ulipul
Shah
17
42 years / 47 kg
161 cm
Male

HR 68/min
Axis: - °
P - °
Intervals: PR 82 ms, QRS 42°, RR 82 ms, T 11°
P - ms
PR - ms
QRS 82 ms
QT 366 ms
QTc 394 ms
Sokol, 2.47 mV
(Bazett)
10 mm/mV



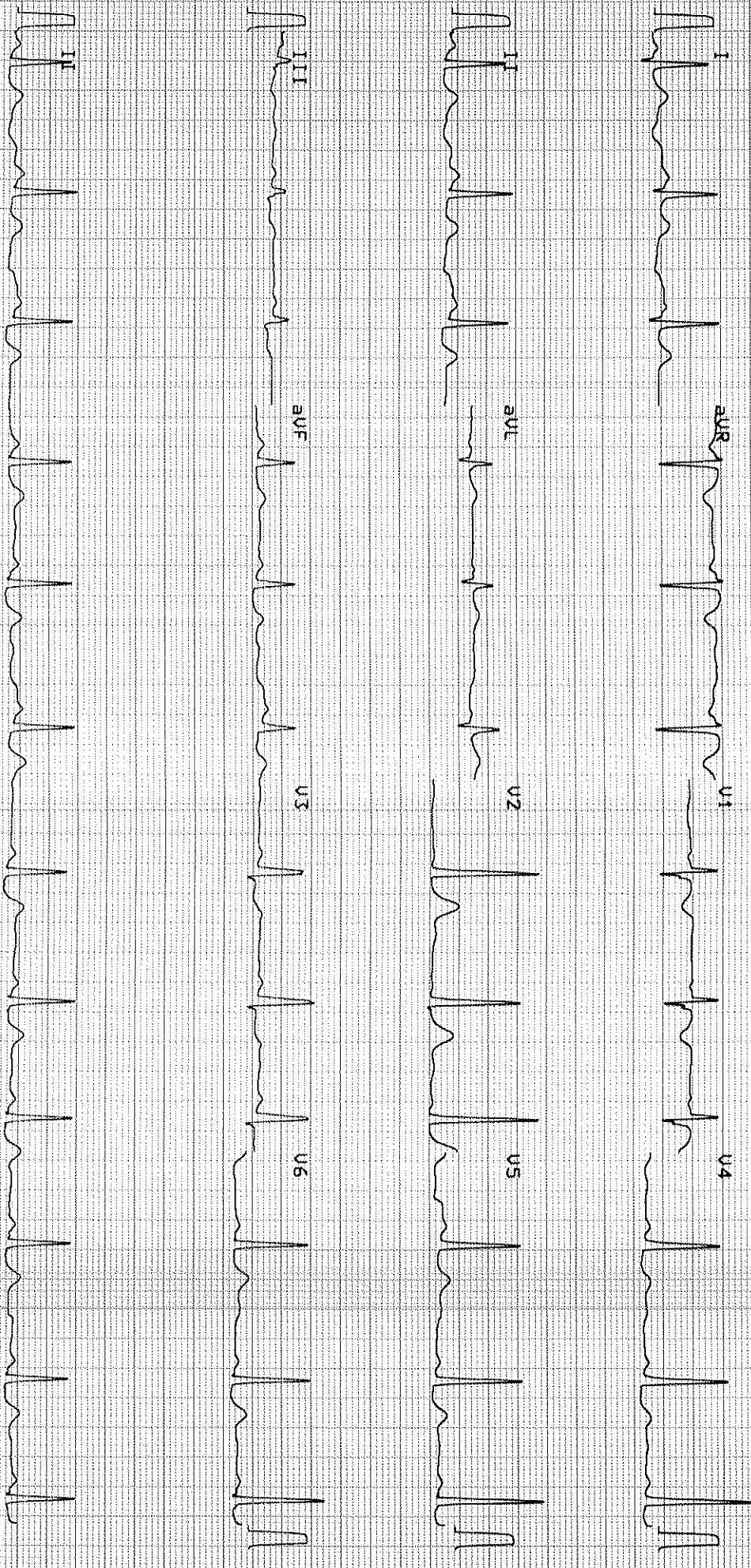

19 mm/mV
25 mm/s

0.05-25 Hz FS0 SSF S85 24.03.2022 10:19:59

CUROVIS HEALTHCARE

RT-102plus 1.24 C

[Signature]
04.03.2022

Patient's name : VIPUL A SHAH
Referred by : Self
Date : 24/03/2022
Patient's Id : VS212

Age/Sex : 42 Years/Male
Reg. No : 7945
Mobile : 8000536275
Ref ID. :

2D Echo Colour Doppler

OBSERVATION:

2 D Echo and color flow studies were done in long and short axis, apical and Sub costal views.

1. Normal LV size. No RWMA at rest.
2. Normal RV and RA. Mild Concentric LVH.
3. All Four valves are structurally normal.
4. Good LV systolic function. LVEF = 60%.
5. Reduced LV Compliance.
6. Trivial TR. Mild MR. No AR.
7. Mild PAH. RVSP = 40 mmHG.
8. Intact IAS and IVS.
9. No Clot, No Vegetation.
10. No pericardial effusion.

CONCLUSION

1. Normal LV size with Good LV systolic function.
2. Mild Concentric LVH . Reduced LV Compliance
3. Trivial TR with Mild PAH. Mild MR. No AR
4. No RWMA at rest.

This echo doesn't rule out any kind of congenital cardiac anomalies.

This is an electronically authenticated report.
Note:((LL-Very Low, L-Low, HH-Very High)

Approved On : 24/03/2022 3:15:00 PM
Generated On : 24/03/2022 15:28



Jin
Dr Jinen M Shah
DNB (Medicine) FCCS (USA)

Patient's name : VIPUL A SHAH
Referred by : Self
Date : 24/03/2022
Patient's Id : VS212

Age/Sex : 42 Years/Male
Reg. No : 7945
Mobile : 8000536275
Ref ID. :

USG ABDOMEN

Liver appears normal in size, show homogenous parenchymal echo. No evidence of focal solid or cystic lesion seen.

No evidence of dilatation of intra-hepatic biliary or portal radicals. PV is normal in caliber.

Gall bladder is normally distended. No evidence of calculus or mass seen. Gall bladder wall thickness appears normal.

Pancreas Visualized portion appears normal in size and echopattern. No evidence of focal lesions.

Spleen appears normal in size & normal in echopattern. No evidence of focal lesions.

Both kidneys are normal in size, shape and position. C.M. differentiation on both sides is maintained.

Right kidney : No evidence of hydronephrosis, calculus or solid mass seen. Left kidney show 4 mm calyceal calculi, no hydronephrosis seen.

Urinary bladder contour is normal, No evidence of calculus or mass.

Prostate is normal in size and show homogenous echo, outline is smooth.

No evidence of para-aortic lymph adenopathy.

No evidence of dilated small bowel loops.

No evidence of free fluid in peritoneal cavity.

Large hernia seen in inguinoscrotal region, bowel loops seen in hernia.

Right side small inguinal hernia seen, bowel loop seen on coughing.

COMMENTS :

Large hernia seen in inguinoscrotal region, bowel loops seen in hernia.

Right side small inguinal hernia seen, bowel loop seen on coughing.

Left renal calculi.

----- End of Report -----

Atul Patel

Dr. Atul Patel

MD Radio-Dignosis

This is an electronically authenticated report.

Note: ((LL-Very Low, L-Low, HH-Very High))

CLIENT NAME :- VIPUL SHAH.

AGE:- 42Y / M

DATE:- 24/03/2022.

AUDIOGRAM



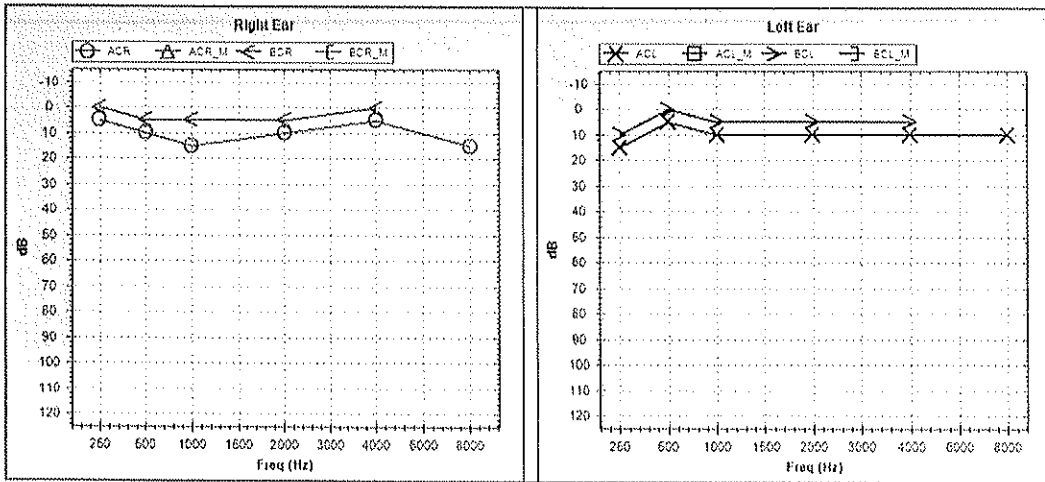

EAR	MODE	Air Conduction		Bone Conduction		Colour Code	Threshold In dB	RIGHT	LEFT
		Masked	UnMasked	Masked	UnMasked				
LEFT		◻	×	◻	>	Blue		10.5	11
RIGHT		△	○	◻	<	Red			
NO RESPONSE : Add ↓ below the respective symbols							SPEECH		

Comments:-

Bilateral Hearing Sensitivity Within Normal Limits.



Patient's name : VIPUL A SHAH
Referred by : Self
Date : 24/03/2022
Patient's Id : VS212

Age/Sex : 42 Years/Male
Reg. No : 7945
Mobile : 8000536275
Ref ID. :

Eye Check - Up

RIGHT EYE

SP: +3.75
CY: -1.75
AX: 06

LEFT EYE

SP: -3.50
CY: -1.00
AX: 169

	Without Glasses	With Glasses
Right Eye	6/36	6/9
Left Eye	6/24	6/5

Near Vision: Right Eye -N/6, Left Eye - N/6

Fundus Examination: Within Normal Limits.

Colour Vision: Normal

Comments: Normal

Dr.Kejal Patel
MB,DO(Ophth)

Approved On : 24/03/2022 3:19:00 PM
Generated On : 24/03/2022 15:28

