

DEPT. OF APOLLO HEALTH CHECK



CASE RECORD

Name : Mr Monappa	Age : 59 yrs	Sex : M/F
Age :		UHID : 253225

Physical Examination

General :	Build	Height 154 cm	Weight 87 kg	BMI :
	Anaemia	Icterus	Cyanosis	Clubbing
		Oedema	Glands	

HEAD & NECK :

Temp → 97.8°F
 SpO₂ → 100%

ENT :

CVS : Heart Rate & Rhythm 84 bpm

B.P. : Supine	Sitting	Standing
	131/74	
Chest shape	mmHg	

Heart Sounds

Murmurs

Thrills

RS : Rate & Type

Breath Sounds

YOUR CLINICAL TEST RESULTS

Mr. MONAPPA S

MALE / 59 Yrs / AHS.0000253225 / AHSHC41960

MEDIWHEEL FULL BODY HC MALE ABOVE 40

Date : 22/10/2022

ERYTHROCYTE SEDIMENTATION RATE (ESR)

Test Name	Result	Unit	Level	Range
ERYTHROCYTE SEDIMENTATION RATE (ESR) [Capillary photometry]	16 *	mm/1st hr	●	0-10

STOOL ROUTINE

Test Name	Result	Unit	Level	Range
Color : (Physical examination)	YELLOWISH			
Consistency :	Semi Solid			
Reaction:	Acidic			7.2-7.8
Blood : (Peroxidase-Automated)	NEGATIVE			
Mucus:	Absent			
Pus Cells (Microscopy)	4-6 /h.p.f	/HPF		0-5
RBC (Microscopy)	Nil	Cells/hpf		
Ova:	Absent			
Cysts:	Absent			
Trophozoite	Absent			
Yeast Cells	Yeast Cells Not Seen			
Vegetable Matter	Absent			

URINE ROUTINE (CUE)

Test Name	Result	Unit	Level	Range
Color : (Physical examination)	PALE YELLOW			
	● Within Normal Range	● Boderline High/Low	● Outside Range	

YOUR CLINICAL TEST RESULTS

Mr. MONAPPA S

MALE / 59 Yrs / AHS.0000253225 / AHS41960

MEDIWHEEL FULL BODY HC MALE ABOVE 40

Date : 22/10/2022

Appearance (Physical examination)	CLEAR			
Volume : (Physical examination)	30	ml		
pH (Double indicator- Automated)	6.0		●	5.5-7.0
Specific Gravity (Pka change- Automated)	1.020		●	1.005-1.025
Protein : (Protein error of indicator- Automated)	NEGATIVE			
Glucose: (GOD-POD - Automated)	NEGATIVE			
Ketone (Rothera - Automated)	NEGATIVE			
Bile Pigments: (Diazotization-Automated)	NEGATIVE			
Urobilinogen (Ehrlich reaction- Automated)	NORMAL			
Blood : (Peroxidase-Automated)	NEGATIVE			
Nitrate: (Greiss reaction- Automated)	NEGATIVE			
Leucocyte Esterases (Hydrolysis - Automated)	NEGATIVE			
RBC (Microscopy)	Nil	Cells/hpf		
Pus Cells (Microscopy)	2-4 /h.p.f	/HPF		0-5
Epithelial Cells (Microscopy)	2-4 /h.p.f			
Casts: (Microscopy)	NIL			
Crystals: (Microscopy)	NIL			

CBC

Test Name	Result	Unit	Level	Range
Hemoglobin (Photometry)	14.6	g/dL	●	13-17
	● Within Normal Range	● Boderline High/Low	● Outside Range	

YOUR CLINICAL TEST RESULTS

Mr. MONAPPA S

MALE / 59 Yrs / AHS.0000253225 / AHSHC41960

MEDIWHEEL FULL BODY HC MALE ABOVE 40

Date : 22/10/2022

Test Name	Result	Unit	Level	Range
RBC COUNT (Electrical impedance)	5.22	x(10) ¹² /l	●	4.5-5.5
Packed cell volume (Calculated)	45	%	●	40-50
WBC Count (Impedance)	6.7	x(10) ⁹ /l	●	4-11
Neutrophils (Flowcytometry/ Microscopy)	64	%	●	40-80
Lymphocytes (Flowcytometry/ Microscopy)	29	%	●	20-40
Monocytes (Flowcytometry/ Microscopy)	05	%	●	2-10
Eosinophils (Flowcytometry/ Microscopy)	02	%	●	1-6
Basophils (Flowcytometry/ Microscopy)	00	%	●	0-2
Platelet Count (Electrical impedance)	238	x(10) ⁹ /l	●	150-450

BLOOD GROUPING AND TYPING (ABO and Rh)

Test Name	Result	Unit	Level	Range
BLOOD GROUP	A			
Rh (D) Type:	POSITIVE			
Method:	COLUMN AGGLUTINATION			

LIVER FUNCTION TEST (PACKAGE)

Test Name	Result	Unit	Level	Range
ALT(SGPT) - SERUM	26	U/L	●	5-50

● Within Normal Range ● Boderline High/Low ● Outside Range

YOUR CLINICAL TEST RESULTS

Mr. MONAPPA S

MALE / 59 Yrs / AHS.0000253225 / AHSHC41960

MEDIWHEEL FULL BODY HC MALE ABOVE 40

Date : 22/10/2022

Test Name	Result	Unit	Level	Range
ALBUMIN - SERUM	4.5	g/dL	●	3.5-5.2
GLOBULIN - SERUM - CALCULATED	2.6	g/dL	●	2.0-4.0
ALBUMIN:GLOBULIN (RATIO) - CALCULATED	1.7		●	0.8-2.0

Test Name	Result	Unit	Level	Range
ALKALINE PHOSPHATASE - SERUM	80.6	U/L	●	30.0-120.0

Test Name	Result	Unit	Level	Range
AST (SGOT) - SERUM	29	U/L	●	5-50

Test Name	Result	Unit	Level	Range
BILIRUBIN, TOTAL - SERUM	0.6	mg/dL	●	0.3-1.20

NEPHROLOGY RENAL PROFILE (FASTING)

Test Name	Result	Unit	Level	Range
CHLORIDE - SERUM	103	mmol/L	●	101-109.0

LIPID PROFILE TEST (PACKAGE)

Test Name	Result	Unit	Level	Range
Total Cholesterol	170	mg/dL	●	0-200

● Within Normal Range ● Borderline High/Low ● Outside Range

YOUR CLINICAL TEST RESULTS

Mr. MONAPPA S

MALE / 59 Yrs / AHS.0000253225 / AHSHC41960

MEDIWHEEL FULL BODY HC MALE ABOVE 40

Date : 22/10/2022

NEPHROLOGY RENAL PROFILE (FASTING)

Test Name	Result	Unit	Level	Range
CREATININE - SERUM	0.89	mg/dL	●	0.67-1.17

LIVER FUNCTION TEST (PACKAGE)

Test Name	Result	Unit	Level	Range
GGTP: GAMMA GLUTAMYL TRANSPEPTIDASE - SERUM	23	U/L	●	10-55

NEPHROLOGY RENAL PROFILE (FASTING)

Test Name	Result	Unit	Level	Range
Glucose - Plasma (Fasting)	120 *	mg/dL	●	74-100
Glucose - Plasma (Fasting)	120 *	mg/dL	●	74-100

GLUCOSE - SERUM / PLASMA (POST PRANDIAL)

Test Name	Result	Unit	Level	Range
Glucose - Plasma (POST PRANDIAL)	254 *	mg/dL	●	80-140

GLYCOSYLATED HEMOGLOBIN (HBA1C) - WHOLE BLOOD

Test Name	Result	Unit	Level	Range
Glycosylated Hemoglobin (HbA1c)	6.4 *	%	●	4.0-6.0

LIPID PROFILE TEST (PACKAGE)

● Within Normal Range ● Boderline High/Low ● Outside Range

YOUR CLINICAL TEST RESULTS

Mr. MONAPPA S

MALE / 59 Yrs / AHS.0000253225 / AHSHC41960

MEDIWHEEL FULL BODY HC MALE ABOVE 40

Date : 22/10/2022

Test Name	Result	Unit	Level	Range
HDL CHOLESTEROL - SERUM	43	mg/dL	●	"Low : <40High: >59"

Test Name	Result	Unit	Level	Range
LDL Cholesterol (Direct LDL)	124 *	mg/dL	●	0-100

NEPHROLOGY RENAL PROFILE (FASTING)

Test Name	Result	Unit	Level	Range
POTASSIUM - SERUM	4.4	mmol/L	●	3.5-5.1

LIVER FUNCTION TEST (PACKAGE)

Test Name	Result	Unit	Level	Range
PROTEIN TOTAL - SERUM	7.1	g/dL	●	6.3-8.1

NEPHROLOGY RENAL PROFILE (FASTING)

Test Name	Result	Unit	Level	Range
SODIUM - SERUM	139	mmol/L	●	136-146

THYROID PROFILE - I(T3,T4 AND TSH)

Test Name	Result	Unit	Level	Range
TOTAL T3: TRI IODOTHYRONINE - SERUM	137	ng/dL	●	87-178

● Within Normal Range ● Boderline High/Low ● Outside Range

YOUR CLINICAL TEST RESULTS

Mr. MONAPPA S

MALE / 59 Yrs / AHS.0000253225 / AHSHC41960

MEDIWHEEL FULL BODY HC MALE ABOVE 40

Date : 22/10/2022

Test Name	Result	Unit	Level	Range
TOTAL T4: THYROXINE - SERUM	11.61	µg/dL	●	4.87-11.72

LIPID PROFILE TEST (PACKAGE)

Test Name	Result	Unit	Level	Range
Triglycerides - Serum	198 *	mg/dL	●	0-150
TOTAL CHOLESTEROL/HDL CHOLESTEROL RATIO(Calculated)	4.0		●	0.0-100

THYROID PROFILE - I(T3,T4 AND TSH)

Test Name	Result	Unit	Level	Range
THYROID STIMULATING HORMONE [TSH]	1.74	µIU/mL	●	0.35-4.94

NEPHROLOGY RENAL PROFILE (FASTING)

Test Name	Result	Unit	Level	Range
UREA - SERUM / PLASMA	23.1	mg/dL	●	10.00-26.00

Test Name	Result	Unit	Level	Range
URIC ACID - SERUM	8.00 *	mg/dL	●	3.50-7.20

LIPID PROFILE TEST (PACKAGE)

Test Name	Result	Unit	Level	Range
	● Within Normal Range		● Boderline High/Low	● Outside Range

YOUR CLINICAL TEST RESULTS

Mr. MONAPPA S

MALE / 59 Yrs / AHS.0000253225 / AHSHC41960

MEDIWHEEL FULL BODY HC MALE ABOVE 40

Date : 22/10/2022

VLDL CHOLESTEROL - SERUM:	40 *	mg/dl	●	10-35
---------------------------	------	-------	---	-------

LIVER FUNCTION TEST (PACKAGE)

Test Name	Result	Unit	Level	Range
BILIRUBIN CONJUGATED (DIRECT) - SERUM	0.1	mg/dL	●	0.0-0.4
BILIRUBIN INDIRECT - SERUM - CALCULATED	0.5	mg/dL	●	0.1-1.0

PROSTATIC SPECIFIC ANTIGEN (PSA TOTAL) - SERUM

Test Name	Result	Unit	Level	Range
PROSTATIC SPECIFIC ANTIGEN (PSA TOTAL) - SERUM	0.34	ng/mL		

NEPHROLOGY RENAL PROFILE (FASTING)

Test Name	Result	Unit	Level	Range
BICARBONATE (HCO ₃) - SERUM	28		●	21-31

● Within Normal Range ● Boderline High/Low ● Outside Range

YOUR CLINICAL TEST RESULTS

Mr. MONAPPA S

MALE / 59 Yrs / AHS.0000253225 / AHS HC41960

MEDIWHEEL FULL BODY HC MALE ABOVE 40

Date : 22/10/2022

INVESTIGATIONS NOT DONE / NOT YET REPORTED / NOT PART OF PACKAGE(LAB,RADIOLOGY & CARDIOLOGY)

Biochemistry

URINE GLUCOSE(FASTING)

URINE GLUCOSE(POST PRANDIAL)

Ultrasound Radiology

ULTRASOUND - WHOLE ABDOMEN

CARDIOLOGY

ECG

X Ray

X-RAY CHEST PA

● Within Normal Range ● Boderline High/Low ● Outside Range

DEPARTMENT OF RADIOLOGY

Patient's Details	: MONAPPA S	Ward/Bed No.	: /
UHID	: AHS.0000253225	Scanned on	: 22-Oct-2022
I.P.No./Bill No.	:	Reported On	: 10:0
Accession Number	:		: 22-Oct-2022
Referring Doctor	:		: 10:42

ULTRASOUND ABDOMEN AND PELVIS

Clinical information: Health checkup.

FINDINGS:

Liver appears mildly enlarged in size measuring ~ 16.3 cm and shows diffuse increase in echogenicity. No focal parenchymal lesions identified. No evidence of intra / extrahepatic biliary tree dilatation noted. Portal vein appears to be of normal size.

Gall bladder moderately distended and shows polyp measuring ~ 3 mm. No evidence of abnormal wall thickening noted. CBD is normal.

Spleen appears enlarged in size, measuring ~ 13.8 cm with normal in shape and echopattern. No focal parenchymal lesions identified.

Visualized portion of pancreas appears normal in size, shape and echopattern. No definite calcification or ductal dilatation noted.

Both kidneys appear normal in size, shape and echopattern. Corticomedullary differentiation appears maintained. No evidence of calculi or hydronephrosis seen on either side.

Right kidney measures ~ 11.4 x 1.7 cm. Left kidney measures ~ 10.1 x 1.2 cm.

Urinary bladder distended and appears normal. No evidence of abnormal wall thickening noted.
Pre void: ~ 300 cc. Post void: ~ 130 cc.

Prostate appears enlarged in size (Volume 31 cc).

No evidence of ascites seen.

IMPRESSION:

- Mild hepatomegaly with fatty changes.
- Gall bladder polyp.
- Splenomegaly.
- Prostatomegaly with significant post void residual urine.

(u)

N.B. : This is only a professional opinion and not the final diagnosis. Radiological investigations are subject to variations due to technical limitations. Hence, correlation with clinical findings and other investigations should be carried out to know true nature of illness.

DEPARTMENT OF RADIOLOGY

Patient's Details :	Mr. MONAPPA S	M	59 Years
UHID :	AHS.0000253225	Ward/Bed No. :	AHC /
I.P.No./Bill No. :	AHSHC41960	Scanned on :	22-Oct-2022
Accession Number :	10391.122112993	Reported On :	12:3
Referring Doctor :			22-Oct-2022
			13:37

X-RAY CHEST - PA VIEW

X-ray No: 1313

Clinical Information: Health checkup.

FINDINGS:

Lung fields are clear.
 Cardiac silhouette appears enlarged.
 Costophrenic angles appear normal on both sides.
 Domes of the diaphragm appear normal.
 Both hila are unremarkable.

IMPRESSION:


- Cardiac silhouette appears enlarged.
 -For clinical correlation.

Dr. Mohammed Hashim Rashid
Radiologist
Dept. of Radiology & Imaging

---END OF THE REPORT---

N.B. : This is only a professional opinion and not the final diagnosis. Radiological investigations are subject to variations due to technical limitations. Hence, correlation with clinical findings and other investigations should be carried out to know true nature of illness.

Cardiology

Patient Details : Mr. MONAPPA S | Male | 59Yr 0Mth 0Days
UHID : AHS.0000253225 **Patient Location:** AHC
Patient Identifier: AHSHC41960 
DRN : 5622129456 **Completed on :** 22-OCT-2022 11:33
Ref Doctor : Dr. MHC

ECHO/TMT - OPTIONAL

MEASUREMENTS (M- MODE)

AO :2.8 cms LVID(d):4.52 cms
 LA :3.4 cms LVID(s):3.01 cms
 RVID :1.6 cms IVS (d):1.21 cms
 ESV : 36 ml IVS (s):1.31 cms
 EDV : 92 ml PW (d):1.22 cms
 EF : 60 % PW (s):1.35 cms

VALVES

Mitral Valve : Normal
 Aortic valve : Normal
 Tricuspid Valve : Normal.
 Pulmonary Valve : Normal.

CHAMBERS

Left Atrium : Normal .
 Right Atrium : Normal.
 Left Ventricle : Mild LVH
 Right Ventricle : Normal.

IVS : Intact.
 IAS : Intact.

Aorta : Normal.
 Pulmonary Artery : Normal.

DOPPLER DATA

Mitral Valve : E -0.58 m/sec A -0.76 m/sec

Mr. MONAPPA S

AHS.0000253225

AHSHC41960

ECHO/TMT - OPTIONAL

Aortic valve : 1.30 m/sec

Tricuspid Valve : Trivial TR Jet Gradient 20 mmHg, Pasp 30 mmHg

Pulmonary Valve : 1.02 m/sec

PULMONAR VEINS : Normal

SYSTEMIC VEINS : Normal

IVC : Normal

WALL MOTION ABNORMALITIES : Absent

PERICARDIUM : Normal

VEGETATION/THROMBUS : Normal

OTHER FINDINGS : Nil

FINAL IMPRESSION

MILD LVH

NO REGIONAL WALL MOTION ABNORMALITY

NORMAL LV SYSTOLIC FUNCTION

GRADE-I LV DIASTOLIC DYSFUNCTION

NO LV CLOT / VEGETATION / PE / COA / PAH

--- END OF THE REPORT ---



Dr B.C Srinivas MBBS,MD,DM

Consultant - Cardiology

TEST: Measurement Results: M:
 QRS : 90 ms
 QT/QTcB : 356 / 426 ms
 PR : 172 ms
 P : 106 ms
 RR/PP : 700 / 730 ms
 P/QRS/T : 70 / 50 / 45 degrees
 QTd/QTcBD : 56 / 67 ms
 Sokolow : 1.1 mV
 NK : 13



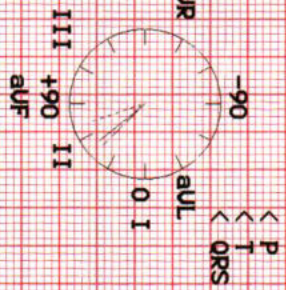

AGE: Interpretation:

Mr. Mohappa, S
 AHS. 253225

Unconfirmed report.

