

Patient Name: SHINDE VANITA SANJAY

Date and Time: 12th Feb 22 12:00 PM

Patient ID: 2204332070

Age **53** **3** **23**
years months days

Gender **Female**

Heart Rate **76 bpm**

Patient Vitals

BP: NA

Weight: NA

Height: NA

Pulse: NA

Spo2: NA

Resp: NA

Others: _____

Measurements

QSRD: 76 ms

QT: 368 ms

QTc: 414 ms

PR: 166 ms

P-R-T: 73° 60° 79°



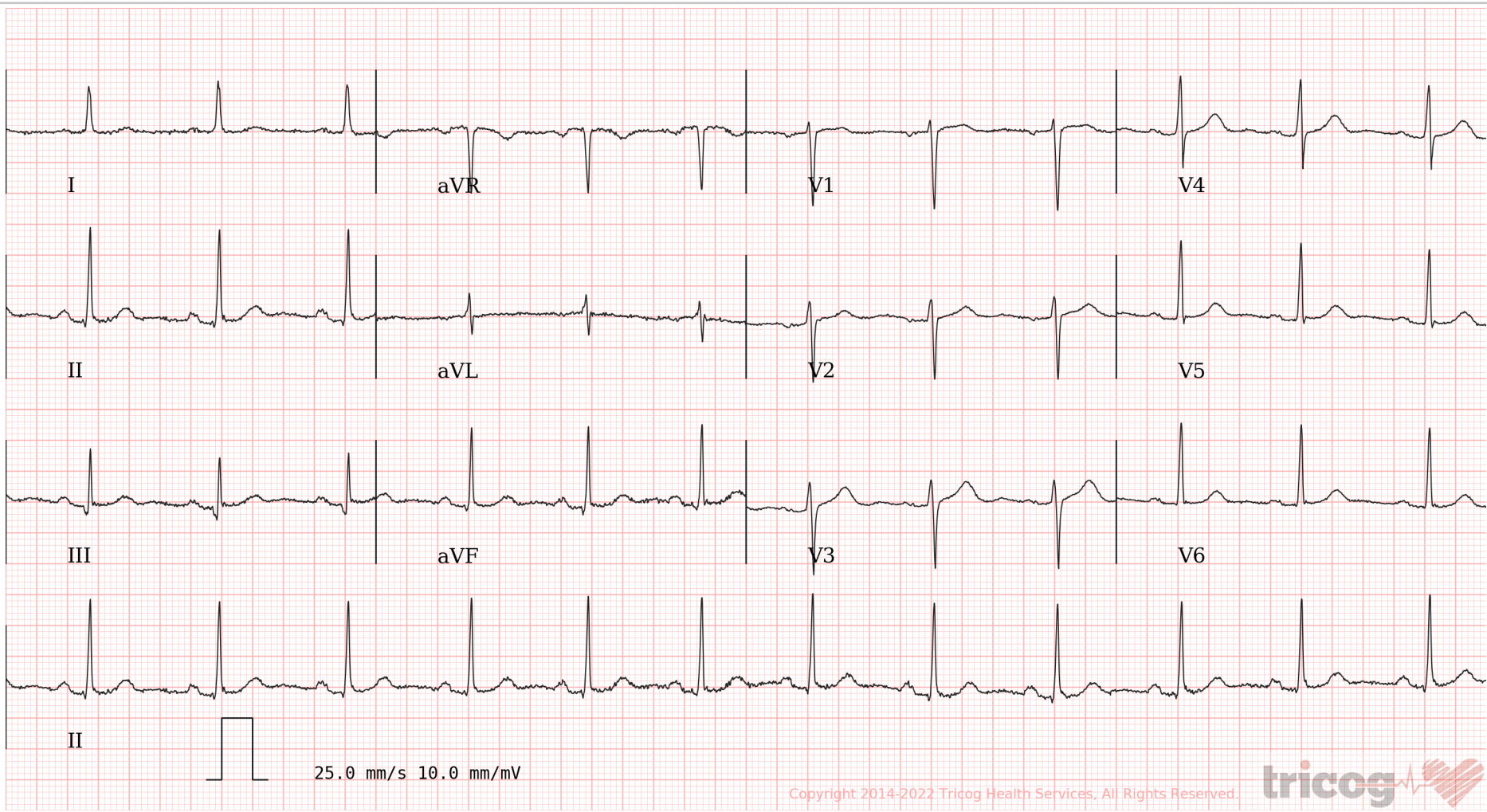

Copyright 2014-2022 Tricog Health Services, All Rights Reserved.



ECG Within Normal Limits: Sinus Rhythm, Normal Axis. Please correlate clinically.

REPORTED BY

Sonali Honrao

DR SONALI HONRAO
MD (General Medicine)
Physician

2001/04/1882