

LETTER OF APPROVAL / RECOMMENDATION

To,

The Coordinator,
Mediwheel (Arcofemi Healthcare Limited)
Helpline number: 011- 41195959

Dear Sir / Madam,

Sub: Annual Health Checkup for the employees of Bank of Baroda

This is to inform you that the following employee wishes to avail the facility of Cashless Annual Health Checkup provided by you in terms of our agreement.

PARTICULARS	EMPLOYEE DETAILS
NAME	MR. SINGH AJAY PRATAP
EC NO.	77181
DESIGNATION	SECURITY
PLACE OF WORK	BANASKANTHA,RO BANASKANTHA
BIRTHDATE	29-08-1978
PROPOSED DATE OF HEALTH CHECKUP	31-01-2022
BOOKING REFERENCE NO.	21M77181100010118E

This letter of approval / recommendation is valid if submitted along with copy of the Bank of Baroda employee id card. This approval is valid from **27-01-2022** till **31-03-2022** The list of medical tests to be conducted is provided in the annexure to this letter. Please note that the said health checkup is a **cashless facility** as per our tie up arrangement. We request you to attend to the health checkup requirement of our employee and accord your top priority and best resources in this regard. The EC Number and the booking reference number as given in the above table shall be mentioned in the invoice, invariably.

We solicit your co-operation in this regard.

Yours faithfully,

Sd/-


Chief General Manager
HRM Department
Bank of Baroda

(Note: This is a computer generated letter. No Signature required. For any clarification, please contact Mediwheel (Arcofemi Healthcare Limited))



नाम कैप्टन अजय प्रताप सिंह
Name CAPT AJAY PRATAP SINGH

कर्मचारी कूट क्र. 77181
Employee Code No.

जारीकर्ता प्राधिकारी
Issuing Authority




धारक के हस्ताक्षर
Signature of Holder



Dr. Jinen K. Shah
DND (Medicine) FCS (USA)
Reg. No.: G/20693



Patient's name : AJAY PRATAP SINGH
Referred by : Self
Date : 12/02/2022
Patient's Id : AS411

Age/Sex : 43 Years/Male
Reg. No : 7155
Mobile : 9695708859
Ref ID. :

Fitness Certificate

GENERAL EXAMINATION

Height (cms) : 163

Weight (kgs) : 77.9

Blood Pressure : 100/60 mmHg

Pulse : 66/Min

No Clubbing/Cynosis/Pallor/Pedel Oedem

Systemic Examination:

Cardio vascular System - S1,S2 Normal, No Murmur

Respiratory system - AEBE

Central Nervous System - No FND

Abdomen - Soft, Non Tender, No Organomegaly

----- End of Report -----

This is an electronically authenticated report.
Note:((LL-Very Low, L-Low, HH-Very High)

Approved On : 14/02/2022 13:48:00
Generated On : 14/02/2022 13:56


Dr Jinen M Shah
DNB (Medicine) FCCS (USA)



Patient's name : AJAY PRATAP SINGH
 Referred by : Self
 Date : 12/02/2022
 Patient's Id : AS411

Age/Sex : 43 Years/Male
 Reg. No : 7155
 Mobile : 9695708859
 Ref ID. :

HEMOGRAM REPORT

Performed on 5-Part Fully Auto Hematology Analyzer SIEMENS ADVIA 2120i)

Test	Result	Unit	Biological Reference Interval
Sample Type:	EDTA		
Haemoglobin:	14.6	gm/dL	13.5 - 18.0
Total WBC Count:	7500	/microlitre	4000 - 10500
Platelets Count:	182000	/microlitre	1,50,000 - 4,50,000
Differential Count:			
Neutrophils:	54	%	40-80
Lymphocytes:	42	%	20-40
Eosinophils:	02	%	Upto 6
Monocytes:	02	%	2-10
Basophils:	00	%	<1-2
RBC indices:			
RBC Count:	4.96	*10 ⁶ /microL	4.5 - 5.5
HCT:	45.5	%	40 - 50
MCV:	91.7	fL	83-101
MCH:	29.4	pg	27-32
MCHC:	32.1	%	31.5-34.5
RDW:	13.7	%	11.6 - 14.0
Erythrocytes Sedimentation Rate(ESR): (By AUTO ESR-10, USA)			
ESR 1st Hr:	04	mm	2 - 15 mm in 1Hr.
Thick Smear Preparation:			
Haemoparasite:	Malarial parasites are not seen.		
Peripheral Smear Examination:			
RBCs:	Normocytic & Normochromic.		
Platelet:	Platelet adequate & normal on smear.		

This is an electronically authenticated report.
 Note: (LL-Very Low, L-Low, HH-Very High)

J. Panchal
 Dr. Jaimin Panchal
 MBBS, MD (Pathology)

Patient's name : AJAY PRATAP SINGH
Referred by : Self
Date : 12/02/2022
Patient's Id : AS411

Age/Sex : 43 Years/Male
Reg. No : 7155
Mobile : 9695708859
Ref ID. :

Approved On : 12/02/2022 18:17:00
Generated On : 12/02/2022 18:18



Patient's name : AJAY PRATAP SINGH
 Referred by : Self
 Date : 12/02/2022
 Patient's Id : AS411

Age/Sex : 43 Years/Male
 Reg. No : 7155
 Mobile : 9695708859
 Ref ID. :

LIPID PROFILE

(Performed on Semi Auto Chemistry Analyzer BeneSphera)

Test	Result	Unit	Biological Reference Interval
Sample Type: Fasting Serum			
S.Cholesterol (Oxidase Peroxidase)	140	mg/dl	< 200 Desirable 200-239 Boderline High > 240 High
S.HDLC (Direct) (Phosphotungstic Acid)	47.8	mg/dL	< 40 Low > 60 High
S.Triglyceride (GPO-POD)	108.2	mg/dL	< 150 mg/dl Normal 150-199 Boderline High 200-499 High > 500 Very High
S.VLDL (Calculated)	21.64	mg/dL	10-40 Normal
S.LDLC (Calculated)	70.56	mg/dL	< 100 Optimal 100-129 Near to above optimal 130-159 Boderline high 160-189 High >190 Very High
S.Cholesterol / HDLC Ratio (Calculated)	2.93		< 4 Normal 4-6 Borderline 6-8 Risklevel > 8 High Risk
S.LDLC / HDLC Ratio (Calculated)	1.48		< 3 Normal 3-4 Borderline 4-6 Risk Level > 6 High Risk
Cholesterol / HDLC Ratio (Calculated)	2.93		< 3.5 Normal
Triglyceride / HDLC Ratio (Calculated)	2.26		< 2 Normal > 4 Risk Level > 6 High Risk
Non HDLC (Calculated)	92.2		< 130 Normal 130 - 159 Near Normal 160 - 189 Borderline 190 - 219 Risklevel > 220 High Risk



J.P. Panchal

Dr. Jaimin Panchal

MBBS, MD(Pathology)

This is an electronically authenticated report.
 Note: (LL-Very Low, L-Low, HH-Very High)

Approved On : 12/02/2022 18:17:00
 Generated On : 12/02/2022 18:18

Patient's name : AJAY PRATAP SINGH
 Referred by : Self
 Date : 12/02/2022
 Patient's Id : AS411

Age/Sex : 43 Years/Male
 Reg. No : 7155
 Mobile : 9695708859
 Ref ID. :

LIVER FUNCTION TEST

(Performed on Fully Auto DRY Chemistry Analyzer VITROS-250)

Test	Result	Unit	Biological Reference Interval
Sample Type: Serum			
S.Bilirubin			
Total Bilirubin (Azobilirubin)	1.18	mg/dl	0 - 1.2
Conjugated Bilirubin (Dual Wavelength spectrophotometric)	0.39	mg/dl	0 - 0.4
Unconjugated Bilirubin (Dual Wavelength spectrophotometric)	0.79	mg/dl	0.0 - 1.1
S.G.P.T. (ALT) (Kinetic with Pyridoxal 5-Phosphate)	56.3	IU/L	0 - 49
S.G.O.T. (AST) (Kinetic with Pyridoxal 5-Phosphate)	66.7	IU/L	Up to 46
S.ALP (Alkaline Phosphatase) (4-Nitrophenyl phosphate)	219.4	U/L	80 - 306
S.Protein			
Total Protein (Biuret)	6.85	gm/dl	6.3 - 8.2
Albumin (BCG)	4.6	gm/dl	3.5 - 5.2
Globulin (Calculated)	2.25	gm/dl	1.9 - 3.5
Albumin Globulin Ratio	2.04		
S.GammaGT (L-Gamma Glutamyl-4-Nitroanalide)	60.0	IU/L	15-73



J.P. Panchal

Dr. Jaimin Panchal
 MBBS, MD(Pathology)

This is an electronically authenticated report.
 Note:((LL-Very Low, L-Low, HH-Very High)

Approved On : 12/02/2022 18:17:00
 Generated On : 12/02/2022 18:18

Patient's name : AJAY PRATAP SINGH
Referred by : Self
Date : 12/02/2022
Patient's Id : AS411

Age/Sex : 43 Years/Male
Reg. No : 7155
Mobile : 9695708859
Ref ID. :

GLYCOSYLATED HAEMOGLOBIN (HbA1C) ESTIMATION

Test	Result	Unit	Biological Reference Interval
Sample Type: EDTA			
Glycosylated Haemoglobin (HbA1C)	6.30	%	Pre-Diabetic (Adult): 5.7 - 6.4 Diabetic (Adult): >6.5 Therapeutic goal for glycemic control: <7.0
Mean Blood Glucose Level (An average of 2 -3 Months)	134.11		

Method : HPLC on D-10, Bio-Rad,USA

INTERPRETATION:

- * Blood sample can be drawn at any time. Fasting is not required.
- * Reflects average blood sugar levels for the 2 to 3 months period before the test.
- * Provides information for evaluating diabetic treatment modalities and tracks control of blood glucose of particular value in diabetic children, diabetics in whom the renal threshold for glucose is abnormal, unstable insulin dependent diabetics where blood sugars vary markedly from day to day.
- * High value in poorly controlled DM and moves towards normal in patients with optimal control.



J. Panchal
Dr. Jaimin Panchal
MBBS, MD(Pathology)

This is an electronically authenticated report.
Note:((LL-Very Low, L-Low, HH-Very High)

Approved On : 12/02/2022 18:17:00
Generated On : 12/02/2022 18:18

Patient's name : AJAY PRATAP SINGH
 Referred by : Self
 Date : 12/02/2022
 Patient's Id : AS411

Age/Sex : 43 Years/Male
 Reg. No : 7155
 Mobile : 9695708859
 Ref ID. :

SERUM LDH LEVEL

Test	Result	Unit	Biological Reference Interval
Sample Type:	Serum		
LDH Activity(Lactate Dehydrogenase): Pyruvate to lactate Kinetic Method	171.32	U/L	120 - 246

#Tests Performed on Fully Auto DRY Chemistry Analyzer VITROS-250

THYROID FUNCTION TEST (by CLIA on SIEMENS ADVIA Centaur XP)

Test	Result	Unit	Biological Reference Interval
Sample Type: Serum			
S.T3 (Total Triiodothyronine by CLIA)	1.07	ng/mL	1 - 23 Months: 1.17 - 2.39 2 - 12 Years: 1.05 - 2.07 13 - 20 Years: 0.86 - 1.92 Adult: 0.6 - 1.81
S.T4 (Total Thyroxine by CLIA)	6.40	mcg/dL	3.2 - 12.6
S.TSH (Thyroid Stimulating Hormone by CLIA)	2.407	microU/mL	0 - 12 Yrs: 0.77 - 5.64 12-19 Yrs: 0.75-3.69 19-100 Yrs: 0.35 -5.50



J.P. Panchal
 Dr. Jaimin Panchal
 MBBS, MD (Pathology)

This is an electronically authenticated report.
 Note: ((LL-Very Low, L-Low, HH-Very High)

Approved On : 12/02/2022 18:17:00
 Generated On : 12/02/2022 18:18

Patient's name : AJAY PRATAP SINGH
Referred by : Self
Date : 12/02/2022
Patient's Id : AS411

Age/Sex : 43 Years/Male
Reg. No : 7155
Mobile : 9695708859
Ref ID. :

BLOOD GLUCOSE LEVEL

Test	Result	Unit	Biological Reference Interval
Sample Type:	Flouride		
Fasting Blood Glucose (Hexokinase) Collection Time:	105.8	mg/dl	70-110
Collection Time:			
Post Prandial Blood Glucose (2 Hrs) (Hexokinase)	111.4	mg/dl	80-140

Tests Performed on Fully Auto DRY Chemistry Analyzer VITROS-250


Prostate Specific Antigen (Carried out on miniVIDAS, Biomerieux)

Test	Result	Unit	Reference Interval
S.PSA : (Prostate Specific Antigen)	0.610	ng/ml	M : Healthy Male upto 4.00

BLOOD GROUP

Sample Type:	EDTA
ABO Group :	"O"
Rh Type :	Positive




Dr. Jaimin Panchal
MBBS, MD(Pathology)

This is an electronically authenticated report.
Note:((LL-Very Low, L-Low, HH-Very High)

Approved On : 12/02/2022 18:17:00
Generated On : 12/02/2022 18:18

Patient's name : AJAY PRATAP SINGH
Referred by : Self
Date : 12/02/2022
Patient's Id : AS411

Age/Sex : 43 Years/Male
Reg No : 7155
Mobile : 9695708859
Ref ID. :

RENAL FUNCTION TEST

(Performed on Fully Auto DRY Chemistry Analyzer VITROS-250)

Test	Result	Unit	Biological Reference Interval
Sample Type: Serum			
S.Urea (Urease with indicator dye)	13.2	mg/dl	Male: 19.6-43.6 Female: 15.2-37.0
S.Creatinine (Enzymatic)	0.64	mg/dL	0.55 - 1.30
S.Uric Acid (Urease)	5.40	mg/dl.	Male: 3.5-8.5 Female: 2.5-6.2

Dr. Jaimin Panchal
MBBS, MD(Pathology)



This is an electronically authenticated report.
Note:((LL-Very Low, L-Low, HH-Very High)

Approved On : 12/02/2022 18:17:00
Generated On : 12/02/2022 18:18

Patient's name : AJAY PRATAP SINGH
Referred by : Self
Date : 12/02/2022
Patient's Id : AS411

Age/Sex : 43 Years/Male
Reg. No : 7155
Mobile : 9695708859
Ref ID. :

URINE ROUTINE ANALYSIS

Sample Type: Fresh Urine

Physical Examination

(Naked Eye Observation)

	Result	Biological Ref. Value
Amount	20 ml	>10 ml
Colour	Pale Yellow	Pale Yellow
Appearance	Clear	Clear

Chemical Examination

pH (Dip stick)	8	4.5-8.0
Specific Gravity (Bromothymol Blue)	1.000	1.002-1.030
Albumin (Tetrabromophenol)	Absent	Absent
Glucose (Specific Glucose Oxidase/Peroxidase)	Absent	Absent
Bilirubin (Azo-coupling reaction)	Absent	Absent
Acetone (Sodium Nitroprusside Reaction)	Absent	Absent
Urobilinogen (Modified Ehrlich Reaction)	Absent	Absent
Nitrites (Diazotization Reaction)	Absent	Absent

Microscopic Examination

(After centrifugation at 1500 RPM for 10min./hpf)

Pus Cells(WBCs)	1 - 2	Absent
Red Blood Cells(RBCs)	Occasional	Absent
Epithelial cells	Occasional	
T. Vaginales	Absent	Absent
Spermatozoa	Absent	Absent
Casts	Absent	Absent
Crystals	Absent	Absent
Amorphous Material	Absent	Absent



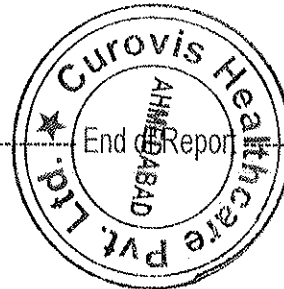

J.P. Panchal

Dr. Jaimin Panchal

MBBS, MD(Pathology)

This is an electronically authenticated report.
Note: (LL-Very Low, L-Low, HH-Very High)

Approved On : 12/02/2022 18:17:00
Generated On : 12/02/2022 18:18

Patient's name : AJAY PRATAP SINGH
Referred by : Self
Date : 12/02/2022
Patient's Id : AS411

Age/Sex : 43 Years/Male
Reg. No : 7155
Mobile : 9695708859
Ref ID. :

Electrocardiogram

Findings

Normal Sinus Rhythm.

Within Normal Limit.

----- End of Report -----

This is an electronically authenticated report.
Note:((LL-Very Low, L-Low, HH-Very High)



Dr Jinen M Shah
DNB (Medicine)FCCS (USA)

Approved On : 14/02/2022 8:54:00 AM
Generated On : 14/02/2022 09:15



Pt: Singh
24
43 years
163 cm / 78 kg
Male

HR 66/min
HR axis: 43°
Intervals: PR 180 ms
RR 903 ms
P 118 ms
QR5 92 ms
QT 366 ms
QTc 385 ms
T 36°
P (II) 0.12 mV
S (V1) -0.37 mV
R (V5) 0.58 mV
Sokol. 1.93 mV
(Bazett)
10 mm/mV



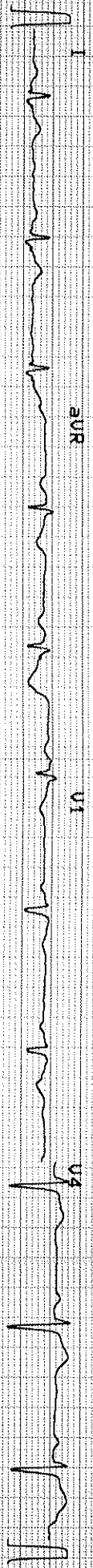

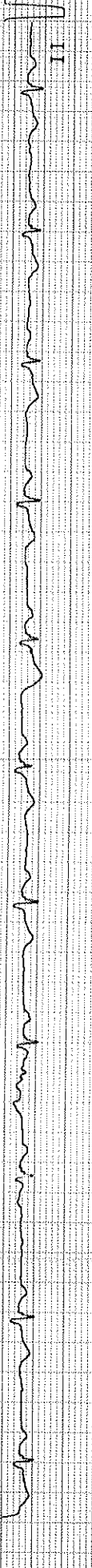

25 mm/s
10 mm/mV

SCHILLER 0.05 25 Hz F50 55F 585 12.02.2022 11:03:47

CUROVIS HEALTHCARE

Signature
Date: 12.02.2022

Patient's name : AJAY PRATAP SINGH
Referred by : Self
Date : 12/02/2022
Patient's Id : AS411

Age/Sex : 43 Years/Male
Reg. No : 7155
Mobile : 9695708859
Ref ID. :

2D Echo Colour Doppler

OBSERVATION:

2 D Echo and color flow studies were done in long and short axis, apical and Sub costal views.

1. Normal LV size. No RWMA at rest.
2. Normal RV and RA. Mild Concentric LVH.
3. All Four valves are structurally normal.
4. Good LV systolic function. LVEF = 60%.
5. Reduced LV Compliance.
6. Trivial TR. Mild MR. No AR.
7. Mild PAH. RVSP = 40 mmHG.
8. Intact IAS and IVS.
9. No Clot, No Vegetation.
10. No pericardial effusion.

CONCLUSION

1. Normal LV size with Good LV systolic function.
2. Mild Concentric LVH . Reduced LV Compliance
3. Trivial TR with Mild PAH. Mild MR. No AR
4. No RWMA at rest.

This echo doesn't rule out any kind of congenital cardiac anomalies.

----- End of Report -----

This is an electronically authenticated report.
Note:((LL-Very Low, L-Low, HH-Very High)

Approved On : 14/02/2022 8:55:00 AM
Generated On : 14/02/2022 09:15




Dr Jinen M Shah
DND (Medicine) FCCS (USA)

Patient's name : AJAY PRATAP SINGH
Referred by : Self
Date : 12/02/2022
Patient's Id : AS411

Age/Sex : 43 Years/Male
Reg. No : 7155
Mobile : 9695708859
Ref ID. :

X RAY CHEST PA

Both lung fields appear clear.

No evidence of any active infiltrations or consolidation.

Cardiac size appears within normal limits.

Both costo-phrenic angles appear free of fluid.

Both domes of diaphragm appear normal.

COMMENT: No significant abnormality is detected.

----- End of Report -----

Atul Patel

Dr. Atul Patel

MD Radio-Dignosis

This is an electronically authenticated report.

Note:((LL-Very Low, L-Low, HH-Very High)

Approved On : 12/02/2022 5:07:00 PM

Generated On : 12/02/2022 17:07



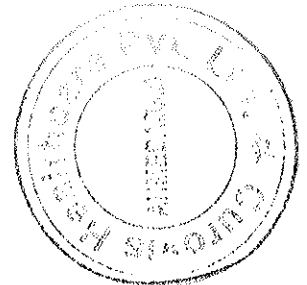

Patient's name : AJAY PRATAP SINGH
Referred by : Self
Date : 12/02/2022
Patient's Id : AS411

Age/Sex : 43 Years/Male
Reg. No : 7155
Mobile : 9695708859
Ref ID. :

USG ABDOMEN

Liver appears normal in size, show homogenous increased parenchymal echo. No evidence of focal solid or cystic lesion seen. No evidence of dilatation of intra-hepatic biliary or portal radicals. PV is normal in caliber.

Gall bladder is normally distended. No evidence of calculus or mass seen. Gall bladder wall thickness appears normal.

Pancreas Visualized portion appears normal in size and echopattern. No evidence of focal lesions.

Spleen appears normal in size & normal in echopattern. No evidence of focal lesions.

Both kidneys are normal in size, shape and position. C.M. differentiation on both sides is maintained. No evidence of hydronephrosis, calculus or solid mass on either side.

Urinary bladder contour is normal, No evidence of calculus or mass.

Prostate is normal in size and show homogenous echo, outline is smooth.

No evidence of para-aortic lymph adenopathy.

No evidence of dilated small bowel loops.

No evidence of free fluid in peritoneal cavity.

COMMENTS :

FATTY CHANGES IN LIVER.

----- End of Report -----

atul patel

Dr. Atul Patel

MD Radio-Dagnosis

This is an electronically authenticated report.
Note:((LL-Very Low, L-Low, HH-Very High)

Approved On : 12/02/2022 5:08:00 PM
Generated On : 12/02/2022 17:08



Patient's name : AJAY PRATAP SINGH
Referred by : Self
Date : 12/02/2022
Patient's Id : AS411

Age/Sex : 43 Years/Male
Reg. No : 7155
Mobile : 9695708859
Ref ID. :

Eye Check - Up

RIGHT EYE

SP: +0.25
CY: +0.00
AX: 00

LEFT EYE

SP: +0.50
CY: -0.25
AX: 106

	Without Glasses	With Glasses
Right Eye	6/5	N.A
Left Eye	6/5	N.A

Near Vision: Right Eye -N/6, Left Eye - N/6

Fundus Examination: Within Normal Limits.

Colour Vision: Normal

Comments: Normal

Dr.Kejal Patel
MB,DO(Ophth)

Approved On : 14/02/2022 9:03:00 AM
Generated On : 14/02/2022 09:15

CLIENT NAME:-AJAY SINGH.

AGE:- 43Y / M

DATE:- 12/02/2022.

AUDIOGRAM



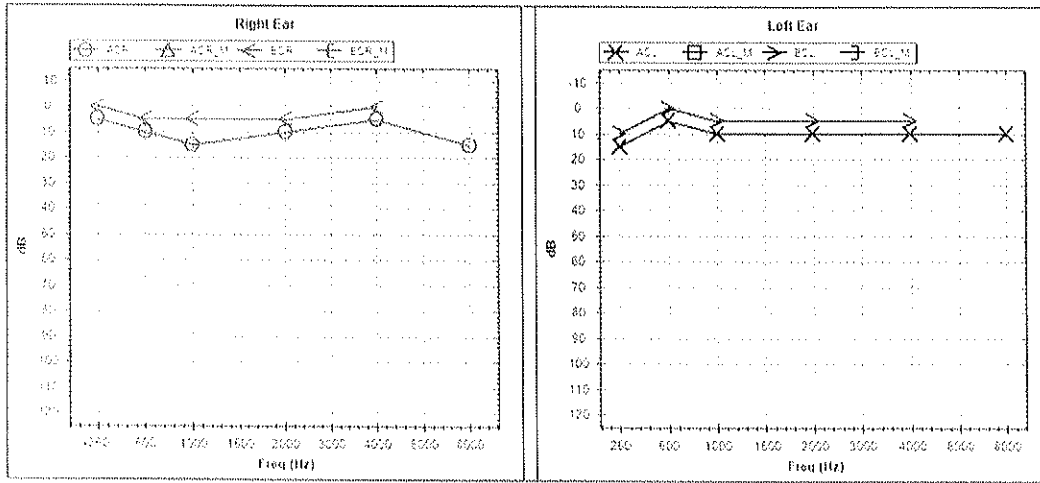

EAR	MODE	Air Conduction		Bone Conduction		Colour Code	Threshold in dB	
		Masked	UnMasked	Masked	UnMasked		RIGHT	LEFT
R	AC	□	×	□	>	Blue	AIR CONDUCTION	10.5
L	AC	△	○	△	<	Red	BONE CONDUCTION	
NO RESPONSE : Add ↓ below the respective symbols							SPEECH	

Comments:-

Bilateral Hearing Sensitivity Within Normal Limits.

