



BHAILAL AMIN
GENERAL HOSPITAL



CONCLUSION OF HEALTH CHECKUP

ECU Number : 2505

Age : 29

Weight : 76

Date : 25/03/2023

MR Number : 23203053

Sex : Female

Ideal Weight : 60

Patient Name : ALISHA LYNGDOH

Height : 162

BMI : 28.96

Dr. Manish Mittal

Internal Medicine

Note : General Physical Examination & routine Investigations included in the Health Checkup have certain limitations and may not be able to detect all the latent and asymptomatic diseases.



BHAILAL AMIN GENERAL HOSPITAL



ECU Number : 2505 MR Number : 23203053 Patient Name: ALISHA LYNGDOH
Age : 29 Sex : Female Height : 162
Weight : 76 Ideal Weight : 60 BMI : 28.96
Date : 25/03/2023

Past H/O : P/H/O APPENDICETOMY SINCE 4 YRS AGO ; P/H/O RENAL STONE - 2011.

Present H/O : C/O DSMENORRHOEA, INCREASE CRAMPS, PAIN DURING MENSTRUATION AND BACK PAIN.

Family H/O : NO F/H/O ANY MAJOR ILLNESS.

Habits : NO HABITS.

Gen.Exam. : G.C. GOOD

B.P : 134/90 mm Hg

Pulse : 70/MIN REG.

Others : SPO2 : 98 %

C.V.S : NAD

R.S. : NAD

Abdomen : NP

Spleen : NP

Skin : NAD

C.N.S : NAD

Advice :



ECU Number : 2505

Age : 29

Weight : 76

Date : 25/03/2023

MR Number : 23203053

Sex : Female

Ideal Weight : 60

Patient Name: ALISHA LYNGDOH

Height : 162

BMI : 28.96

Ophthalmic Check Up :

Right

Left

Ext Exam

NIL

Vision Without Glasses

6/6 N.5

6/6 N.5

Vision With Glasses

-

-

Final Correction

NORMAL

NORMAL

Fundus

NORMAL

Colour Vision

NORMAL

Advice

NIL

Orthopaedic Check Up :

Ortho Consultation

Ortho Advice

ENT Check Up :

Ear

Nose

Throat

Hearing Test

ENT Advice

General Surgery Check Up :

General Surgery

Abdominal Lump

Hernia

External Genitals

PVR

Proctoscopy

Any Other

Surgical Advice



ECU Number : 2505

Age : 29

Weight : 76

Date : 25/03/2023

MR Number : 23203053

Sex : Female

Ideal Weight : 60

Patient Name: ALISHA LYNGDOH

Height : 162

BMI : 28.96

Gynaec Check Up :

OBSTETRIC HISTORY NULLIGRAVIDA , ML - 3 YRS.

MENSTRUAL HISTORY -

PRESENT MENSTRUAL CYCLE LMP : 4TH DAY OF PERIOD

PAST MENSTRUAL CYCLE -

CHIEF COMPLAINTS -

PA SOFT

PS SLIGHT BLEEDING PRESENT

PV ? NAD

BREAST EXAMINATION RIGHT NORMAL

BREAST EXAMINATION LEFT NORMAL

PAPSMEAR

BMD

MAMMOGRAPHY

ADVICE REGULAR BSE



Patient Name : Ms. ALISHA LYNGDOH Type : OPD
 Gender / Age : Female / 29 Years 3 Months 3 Days Request No. : 115251
 MR No / Bill No. : 23203053 / 231074844 Request Date : 25/03/2023 08:39 AM
 Consultant : Dr. Manish Mittal Collection Date : 25/03/2023 09:14 AM
 Location : OPD Approval Date : 25/03/2023 02:49 PM

CBC + ESR

Test	Result	Units	Biological Ref. Range
Haemoglobin.			
Haemoglobin	12.1	gm/dL	12 - 15
Red Blood Cell Count (T-RBC)	4.54	mill/cmm	3.8 - 4.8
Hematocrit (HCT)	38.4	%	36 - 46
Mean Corpuscular Volume (MCV)	84.6	fl	83 - 101
Mean Corpuscular Haemoglobin (MCH)	26.7	pg	27 - 32
MCH Concentration (MCHC)	31.5	%	31.5 - 34.5
Red Cell Distribution Width (RDW-CV)	15.0	%	11.6 - 14
Red Cell Distribution Width (RDW-SD)	46.6	fl	39 - 46
Total Leucocyte Count (TLC)			
Total Leucocyte Count (TLC)	6.76	thou/cmm	4 - 10
Differential Leucocyte Count			
Polymorphs	62	%	40 - 80
Lymphocytes	32	%	20 - 40
Eosinophils	02	%	1 - 6
Monocytes	03	%	2 - 10
Basophils	01	%	0 - 2
Polymorphs (Abs. Value)	4.17	thou/cmm	2 - 7
Lymphocytes (Abs. Value)	2.17	thou/cmm	1 - 3
Eosinophils (Abs. Value)	0.17	thou/cmm	0.2 - 0.5
Monocytes (Abs. Value)	0.17	thou/cmm	0.2 - 1
Basophils (Abs. Value)	0.08	thou/cmm	0.02 - 0.1
Immature Granulocytes	0.1	%	1 - 3 : Borderline > 3 : Significant
Platelet Count			
Platelet Count	287	thou/cmm	150 - 410
Smear evaluation	Adequate		
ESR	9	mm/1 hr	0 - 12

Test Results are dependent on a number of variables & technical limitations. Hence, it is advised to correlate with clinical findings and other related investigations before any firm opinion is made. Recheck / repeat may be requested.

365 Days / 24 Hours Laboratory Services

Home Collection Facility Available
(Mon To Sat 8:00 am to 5:00 pm)



BHAILAL AMIN
GENERAL HOSPITAL

📍 Bhailal Amin Marg, Gorwa, Vadodra, Gujarat 390003.

🌐 www.baghospital.com | 📞 0265-677 6222, 255 6222 | Follow us : 📱

DEPARTMENT OF LABORATORY MEDICINE

Patient Name	: Ms. ALISHA LYNGDOH	Type	: OPD
Gender / Age	: Female / 29 Years 3 Months 3 Days	Request No.	: 115251
MR No / Bill No.	: 23203053 / 231074844	Request Date	: 25/03/2023 08:39 AM
Consultant	: Dr. Manish Mittal	Collection Date	: 25/03/2023 09:14 AM
Location	: OPD	Approval Date	: 25/03/2023 02:49 PM

CBC + ESR

Immature Granulocyte (IG) count is a useful early marker of infection or inflammation, even when other markers are normal. It is an early and rapid discrimination of bacterial from viral infections. It is also increased in patients on steroid therapy / chemotherapy or haematological malignancy. High IG is always pathological; except in pregnancy and neonates of < 7 days.
Method : HB by Non-Cyanide Hemoglobin analysis method. HCT by RBC pulse height detection method. RBC, TLC & PLC are by Particle Count by Electrical Impedance in Cell Counter. Optical Platelets by Fluorescent + Laser Technology. MCV, MCH, MCHC, RDW (CV & SD) are calculated parameter. DLC by Flowcytometry method using semi-conductor Laser+Smear verification. ESR on Ves metic 20, comparable to Westergrens method and in accordance to ICSH reference method.

---- End of Report ----

Dr. Rakesh Vaidya
MD (Path). DCP.

Test Results are dependent on a number of variables & technical limitations. Hence, it is advised to correlate with clinical findings and other related investigations before any firm opinion is made. Recheck / retest may be requested.



Patient Name : Ms. ALISHA LYNGDOH Type : OPD
 Gender / Age : Female / 29 Years 3 Months 3 Days Request No. : 115251
 MR No / Bill No. : 23203053 / 231074844 Request Date : 25/03/2023 08:39 AM
 Consultant : Dr. Manish Mittal Collection Date : 25/03/2023 09:14 AM
 Location : OPD Approval Date : 25/03/2023 02:50 PM

Haematology

Test	Result	Units	Biological Ref. Range
Blood Group			
ABO system	O		
Rh system.	Positive		

By Gel Technology / Tube Agglutination Method

Note :

- This blood group has been done with new sensitive Gel Technology using both Forward and Reverse Grouping Card with Autocontrol.
- This method check's group both on Red blood cells and in Serum for "ABO" group.

---- End of Report ----

Dr. Rakesh Vaidya
MD (Path). DCP.



Patient Name : Ms. ALISHA LYNGDOH Type : OPD
 Gender / Age : Female / 29 Years 3 Months 3 Days Request No. : 115251
 MR No / Bill No. : 23203053 / 231074844 Request Date : 25/03/2023 08:39 AM
 Consultant : Dr. Manish Mittal Collection Date : 25/03/2023 09:14 AM
 Location : OPD Approval Date : 25/03/2023 02:49 PM

Fasting Plasma Glucose

Test	Result	Units	Biological Ref. Range
<i>Fasting Plasma Glucose</i>			
Fasting Plasma Glucose	210	mg/dL	70 - 110
Post Prandial 2 Hr. Plasma Glucose	270	mg/dL	70 - 140

By Hexokinase method on RXL Dade Dimension

---- End of Report ----

Dr. Rakesh Vaidya
MD (Path). DCP.



Patient Name : Ms. ALISHA LYNGDOH Type : OPD
 Gender / Age : Female / 29 Years 3 Months 3 Days Request No. : 115251
 MR No / Bill No. : 23203053 / 231074844 Request Date : 25/03/2023 08:39 AM
 Consultant : Dr. Manish Mittal Collection Date : 25/03/2023 09:14 AM
 Location : OPD Approval Date : 25/03/2023 02:49 PM

HbA1c (Glycosylated Hb)

Test	Result	Units	Biological Ref. Range
HbA1c (Glycosylated Hb)			
Glycosylated Heamoglobin (HbA1c)	7.2	%	
estimated Average Glucose (e AG) *	159.94	mg/dL	

(Method:

By Automated HPLC analyser on D-10 Biorad. NGSP Certified, US-FDA approved, Traceable to IFCC reference method.

* Calculated valued for past 60 days, derived from HbA1c %, based on formula recommended by the A1c - Derived Average Glucose study from ADA and EASD funded The ADAG trial.

Guidelines for Interpretation:

Indicated Glycemic control of previous 2-3 months

HbA1c%	e AG (mg/dl)	Glycemic control
> 8	> 183	Action suggested...High risk of developing long-term complications. Action suggested, depends on individual patient circumstances
7 - 8	154 - 183	Good
< 7	< 154	Goal...Some danger of hypoglycemic reaction in type I Diabetics. Some Glucose intolerant individuals and Sub-Clinical diabetics may demonstrate (elevated) HbA1c in this area.
6 - 7	126 - 154	Near Normal
< 6	< 126	Nondiabetic level)

---- End of Report ----

Dr. Rakesh Vaidya
MD (Path). DCP.



Patient Name : Ms. ALISHA LYNGDOH Type : OPD
 Gender / Age : Female / 29 Years 3 Months 3 Days Request No. : 115251
 MR No / Bill No. : 23203053 / 231074844 Request Date : 25/03/2023 08:39 AM
 Consultant : Dr. Manish Mittal Collection Date : 25/03/2023 09:14 AM
 Location : OPD Approval Date : 25/03/2023 03:36 PM

Complete Lipid Profile

Test	Result	Units	Biological Ref. Range
Complete Lipid Profile			
Appearance	Clear		
Triglycerides	213	mg/dL	1 - 150
<i>(By Lipase / Glycerol dehydrogenase on RXL Dade Dimension</i>			
<i>< 150 Normal</i>			
<i>150-199 Borderline High</i>			
<i>200-499 High</i>			
<i>> 499 Very High)</i>			
Total Cholesterol	225	mg/dL	1 - 200
<i>(By enzymatic colorimetric method on RXL Dade Dimension</i>			
<i><200 mg/dL - Desirable</i>			
<i>200-239 mg/dL - Borderline High</i>			
<i>> 239 mg/dL - High)</i>			
HDL Cholesterol	48	mg/dL	40 - 60
<i>(By Direct homogenous technique, modified enzymatic non-immunological method on RXL Dade Dimension</i>			
<i>< 40 Low</i>			
<i>> 60 High)</i>			
Non HDL Cholesterol (calculated)	177	mg/dL	1 - 130
<i>(Non- HDL Cholesterol</i>			
<i>< 130 Desirable</i>			
<i>139-159 Borderline High</i>			
<i>160-189 High</i>			
<i>> 191 Very High)</i>			
LDL Cholesterol	161	mg/dL	1 - 100
<i>(By Direct homogenous technique, modified enzymatic non-immunological method on RXL Dade Dimension</i>			
<i>< 100 Optimal</i>			
<i>100-129 Near / above optimal</i>			
<i>130-159 Borderline High</i>			
<i>160-189 High</i>			
<i>> 189 Very High)</i>			
VLDL Cholesterol (calculated)	42.6	mg/dL	12 - 30
LDL Ch. / HDL Ch. Ratio	3.35		2.1 - 3.5
T. Ch./HDL Ch. Ratio	4.69		3.5 - 5
<i>(Recent NECP / ATP III Guidelines / Classification (mg/dl) :)</i>			

--- End of Report ---

Dr. Rakesh Vaidya
MD (Path). DCP.



Patient Name : Ms. ALISHA LYNGDOH
 Gender / Age : Female / 29 Years 3 Months 3 Days
 MR No / Bill No. : 23203053 / 231074844
 Consultant : Dr. Manish Mittal
 Location : OPD

Type : OPD
 Request No. : 115251
 Request Date : 25/03/2023 08:39 AM
 Collection Date : 25/03/2023 09:14 AM
 Approval Date : 25/03/2023 02:50 PM

Renal Function Test (RFT)

Test	Result	Units	Biological Ref. Range
Urea (By Urease Kinetic method on RXL Dade Dimension)	25	mg/dL	10 - 45
Creatinine (By Modified Kinetic Jaffe Technique)	0.79	mg/dL	0.6 - 1.1
Estimate Glomerular Filtration rate (Ref. range : > 60 ml/min for adults between age group of 18 to 70 yrs. EGFR Calculated by IDMS Traceable MDRD Study equation. Reporting of eGFR can help facilitate early detection of CKD. By Modified Kinetic Jaffe Technique)	More than 60		
Uric acid (By Uricase / Catalase method on RXL Siemens)	4.2	mg/dL	2.2 - 5.8

--- End of Report ---

Dr. Rakesh Vaidya
MD (Path), DCP.



Patient Name : Ms. ALISHA LYNGDOH
 Gender / Age : Female / 29 Years 3 Months 3 Days
 MR No / Bill No. : 23203053 / 231074844
 Consultant : Dr. Manish Mittal
 Location : OPD

Type : OPD
 Request No. : 115251
 Request Date : 25/03/2023 08:39 AM
 Collection Date : 25/03/2023 09:14 AM
 Approval Date : 25/03/2023 02:49 PM

Liver Function Test (LFT)

Test	Result	Units	Biological Ref. Range
Bilirubin			
Bilirubin - Total	0.59	mg/dL	0 - 1
Bilirubin - Direct	0.10	mg/dL	0 - 0.3
Bilirubin - Indirect	0.49	mg/dL	0 - 0.7
<i>(By Diazotized sulfanilic acid on RXL Dade Dimension.)</i>			
Aspartate Aminotransferase (SGOT/AST)	19	U/L	13 - 35
<i>(By IFCC UV kinetic method on RXL Dade Dimension.)</i>			
Alanine Aminotransferase (SGPT/ALT)	30	U/L	14 - 59
<i>(By IFCC UV kinetic method on RXL Dade Dimension.)</i>			
Alkaline Phosphatase	90	U/L	42 - 98
<i>(BY PNPP AMP method on RXL Dade Dimension.)</i>			
Gamma Glutamyl Transferase (GGT)	30	U/L	5 - 55
<i>(By IFCC method on RXL Dade Dimension.)</i>			
Total Protein			
Total Proteins	7.79	gm/dL	6.4 - 8.2
Albumin	3.73	gm/dL	3.4 - 5
Globulin	4.06	gm/dL	3 - 3.2
A : G Ratio	0.92		1.1 - 1.6
<i>(By Biuret endpoint and Bromocresol purple method on RXL Dade Dimension.)</i>			

--- End of Report ---

Dr. Rakesh Vaidya
MD (Path). DCP.



Patient Name : Ms. ALISHA LYNGDOH
 Gender / Age : Female / 29 Years 3 Months 3 Days
 MR No / Bill No. : 23203053 / 231074844
 Consultant : Dr. Manish Mittal
 Location : OPD

Type : OPD
 Request No. : 115251
 Request Date : 25/03/2023 08:39 AM
 Collection Date : 25/03/2023 09:14 AM
 Approval Date : 25/03/2023 02:49 PM

Thyroid Hormone Study

Test	Result	Units	Biological Ref. Range
Triiodothyronine (T3)	1.21	ng/ml	
<i>(Done by 4th generation electrochemiluminescence based method on automated immunoassay / Cobas e 411.</i>			
<i>Reference interval (ng/ml)</i>			
1 - 3 days	: 0.1 - 7.4		
1-11 months	: 0.1 - 2.45		
1-5 years	: 0.1 - 2.7		
6-10 years	: 0.9 - 2.4		
11-15 years	: 0.8 - 2.1		
16-20 years	: 0.8 - 2.1		
Adults (20 - 50 years)	: 0.7 - 2.0		
Adults (> 50 years)	: 0.4 - 1.8		
Pregnancy (in last 5 months)	: 1.2 - 2.5		
<i>(Reference : Tietz - Clinical guide to laboratory test, 4th edition)</i>			
Thyroxine (T4)	8.94	mcg/dL	
<i>(Done by 4th generation electrochemiluminescence based method on automated immunoassay / Cobas e 411.</i>			
<i>Reference interval (mcg/dL)</i>			
1 - 3 days	: 11.8 - 22.6		
1 - 2 weeks	: 9.8 - 16.6		
1 - 4 months	: 7.2 - 14.4		
4 - 12 months	: 7.8 - 16.5		
1-5 years	: 7.3 - 15.0		
5 - 10 years	: 6.4 - 13.3		
10 - 20 years	: 5.6 - 11.7		
Adults / male	: 4.6 - 10.5		
Adults / female	: 5.5 - 11.0		
Adults (> 60 years)	: 5.0 - 10.7		
<i>(Reference : Tietz - Clinical guide to laboratory test, 4th edition)</i>			
Thyroid Stimulating Hormone (US-TSH)	4.42	microIU/ml	
<i>(Done by 4th generation electrochemiluminescence based method on automated immunoassay / Cobas e 411.</i>			
<i>Reference interval (microIU/ml)</i>			
Infants (1-4 days)	: 1.0 - 39		
2-20 weeks	: 1.7 - 9.1		
5 months - 20 years	: 0.7 - 6.4		
Adults (21 - 54 years)	: 0.4 - 4.2		
Adults (> 55 years)	: 0.5 - 8.9		
<i>Pregnancy :</i>			
1st trimester	: 0.3 - 4.5		
2nd trimester	: 0.5 - 4.6		
3rd trimester	: 0.8 - 5.2		
<i>(Reference : Tietz - Clinical guide to laboratory test, 4th edition)</i>			

Test Results are dependent on a number of variables & technical limitations. Hence, it is advised to correlate with clinical findings and other related investigations before any firm opinion is made. Recheck / retest may be requested.

---- End of Report ----

Dr. Rakesh Vaidya
MD (Path). DCP.



Patient Name	: Ms. ALISHA LYNGDOH	Type	: OPD
Gender / Age	: Female / 29 Years 3 Months 3 Days	Request No.	: 115251
MR No / Bill No.	: 23203053 / 231074844	Request Date	: 25/03/2023 08:39 AM
Consultant	: Dr. Manish Mittal	Collection Date	: 25/03/2023 09:14 AM
Location	: OPD	Approval Date	: 25/03/2023 02:49 PM

Urine routine analysis (Auto)

Test	Result	Units	Biological Ref. Range
Physical Examination			
Quantity	30	mL	
Colour	Pale Yellow		
Appearance	Clear		
Chemical Examination (By Reagent strip method)			
pH	6.0		
Specific Gravity	<=1.005		
Protein	Negative	gm/dL	0 - 5
Glucose	Negative	mg/dL	0 - 5
Ketones	Negative		0 - 5
Bilirubin	Negative		Negative
Urobilinogen	Negative		Negative (upto 1)
Blood	Negative		Negative
Leucocytes	Negative		Negative
Nitrite	Negative		Negative
Microscopic Examination (by Microscopy after Centrifugation at 2000 rpm for 10 min or on fully automated Sysmex urine sedimentation analyzer UF4000)			
Red Blood Cells	0 - 1	/hpf	0 - 2
Leucocytes	0 - 1	/hpf	0 - 5
Epithelial Cells	0 - 1	/hpf	0 - 5
Casts	Nil	/lpf	Nil
Crystals	Nil	/hpf	Nil
Mucus	Absent	/hpf	Absent
Organism	Absent		

Test Results are dependent on a number of variables & technical limitations. Hence, it is advised to correlate with clinical findings and other related investigations before any opinion is made. Recheck / retest may be requested.

---- End of Report ----

Dr. Rakesh Vaidya
MD (Path), DCP.



BHAILAL AMIN
GENERAL HOSPITAL

📍 Bhaialal Amin Marg, Gorwa, Vadodara, Gujarat 390003.
🌐 www.baghospital.com | ☎ 0265-677 6222, 255 6222 | Follow us :

DEPARTMENT OF DIAGNOSTIC RADIOLOGY

ADVANCED DIGITAL SOLUTIONS

- Computer Radiography
- Ultra Sensitive Colour Doppler
- Ultra High Resolution Sonography
- Multi-Detector CT Scan
- Mammography
- Interventional Radiology
- Digital Subtraction Angiography
- Foetal Echocardiography
- Echocardiography

Patient No. : 23203053 Report Date : 25/03/2023
Request No. : 190058323 25/03/2023 8.39 AM
Patient Name : Ms. ALISHA LYNGDOH
Gender / Age : Female / 29 Years 3 Months 3 Days

X-Ray Chest AP

Both lung fields are clear.
Both costophrenic sinuses appear clear.
Heart size is normal.
Hilar shadows show no obvious abnormality.
Aorta is normal.

• ULTRA SONOGRAPHY CANNOT DETECT ALL ABNORMALITIES
• NOT VALID FOR MEDICO-LEGAL PURPOSES
• CLINICAL CORRELATION RECOMMENDED

Prerna C Hasani

Dr.Prerna C Hasani, MD
Consultant Radiologist





BHAILAL AMIN
GENERAL HOSPITAL

📍 Bhaialal Amin Marg, Gorwa, Vadodara, Gujarat 390003.
🌐 www.baghospital.com | ☎ 0265-677 6222, 255 6222 | Follow us : (f) (i) (t) (e)

DEPARTMENT OF DIAGNOSTIC RADIOLOGY

ADVANCED DIGITAL SOLUTIONS

- Computer Radiography
- Ultra Sensitive Colour Doppler
- Ultra High Resolution Sonography
- Multi-Detector CT Scan
- Mammography
- Interventional Radiology
- Digital Subtraction Angiography
- Foetal Echocardiography
- Echocardiography

Patient No. : 23203053 Report Date : 25/03/2023
Request No. : 190058352 25/03/2023 8.39 AM
Patient Name : **Ms. ALISHA LYNGDOH**
Gender / Age : Female / 29 Years 3 Months 3 Days

USG : Abdomen (Excluding Pelvis) Or Upper Abdomen

Liver is normal in size and echopattern. No mass lesion identified. The hepaticveins are clear and patent. PV patent. No dilated IHBR.

Gall bladder is well distended and shows no obvious abnormality. Common bile duct measures 4 mm in diameter.

Pancreas shows no obvious abnormality. Tail obscured. Spleen is normal size and echopattern.

Both kidneys are normal in shape and position. Normal echogenicity and cortico medullary differentiation is noted. No hydronephrosis seen. **3mm calculus seen in left kidney .**

Uterus is anteverted, normal in size and echo pattern. Endometrium thickness is about 5 mm. No obvious mass lesion seen.

Uterine length : 73 mm.
A.P. : 36 mm.

Both ovaries are normal .

Urinary bladder is well distended and appears normal.

No ascites.

COMMENT:

Left calculus.

Kindly correlate clinically

Prerna C Hasani

Dr.Prerna C Hasani, MD
Consultant Radiologist



• ULTRA SONOGRAPHY CANNOT DETECT ALL ABNORMALITIES
 • NOT VALID FOR MEDICO-LEGAL PURPOSES
 • CLINICAL CORRELATION RECOMMENDED



H-2015-0297

MC-3004

E-2021-0097


Patient No. : 23203053 Report Date : 25/03/2023
Request No. : 190058392 25/03/2023 8.39 AM
Patient Name : Ms. ALISHA LYNGDOH
Gender / Age : Female / 29 Years 3 Months 3 Days

Echo Color Doppler

MITRAL VALVE : NORMAL
AORTIC VALVE : TRILEAFLET, NORMAL
TRICUSPID VALVE : NORMAL, NO TR
PULMONARY VALVE : NORMAL
LEFT ATRIUM : NORMAL
AORTA : NORMAL
LEFT VENTRICLE : NORMAL, NO REGIONAL WALL MOTION ABNORMALITY,
LVEF=60%
RIGHT ATRIUM : NORMAL
RIGHT VENTRICLE : NORMAL
I.V.S. : INTACT
I.A.S. : INTACT
PULMONARY ARTERY : NORMAL
PERICARDIUM : NORMAL
COLOUR/DOPPLER FLOW MAPPING : NO LV diastolic dysfunction
NO AR, MR, TR, NO PAH

FINAL CONCLUSION:

1. ALL CARDIAC CHAMBERS ARE NORMAL IN DIMENSIONS
2. NO REGIONAL WALL MOTION ABNORMALITY AT REST
3. NORMAL LV SYSTOLIC FUNCTION, LVEF=60%
4. NORMAL VALVES
5. NO LV DIASTOLIC DYSFUNCTION
6. NO AR,MR, TR, NO PULMONARY HYPERTENSION, (IVC COLLAPSING)
7. NO PERICARDIAL EFFUSION, CLOT VEGETATION.


Dr. KILLOL KANERIA MD, DM
Consultant Cardiologist

Name: Alisha Iyngdoh
Patient ID: 23203053

25.03.2023 10:15:10
Standard 12-Lead

Date of birth: 21.12.1993
Gender: Female
Height: [blank]
Weight: [blank]
Ethnicity: Undefined
Facemaker: Unknown
Indication: [blank]
Remark: [blank]

Visit ID: [blank]
Room: [blank]
Medication: [blank]
Order ID: [blank]
Ord. prov: [blank]
Ord. prot: [blank]

HR: 62 bpm
P axis: 40°
QRS axis: 71°
T axis: 29°

RR: 972 ms
P: 111 ms
PR: 134 ms
QRS: 71 ms
QT: 394 ms
QTc: 400 ms

Normal

Handwritten signature



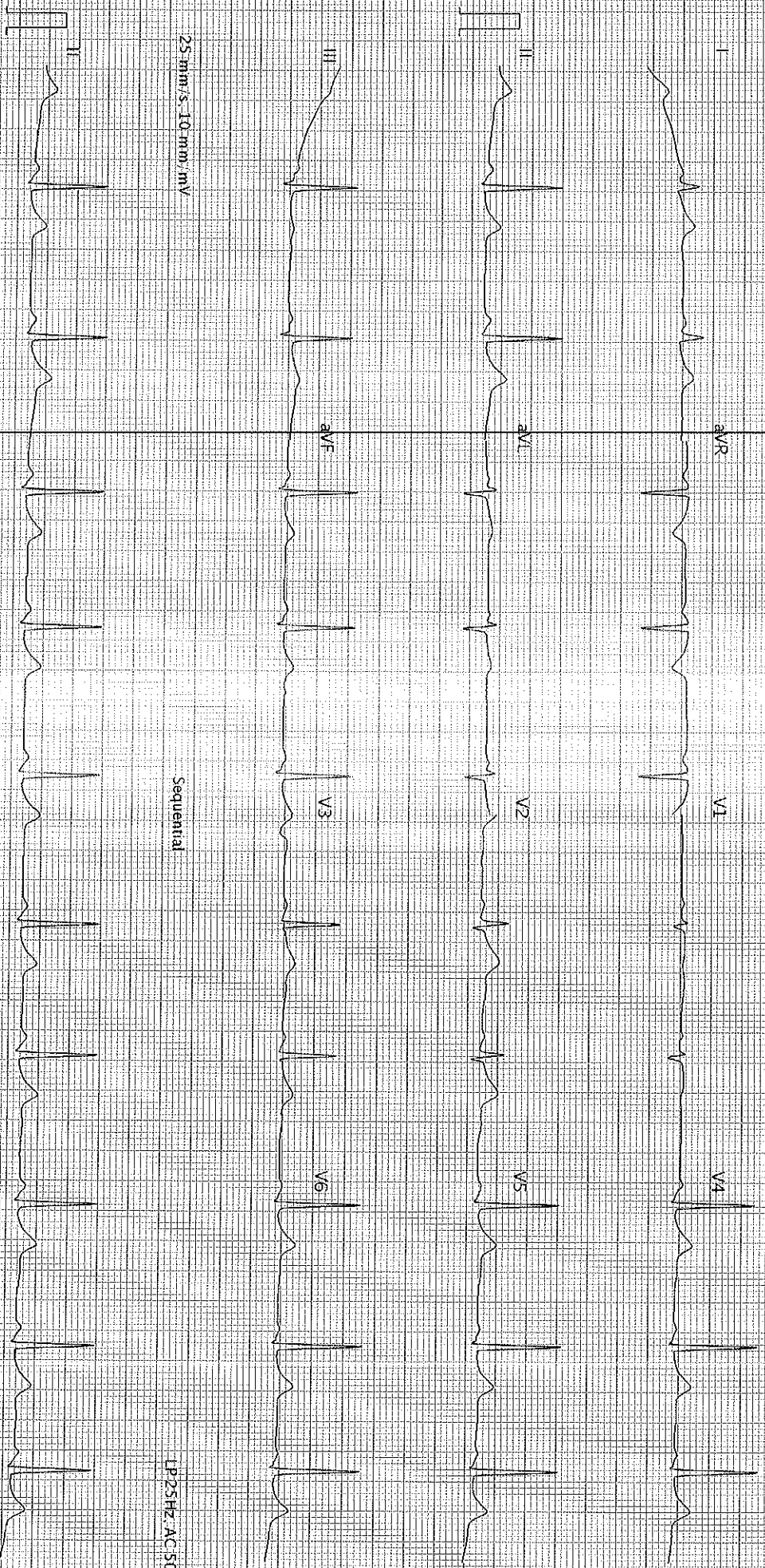

25 mm/s, 10 mm/mV

Sequential

LP25Hz AC50Hz

25 mm/s, 10 mm/mV

LP25Hz AC50Hz

AT-102-GZ1-2-0 (D086-0)110300

Printed on 25.03.2023 10:15:23

SCHILLER

Part No. 2.15/048M

00123

Page 1 of 1

QBC