

Age **35** **2** **28**  
years months days

Gender **Male**

Heart Rate **71 bpm**

**Patient Vitals**

BP: NA  
Weight: 106 kg  
Height: 190 cm  
Pulse: NA  
Spo2: NA  
Resp: NA  
Others: \_\_\_\_\_

**Measurements**

QSRD: 88 ms  
QT: 376 ms  
QTc: 408 ms  
PR: 146 ms  
P-R-T: 5° 10° 28°



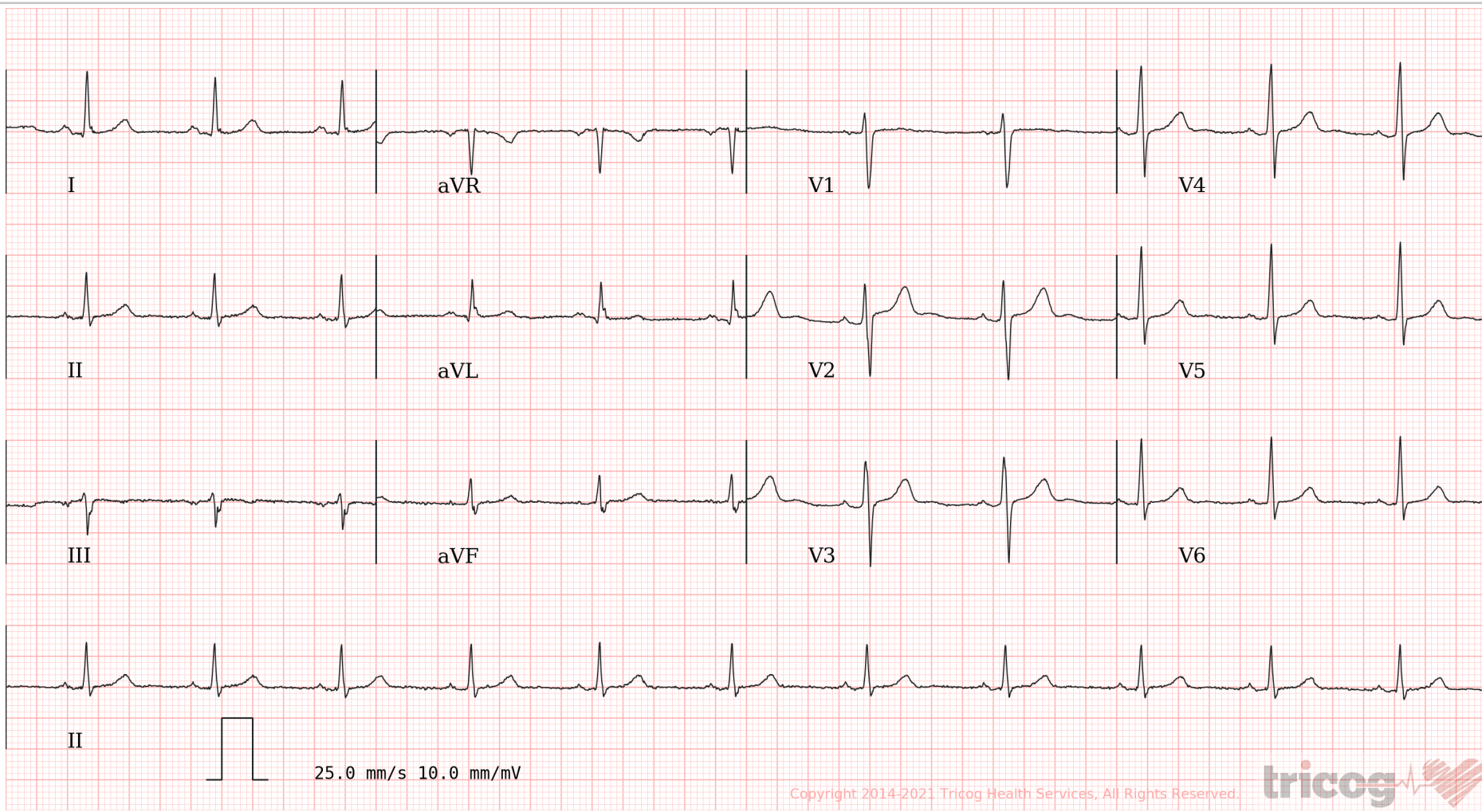

Copyright 2014-2021 Tricog Health Services, All Rights Reserved.



ECG Within Normal Limits: Sinus Rhythm, Normal Axis. Please correlate clinically.

REPORTED BY

*Dr. Anand N Motwani*

Dr. Anand N Motwani  
M.D (General Medicine)  
Reg No 39329 M.M.C