

MEDICAL EXAMINATION FORM

NAME OF EXAMINEE: PINKY KUNWAR

DATE OF BIRTH: 01/01/1969

REF BY: BOB

FAMILY HISTORY : Not significant

PAST HISTORY : R/O hypertension and diabetes mellitus for 3 years.

GENERAL PHYSICAL EXAMINATION

BUILT: well built

PALLOR: not seen.

HEIGHT: 152 Cms

WEIGHT: 67 Kgs

BMI: 29.0

	1 st Reading
BLOOD PRESSURE	<u>150/100 mmHg</u>
PULSE	<u>80/min</u>
RESPIRATION	<u>20/min</u>

SYSTEMATIC EXAMINATION

RESPIRATORY SYSTEM :

CARDIOVASCULAR SYSTEM:

ABDOMEN :

VISION :

B/E

DVA - 6/6

DVB - N6

REMARKS BY MEDICAL EXAMINER:

Colon normal. Normal

DR. SIGNATURE:

Dr. PRIYA MAHAJAN
Psychology
Regd. No. 1000

PAN HEALTH
S.C.O. 56, 1st Floor
Sec. 47-D, Chandigarh



सत्यमेव जयते
भारत सरकार



आधार

भारतीय विशिष्ट पहचान प्राधिकरण

भारत सरकार

Unique Identification Authority of India
Government of India

नामांकन क्रम / Enrollment No 1093/48001/00543

To,
पिंकी कुंवर
Pinky Kunwar
W/O Bharat Singh Kunwar
45, Ballupur Near O N G C Hospital
Dehradun
Dehradun G.P.O. Dehradun
Uttarakhand 248001
9411011969

Ref: 153 / 22E / 304762 / 305235 / P



UE504298209IN



आपका आधार क्रमांक / Your Aadhaar No. :

2974 2852 6785

आधार — आम आदमी का अधिकार



भारत सरकार
GOVERNMENT OF INDIA



पिंकी कुंवर
Pinky Kunwar
जन्म वर्ष / Year of Birth : 1969
महिला / Female



2974 2852 6785

आधार — आम आदमी का अधिकार

DR. S. V. MAHAJAN
2019

DR. S. V. MAHAJAN
2019

BPL - 02

09:23:14 29 Mar 2022

Pat. Id: 01 Jan 1969 [F]



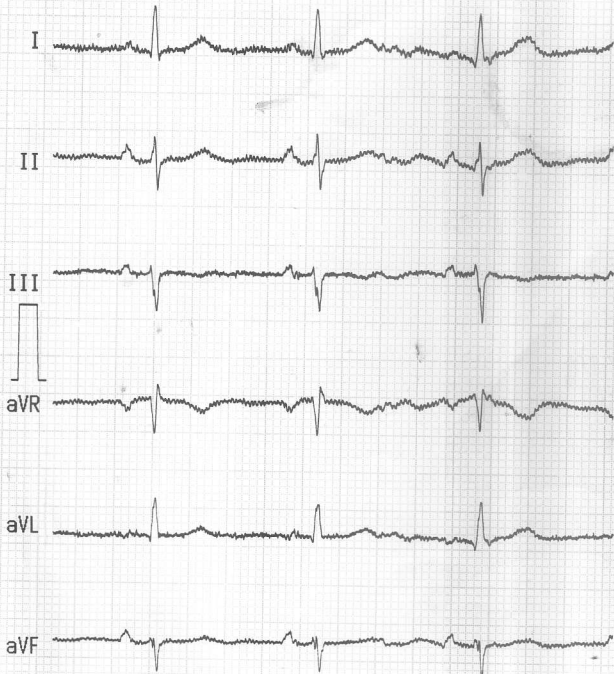

10mm/mV 25mm/s Auto



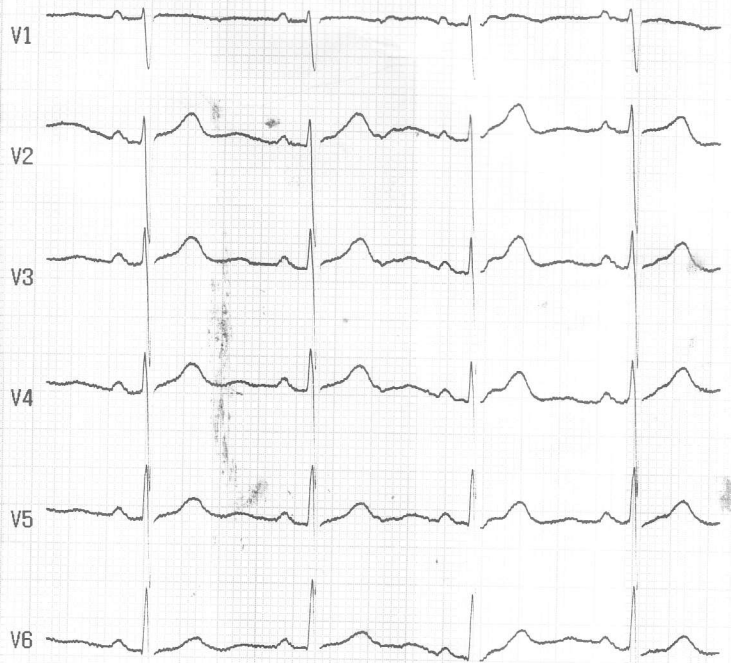

CARDIART 8108 R BPL

CARDIART

09:23:14 29 Mar 2022

Pat. Id:
 Surname: Pinky Kumar
 Name:
 birth: 01 Jan 1969 sex: F

Remarks:

heart rate 70 bpm

P 106 ms PR 156 ms QRS 76 ms
 QT 378 ms QTc 408 ms QTd 105 %

frontal vectors: P 0.17 mV 64 degree
 QRS 0.59 mV 0 degree
 T 0.14 mV 17 degree
 normal axis

normal ECG

Dr. Atish Gupta
 MD

CARDIART

rhythm:

BPL - 02

sinus rhythm

/

-----B-----B-----V

/specific findings:

noise 22 uV medium

R loss or reduction in: III AVF

reduced R in: II V5

deep S in: V5 V6

QT dispersion: Std 10 ms Max 28 ms
from 7 out of 8 leads

QT dispersion: Std 8 ms Max 22 ms
from 5 out of 6 chest leads

\QRS-T evaluation:

normal

PAN HEALTH
 S.C.O. 56, 1st Floor
 Sec. 47-D, Chandigarh

SCO 41, Level I, Sector 47-D,
CHANDIGARH - 160 047

Ph. 0172-2633141 M : 98767 00150
Email : tricityhealthcare47@gmail.com

PATIENT NAME : Mrs. PINKY KUNWAR	AGE : 54 YRS / FEMALE
REFERRED BY : PAN HEALTH LAB	VISIT DATE : 29-MARCH-2022
VISIT NO. : 01	

CLINICAL PROFILE: MEDICAL CHECK-UP.

USG WHOLE ABDOMEN

IMPRESSION

- Diffuse fatty changes are noted in the both lobes of liver (GRADE-II).
To Correlate with LFT/ LIPID profile.
- Normal size & echotexture of bilateral kidneys.
- No evidence of significant renal calculus noted in bilateral kidneys.
- **POSTMENOPAUSAL CHANGES** are noted in the uterus. A well defined **HETEROECHOIC LESION** is noted in the **MYOMETRIUM** along the fundal region measuring approx. 2.7 x 2.3 cm in size **LIKELY UTERINE FIBROID.**

Please correlate clinically and with findings of other relevant investigations.

OBSERVATIONS ARE AS BELOW

LIVER: is normal in size, shape, & outline and homogeneous echotexture. Diffuse fatty changes are noted in the both lobes of liver. Intrahepatic & extrahepatic biliary radicals are not dilated. Hepatic veins are normal.

PORTA: Portal vein is normal in caliber. No periportal collaterals noted. CBD is normal in course and calibre in traceable portion.

GALL BLADDER: is partially distended and shows no wall thickening. No intraluminal echogenic foci/ sludge noted. No pericholecystic collection noted.



SCO 41, Level I, Sector 47-D,
 CHANDIGARH - 160 047

Ph. 0172-2633141 M : 98767 00150
 Email : tricityhealthcare47@gmail.com

PANCREAS: It is normal in size, shape, outline & echotexture. No peripancreatic collection noted.

SPLEEN: It is normal in size & echotexture. No focal lesion noted. Splenic vein calibre at the hilum is within normal limits. No collaterals observed at the splenic hilum.

RETROPERITONEUM: No e/o significant lymphadenopathy noted. Aorta & IVC appears normal.

RIGHT KIDNEY: is normal in size and measures cm, shape and echotexture. Cortical echogenicity is normal. Cortico-medullary differentiation is maintained. No pelvicalyceal system dilatation noted. No calculus noted.

LEFT KIDNEY: is normal in size and measures cm, shape and echotexture. Cortical echogenicity is normal. Cortico-medullary differentiation is maintained. No pelvicalyceal system dilatation noted. No calculus noted.

URINARY BLADDER: Well distended. Wall thickness is normal. No calculi /debris noted. No fluid/fluid level noted.

UTERUS: Postmenopausal changes are noted.

A well defined HETEROECHOIC LESION is noted in the MYOMETRIUM along the fundal region measuring approx. 2.7 x 2.3 cm in size.

No Adnexal cyst / mass noted. No fluid noted in cul-de-sacs.

No free fluid or obvious abnormality in visualized bowel loops. Gut loops show normal peristalsis.

PAN HEALTH
 S.C.O. 56, 1st Floor
 Sec. 47-D, Chandigarh

Dr. Aman Deepak
 Consultant Radiologist

Dr. Aman Deepak
 Consultant Radiologist
 Regd. No. 611131



Doppler Studies | Real Time 2D & 3D Ultrasound | Obstetric Ultrasound & Doppler | Fetal Interventions | X-rays & Special Investigations

This is only a professional opinion of the imaging findings and not the final Diagnosis. It needs correlation with clinical status and other relevant investigations also.

This report is not valid for medico legal purpose.

SCO 41, Level I, Sector 47-D,
CHANDIGARH - 160 047

Ph. 0172-2633141 M : 98767 00150
Email : tricityhealthcare47@gmail.com

PATIENT NAME : Mrs. PINKY KUNWAR	AGE	: 54 YRS / FEMALE
REFERRED BY : PAN HEALTH LAB	VISIT DATE	: 29-MARCH-2022
VISIT NO.	: 01	

CLINICAL PROFILE: MEDICAL CHECK-UP.

X-RAY CHEST (PA View)

OBSERVATIONS

Mildly increased bronchovascular markings are seen B/L lung fields.

Both lungs appear clear with no obvious parenchymal lesions.

Bilateral hila appear unremarkable.

CP angles appear normal.

Cardiac size appears normal.

Domes of diaphragm appear unremarkable.

No free air seen under the domes of diaphragm.

Bony thoracic cage & soft tissues under view appear unremarkable.

IMPRESSION:

Mildly increased bronchovascular markings are seen B/L lung fields.

Please correlate clinically and with findings of other relevant investigations.

PAN HEALTH
S.C.O. 56, 1st Floor
Sec. 47-D, Chandigarh

Dr. Aman Deepak
Consultant Radiologist
Regd. No. 61131





Patient Name :- Mrs Pinky Kanwar
Receipt Date :- 29 Mar 2022
Address :- BOB, Chandigarh

Guardian :-
Receipt No. :- 11220006509

Reg. No. :- 22032910
Age/Sex :- 55 Y / F
Mobile No. :- 1111111111

Final Report

Investigations	Observations	Biological Reference Interval	Unit
COMPLETE BLOOD COUNTS (CBC)			
<i>Method: SPECTROPHOTOMETER/AUTOMATED CELL COUNTER</i>			
HAEMOGLOBIN	15.4	11.00 - 16.00	mg/dl
<i>Method : Spectrophotometer /Automated cell counter</i>			
TLC	7000	4000-11000	/cmm
DLC DIFFERENTIAL LEUCOCYTE COUNT			
<i>Method : Microscopy</i>			
NEUTROPHILS	68	40-75	%
LYMPHOCYTES	25	20-40	%
EOSINOPHILS	04	1-6	%
MONOCYTES	03	2-10	%
BASOPHILS	00	<0-1	%
RBCS (RED BLOOD CELLS)	5.33	3.80 - 4.80	millions/cumm
<i>Method : Impedance/Automated cell counter</i>			
PCV	48.1	35.00 - 45.00	%
<i>Method : Calculation/Automated cell counter</i>			
MCV(MEAN CELL VOLUME)	90.2	80.00 - 100.00	fL
<i>Method : Calculation/Automated cell counter</i>			
MCH(MEAN CELL HAEMOGLOBIN)	28.9	27.00 - 32.00	pg
<i>Method : Calculation/Automated cell counter</i>			
MCHC	32.0	31.50 - 34.50	g/dL
<i>Method : Calculation/Automated cell counter</i>			
PLATELET COUNT	1.60	1.50 - 4.50	Lakhs/cmm
<i>Method : Impedance/Automated cell counter</i>			
RDW	14.5	10.00 - 15.00	%
PDW	15.9	9.00 - 17.00	fL
MPV	10.0	9.00 - 13.00	fL
P-LCR	36.3	13.00 - 43.00	%

<<:END OF REPORT::>>

Priya
Dr. Priya Mahajan MBBS
(DNB Pathology)



Patient Name :- Mrs Pinky Kanwar
Receipt Date :- 29 Mar 2022
Address :- BOB, Chandigarh

Guardian :-
Receipt No. :- 11220006509

Reg. No. :- 22032910
Age/Sex :- 55 Y / F
Mobile No. :- 1111111111

Final Report

Investigations	Observations	Biological Reference Interval	Unit
LIPID PROFILE			
TOTAL CHOLESTROL Method : Cholesterol oxidase & peroxidase	189.0	125.00 - 200.00	mg/dl
TRIGLYCERIDES Method : GPO Method	80.0	upto 150	mg/dl
HDL CHOLESTROL Method : DIRECT HDL	65.3	42.00 - 88.00	mg/dl
LDL CHOLESTROL Method : Calculated	107.70	<130	mg/dl
VLDL Method : Calculated	16.00	7.00 - 35.00	mg/dl
CHOL/HDL RATIO Method : Calculated	2.89	0.00 - 3.50	RATIO
LDL/HDL RATIO Method : Calculated	1.75	<3	ratio

<<:END OF REPORT::>>


 Dr. Priya Mahajan MBBS
 (DNB Pathology)



Patient Name :- Mrs Pinky Kanwar
Receipt Date :- 29 Mar 2022
Address :- BOB, Chandigarh

Guardian :-
Receipt No. :- 11220006509

Reg. No. :- 22032910
Age/Sex :- 55 Y / F
Mobile No. :- 1111111111

Final Report

Investigations	Observations	Biological Reference Interval	Unit
LIVER FUNCTION TESTS (LFT)			
TOTAL BILIRUBIN Method : Diazo Method	0.96	0.00 - 2.00	mg/dl
DIRECT BILIRUBIN Method : Diazo Method	0.21	0.00 - 0.40	mg/dl
INDIRECT BILIRUBIN Method : Calculated	0.75	0.20 - 0.80	mg/dl
SGOT Method : IFCC KINETIC METHOD	26.0	7.00 - 31.00	U/L
SGPT(ALT) Method : IFCC KINETIC METHOD	39.0	5.00 - 45.00	U/L
ALKALINE PHOSPHATASE Method : PNPP	9.6	42.00 - 369.00	U/L
TOTAL PROTIENS Method : Biuret reaction end point	6.3	4.60 - 7.80	g/dl
ALBUMIN Method : Method: Bormocresol green	3.8	3.50 - 5.00	g/dl
GLOBULIN Method : Calculated	2.50	2.30 - 3.60	gm/dl
A/G RATIO Method : Calculated	1.52	1.00 - 2.00	RATIO
GAMMA GT (GGT)	32.2	7.00-43.00	U / L

<<:END OF REPORT::>>

Priya
Dr. Priya Mahajan MBBS
(DNB Pathology)



Patient Name :- Mrs Pinky Kanwar
Receipt Date :- 29 Mar 2022
Address :- BOB, Chandigarh

Guardian :-
Receipt No. :- 11220006509

Reg. No. :- 22032910
Age/Sex :- 55 Y / F
Mobile No. :- 1111111111

Final Report

Investigations	Observations	Biological Reference Interval	Unit
CREATININE Method: JAFFES METHOD	0.81	0.60-1.20	mg/dl
BLOOD UREA NITROGEN (BUN)	14.0	6.00 -21.00	mg/dl
URIC ACID Method: URICASE - POD	5.2	2.60 -6.20	mg/dl
THYROID PROFILE (T3,T4,TSH)			
T3	1.35	0.70 - 2.04	ng/mL
T4 Method : CLIA	9.6	5.00 - 12.60	µg/dL
TSH Method : CLIA	3.21	0.35 - 5.50	µIU/mL
BLOOD GROUP (ABO &RH TYPING) Method: SLIDE METHOD			
BLOOD GROUP (ABO RH) Method : SLIDE METHOD	B		
RH	POSITIVE		
HBA1C (GLYCOSYLATED HAEMOGLOBIN) Method: BORONATE AFFINITY ASSAY	6.1	4.00 Estimated Average Gl- 6.00	%
GLUCOSE (FASTING) Method: GOD POD	115.0	70.00 -110.00	mg/dl
GLUCOSE (PP) Method: GOD POD	127.8	70.00 -140.00	mg/dl

<<:END OF REPORT::>>


Dr. Priya Mahajan MBBS
(DNB Pathology)



ISO: 9001:2008 Certified



Dr. Priya Mahajan
MBBS, DNB (Pathology)
+91 99884-63931

SCO 56, 1st Floor, Sector 47-D, Chandigarh
Ph. : 0172-5006756, E-mail : panhealth35@gmail.com



Patient Name :- Mrs Pinky Kanwar Guardian :- Reg. No. :- 22032910
Receipt Date :- 29 Mar 2022 Receipt No. :- 11220006509 Age/Sex :- 55 Y / F
Address :- BOB, Chandigarh Mobile No. :- 1111111111

Final Report

Investigations	Observations	Biological Reference Interval	Unit
----------------	--------------	-------------------------------	------

URINE ROUTINE EXAMINATION

PHYSICAL EXAMINATION

COLOR PALE YELLOW
APPEARANCE CLEAR

CHEMICAL EXAMINATION

URINE GLUCOSE	NIL	NIL	
URINE SPECIFIC GRAVITY	1.020	1.01 - 1.03	
URINE PH	6.0	4.8-7.6	
URINE PROTEIN	NIL	NIL	

MICROSCOPIC EXAMINATION

URINE PUS CELLS	02-04	2.00 - 3.00	/HPF
URINE RBC	ABSENT	Absent	/HPF
EPITHELIAL CELLS	04-06	0-5	/HPF
CASTS	NOT SEEN		
CRYSTALS	NOT SEEN		
OTHERS	NIL		

<<:END OF REPORT::>>

Dr. Priya Mahajan MBBS
(DNB Pathology)