



**SHREE VINAYAK
ULTRASOUND CENTRE**
COLOR DOPPLER



Reg. No.: 107/2013

Juran Chapra, Near Govt. School
Road No.-4, Muzaffarpur

Dr. A. R. Sinha
M.D. Ph.D.
(Sonologist)

NAME - MR.CHHOTU PASWAN

PART SCANNED—WHOLE ABDOMEN

DATE-23.11.2023

REFERRED BY DR.—SELF

SEX-MALE

REPORT

LIVER : Measures :- 151.0mm.Enlarge in shape & size . Reveals normal homogenous echotexture with no sizable focal lesion. Porta & IHBRs are normal.

G.B. : Gall bladder is Contracted. wall thickened. There is no evidence of any intraluminal mass lesion or calculi seen.

C.B. D. : Normal in caliber.

P.V. : Normal in caliber.

PANCREAS : Normal in shape size and echo texture. Pancreatic duct is normal. No calcification or mass lesion seen..

SPLEEN : (Measures : 126.0mm Bipolar). Enlarge in shape size and echo texture.No focal Lesion seen in parenchyma.

KIDNEY : Both kidneys are normal in shape , size and cortical echo texture.The cortico-medullary differentiation is intact. No calculus or hydronephrotic change is seen on either side .

U. BLADDER : Urinary bladder is normal in size, shape & contour. No intraluminal lesion or calculi is seen. The wall is thickness is normal.

PROSTATE :- Appears normal in size with normal echo texture.

**IMPRESSION : HEPATOSPLENOMEGALY.
G.B. CONTRACTED & WALL THICKENED .**

THANKS

SONOLOGIST.

THIS IS PROFESSIONAL OPINION. NOT THE DIAGNOSIS. THIS SHOULD BE CLINICALLY CORRELATED.
NOT FOR MEDICO LEGAL PURPOSES. ALL THE FINDING ARE VALID FOR THE DAY OF SCANNING RADIOLOGICAL
AND IMAGING DIAGNOSIS ALONE ARE NOT ALWAYS CONFIRMATORY AND SHOULD BE CORRELATED WITH CLINICAL
FINDING INCASE OF ANY DOUBT. (SEX DETERMINATION IS NOT DONE HERE)

SUNRISE PATHOLOGY ECG report

ID : 20231121171813 HR : 79 bpm
Name : CHHOTU PASWAN PR : 118 ms
Gender : M QRS : 106 ms
Age : 38 Years QT/QTc : 362/395 ms
Dept : P/QRS/T : 64/75/45 °
Bed No. : RV5/SV1 : 1.680/0.000 mv
 RV5+SV1 : 1.680 mv

<<Interpretations >>
Sinus rhythm
Normal ECG

Confirm and sign:

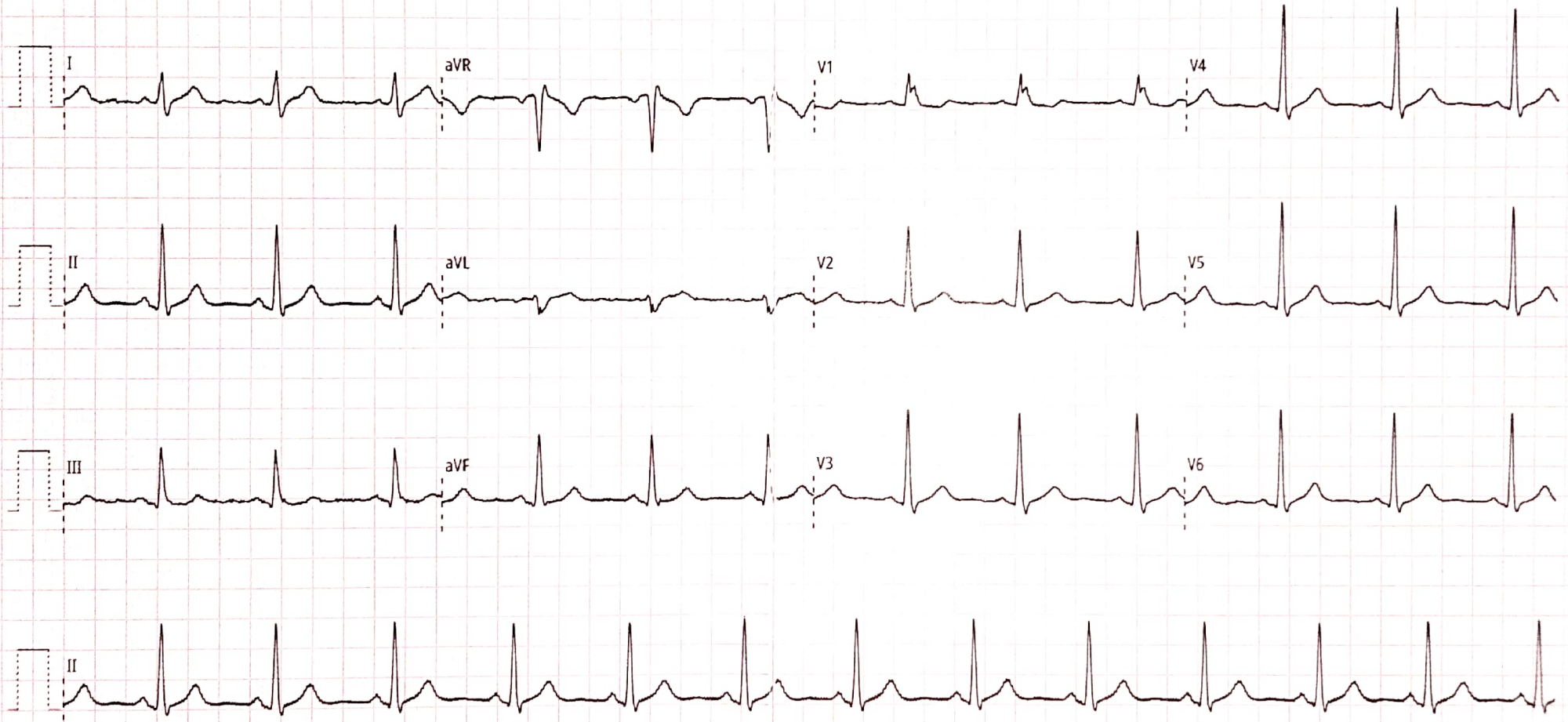

MEDICAL FITNESS CERTIFICATE

(To be signed by a registered medical practitioner holding a Medical degree)

This is to certify that Mr./Ms*. CHHOTU PASWAN son/daughter of
Shri _____ of aged 38 years. Based on the examination, I certify
that he/she is in good mental and physical health and is free from any physical
defects such a deafness, colour blindness, and any chronic or contagious diseases.

Signature of the Candidate: _____ .

Place:

Date:

Dr. MD. Ali Muzaffar
M.D. Path.
Reg. No.-34765
Dr.MD.Ali.Muzaffar

MD.Path.
Name & Signature of the Medical Officer



