





Name : Mr. Vasanth B Age/Gender : 33 Y 3 M 20 D / Male Consultant : DR. Gopaldaswamy G Lab No : 200058195 Sample Requested At : 31/03/2023 08:32:17 Sample Collected At : 31/03/2023 09:21:24 Sample Received At : 31/03/2023 11:35:09 Reported At : 31/03/2023 14:24:30 Authorized At : 31/03/2023 14:50:34	UHID : 910031375 
	Encounter No : OP912303314056 

HEMATOLOGY

Parameter	Result	Units	Biological Reference Range	Methodology
Blood Group & Rh	O Positive			
Complete Blood Count (CBC)				
Haemoglobin	15.4	g%	13 - 17	COLORIMETRY
Haematocrit (PCV)	47.7	%	40 - 50	COLORIMETRY
Total WBC Count	5900	cells/cum m	4000 - 10000	FLOWCYTOMETRY
Platelet Count	314	thous/cum m	150 - 410	IMPEDANCE METHOD
ESR	23	mm/hr	0 - 15	Photometrical capillary
Total RBC Count	5.87	mill/cumm	4.5 - 5.5	IMPEDANCE METHOD
MCV	81.2	fl	83 - 101	Calculated Parameter
MCH	26.2	pg	27 - 32	Calculated Parameter
MCHC	32.3	%	31.5 - 34.5	Calculated Parameter
Differential Count				
Polymorphs	43	%	40 - 80	FLOWCYTOMETRY
Lymphocytes	47	%	20 - 40	FLOWCYTOMETRY
Eosinophils	04	%	01-6	FLOWCYTOMETRY
Monocytes	06	%	02-10	FLOWCYTOMETRY
Basophilis	00	%	0 - 2	FLOWCYTOMETRY

A Unit of PRASHANTH FERTILITY RESEARCH CENTRE PVT. LTD.

Date : 01-04-2023 10:20 No. 36 & 36A, Velachery Main Road, Velachery, Chennai - 600 042. ☎ +91 93 8099 8099

☎ +91 44 4680 5544 | 2243 9494 ✉ info@prashanthhospitals.org 🌐 www.prashanthhospitals.org



Name : Mr. Vasanth B
Age/Gender : 33 Y 3 M 20 D / Male
Consultant : DR. Gopaldaswamy G
Lab No : 200058195
Sample Requested At : 31/03/2023 08:32:17
Sample Collected At : 31/03/2023 09:21:24
Sample Received At : 31/03/2023 11:35:09
Reported At : 31/03/2023 14:24:30
Authorized At : 31/03/2023 14:50:34

UHID : 910031375



Encounter No : OP912303314056



HEMATOLOGY

Parameter	Result	Units	Biological Reference Range	Methodology
-----------	--------	-------	----------------------------	-------------

*** End Of Report ***

Dineshi

Seen By Doctor

Authorized By

Verified By
VIGNESH K

DR DINESHI S
Clinical Pathologist



Name : Mr. Vasanth B
Age/Gender : 33 Y 3 M 20 D / Male
Consultant : DR. Gopaldaswamy G
Lab No : 100075480
Sample Requested At : 31/03/2023 08:32:17
Sample Collected At : 31/03/2023 11:54:21
Sample Received At : 31/03/2023 12:50:52
Reported At : 31/03/2023 15:29:04
Authorized At : 31/03/2023 15:30:31

UHID : 910031375



Encounter No : OP912303314056



BIOCHEMISTRY

Parameter	Result	Units	Biological Reference Range	Methodology
Plasma Glucose (F)	97	mg/dl	74 - 109	UV/Hexokinase
Plasma Glucose (2 Hrs. PP)	124	mg/dl	<140	UV/Hexokinase
Creatinine(serum)	1.3	mg/dl	0.7 - 1.2	Kinetic/Alkaline Picric acid
Uric Acid(serum)	7.1	mg/dl	3.4 - 7.0	Enzymatic Colorometric / Uricase
Lipid Profile				
Total Cholestrol	312	mg/dl	Desirable level : < 200 Borderline high : 200 - 239 High : > 240	Enzymatic Colorometric assay/CHOD-POD
Triglycerides	178	mgs/dl	< 150	Enzymatic Colorometric assay(GPO)
HDL Cholesterol (Direct)	44	mg/dl	35 - 55	Homogeneous enzymatic colometric assay
LDL (Direct)	238	mg/dl	Adult levels Optimal: < 100 Above optimal :100 - 129 Borderline high : 130 - 159 High:160 - 189 Very high :>=190	Homogeneous enzymatic colometric assay
VLDL	30	mgs/dl	< 35	
Total HDL Ratio	7.1		3.5 - 5.5	CALCULATED
Liver Function Tests (LFT)				
Bilirubin Total	0.5	mg/dl	Newborns : 24hours : >= 8.0 48 hours : <13.0	Colorimetric assay /Diazo

A Unit of PRASHANTH FERTILITY RESEARCH CENTRE PVT. LTD.

Date : 01-04-2023 10:31 No. 36 & 36A, Velachery Main Road, Velachery, Chennai - 600 042. ☎ +91 93 8099 8099

☎ +91 44 4680 5544 | 2243 9494 ✉ info@prashanthhospitals.org 🌐 www.prashanthhospitals.org



PRASHANTH HOSPITALS

Name : Mr. Vasanth B
Age/Gender : 33 Y 3 M 20 D / Male
Consultant : DR. Gopalaswamy G
Lab No : 7000036344
Sample Requested At : 31/03/2023 08:32:17
Sample Collected At : 31/03/2023 09:21:24
Sample Received At : 31/03/2023 11:35:09
Reported At : 31/03/2023 13:11:09
Authorized At : 31/03/2023 13:20:10

UHID : 910031375



Encounter No : OP912303314056



IMMUNOLOGY

Parameter	Results	Units	Biological Reference Range	Methodology
FreeT3	2.40	pg/ml	1.8 - 4.2	ECLIA Method
FreeT4	1.23	ng/dl	0.8 - 2.2	ECLIA Method
TSH	2.46	uIU/ml	0.4 - 7.0	ECLIA Method

*** End Of Report ***

Verified By
Rajan S

Seen By Doctor


Dr B SHANTHI.MD
BIOCHEMISTRY CONSULTANT

A Unit of PRASHANTH FERTILITY RESEARCH CENTRE PVT. LTD.

No. 36 & 36A, Velachery Main Road, Velachery, Chennai - 600 042. ☎ +91 93 8099 8099

Page 1 of 1

Date : 01-04-2023 10:21

☎ +91 44 4680 5544 / 2243 9494 ✉ info@prashanthhospitals.org 🌐 www.prashanthhospitals.org



Name : Mr. Vasanth B
Age/Gender : 33 Y 3 M 20 D / Male
Consultant : DR. Gopaldaswamy G
Lab No : 300022207
Sample Requested At : 31/03/2023 08:32:17
Sample Collected At : 31/03/2023 11:54:21
Sample Received At : 31/03/2023 12:50:52
Reported At : 31/03/2023 13:26:12
Authorized At : 31/03/2023 13:27:20

UHID : 910031375



Encounter No : OP912303314056



CLINICAL PATHOLOGY



Parameter	Result	Units	Biological Reference Range	Methodology
Urine Glucose (F)	Nil			
Urine Glucose (PP)	Nil			
Urine Routine				
colour	Straw yellow			
pH	6.0			
Sp.Gravity	1.025			
Protein	Nil			
Glucose	Nil			
Leucocytes	Nil			
Nitrite	Nil			
Blood	Nil			
Ketone	Absent			
Bilirubin	Nil			
Urobilinogen	Normal			
Pus Cells	2 - 4 / hpf			
Epithelial cells	1 - 2 / hpf			
RBCs	Nil			
Casts	Nil			
Crystals	Nil			

A Unit of PRASHANTH FERTILITY RESEARCH CENTRE PVT. LTD.

Date : 01-04-2023 10:10 AM No. 36 & 36A, Velachery Main Road, Velachery, Chennai - 600 042. ☎ +91 93 8099 8099

☎ +91 44 4680 5544 / 2243 9494 ✉ info@prashanthhospitals.org 🌐 www.prashanthhospitals.org



Name : Mr. Vasanth B Age/Gender : 33 Y 3 M 20 D / Male Consultant : DR. Gopaldaswamy G Lab No : 300022207 Sample Requested At : 31/03/2023 08:32:17 Sample Collected At : 31/03/2023 11:54:21 Sample Received At : 31/03/2023 12:50:52 Reported At : 31/03/2023 13:26:12 Authorized At : 31/03/2023 13:27:20	UHID : 910031375  Encounter No : OP912303314056 
---	---

CLINICAL PATHOLOGY

Parameter	Result	Units	Biological Reference Range	Methodology
-----------	--------	-------	----------------------------	-------------

*** End Of Report ***

Dineshi

Seen By Doctor

Authorized By

Verified By
MAHALAKSHMI DHURAI

DR DINESHI S
Clinical Pathologist

Male

Technician:
 Ordering Ph:
 Referring Ph:
 Attending Ph:

QRS : 82 ms
 QT / QTcBaz : 366 / 380 ms
 PR : 160 ms
 P : 110 ms
 RR / PP : 916 / 923 ms
 P / QRS / T : 46 / 38 / 32 degrees

Normal sinus rhythm with sinus arrhythmia
 Nonspecific T wave abnormality
 Abnormal ECG

Handwritten signature





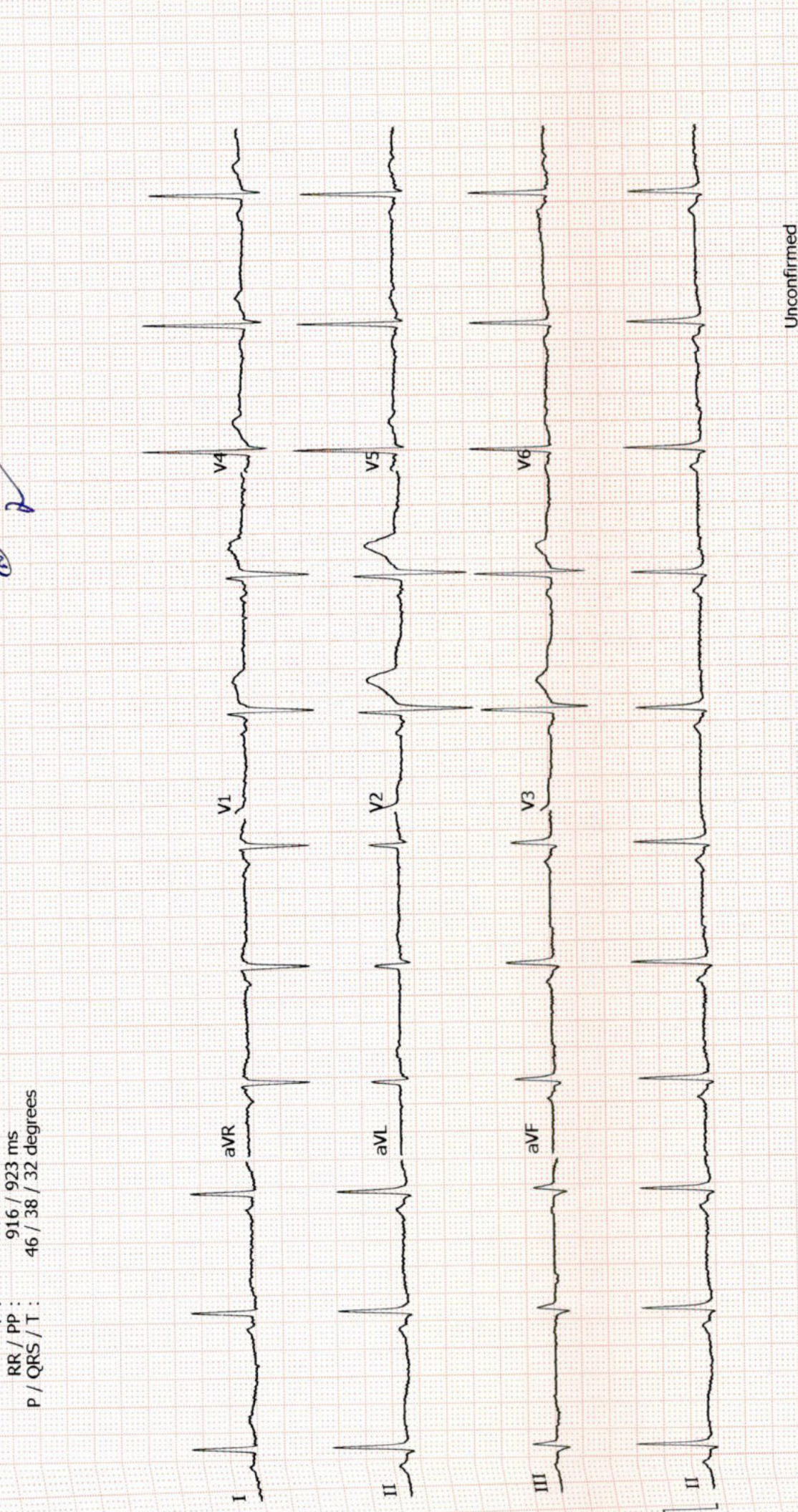

PRASHANTH HOSPITALS

Patient Name	Mr. Vasanth B	Age / Sex	33 Y/ M
Patient ID	910031375	Visit No.	1
Ref. By	Dr.Gopalaswamy.G	Visit Date	31.03.2023

USG Complete Abdomen

Real time B-mode Ultrasonography of Abdomen done

UPPER ABDOMEN:

Liver appears normal in size (14.5 cm) and shows grade I increased parenchymal echoes.
No abscess or mass lesion in the liver. Intrahepatic biliary radicals not dilated.
Portal and Hepatic veins appear normal.
Gall bladder: Fundus, body and neck imaged. Walls and lumen appeared normal. No calculi seen.
Common duct appeared normal. No calculi seen.
Pancreas: Head, body and tail appeared normal. Duct is not dilated.
Spleen appeared normal in size (10.0 cm) and shows homogenous echoes.

KUB

RT. Kidney measures 10.2 x 4.3 cm. Cortex appears normal
Cortico medullary differentiation is maintained.
Pelvicalyceal system is not dilated. No calculus is seen. Right ureter is not dilated.
LT. Kidney measures 10.2 x 4.3 cm. Cortex appears normal
Cortico medullary differentiation is maintained.
Pelvicalyceal system is not dilated. No calculus is seen. Left ureter is not dilated.
Bladder is normal in contour. No intra luminal echoes are seen.
No calculus or diverticulum is seen.
Prostate: Appears normal in size 2.2 x 2.8 x 2.3 cm Vol =7.8 gms and shows homogenous echogenicity.
No intravesical extension.
Retroperitoneum: Aorta and IVC appears normal. No obvious para aortic lymphadenopathy.
No free fluid in peritoneal cavity.
Both iliac fossas appear normal. Appendix is suboptimal. No focal lesion.
Both inguinal regions: Appear normal. No hernia/No lymphadenopathy.

Impression:

- Fatty Liver - Grade I
- Rest of the visualized organs appears normal

Dr. Kathiresan
Consultant Sonologist

Note: This investigation has its own limitation. Hence sonographic findings should be correlated with clinical features and with further investigations. Not for medico legal purpose.

A Unit of PRASHANTH FERTILITY RESEARCH CENTRE PVT. LTD.

No. 36 & 36A, Velachery Main Road, Velachery, Chennai - 600 042. ☎ +91 93 8099 8099
☎ +91 44 4680 5544 | 2243 9494 ✉ info@prashanthhospitals.org 🌐 www.prashanthhospitals.org

Patient name	Mr. VASANTH.B	Age/Sex	33 Years / Male
Patient ID	910031375	Visit No	2
Referred by	Dr. Gopalaswamy. G	Visit Date	31/03/2023





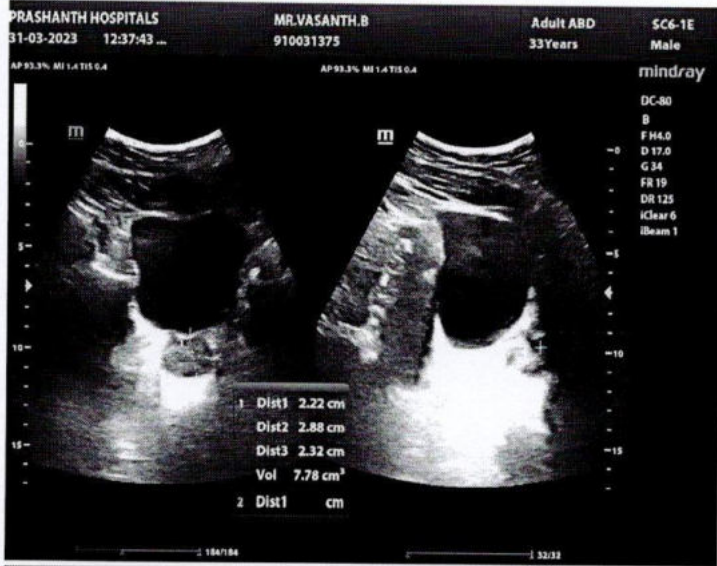

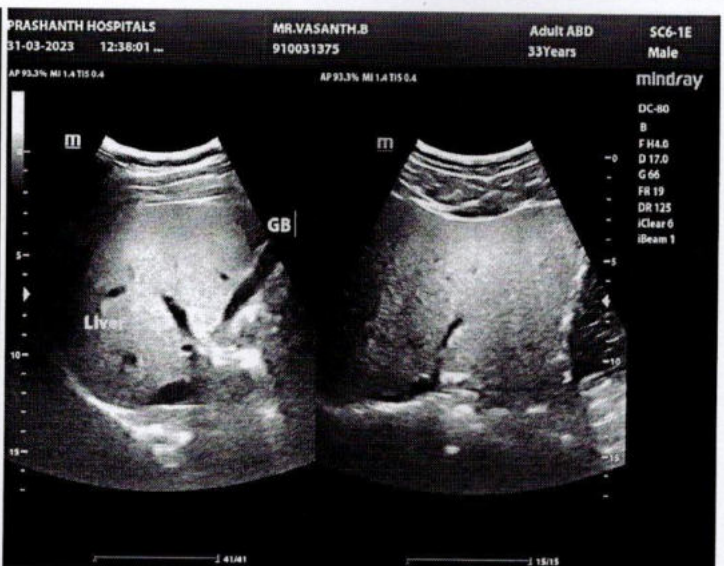

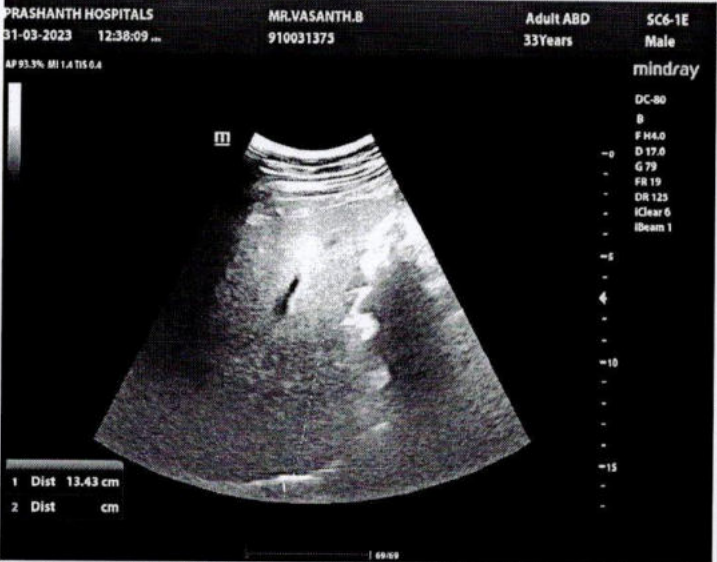

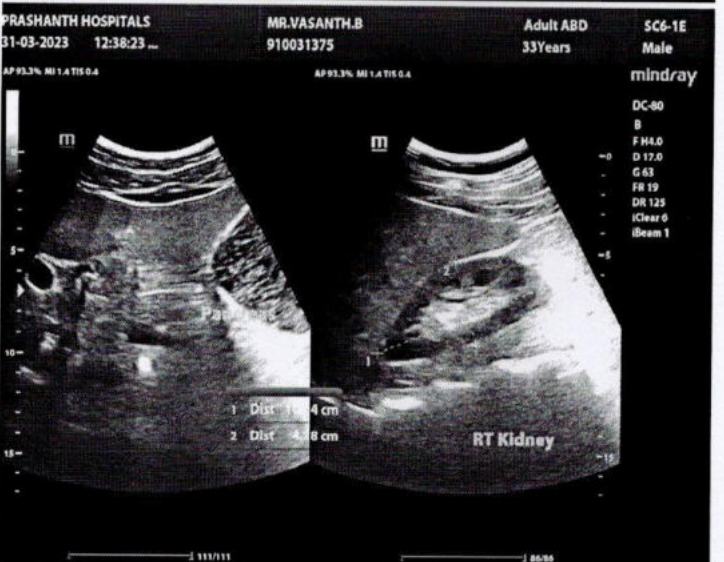

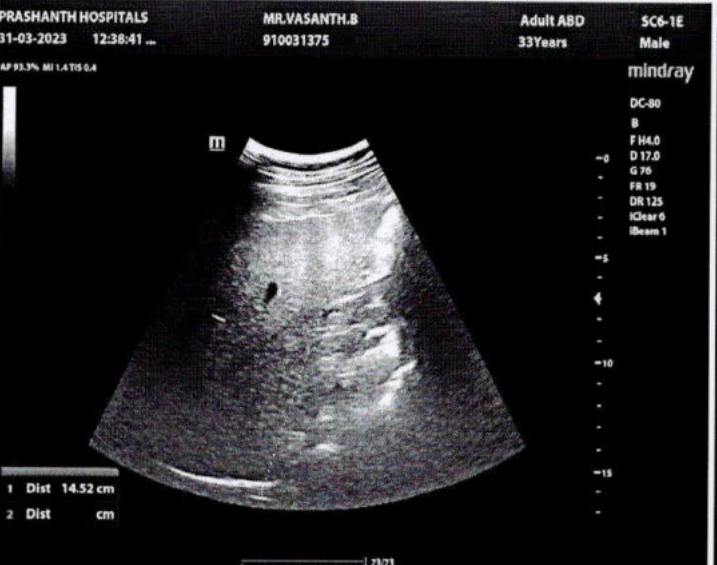

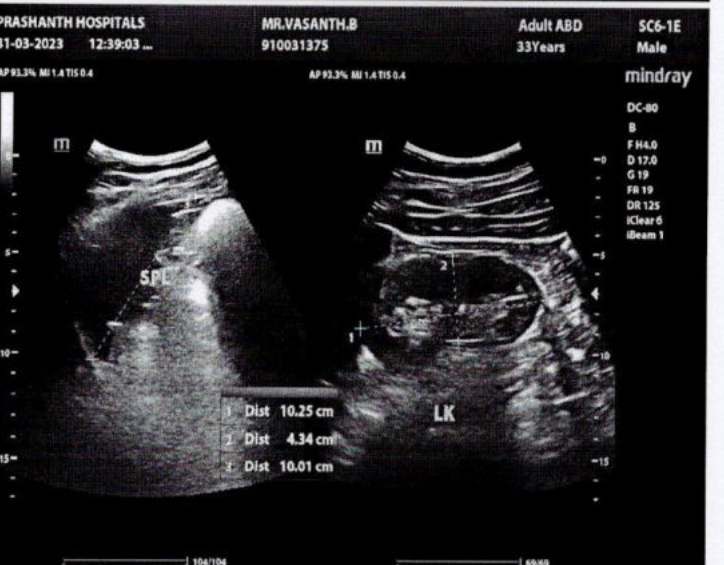

Name	VASANTH B 33YRS/FEMALE	UHID	910031375
Study Date & Time	31-Mar-2023 11:26:14	Report Date & Time	01-Apr-2023 10:48:15
Ref dr.	DR. G . GOPALASWAMY		

CHEST X-RAY

Trachea and both main bronchi are normal

Cardiac silhouette and cardiothoracic ratio are normal

Bilateral lung fields are clear. No focal lesion seen.

The cardiophrenic and costophrenic angles are free.

Both hemi diaphragms appear normal.

Bony thorax appears normal.

IMPRESSION:

No significant abnormality detected.

**Dr.NARMADHA, DMRD
CONSULTANT RADIOLOGIST
TNMC:REG NO:93293**



EYE CHECK-UP REPORT

NAME : Ms. Vasanth. B

DATE : 31/3/23

AGE / SEX : 33 / M

UHD NUM : 910031375

Chief complaints : Regular eye check up

Past history : —

Systemic Diseases : —

DISTANCE VISION :

WITH OUT GLASS : 6/6, N6 6/6, N6

WITH GLASS : — —

COLOR VISION : NORMAL / ABNORMAL

GLASS PRESCRIPTION :

EYE	SPH	CYL	AXIS	V/A	SPH	CYL	AXIS	V/A
DISTANCE	± Plano			6/6	± Plano			6/6
ADD	—			N6	—			N6

ANTERIOR SEGMENT : BF WNL

CORNEA & LENS :

REMARK : CONTINUE WITH SAME GLASSE

ROUTINE CHECK UP AFTER 6/12 MONTH

FUNDUSCOPY ONCE A YEAR

OPTOMETRIST



PRASHANTH HOSPITALS

NAME : MR.VASANTH B
OP NO : 912303314056
AGE/SEX : 33 Y/Male
CONSULTANT : .

UHID : 910031375
LAB ID : 9121175575
Request Date : 31/03/2023 08:32:17
Report Date : 31/03/2023

DEPARTMENT OF CARDIOLOGY

INVESTIGATION : 2D ECHO/TMT

LV MEASUREMENTS

AO	29 mm	IVS	09/10 mm
LA	35 mm	LVPW	08/09 mm
LVID (ED)	48 mm	EF	69 %
LVID (ES)	31 mm	FS	39 %

MORPHOLOGICAL DATA

MITRAL VALVE :

AML : NORMAL
PML : NORMAL
CHORDAE : NORMAL
AORTIC VALVE : NORMAL
TRICUSPID VALVE : NORMAL
PULMONARY VALVE : NORMAL
ATRIA : NORMAL
RIGHT VENTRICLE : NORMAL FUNCTION (TAPSE : 2.1 cm)
THROMBOSIS : NIL
INTER ATRIAL SEPTUM : INTACT
INTER VENTRICULAR SEPTUM : INTACT
AORTA : NORMAL
PULMONARY ARTERY : NORMAL
PERICARDIUM:- : NORMAL

DOPPLER DATA :

MITRAL VALVE : NORMAL E/A RATIO AT MITRAL INFLOW
: TRIVIAL MR, E : 88 cm/s, A : 61 cm/s
E /E' : 10.1 cm/s, S' : 8.1 cm/s
AORTIC VALVE : NO AR , NO AS, VEL: 119 cm/s
PULMONARY VALVE : NO PR, NO PS, VEL : 86 cm/s
TRICUSPID VALVE : TRIVIAL TR / NO PAH / TRPG : 18 mmHg

A Unit of PRASHANTH FERTILITY RESEARCH CENTRE PVT. LTD.

No. 36 & 36A, Velachery Main Road, Velachery, Chennai - 600 042. ☎ +91 93 8099 8099

☎ +91 44 4680 5544 | 2243 9494 ✉ info@prashanthhospitals.org 🌐 www.prashanthhospitals.org



PRASHANTH HOSPITALS

IMPRESSION:

- * NO REGIONAL WALL MOTION ABNORMALITY
- * NORMAL LV DIMENSIONS WITH NORMAL LV SYSTOLIC AND DIASTOLIC FUNCTION (LVEF : 69 %)
- * NORMAL RIGHT VENTRICLE FUNCTION (TAPSE: 2.1 cm)
- * NO PERICARDIAL EFFUSION
- * NO EVIDENCE OF CLOT OR VEGETATION

DONE BY :KALPANA .M
Sr ECHO TECHNOLOGIST

DR.K.DHAMODARAN.,MD.,DM.,FNB.,FESC.,FSCAI
Sr. CONSULTANT INTERVENTIONAL CARDIOLOGIST

DR.M.KATHIRESAN.,MD.,DM.,FNB,FESC.,FSCAI
Sr. CONSULTANT INTERVENTIONAL CARDIOLOGIST

DR.SIVAKUMAR.,MD.,DNB.,FNB
Sr. CONSULTANT INTERVENTIONAL CARDIOLOGIST

DR.D.SHANMUGA SUNDARAM,MD.,DNB (Cardio)
Sr. CONSULTANT INTERVENTIONAL CARDIOLOGIST
(DK HEART CARE TEAM)

A Unit of PRASHANTH FERTILITY RESEARCH CENTRE PVT. LTD.

No. 36 & 36A, Velachery Main Road, Velachery, Chennai - 600 042. ☎ +91 93 8099 8099
☎ +91 44 4680 5544 | 2243 9494 ✉ info@prashanthhospitals.org 🌐 www.prashanthhospitals.org