## Chandan Diagnostic Centre, Heera Nagar, Haldwani 1

Age / Gender: 30/Female

Date and Time: 27th Aug 22 9:49 AM

Patient ID: CHL20146142223

Patient Name: SWETA KUMARI ECG



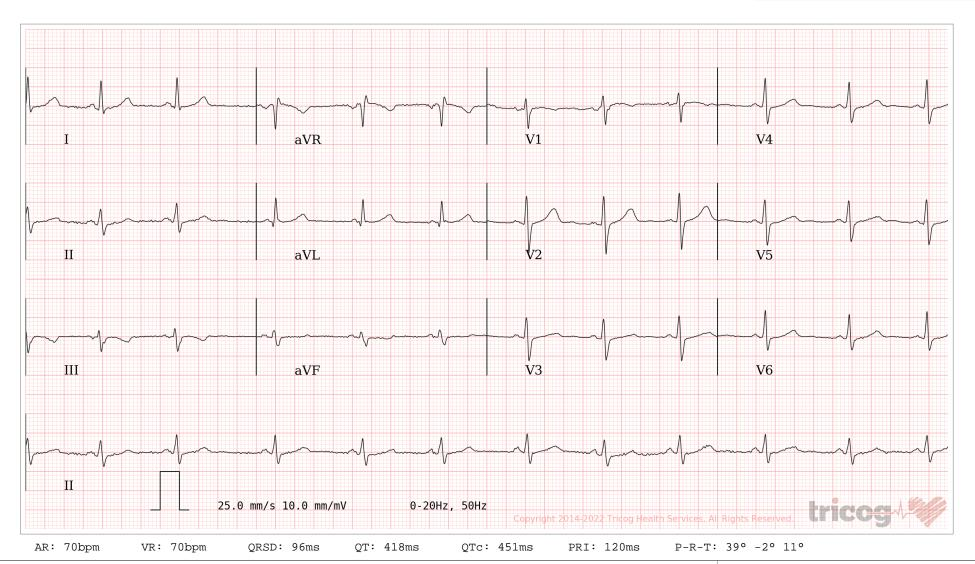

ECG Within Normal Limits: Sinus Rhythm, Normal Axis. Please correlate clinically.

Dr. Charit MD, DM: Cardiology

63382

AUTHORIZED BY

REPORTED BY

Dr. Avinash K

), DM: Card

76720

Disclaimer: Analysis in this report is based on ECG alone and should only be used as an adjunct to clinical history, symptoms and results of other invasive and non-invasive tests and must be interpreted by a qualified physician.