RT
PA



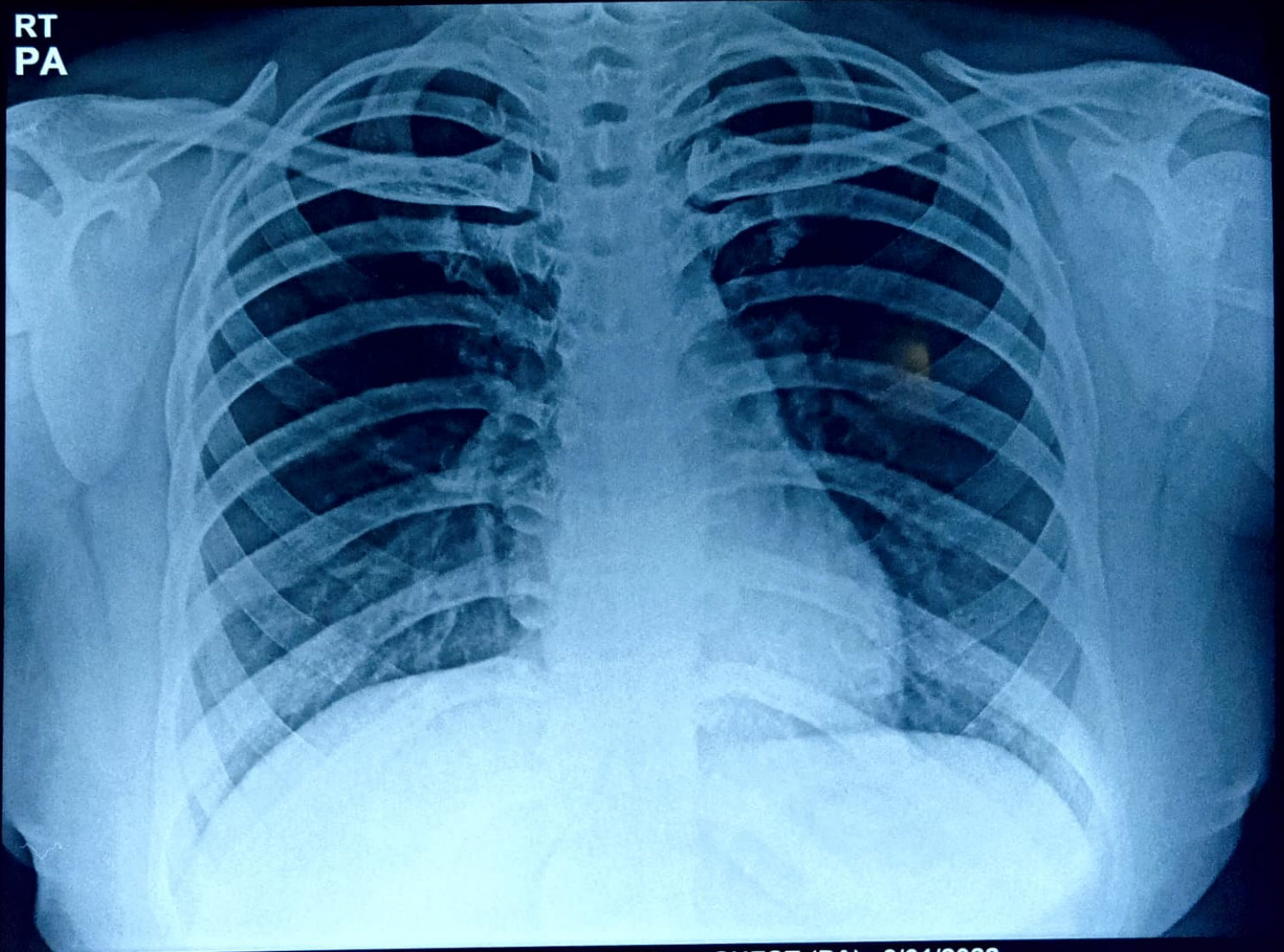

ANIMA SATPATHY 35Y 10739 CHEST-(PA) 3/31/2022
TRUSCAN DIAGNOSTIC CENTRE,AIIMS ROAD, BBSR-19