

Age **30** **6** **9**  
years months days

Gender **Male**

Heart Rate **83 bpm**

**Patient Vitals**

BP: NA

Weight: NA

Height: NA

Pulse: NA

Spo2: NA

Resp: NA

Others: \_\_\_\_\_

\_\_\_\_\_

**Measurements**

QSRD: 82 ms

QT: 362 ms

QTc: 425 ms

PR: 134 ms

P-R-T: 57° 3° 24°



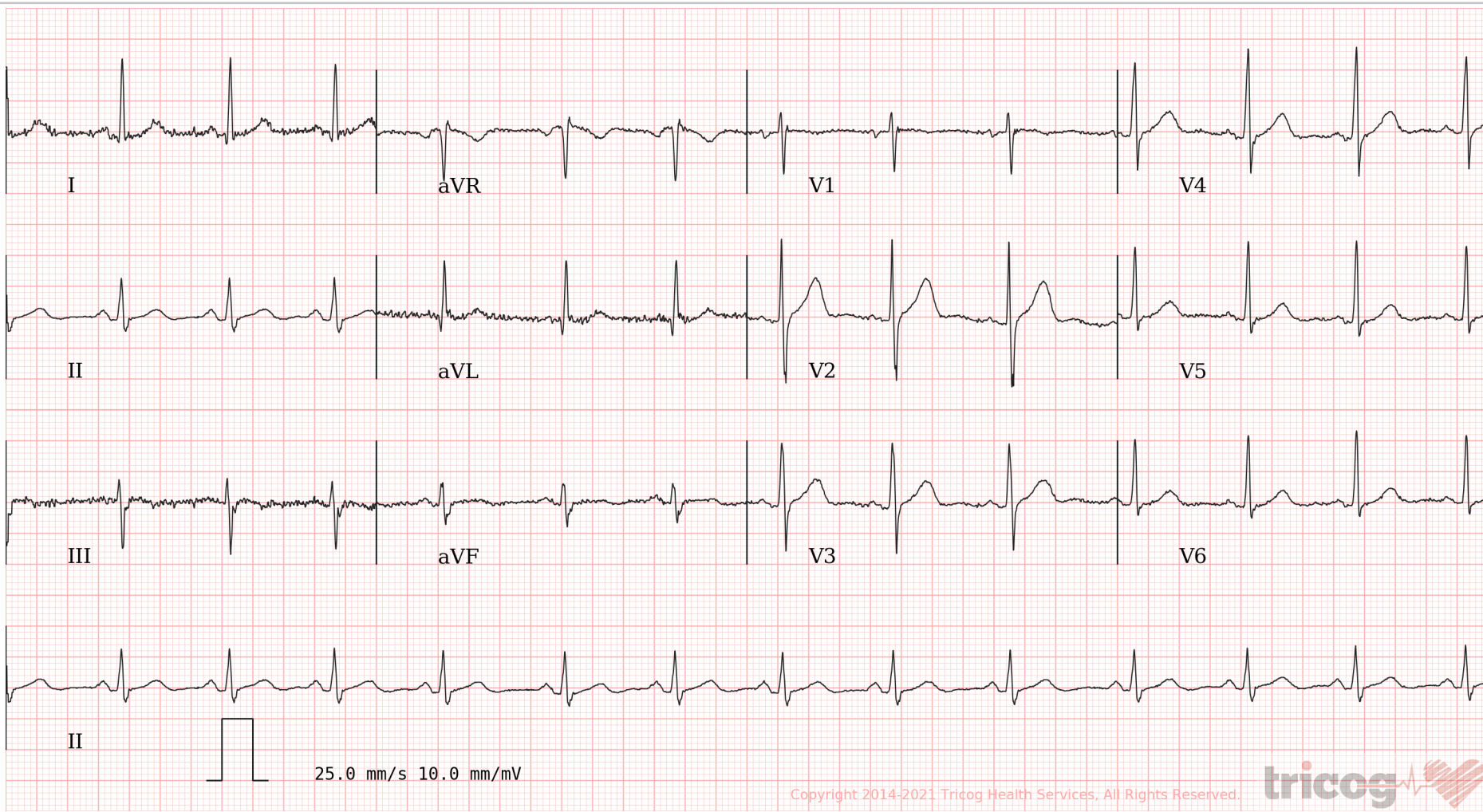

Copyright 2014-2021 Tricog Health Services, All Rights Reserved.



ECG Within Normal Limits: Sinus Rhythm, Normal Axis. Please correlate clinically.

REPORTED BY

*Shishir*

Dr. SHISHIR SHETTY  
MBBS.D-CARD  
2006/01/0250