

Patient Name: FREDDIE HOMI PATEL

Date and Time: 16th May 22 10:34 AM

Patient ID: 2213601142

Age **34** **3** **30**
 years months days

Gender **Male**

Heart Rate **85bpm**

Patient Vitals

BP: 140/90 mmHg

Weight: 85 kg

Height: 178 cm

Pulse: NA

Spo2: NA

Resp: NA

Others: _____

Measurements

QSRD: 82ms

QT: 360ms

QTc: 428ms

PR: 154ms

P-R-T: 63° 70° 48°

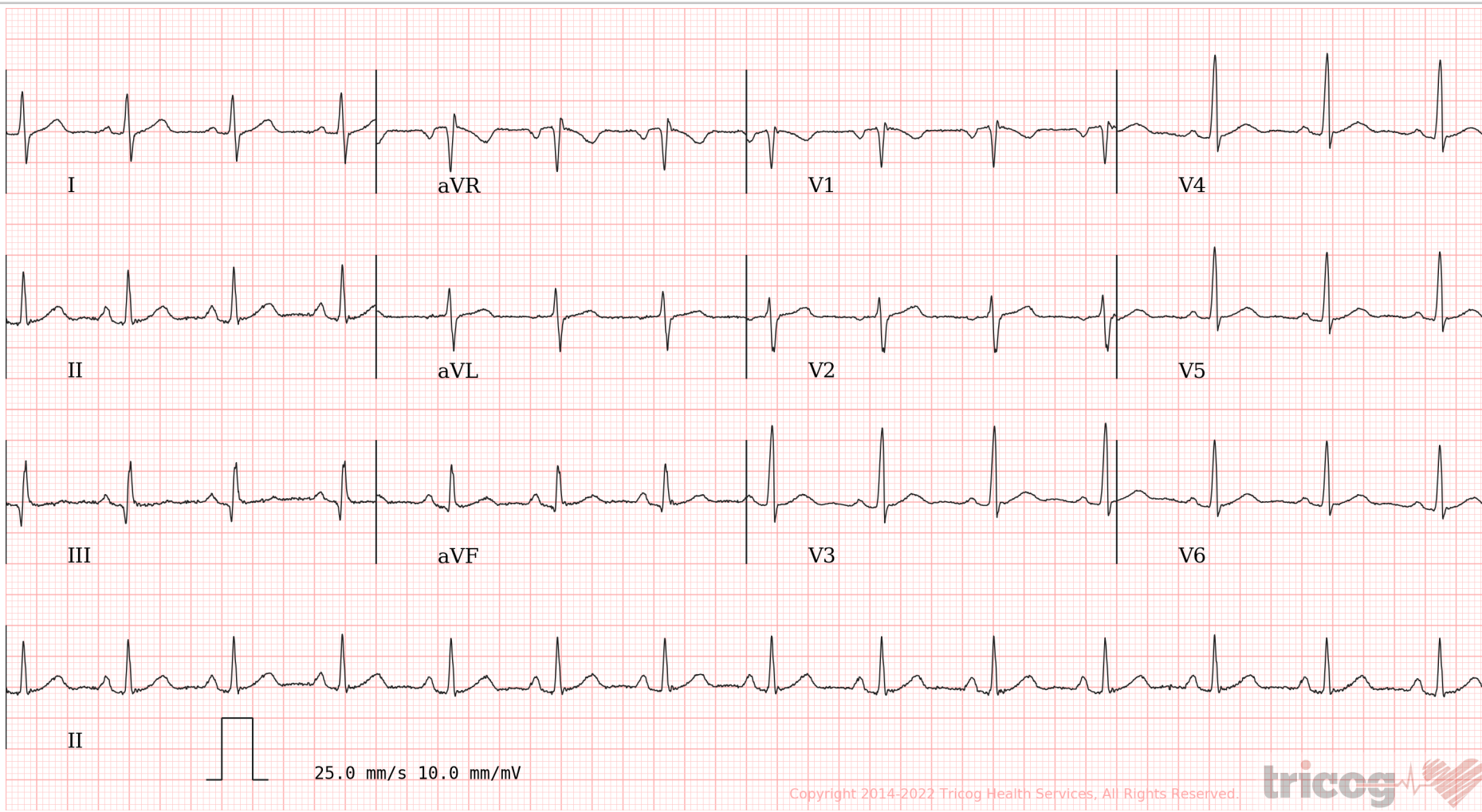

Copyright 2014-2022 Tricog Health Services, All Rights Reserved.

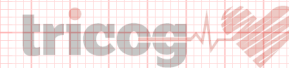

ECG Within Normal Limits: Sinus Rhythm, Normal Axis. Please correlate clinically.

REPORTED BY

Deshmukh

Dr Ashish Deshmukh
 M.B.B.S., MD (Medicine)
 59997