Chandan Diagnostic Centre, Dehradun



Age / Gender:

Date and Time: 2nd Oct 21 10:51 AM

Patient ID: IDUN0272942122

47/Male

Patient Name:

Mr.PREM PAL SINGH-ACP



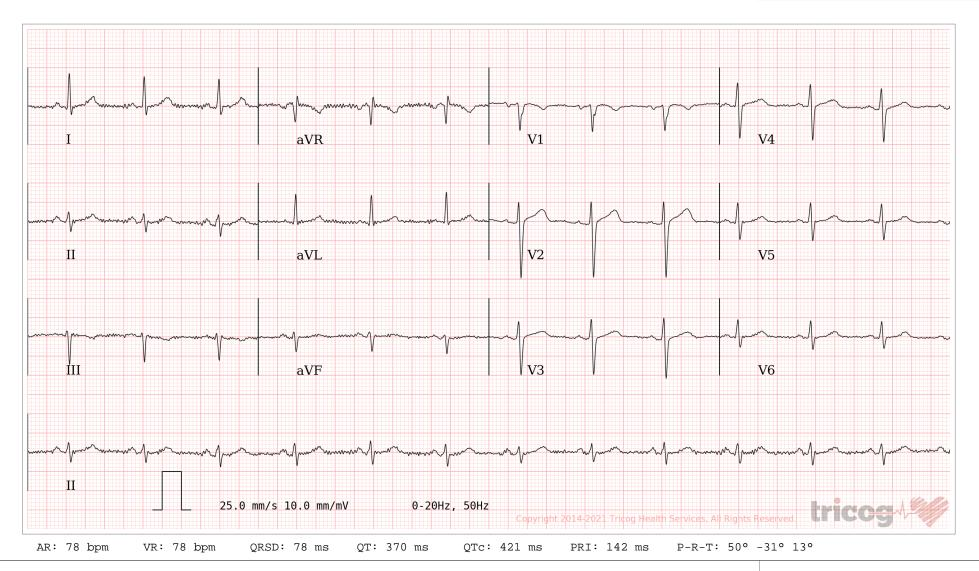

ECG Within Normal Limits: Sinus Rhythm, Normal Axis. Please correlate clinically.

AUTHORIZED BY

amt B

Dr. Charit MD, DM: Cardiology

63382

REPORTED BY

Dr Kavitha A

Disclaimer: Analysis in this report is based on ECG alone and should only be used as an adjunct to clinical history, symptoms and results of other invasive and non-invasive tests and must be interpreted by a qualified physician.