

(Manage By Rai Palmland Hospital Pyt. Ltd.)

Age 28YEARS Sex FEMALE Date Date Designation/dep. BRANCH HEAD ID MARK MOLE OVER LEFT HAND COmpany Name BANK OF BARODA Built History Height 164CM Past History NAD NAD Addiction NO Personal History NAD Occupational History NAD Occupational History NAD		KOMAL RA	NI		Employee Cod	10		V 1007	20
Designation/dep. BRANCH HEAD BRANK OF BARODA Built History Height 164KG HMI 23.8 Family History NAD Addiction NO Personal History NAD Addiction NO Occupational History NAD Addiction NO Present Complain NOT ANY General Examination T/P/R N/83/20 Sp02 % 98% Pallor/icterus/ Cyanosis/ Clubbing / Odema/ Lymphnodes/ Others NAD Systemic Examination CVS NAD ENT Exa. NAD A/S NAD Skin Exa. NAD A/S NAD Genitourinary System NAD Vision Testing Acuity Of Vision Without Glass Right Eye Left Eye Distant Near N/6			ciripioyee Co	Je	SALE PROPERTY OF		1		
Built History	esignation/dep				1,42	ID MARK	MOLEOV		17-10-20
Height 164CM						ID WARK	INIOLEOV	ER LEFT HAN	<u> </u>
Height 164CM	uilt History		·	was a	Variable of the second	po and the latest year		(Be)	
Weight 64KG BMI 23.8 Family History NAD Allergic To NO Personal History NAD Addiction NO Occupational History NAD Present Complain NOT ANY General Examination T/P/R N/83/20 Blood Pressure 120/BOMMHG SpO2 % 98% Pallor/Icterus/ Cyanosis/ Clubbing / Odema/ Lymphnodes/ Others No Systemic Examination CVS NAD ENT Exa. NAD R/S NAD Skin Exa. NAD AJS NAD Musculoskletal System NAD CNS NAD Genitourinary System NAD Vision Testing Acuity Of Vision Without Glass Right Eye Left Eye Right Eye Left Eye Distant Near Distant Near N/6 N/6 N/6 N/6 N/6 OLOR BLINDNESS-NO aboratory Investigation lood Group B POSITIVE HAEMOGRAM WITHIN IN NORMAL LIMI Other Investigation ertigo Test NO PAST HISTORY ADDITIONAL AND Autice/ Remarks NOT ANY NOT ANY NOT ANY Personal History NAD Personal History NAD ADD Personal History NAD NAD Rabiotry NAD NAD WITHIN IN NORMAL LIMI Other Investigation ertigo Test NO PAST HISTORY AUDIOMETRY NAD Revise/ Remarks NOT ANY Revise/ Remarks NOT ANY	eight	164CM		The second second		Caller Same		A. The	
Allergic TO NO Personal History NAD Addiction NO Occupational History NAD Present Complain NOT ANY General Examination T/P/R N/83/20 Blood Pressure 120/80MMHG SpO2 % 98% Pallor/Icterus/ Cyanosis/ Clubbing / Odema/ Lymphnodes/ Others No Systemic Examination CVS NAD ENT Exa. NAD R/S NAD Skin Exa. NAD A/S NAD Musculoskletal System NAD CNS NAD Genitourinary System NAD //sion Testing Acuity Of Vision Without Glass Right Eye Left Eye Right Eye Left Eye Distant Near Distant Near N/6 N/6 N/6 N/6 N/6 OLOR BLINDNESS-NO aboratory Investigation lood Group B POSITIVE HAEMOGRAM WITHIN IN NORMAL LIMI ther Investigation ertigo Test NO PAST HISTORY AUDIOMETRY NAD CG NAD X-Ray Chest NAD AND CALLER COMPARTS NAD AUDIOMETRY NAD AUDIOME			вмі	23.8					
Addiction NO Occupational History NAD Present Complain NOT ANY General Examination T/P/R N/83/20 Blood Pressure 120/80MMHG SpO2 % 98% Pallor/Icterus/ Cyanosis/ Clubbing / Odema/ Lymphnodes/ Others No Systemic Examination CVS NAD ENT Exa. NAD R/S NAD Skin Exa. NAD AJS NAD Musculoskletal System NAD CNS NAD Genitourinary System NAD Vision Testing Acuity Of Vision Without Glass Right Eye Left Eye Distant Near Distant Near N/6 N/6 N/6 N/6 N/6 OLOR BLINDNESS-NO aboratory Investigation lood Group B POSITIVE HAEMOGRAM WITHIN IN NORMAL LIMI Other Investigation ertigo Test NO PAST HISTORY AUDIOMETRY NAD CG NAD X-Ray Chest NAD Advice/ Remarks NOT ANY			12	25.0					
Present Complain NOT ANY General Examination T/P/R N/83/20 Blood Pressure 120/80MMHG Sp02 % 98% Pallor/Icterus/ Cyanosis/ Clubbing / Odema/ Lymphnodes/ Others No Systemic Examination CVS NAD ENT Exa. NAD A/S NAD Skin Exa. NAD A/S NAD Musculoskletal System NAD CNS NAD Genitourinary System NAD Vision Testing Acuity Of Vision Without Glass Right Eye Left Eye Distant Near Distant Near N/6 N/6 N/6 N/6 N/6 OLOR BLINDNESS-NO BOOLOR BLINDNESS-NO BOOLOR BLINDNESS-NO AUDIOMETRY NAD WITHIN IN NORMAL LIMI Other Investigation ertigo Test NO PAST HISTORY AUDIOMETRY NAD CG NAD X-Ray Chest NAD Wick/ Remarks NOT ANY									
T/P/R N/83/20 Blood Pressure 120/80MMHG SpO2 % 98% Pallor/Icterus/ Cyanosis/ Clubbing / Odema/ Lymphnodes/ Others No Systemic Examination CVS NAD ENT Exa. NAD R/S NAD Skin Exa. NAD AA/S NAD Musculoskletal System NAD CNS NAD Genitourinary System NAD Vision Testing Acuity Of Vision Without Glass Right Eye Left Eye Right Eye Left Eye Distant Near Distant Near N/6 N/6 N/6 N/6 N/6 OLOR BLINDNESS-NO aboratory Investigation lood Group B POSITIVE HAEMOGRAM WITHIN IN NORMAL LIMI Other Investigation ertigo Test NO PAST HISTORY AUDIOMETRY NAD CG NAD X-Ray Chest NAD divise/ Remarks NOT ANY			NOT ANY		Occupational	History	INAD		
T/P/R N/83/20 Blood Pressure 120/80MMHG SpO2 % 98% Pallor/Icterus/ Cyanosis/ Clubbing / Odema/ Lymphnodes/ Others No Systemic Examination CVS NAD ENT Exa. NAD R/S NAD Skin Exa. NAD AA/S NAD Musculoskletal System NAD CNS NAD Genitourinary System NAD Vision Testing Acuity Of Vision Without Glass Right Eye Left Eye Right Eye Left Eye Distant Near Distant Near N/6 N/6 N/6 N/6 N/6 OLOR BLINDNESS-NO aboratory Investigation lood Group B POSITIVE HAEMOGRAM WITHIN IN NORMAL LIMI Wither Investigation ertigo Test NO PAST HISTORY AUDIOMETRY NAD CG NAD X-Ray Chest NAD Advice/ Remarks NOT ANY	1200			12 +100 m					
SPOZ % 98% Pallor/Icterus/ Cyanosis/ Clubbing / Odema/ Lymphnodes/ Others No Systemic Examination CVS NAD ENT Exa. NAD R/S NAD Skin Exa. NAD A/S NAD Musculoskletal System NAD CNS NAD Genitourinary System NAD Vision Testing Acuity Of Vision Without Glass Right Eye Left Eye Distant Near Distant Near N/6 N/6 N/6 N/6 N/6 OLOR BLINDNESS-NO BOOLOR BLINDNESS-NO BOOLOR BLINDNESS-NO BOOLOR BLINDNESS-NO AUDIOMETRY NAD WITHIN IN NORMAL LIMI COLOR NAD X-Ray Chest NAD AUDIOMETRY NAD			A STATE OF THE STA	11.78 11.00 12 1	C. Haller Was & Jak				11 24
Pallor/Icterus/ Cyanosis/ Clubbing / Odema/ Lymphnodes/ Others No Systemic Examination CVS NAD ENT Exa. NAD R/S NAD Skin Exa. NAD A/S NAD Musculoskletal System NAD CNS NAD Genitourinary System NAD Vision Testing Acuity Of Vision Without Glass Right Eye Left Eye Right Eye Left Eye Distant Near Distant Near N/6 N/6 N/6 N/6 N/6 OLOR BLINDNESS-NO aboratory Investigation lood Group B POSITIVE HAEMOGRAM WITHIN IN NORMAL LIMI Other Investigation Left Eye HAEMOGRAM WITHIN IN NORMAL LIMI Other Investigation Local NAD X-Ray Chest NAD Avice/ Remarks NOT ANY NOT ANY NOT ANY NOT ANY NOT ANY NAD Avice/ Remarks NOT ANY NAD Avice/ Remarks NAD NAD NAD AND AVICE Remarks NAD NAD NAD AND NAD NAD Avice/ Remarks NOT ANY NAD Avice/ Remarks NAD						Blood Pres	sure	120/80MN	ИHG
Systemic Examination CVS NAD ENT Exa. NAD R/S NAD Skin Exa. NAD A/S NAD Musculoskletal System NAD CNS NAD Genitourinary System NAD Vision Testing Acuity Of Vision Without Glass Right Eye Left Eye Distant Near Distant Near N/6 N/6 N/6 N/6 N/6 OLOR BLINDNESS-NO aboratory Investigation lood Group B POSITIVE HAEMOGRAM WITHIN IN NORMAL LIMI Other Investigation ertigo Test NO PAST HISTORY AUDIOMETRY NAD Avice/ Remarks NOT ANY Audice/ Remarks NOT ANY Skin Exa. NAD Acuity Of Vision Acuity Of Vision With Glass Right Eye Left Eye Distant Near Distant Distant Near Distant Near Distant Near Distant Near Distant NAD WITHIN IN NORMAL LIMI Audion Company NAD COMPANY AUDIOMETRY NAD Company Co				//	1.00		Ar your will be a		
R/S NAD Skin Exa. NAD A/S NAD Musculoskletal System NAD CNS NAD Genitourinary System NAD Vision Testing Acuity Of Vision Without Glass Right Eye Left Eye Distant Near Distant Near N/6 N/6 N/6 N/6 N/6 OLOR BLINDNESS-NO aboratory Investigation Ilood Group B POSITIVE HAEMOGRAM WITHIN IN NORMAL LIMI Other Investigation ertigo Test NO PAST HISTORY AUDIOMETRY NAD CG NAD X-Ray Chest NAD Audive/Remarks NOT ANY Skin Exa. NAD Audioskletal System NAD With Glass Right Eye Left Eye Distant Near Dista		_	bing / Odema	/ Lymphnode	es/ Others	No			
R/S NAD Skin Exa. NAD A/S NAD Musculoskletal System NAD CNS NAD Genitourinary System NAD Vision Testing Acuity Of Vision Without Glass Right Eye Left Eye Distant Near Distant Near N/6 N/6 N/6 N/6 N/6 COLOR BLINDNESS-NO aboratory Investigation lood Group B POSITIVE HAEMOGRAM WITHIN IN NORMAL LIMI Other Investigation ertigo Test NO PAST HISTORY AUDIOMETRY NAD CG NAD X-Ray Chest NAD Avice/ Remarks NOT ANY Skin Exa. NAD Musculoskletal System NAD Acuity Of Vision Vith Glass Right Eye Left Ey Distant Near Distant Near Distant Near Distant Near Distant Near Distant Near Distant NAD AUDIOMETRY NAD CG NAD X-Ray Chest NAD		mination	and the second s	and the standing	The Mail will		Marie Marie de Constitución de la constitución de l	is the same	Carlo and
A/S NAD Musculoskletal System NAD Musculoskletal System NAD Mosculoskletal System NAD Mission Testing Acuity Of Vision Without Glass Right Eye Left Eye Distant Near Distant Near N/6 N/6 N/6 N/6 N/6 OLOR BLINDNESS-NO Aboratory Investigation Bood Group B POSITIVE HAEMOGRAM WITHIN IN NORMAL LIMI Wither Investigation Pertigo Test NO PAST HISTORY AUDIOMETRY NAD AUGUST AND Avice/ Remarks NOT ANY Audion/ Remarks NOT ANY Audion/ Remarks NOT ANY		NAD							3,335
Acuity Of Vision Without Glass Right Eye Distant N/6 N/6 N/6 N/6 N/6 N/6 N/6 N/		NAD			Skin Exa.		NAD	To the last	
Acuity Of Vision Without Glass Right Eye Distant N/6 N/6 N/6 N/6 N/6 N/6 N/6 N/		NAD			Musculoskleta	System	NAD		
Acuity Of Vision Without Glass Right Eye Distant N/6 N/6 N/6 N/6 N/6 OLOR BLINDNESS-NO Aboratory Investigation Ither Investigation Ertigo Test NO PAST HISTORY AUDIOMETRY NAD Audice/ Remarks NOT ANY With Glass Right Eye Left Ey Distant Near NAD NAD X-Ray Chest NAD	S	NAD			Genitourinary	System	NAD		
Acuity Of Vision Without Glass Right Eye Distant Near N/6 N/6 N/6 N/6 N/6 COLOR BLINDNESS-NO Color Group B POSITIVE HAEMOGRAM WITHIN IN NORMAL LIMI Other Investigation Gertigo Test NO PAST HISTORY CG NAD X-Ray Chest NAD Acuity Of Vision With Glass Right Eye Left Ey Distant Near Distant Near Distant Near Distant Near Distant Near Distant Near Normal Limi	ion Testin	g		The state of	2 129 pp - 20 - 2 9 3	9972009/Jpcn203	y 2 196 may 197 gay a sa	267 (26 (m. s. c.	"K. (/) . \$18 . \$1 - 1 . 11
Without Glass Right Eye Left Eye Distant Near Near Distant Near Nea	FJ		pur familiar and age to	and a supple sup			1 1 3 10 110		to death and
Right Eye Distant Near Distant Near N/6 N/6 N/6 N/6 N/6 COLOR BLINDNESS-NO aboratory Investigation lood Group B POSITIVE HAEMOGRAM WITHIN IN NORMAL LIMI Other Investigation ertigo Test NO PAST HISTORY AUDIOMETRY NAD X-Ray Chest NAD Avice/ Remarks	1 /	Without	Glass		Theulty Of Vision	Т	\AJi+	h Class	
Distant Near Distant Near N/6 N/6 N/6 N/6 N/6 COLOR BLINDNESS-NO aboratory Investigation lood Group B POSITIVE HAEMOGRAM WITHIN IN NORMAL LIMI Other Investigation ertigo Test NO PAST HISTORY AUDIOMETRY NAD CG NAD X-Ray Chest NAD TOTANIX	Right			Eve	1	Righ			6 F.
N/6 N/6 N/6 N/6 N/6 COLOR BLINDNESS-NO aboratory Investigation clood Group B POSITIVE HAEMOGRAM WITHIN IN NORMAL LIMI Other Investigation ertigo Test NO PAST HISTORY AUDIOMETRY NAD CG NAD X-Ray Chest NAD TOTANY COLOR BLINDNESS-NO WITHIN IN NORMAL LIMI OTHER STATE OF THE STATE OF T		Near			1				
aboratory Investigation lood Group B POSITIVE HAEMOGRAM WITHIN IN NORMAL LIMI Other Investigation ertigo Test NO PAST HISTORY AUDIOMETRY NAD CG NAD X-Ray Chest NAD TYPE TO NAD CG NAD X-Ray Chest NAD CHANGE REMARKS NAD	Distant	N/6	N/6		1	Distant	IVE	Distant	Near
Description Harmogram Within In Normal Limit		1 14/0							
HAEMOGRAM WITHIN IN NORMAL LIMI Other Investigation ertigo Test NO PAST HISTORY AUDIOMETRY NAD CG NAD X-Ray Chest NAD TT NAD	N/6	,	, 0	, 0		A PORT OF THE PARTY OF THE PART			
Other Investigation ertigo Test NO PAST HISTORY AUDIOMETRY NAD CG NAD X-Ray Chest NAD THIN IN NOTABLE INFO	N/6 LOR BLINDN	IESS-NO	11/0		Species and Assessed		1 1 - 0 1 - 0 1 1 1 1 1 1 1 1 1 1 1 1 1	65 20 2	and the second
CG NAD X-Ray Chest NAD TO NAD X-Ray Chest NAD TO NAD X-Ray Chest NAD	N/6 LOR BLINDN Poratory In	ESS-NO vestigation		A. S	HAFMOGRAM	*2. , *	LAJITLINI IN	I NODA A	Nac.
CG NAD X-Ray Chest NAD FT NAD dvice/ Remarks NAT ANY	N/6 LOR BLINDN poratory In od Group	vestigation B POSITIVE			HAEMOGRAM	Constant Constant	WITHIN IN	NORMAL L	
T NAD NAD NOT ANY	N/6 LOR BLINDN poratory In od Group ner Investig	vestigation B POSITIVE	Single State of the State of th	A			WITHIN IN	NORMAL L	
dvice/ Remarks NOT ANY	N/6 LOR BLINDN Doratory In od Group Der Investig	vestigation B POSITIVE	Single State of the State of th			NAD	WITHIN IN	NORMAL L	
dvice/ Remarks NOT ANY	N/6 LOR BLINDN Doratory In od Group Der Investig tigo Test	vestigation B POSITIVE gation NO PAST HI	Single State of the State of th		AUDIOMETRY		WITHIN IN	NORMAL L	
	N/6 LOR BLINDN Doratory In od Group ner Investig tigo Test	vestigation B POSITIVE gation NO PAST HI	Single State of the State of th		AUDIOMETRY		WITHIN IN	NORMAL L	
DR. WASIN	N/6 LOR BLINDN Doratory In Od Group Her Investig	vestigation B POSITIVE gation NO PAST HI NAD	STORY		AUDIOMETRY		1	Tiv	IMITS
tness Status PERSON FIT FOR JOB. M.B.B.S., M. Occupational	N/6 LOR BLINDN Doratory Interesting Der Investig Test Tigo Test Tigo Test	vestigation B POSITIVE gation NO PAST HI NAD NAD	STORY NOT ANY		AUDIOMETRY		1	DR. WAS	SIM RAJ

💡 Falshruti Nagar, Station Road, Bharuch, Gujarat - 392001

O2642 - 263108 | 97378 55550

www.palmlandhospital.com | follows us on : ? @











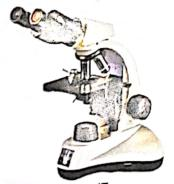

Name : KOMAL-RANI-

Ref By : DR. WASIM RAJ [BOB DIAGNOSTIC REPORT

28 Yrs./F Age/Sex 14/10/2023

Report ID. 9304290509

HAEMATOLOGY ANALYSIS

TEST	RESULT	UNIT METHOD	REFERENCE INTERVAL
BLOOD COUNTS & INDICES Haemoglobin Total RBC PCV MCV MCH MCHC RDW	10.40 3.70 35.10 94.86 28.11 29.63	gm% mill/cmm % fL pg %	12.0 - 16.0 gm% 4.2 - 5.4 mill/cmm 37 - 47 % 80 - 96 fL 27 - 31 pg 32 - 36 % 10 - 15 %
Total WBC Platelet Count	: 5,300 : 1,74,000	/cmm	4,000 - 11,000/cmm 1.5 - 4.0 Lac/cmm.
DIFFERENTIAL LEUCOCYTES C Neutrophils Lymphocytes Eosinophils Monocytes Basophils NEUTROPHIL: LYMPHOCYTE	: 38 : 56 : 03 : 03 : 00	% % % %	55 - 70 % 20 - 40 % 01 - 06 % 02 - 08 % 00 - 01 %
Ratio Platelet In Smear ERYTHROCYTES SEDIMENTATI ESR Blood Group Rh Factor (Anti D.)	: 0.68 : ADEQUA ION RATE : 6 : "B" : "POSIT	mm Westergren	03 - 12 mm

End Of Report

Condition of Reporting: (1) The Reports are not valid for medicao - legal purposes. (2) Individual Laboratory investigation are never conclusive, but are for the referring doctor's information and should be interpreted along with other relevant clinical history and examination to conclude final diagnosis, keeping in mind the limitation of methodology and lectinology. (3) For any query in the report, or if results indicate unxpected abnormality, it is suggested to Contact to laboratory to help carry out follow up action. (rechecking, repeat sampling reflex / confirmatory testing etc.) (4) In unanticipated circumstances (non availability of kits, instrument breakdown & natural calamities) test may not be reported as per schedule.

Test done on Fully automated Cellcounter - NIHON KOHDEN, JAPAN





Age/Sex Date

14/10/2023

Report ID. 9304290509

Name : KOMAL RANI

Ref By : DR. WASIM RAJ [BOB DIAGNOSTIC REPORT

Hb A1C REPORT

TEST RESULT UNIT REFERENCE INTERVAL

GLYCOSYLATED HB

Hb A1C : 5.0 % Non Diabetic : 4.3 - 6.3 %

Good Control: 6.4 - 7.5 % Moderate Control: 7.5 - 9.0 Poor Control: 9.0 % & Abov

Avg. Blood Glucose Level : 101 mg/dl

Notes:

Average Blood Glucose		Hemoglobin Alc%
298	_	12 %
269	-	11 %
240	-	10 %
212	-	09 %
183	-	08 %
154	-	07 %
126	-	06 %
97	-	05 %

Comment:

HbAlc is an important indicator of long-term glycemic control with the ability to reflect the cumulative glycemic history of the preceding two to three months. HbAlc not only provides a reliable measure of chronic hyperglycemia but also correlates well with the risk of long-term diabetes complications.

Test done by HPLC Method.

End Of Report

Condition of Reporting: (1) The Reports are not valid for medicao - legal purposes. (2) Individual Laboratory investigation are never conclusive, but are for the reference document of the report of results indicate unxpected abnormality, it is suggested to Contact to laboratory to help carry out follow up action. (rechecking, repeat sampling reflex / confirmatory testing etc.) (4) In unanticipated circumstances (non availability of kits, instrument breakdown & natural calamities) test may not be reported as per schedule.





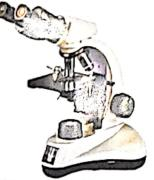

Name KOMAL-RANI-

Ref By : DR. WASIM RAJ [BOB DIAGNOSTIC REPORT

Age/Sex

28 Yrs./F

: 14/10/2023

Report ID. 9304290509

BIOCHEMISTRY ANALYSIS

TEST	RESULT UNIT	REFERENCE INTERVAL
Blood Urea Nitrogen Creatinine S. Uric Acid	: 14.00 mg/dl : 0.7 mg/dl : 4.20 mg/dl	4.5 - 19 mg/dl 0.60 - 1.20 mg/dl 2.5- 7.0 mg/dl
Fasting Blood Glucose (FBS) Urine Glucose	: 79 mg/dl : NIL	70 - 110 mg/dl
Post-Prandial Blood Glucose Urine Glucose	: 91 mg/dl : NIL	80 to 140 mg/dl

End Of Report

DR. DEV VARMA

Condition of Reporting: (1) The Reports are not valid for medicao - legal purposes. (2) Individual Laboratory investigation are never conclusive, but are for the reference decinology. (3) For any query and should be interpreted along with other relevant clinical history and examination to conclude final diagnosis, keeping in mind the limitation of methodology and technology. (3) For any query in the report, or if results indicate unxpected abnormality, it is suggested to Contact to laboratory to help carry out follow up action. (rechecking, repeat samplling reflex / confirmatory testing etc.) (4) In unanticipated circumstances (non availability of kits, instrument breakdown & natural calamities) test may not be reported as per schedule.





Name : KOMAL RANI

Ref By : DR. WASIM RAJ [BOB DIAGNOSTIC REPORT

Yrs./F Age/Sex 14/10/2023

Report ID. 9304290509

LIVER FUNCTION TEST

TEST	RESULT UNIT	REFERENCE INTERVAL
Total Billirubin Direct Billirubin Indirect Billirubin	: 1.00 mg/dl : 0.30 mg/dl : 0.70 mg/dl	0 - 1.0 mg/dl up to 0.25 mg/dl 0.1 - 1.0 mg/dl
S. Alk. Phosphatase	: 42 U/L	36.00 - 113.00 U/L
S.G.P.T. S.G.O.T.	: 13 U/L : 17 IU/L	10 - 40 U/L up to 40 IU/L
Total Protein Albumin Globulin A.G. Ratio GGTP	: 7.50 g/dl : 4.00 g/dl : 3.50 g/dl : 1.1	6.00 - 8.00 g/dl 3.5 - 5.0 g/dl 2.3 - 3.5 g/dl 2.5 - 1.2 : 1 5 - 85
Test done by (DIASYS)		

End Of Report

Condition of Reporting: (1) The Reports are not valid for medicao - legal purposes. (2) Individual Laboratory investigation are never conclusive, but are for the purposes and should be interpreted along with other relevant clinical history and examination to conclude final diagnosis, keeping in mind the limitation of methodology and technology. (3) For any query in the report, or if results indicate unxpected abnormality, it is suggested to Contact to laboratory to help carry out follow up action. (rechecking, repeat sampling reflex / confirmatory testing etc.) (4) In unanticipated circumstances (non availability of kits, instrument breakdown & natural calamities) test may not be reported as per schedule.





Age/Sex

28 Yrs./F 14/10/2023

Report ID. 9304290509

Name : KOMAL-RANI-

Ref By : DR. WASIM RAJ [BOP DIAGNOSTIC REPORT

LIPID PROFILE

T	DECLUT UNIT	REFERENCE INTERVAL
TEST	RESULT UNIT	The second secon
Total Lipid (Calculated)	: 523 mg/dL	350 - 750 mg/dL
Serum Cholesterol	: 165.0 mg/dL	130 - 200 mg/dL
Serum Triglyceride	: 110.0 mg/dL	60 - 165 mg/dL
HDL Cholesterol	: 44.0 mg/dL	30 - 70 mg/dL
LDL Cholesterol	: 99.0 mg/dL	Upto 150 mg/dL
CHOL./HDL Chol. Ratio	: 3.75 : 1	Less than 5
LDL Chol/HDL Chol Ratio	: 2.25 : 1	Less than 3.5

Interpretation Based On New N.C.E.P. Guidelines

Test	Result (mg/dl)	Interpretation
CHOLESTEROL	< 200 200 - 239 > = 240	Desirable Borderline High
TRIGLYCERIDES	< 170 170 - 199 > 200	Normal Borderline High
LDL CHOLESTEROL	< 100 100 - 129 130 - 159 > 160	Desirable Sub-Optional Borderline High High
HDL CHOLESTEROL	< 35 > 60	Low High

End Of Report

DR. DEV VARMA Condition of Reporting: (1) The Reports are not valid for medicao - legal purposes. (2) Individual Laboratory investigation are never conclusive, but are for the reflaring deptor's information and should be interpreted along with other relevant clinical history and examination to conclude final diagnosis, keeping in mind the limitation of methodology and technology. (3) For any query in the report, or if results indicate unxpected abnormality, it is suggested to Contact to laboratory to help carry out follow up action. (rechecking, repeat samplling reflex / confirmatory testing etc.) (4) In unanticipated circumstances (non availability of kits, instrument breakdown & natural calamities) test may not be reported as per schedule.





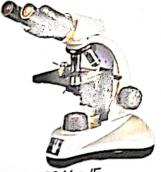

Name : KOMAL RANI

Ref By : DR. WASIM RAJ [BOB DIAGNOSTIC REPORT

28 Yrs./F Age/Sex

14/10/2023 Date

Report ID. 9304290509

THYROID FUNCTION TEST

TEST		RESULT	<u>UNIT</u>	METHOD	REFERENCE INTERVAL
Total Triiodothyronine(T3)	:	1.10	ng/ml	ELIFA	0.97-1.69 ng/ml
Total Thyroxine(T4)	:	7.50	ug/dl	ELIFA	6.09-12.23 ug/dl
Thyroid Stimulating Hormone	:	3.00	μIU/ml		0.38-5.33 uIU/ml

NORMAL	VALUES
--------	--------

Age	T3 ng/ml	T4 µg/dl	T.S.H. µlu/ml
01 - 12 Month	1.05 - 2.80	7.8 - 16.5	New Born: 1.3-19.0 3 Days: 1.1-17.0 10 weeks: 0.6-10.0 14 months: 0.4-7.0
01 - 05 Yrs 05 - 10 Yrs 10 - 15 Yrs 15 - 20 Yrs > 20 Yrs	1.05 - 2.69 0.94 - 2.41 0.83 - 2.13 0.80 - 2.00 0.79 - 1.58	7.3 - 15.0 6.04 - 13.3 5.60 - 11.7 4.20 - 11.8 4.00 - 11.0	0.4-6.0 0.25-5.25 0.25-5.25

^{*}Test done by Access-2 Beckman Coulter / mini Vidas

End Of Report





Name : KOMAL RANI

Ref By : DR. WASIM RAJ [BOB DIAGNOSTIC REPORT

Age/Sex

Date.

28 Yrs./F 14/10/2023

Report ID. :

URINE ANALYSIS

TEST RESULT UNIT

Sample : RANDOM

PHYSICAL EXAMINATION

Quantity : 20 ml Colour : PALE YELLOW

Transperancy : CLEAR
Specific Gravity : 1.030
pH : ACIDIC

CHEMICAL EXAMINATION

Albumin : ABSENT
Sugar : ABSENT
Acetone : ABSENT
Bile Salts : ABSENT
Bile Pigments : ABSENT
Occult Blood : ABSENT

MICROSCOPIC EXAMINATION

Pus Cells / h.p.f. : 1-2

R.B.C. / h.p.f. : ABSENT Epithelial / h.p.f. : 5-7

End Of Report

avan



Dr. Darshit B. Shah

M.B.B.S., M.D. (Radiodiagnosis) Ex- Clinical Associate, Lilavati hospital (Mumbal)



- MRI (1.5 T)
- · Multi Slice CT Scan
- · Sonography
- · X-Ray
- Colour Doppler

Pt Name: Komal Rani Date: 14/10/2023

USG OF ABDOMEN & PELVIS

Liver is normal in size, shape and normal in echotexture. No evidence of focal SOL or dilatation of IHBR seen. Porta hepatis appear normal.

Gallbladder appeared normal. No calculi seen.
Gallbladder wall appear normal. No e/o pericholecystic edema noted.
CBD appears normal. no evidence of calculi.

Pancreas appeared normal in size and normal in echotexture.

Spleen appeared normal in size, measuring approx. 84mm and normal in echotexture.

Aorta appeared normal. No para aortic lymphnodes seen.

Right kidney appears normal in size.

Cortex and collecting system of right kidney appeared normal.

No calculi or obstructive uropathy.

Left kidney appears normal in size. Cortex and collecting system of left kidney appeared normal. No calculi or obstructive uropathy.

Urinary bladder: Appears normal. No calculi are seen.
Uterus appears normal in size and shows homogenous endometrial and myometrial echotexture.
Bilateral ovaries appear normal in size, shape and echotexture.
Bilateral adnexa appear unremarkable.
Bowels are well-visualised and appear normal.
Appendix not seen due to bowel gas.
No evidence of free fluid in pelvis.

Conclusion:

No significant abnormalities are seen.

Dr. Payal D. Shah (MBBS, MD) Consultant Radiologist Dr. Darshit B. Shah (MBBS, MD)
Consultant Radiologist













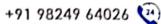

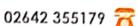

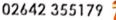

aksharampathlab@gmail.com

۲
ı

		TEST REPORT	
2301022705			
Name	: Komal Rani	Age	: (28Y)
Ref. By	: Dr. Jigesh Mehta	Sex	: Female
Reg.Date	: 16-10-2023 19:29	Reg.No.	: 2301022705
Bill Location		Mobile No.	:

IMMUNOASSAY REPORT

(Specimen: Serum)

Investigation	Result	Unit	Biological Reference Interval	Method
Prolactin	12.6	ng/ml	3.0 - 18.6	Chemiluminescence Immuno Assay

* Bold Indicates Abnormal Values This is an electronically authenticated report. Approved by: Dr. Dev Varma M.D. (Pathologist) Reg. No. G-2489



Dr. Jigesh Mehta

MBBS, MS(Obs. & Gynaec) CIH, Laparoscopic Surgeon & Infertility Specialist

(Emergency 24x7)

Komal Ravi 2rym1R

Date 15/10/2023

No Gynae Porbleus at pur

014:-1 FRD

No wents to concerne

LMP- 7/10/2023

Scarly femils

Adw

GBE.

(s. probachin)

Tab. FDSON B - 30

3

+91-97129 81771 +91-98255 72084

drjigesh131@gmail.com



2rd - 3rd Floor, Hari Krishna Golden Plaza, Behind Super Market, Station Road, Bharuch.

A Unit Of JHS MEDICARE LLP





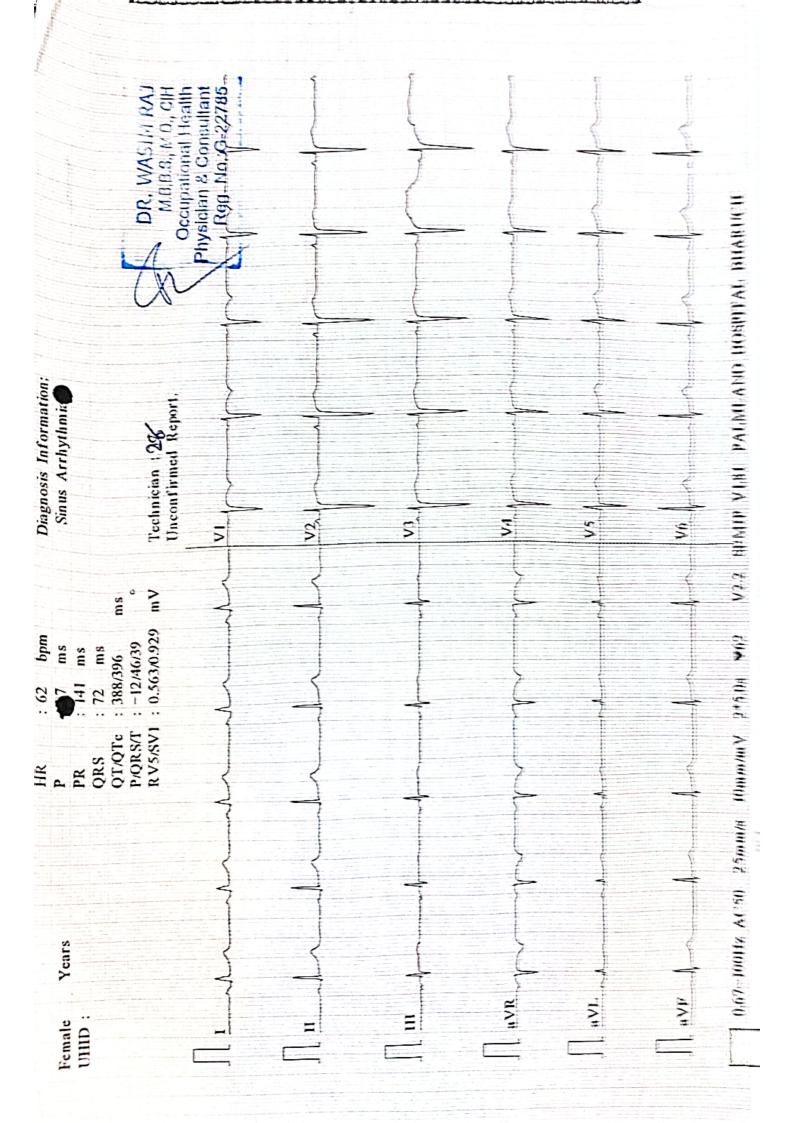

Name: KOMAL	RANI		Date: 14 10 23			
Age: Sex: _ Male						
Company Name: - MED	WHEEL					
Ophthalmic History:						
 Do you feel that your eyesight Any time feel to experience black Any unexpected flicking of eye Do you get difficulty in reading 	ack outs? s?	☐ Yes ☐ Yes	No D No D No D			
5. Do you experience black dots to Do you have exclusive aids for i		☐ Yes	No ☑ No ☑			
Clinical Evaluation / History / Presenting Complain:						
Colour Vision: Vision test: -	Right		MISTORY			
Acuity of Vision		Right	Left			
Without glasses	Distance Near	N16 N16	N/6 N/6			
With glasses Near						
Advice / Remark: -	NA	47	DR. WASIM RAJ			

M.B,B.S., M.D., CIH Occupational Health Physician & Consultant Reg. No G-22785 Signature



14/10/2023 Pt Name: KOMAL RANI Date:

Plain Skiagram chest (PA View)

Bilateral lung lobes appear normal.

Both dome of hemi diaphragms appear normal.

Bilateral CP angle appears normal.

Bony thorax appears normal.

Cardiac shadow appears normal.

Conclusion:

No significant abnormalities are seen.

Thanks for the reference

Dr. Payal D. Shah (MBBS, MD) Consultant Radiologist

Dr. Darshit B. Shah (MBBS, MD) Consultant Radiologist

🗣 Falshruti Nagar, Station Road, Bharuch, Gujarat - 392001

(02642 - 263108 | 97378 55550

owww.palmlandhospital.com | follows us on : ()







