

Patient's name	: SHIRALI B DOSHI	Age/Sex	: 35 Years/Female
Referred by	: Self	Reg. No	: 3683
Date	: 20/08/2021	Mobile	: 7265026104
Patient's Id	: SD101	Ref ID.	:

Fitness Certificate

GENERAL EXAMINATION

Height (cms) : 170

Weight (kgs) : 69.7

Blood Pressure : 110/70 mmHg

Pulse : 70/Min

No Clubbing/Cynosis/Pallor/Pedel Oedem

Systemic Examination:

Cardio vascular System - S1,S2 Normal, No Murmur

Respiratory system - AEBE

Central Nervous System - No FND


Abdomen - Soft, Non Tender, No Organomegaly

This is an electronically authenticated report.
Note:((LL-Very Low, L-Low, HH-Very High)

Approved On : 20/08/2021 15:06:00
Generated On : 20/08/2021 15:16






Dr Jinen M Shah
DNB (Medicine)FCCS (USA)


बैंक ऑफ बरोडा
Bank of Baroda

नाम शिराली भावेश दोशी
 Name SHIRALI BHAVESH DOSHI

कर्मचारी कोड नं. 161364
 Employee Code No.

 जारीकर्ता प्राधिकारी
 Issuing Authority


 धारक के हस्ताक्षर
 Signature of Holder

Shirali Doshi

Dr. Jinch M. Shah
 DNB (Medicine) FCCS (USA)
 Reg. No.: G-20693





LETTER OF APPROVAL / RECOMMENDATION

To,

The Coordinator,
Mediwheel (Arcofemi Healthcare Limited)
Helpline number: 011- 41195959

Dear Sir / Madam,

Sub: Annual Health Checkup for the employees of Bank of Baroda

This is to inform you that the following employee wishes to avail the facility of Cashless Annual Health Checkup provided by you in terms of our agreement.

PARTICULARS	EMPLOYEE DETAILS
NAME	MRS. DOSHI SHIRALI B
EC NO.	161364
DESIGNATION	SINGLE WINDOW OPERATOR B
PLACE OF WORK	AHMEDABAD,AMBAWADI_DB
BIRTHDATE	31-05-1986
PROPOSED DATE OF HEALTH CHECKUP	20-08-2021
BOOKING REFERENCE NO.	21S161364100002652E

This letter of approval / recommendation is valid if submitted along with copy of the Bank of Baroda employee id card. This approval is valid from **19-08-2021** till **31-03-2022** The list of medical tests to be conducted is provided in the annexure to this letter. Please note that the said health checkup is a **cashless facility** as per our tie up arrangement. We request you to attend to the health checkup requirement of our employee and accord your top priority and best resources in this regard. The EC Number and the booking reference number as given in the above table shall be mentioned in the invoice, invariably.

We solicit your co-operation in this regard.

Yours faithfully,

Sd/-

Chief General Manager
HRM Department
Bank of Baroda

(Note: This is a computer generated letter. No Signature required. For any clarification, please contact Mediwheel (Arcofemi Healthcare Limited))

Patient's name : SHIRALI B DOSHI	Age/Sex : 35 Years/Female
Referred by : Self	Reg. No : 3683
Date : 20/08/2021	Mobile : 7265026104
Patient's Id : SD101	Ref ID. :

HEMOGRAM REPORT

Performed on 5-Part Fully Auto Hematology Analyzer SIEMENS ADVIA 2120i)

Test	Result	Unit	Biological Reference Interval
Sample Type:	EDTA		
Haemoglobin:	11.5	gm/dL	12.5 - 16.0
Total WBC Count:	4500	/microlitre	4000 - 10500
Platelets Count:	187000	/microlitre	1,50,000 - 4,50,000
Differential Count:			
Neutrophils:	54	%	40-80
Lymphocytes:	42	%	20-40
Eosinophils:	02	%	Upto 6
Monocytes:	02	%	2-10
Basophils:	00	%	<1-2
RBC indices:			
RBC Count:	4.41	*10 ⁶ /microL	3.8 - 4.8
HCT:	35.8	%	36 - 46
MCV:	81.2	fL	83 - 101
MCH:	26.1	pg	27-32
MCHC:	32.1	%	31.5-34.5
RDW:	12.0	%	11.6 - 14.0
Erythrocytes Sedimentation Rate(ESR): (By AUTO ESR-10, USA)			
ESR 1st Hr:	06	mm	2 - 20 mm in 1Hr.
Thick Smear Preparation:			
Haemoparasite:	Malarial parasites are not seen.		
Peripheral Smear Examination:			
RBCs:	Normocytic & Normochromic.		
Platelet:	Platelet adequate & normal on smear.		



(Signature)

Dr. KEYUR Patel
M.B.DCP

This is an electronically authenticated report.
Note:((LL-Very Low, L-Low, HH-Very High)

Approved On : 20/08/2021 16:44:00
Generated On : 21/08/2021 13:37

Patient's name : SHIRALI B DOSHI Age/Sex : 35 Years/Female
Referred by : Self Reg. No : 3683
Date : 20/08/2021 Mobile : 7265026104
Patient's Id : SD101 Ref ID. :

GLYCOSYLATED HAEMOGLOBIN (HbA1C) ESTIMATION

Test	Result	Unit	Biological Reference Interval
Sample Type: EDTA			
Glycosylated Haemoglobin (HbA1C)	5.00	%	Pre-Diabetic (Adult): 5.7 - 6.4 Diabetic (Adult): >6.5 Therapeutic goal for glycemic control: <7.0
Mean Blood Glucose Level (An average of 2 -3 Months)	97		

Method : HPLC on D-10, Bio-Rad,USA

INTERPRETATION:

- * Blood sample can be drawn at any time. Fasting is not required.
- * Reflects average blood sugar levels for the 2 to 3 months period before the test.
- * Provides information for evaluating diabetic treatment modalities and tracks control of blood glucose of particular value in diabetic children, diabetics in whom the renal threshold for glucose is abnormal, unstable insulin dependent diabetics where blood sugars vary markedly from day to day.
- * High value in poorly controlled DM and moves towards normal in patients with optimal control.

----- End of Report -----



Dr. KEYUR Patel
M.B.DCP

This is an electronically authenticated report.
Note:((LL-Very Low, L-Low, HH-Very High)

Approved On : 20/08/2021 16:44:00
Generated On : 21/08/2021 13:39



Patient's name	: SHIRALI B DOSHI	Age/Sex	: 35 Years/Female
Referred by	: Self	Reg. No	: 3683
Date	: 20/08/2021	Mobile	: 7265026104
Patient's Id	: SD101	Ref ID.	:

BLOOD GROUP

Sample Type: EDTA
ABO Group : "O"
Rh Type : Positive

RENAL FUNCTION TEST

(Performed on Fully Auto DRY Chemistry Analyzer VITROS-250)

Test	Result	Unit	Biological Reference Interval
Sample Type: Serum			
S.Urea (Urease with indicator dye)	19.3	mg/dl	Male: 19.6-43.6 Female: 15.2-37.0
S.Creatinine (Enzymatic)	0.75	mg/dL	0.55 - 1.30
S.Uric Acid (Uricase)	1.95	mg/dL	Male: 3.5-8.5 Female: 2.5-6.2

BLOOD GLUCOSE LEVEL

Test	Result	Unit	Biological Reference Interval
Sample Type: Flouride			
Fasting Blood Glucose (Hexokinase)	90.0	mg/dl	70-110
Collection Time: Collection Time: Post Prandial Blood Glucose (2 Hrs) (Hexokinase)	91.7	mg/dl	80-140

Tests Performed on Fully Auto DRY Chemistry Analyzer VITROS-250

----- End of Report -----


Dr. KEYUR Patel
M.B.DCP

This is an electronically authenticated report.
Note:((LL-Very Low, L-Low, HH-Very High)

Approved On : 20/08/2021 16:43:00
Generated On : 21/08/2021 13:58



Patient's name	: SHIRALI B DOSHI	Age/Sex	: 35 Years/Female
Referred by	: Self	Reg. No	: 3683
Date	: 20/08/2021	Mobile	: 7265026104
Patient's Id	: SD101	Ref ID.	:

LIPID PROFILE

(Performed on Semi Auto Chemistry Analyzer BeneSphera)

Test	Result	Unit	Biological Reference Interval
Sample Type: Fasting Serum			
S.Cholesterol (Oxidase Peroxidase)	181	mg/dL	< 200 Desirable 200-239 Boderline High > 240 High
S.HDL (Direct) (Phosphotungsstic Acid)	74.3	mg/dL	< 40 Low > 60 High
S.Triglyceride (GPO-POD)	51.0	mg/dL	< 150 mg/dl Normal 150-199 Boderline High 200-499 High > 500 Very High
S.VLDL (Calculated)	10.2	mg/dL	10-40 Normal
S.LDL (Calculated)	96.5	mg/dL	< 100 Optimal 100-129 Near to above optimal 130-159 Boderline high 160-189 High >190 Very High
S.Cholesterol / HDLC Ratio (Calculated)	2.44		< 4 Normal 4-6 Borderline 6-8 Risklevel > 8 High Risk
S.LDL / HDLC Ratio (Calculated)	1.3		< 3 Normal 3-4 Borderline 4-6 Risk Level > 6 High Risk
Cholesterol / HDLC Ratio (Calculated)	2.44		< 3.5 Normal
Triglyceride / HDLC Ratio (Calculated)	0.69		< 2 Normal > 4 Risk Level > 6 High Risk
Non HDLC (Calculated)	106.7		< 130 Normal 130 - 159 Near Normal 160 - 189 Borderline 190 - 219 Risklevel > 220 High Risk

End of Report

Dr. KEYUR Patel
M.B.DCP

This is an electronically authenticated report.
Note:((LL-Very Low, L-Low, HH-Very High)

Approved On : 20/08/2021 16:44:00
Generated On : 21/08/2021 13:37



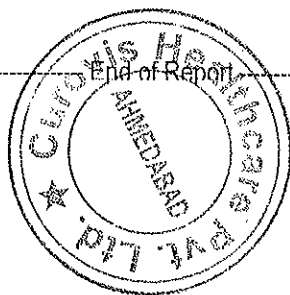

Patient's name : SHIRALI B DOSHI	Age/Sex : 35 Years/Female
Referred by : Self	Reg. No : 3683
Date : 20/08/2021	Mobile : 7265026104
Patient's Id : SD101	Ref ID. :

LIVER FUNCTION TEST

(Performed on Fully Auto DRY Chemistry Analyzer VITROS-250)

Test	Result	Unit	Biological Reference Interval
Sample Type: Serum			
S.Bilirubin			
Total Bilirubin (Azobilirubin)	1.10	mg/dl	0 - 1.2
Conjugated Bilirubin (Dual Wavelength spectrophotometric)	0.33	mg/dl	0 - 0.4
Unconjugated Bilirubin (Dual Wavelength spectrophotometric)	0.77	mg/dl	0.0 - 1.1
S.G.P.T. (ALT) (Kinetic with Pyridoxal 5-Phosphate)	12.7	IU/L	0 - 49
S.G.O.T. (AST) (Kinetic with Pyridoxal 5-Phosphate)	32.8	IU/L	Up to 46
S.ALP (Alkaline Phosphatase) (4-Nitrophenyl phosphate)	132.0	U/L	64 - 306
S.Protein			
Total Protein (Biuret)	6.68	gm/dl	6.3 - 8.2
Albumin (BCG)	4.80	gm/dl	3.5 - 5.2
Globulin (Calculated)	1.88	gm/dl	1.9 - 3.5
Albumin Globulin Ratio	2.55		
S.GammaGT (L-Gamma Glutamyl-4-Nitroanalide)	17.3	IU/L	12-43

SERUM LDH LEVEL

Test	Result	Unit	Biological Reference Interval
Sample Type: Serum			
LDH Activity (Lactate Dehydrogenase): Pyruvate to lactate Kinetic Method	182.41	U/L	120 - 246

#Tests Performed on Fully Auto DRY Chemistry Analyzer VITROS-250

This is an electronically authenticated report.
Note:((LL-Very Low, L-Low, HH-Very High)

Approved On : 20/08/2021 16:44:00
Generated On : 21/08/2021 13:37



Dr. KEYUR Patel
M B DCP

Patient's name : SHIRALI B DOSHI
Referred by : Self
Date : 20/08/2021
Patient's Id : SD101

Age/Sex : 35 Years/Female
Reg. No : 3683
Mobile : 7265026104
Ref ID. :

THYROID FUNCTION TEST
(by CLIA on SIEMENS ADVIA Centaur XP)

Test	Result	Unit	Biological Reference Interval
Sample Type: Serum			
S.T3 (Total Triiodothyronine by CLIA)	1.38	ng/mL	1 - 23 Months: 1.17 - 2.39 2 - 12 Years: 1.05 - 2.07 13 - 20 Years: 0.86 - 1.92 Adult: 0.6 - 1.81
S.T4 (Total Thyroxine by CLIA)	9.50	mcg/dL	3.2 - 12.6
S.TSH (Thyroid Stimulating Hormone by CLIA)	2.161	microU/mL	0 - 12 Yrs: 0.77 - 5.64 12-19 Yrs: 0.75-3.69 19-100 Yrs: 0.35 -5.50

----- End of Report -----


Dr. KEYUR Patel
M.B.DCP

This is an electronically authenticated report.
Note:((LL-Very Low, L-Low, HH-Very High)

Approved On : 20/08/2021 16:44:00
Generated On : 21/08/2021 13:58



Patient's name : SHIRALI B DOSHI	Age/Sex : 35 Years/Female
Referred by : Self	Reg. No : 3683
Date : 20/08/2021	Mobile : 7265026104
Patient's Id : SD101	Ref ID. :

URINE ROUTINE ANALYSIS

Sample Type: Fresh Urine

Physical Examination

(Naked Eye Observation)

	Result	Biological Ref. Value
Amount	30 ml	>10 ml
Colour	Pale Yellow	Pale Yellow
Appearance	Clear	Clear

Chemical Examination

pH (Dip stick)	7.0	4.5-8.0
Specific Gravity (Bromothymol Blue)	1.015	1.002-1.030
Albumin (Tetrabromophenol)	Absent	Absent
Glucose (Specific Glucose Oxidase/Peroxidase)	Absent	Absent
Bilirubin (Azo-coupling reaction)	Absent	Absent
Acetone (Sodium Nitroprusside Reaction)	Absent	Absent
Urobilinogen (Modified Ehrlich Reaction)	Absent	Absent
Nitrites (Diazotization Reaction)	Absent	Absent

Microscopic Examination

(After centrifugation at 1500 RPM for 10min./hpf)

Pus Cells(WBCs)	Absent	Absent
Red Blood Cells(RBCs)	Absent	Absent
Epithelial cells	Absent	
T.Vaginals	Absent	Absent
Spermatozoa	Absent	Absent
Casts	Absent	Absent
Crystals	Absent	Absent
Amorphous Material	Absent	Absent

----- End of Report -----


Dr. KEYUR Patel
M.B.DCP

This is an electronically authenticated report.
Note:((LL-Very Low, L-Low, HH-Very High)

Approved On : 20/08/2021 16:43:00
Generated On : 21/08/2021 13:37



Patient's name	: SHIRALI B DOSHI	Age/Sex	: 35 Years/Female
Referred by	: Self	Reg. No	: 3683
Date	: 20/08/2021	Mobile	: 7265026104
Patient's Id	: SD101	Ref ID.	:

Electrocardiogram

Findings

T inverison in inferior and V3 to V6 leads.

Rest Within Normal Limit.

----- End of Report -----

This is an electronically authenticated report.
Note:((LL-Very Low, L-Low, HH-Very High)



Dr Jinen M Shah
DNB (Medicine)FCCS (USA)

Approved On : 21/08/2021 8:13:00 AM
Generated On : 21/08/2021 08:17



Shirali
 Doshi
 16
 35 years
 170 cm / 70 kg
 Female

HR 70/min
 RR 85/min
 PR 126 ms
 QR5 86 ms
 QT 368 ms
 QTc 400 ms
 (Bazett)
 10 mm/mV

Rxix:
 P 69°
 QR5 72°
 T -58°

P (II) 0.12 mV
 S (V1) -0.73 mV
 R (V5) 0.75 mV
 Sokol. 1.80 mV



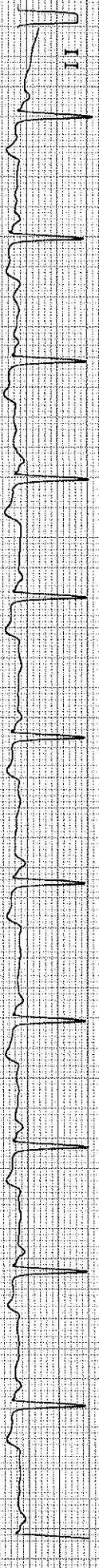

25 mm/s
 0.05-25 Hz
 500
 SSF SB5
 20.08.2021
 11:16:15
 CURIOUS HEALTHCARE
 Sushil Doshi
 AT-102plus 1.24 C

Patient's name	: SHIRALI B DOSHI	Age/Sex	: 35 Years/Female
Referred by	: Self	Reg. No	: 3683
Date	: 20/08/2021	Mobile	: 7265026104
Patient's Id	: SD101	Ref ID.	:

2D Echo Colour Doppler

OBSERVATION:

2 D Echo and color flow studies were done in long and short axis, apical and Sub coastal views.

1. Normal LV size. No RWMA at rest.
2. Normal RV and RA. Mild Concentric LVH.
3. All Four valves are structurally normal.
4. Good LV systolic function. LVEF = 60%.
5. Reduced LV Compliance.
6. Trivial TR. Mild MR. No AR.
7. Mild PAH. RVSP = 38 mmHG.
8. Intact IAS and IVS.
9. No Clot, No Vegetation.
10. No pericardial effusion.

CONCLUSION

1. Normal LV size with Good LV systolic function.
2. Mild Concentric LVH . Reduced LV Compliance
3. Trivial TR with Mild PAH. Mild MR. No AR
4. No RWMA at rest.

This echo doesn't rule out any kind of congenital cardiac anomalies.

This is an electronically authenticated report.
Note:((LL-Very Low, L-Low, HH-Very High)

Approved On : 20/08/2021 15:06:00
Generated On : 20/08/2021 15:16




Dr Jinen M Shah
DNB (Medicine) FCCS (USA)

Patient's name	: SHIRALI B DOSHI	Age/Sex	: 35 Years/Female
Referred by	: Self	Reg. No	: 3683
Date	: 20/08/2021	Mobile	: 7265026104
Patient's Id	: SD101	Ref ID.	:

X RAY CHEST PA

Both lung fields appear clear.

No evidence of any active infiltrations or consolidation.

Cardiac size appears within normal limits.

Both costo-phrenic angles appear free of fluid.

Both domes of diaphragm appear normal.

Bony thorax appears normal.

COMMENT: No significant abnormality is detected.

----- End of Report -----

This is an electronically authenticated report.
Note:(LL-Very Low, L-Low, HH-Very High)


Dr. Jaimin Shah
DMRD
Consultant Radiologist

Approved On : 20/08/2021 4:29:00 PM
Generated On : 20/08/2021 16:29



Patient's name	: SHIRALI B DOSHI	Age/Sex	: 35 Years/Female
Referred by	: Self	Reg. No	: 3683
Date	: 20/08/2021	Mobile	: 7265026104
Patient's Id	: SD101	Ref ID.	:

USG ABDOMEN

Liver appears normal in size , show homogenous parenchymal echoy. No evidence of focal solid or cystic lesion seen. No evidence of dilatation of intra-hepatic biliary or portal radicals. PV is normal in caliber.

Gall bladder is normally distended. No evidence of calculus or mass seen. Gall bladder wall thickness appears normal.

Pancreas Visualized portion appears normal in size and echopattern. No evidence of focal lesions.

Spleen appears normal in size & echopattern. No evidence of focal lesions.

Both kidney are normal in size, shape and position. C.M. differentiation on both sides is maintained. No evidence of hydronephrosis, calculus or solid mass seen.

Urinary bladder is partially distended. No evidence of calculus or mass.

Uterus appears normal. No adnexal mass is seen.

Mild free fluid seen in cul de sac.

No evidence of free fluid in peritoneal cavity.


No evidence of para-aortic lymph adenopathy.

No evidence of dilated small bowel loops.

COMMENTS : PID.

----- End of Report -----

This is an electronically authenticated report.
Note:((LL-Very Low, L-Low, HH-Very High))


Dr. Jaimin Shah
DMRD
Consultant Radiologist

Approved On : 20/08/2021 4:29:00 PM
Generated On : 20/08/2021 16:29



Patient's name : SHIRALI B DOSHI
Referred by : Self
Date : 20/08/2021
Patient's Id : SD101
Age/Sex : 35 Years/Female
Reg. No : 3683
Mobile : 7265026104
Ref ID. :

Eye Check - Up

RIGHT EYE

SP: +0.00
CY: -0.50
AX: 27

LEFT EYE

SP: +0.00
CY: +0.00
AX: 00

	Without Glasses	With Glasses
Right Eye	6/6	N.A
Left Eye	6/6	N.A

Near Vision: Right Eye -N/6, Left Eye - N/6

Fundus Examination: Within Normal Limits.

Colour Vision: Normal

Comments: Normal

Dr.Kejal Patel
MB,DO(Ophth)

Approved On : 20/08/2021 15:04:00
Generated On : 20/08/2021 15:20

CLIENT NAME: SHIRALI.

AGE:- 35Y / F

DATE:- 20/08/2021

AUDIOGRAM



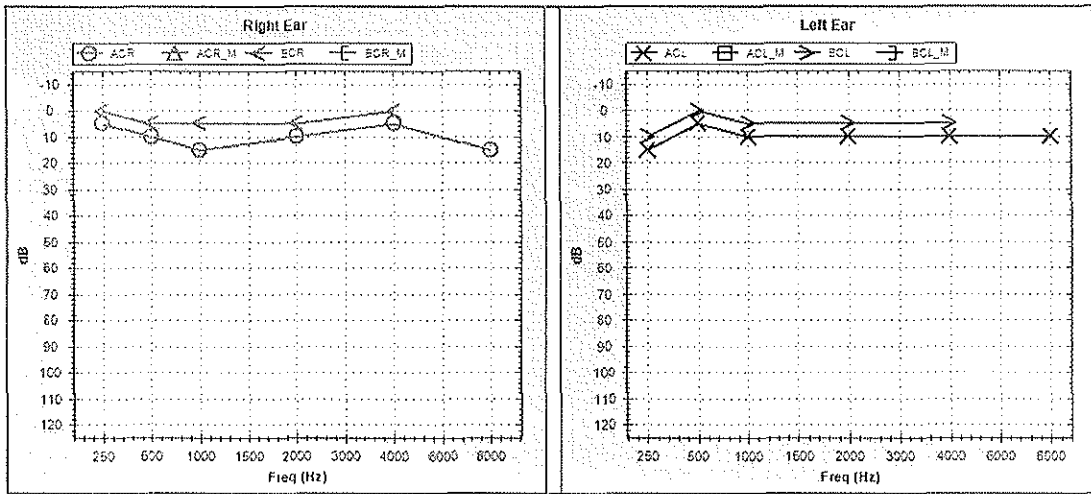

EAR	MODE	Air Conduction		Bone Conduction		Colour Code	Threshold In dB	RIGHT	LEFT
		Masked	UnMasked	Masked	UnMasked				
LEFT		◻	×	◻	>	Blue	AIR CONDUCTION	10.5	10.5
RIGHT		△	○	◻	<	Red	BONE CONDUCTION		
NO RESPONSE : Add ↓ below the respective symbols							SPEECH		

Comments:-

Bilateral Hearing Sensitivity Within Normal Limits.

