Age / Gender: 35/Female
Patient ID: 0000012387
Patient Name: KEERTHI PUTTA

Date and Time: 12th Mar 22 10:03 AM



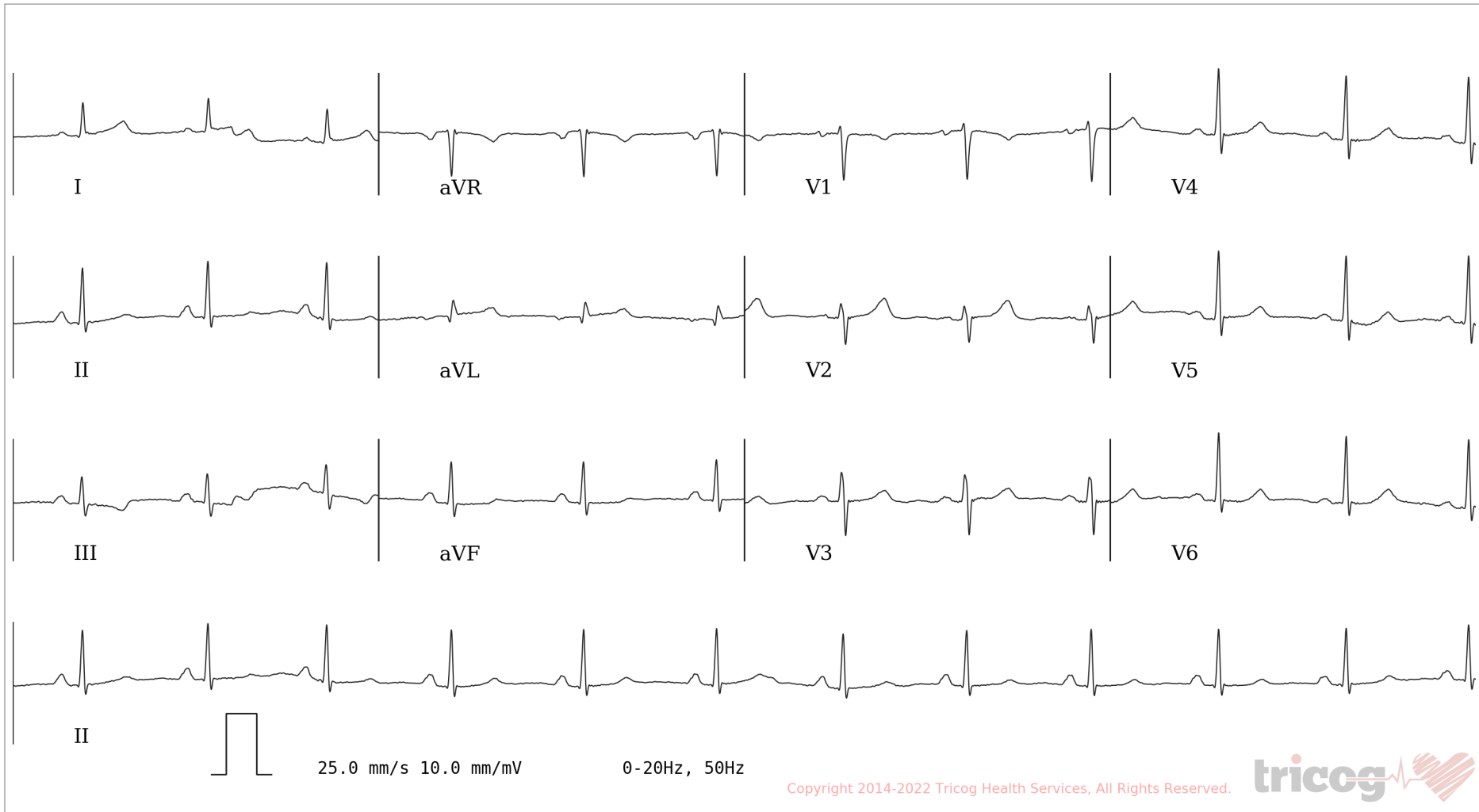

AR: 73bpm VR: 73bpm QRSD: 66ms QT: 386ms QTc: 425ms PRI: 156ms P-R-T: 74° 43° NA

ECG Within Normal Limits: Sinus Rhythm, Normal Axis. Please correlate clinically.



REPORTED BY

Dr Nethra