



भारत सरकार

Government of India



பரவசுப்பிரமணி

Balasubramani

அரசித நாள்/DOB: 15/12/1993

ஆண்/ MALE

Download Date: 15/04/2021

Issue Date: 27/10/2013

8303 7005 2653

VID : 9104 6622 2541 2731

எனது அதார் என்து அனை யாரும்



சிறிய சனியார் கோயில் அமைதி

Unique Identification Authority of India



முகவரி:

1218, பிள்ளையார் கோயில் தெரு, நாகசியார்
சத்திரம், நடு ஆந்தளக, திருவள்ளூர்,
தமிழ்நாடு - 602024

Address:

1218, PILLAYAR KOIL STREET, NAGCHIYAR
CHATRAM, Nadukuthagai, Tiruvallur,
Tamil Nadu - 602024



8303 7005 2653

VID : 9104 6622 2541 2731



1047



help@uidai.gov.in



www.uidai.gov.in

ID : 2305280005

Name : MR. BALASUBRAMAN I. V

Sex : Male

Divisions :

HR 73 bpm

P Dur/PR int 97 / 141ms

QRS Dur 86 ms

QT/QTc int 358/394 ms

P/QRS/T axis 61/25/20 °

DataTime: 2023-05-28 09:10

Age : 29

BP : 130/80 mmHg

Bed No. :

RV5/SV1 amp 1.950/1.192mV

RV5+SV1 amp 3.142mV

RV6/SV2 amp 1.749/0.729mV

Patient ID: 49796

Height : 166 cm

Weight : 82 kg

Hospital No. :

Minnesota Code 1-1-1 (V2)

Hospital: MURUGAN HOSPITALS

Diagnosis Info

800: Sinus Rhythm

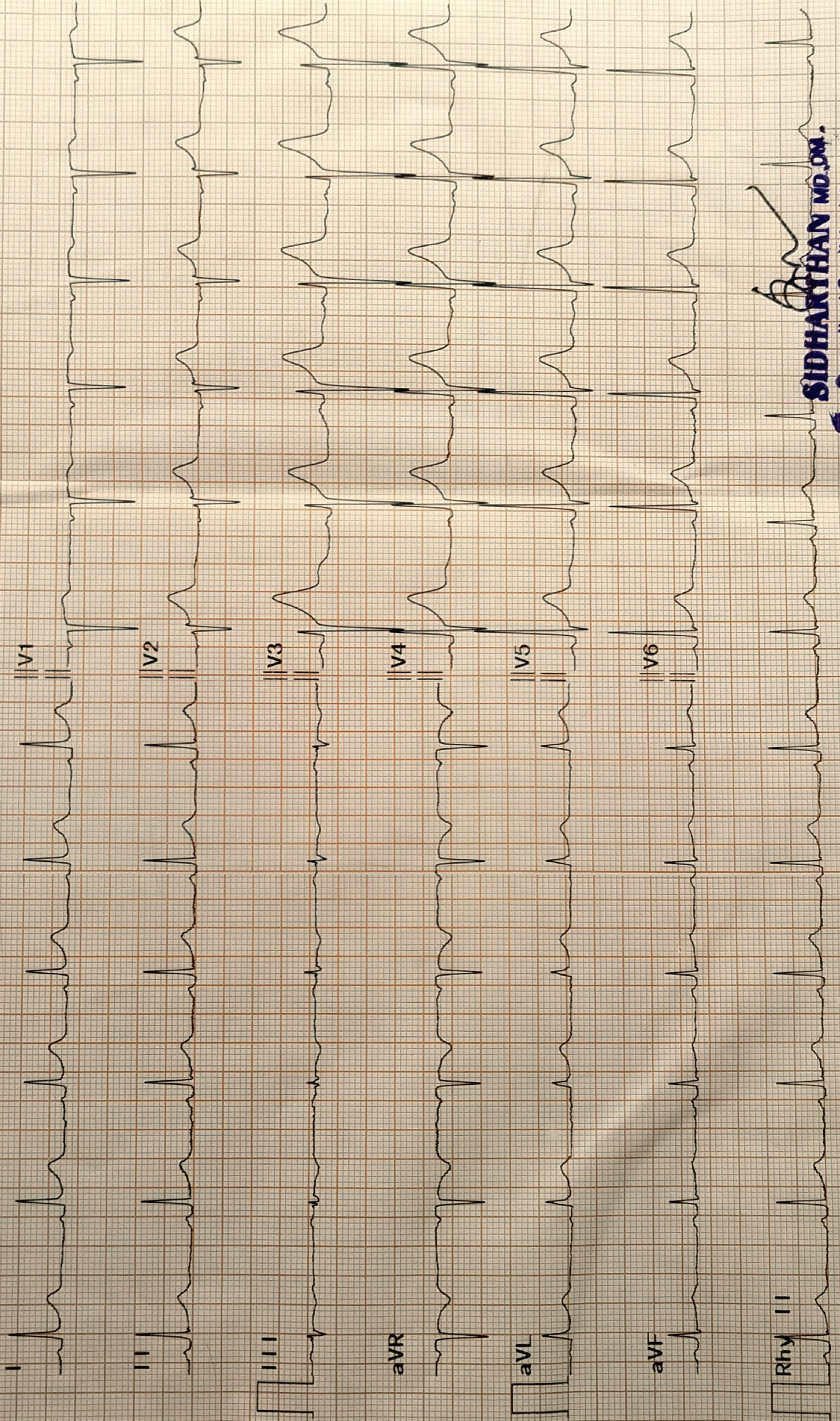

Diagnosis for reference, ask your doctor to confirm
AUTO PRINT 6X2+1R 73bpm 10 mm/mV 0.50Hz-45Hz AC 60Hz 25 mm/sec

SIDHARTHAN MD.DM.
Consultant Cardiologist
Conf No: 62979

152120

MICRO MED CHARTS



MURUGAN HOSPITALS

HEALING HANDS



LAB REPORT

Patient Name : Mr. BALASUBRAMANI.V
Age / Gender : 29-Years / Male
UHID ID : MH20230046917
Doctor Name : Dr. ARUN PRAKASH

OP Report No. : INVA2110200
Bill No. : INV2301523
Sample Date : 28/05/2023 - 10:00 AM
Report Date : 28/05/2023 - 06:24 PM

Test Name	Result	Units	Reference Interval
-----------	--------	-------	--------------------

BIO CHEMISTRY

LIVER FUNCTION TEST

BILLIRUBIN(TOTAL)	3.5	mg/dl	0.0 -1.0
BILLIRUBIN(DIRECT)	0.5	mg/dl	0.1- 0.30
BILLIRUBIN(INDIRECT)	3.0	mg/dl	0.2-0.8
SGOT	28	IU/L	0-38
SGPT	23	IU/L	0.0-40
ALKALINE PHOSPHATASE	62	IU/L	40-140 4-6Years 93-309 13-15Years 74-390
TOTAL PROTEIN	8.0	gm/dl	6.6-8.7
ALBUMIN	5.0	gm/dl	3.5 - 5.5
GLOBULIN	3.0	gm/dl	2.0-3.5
AG RATIO	1.6		

Page 1 of 3

Healing Hearts and Lives

264/125, Kilpauk Garden Road, Kilpauk, Chennai - 600 010.
Phone : +91 44 4644 8989 / 75500 53335 | Email : muruganhosp@gmail.com
Website : www.muruganhospitals.in



MURUGAN HOSPITALS

HEALING HANDS



LAB REPORT

Patient Name : Mr. BALASUBRAMANI.V
Age / Gender : 29-Years / Male
UHID ID : MH20230046917
Doctor Name : Dr. ARUN PRAKASH

OP Report No. : INVA2110200
Bill No. : INV2301523
Sample Date : 28/05/2023 - 10:00 AM
Report Date : 28/05/2023 - 06:24 PM

Test Name	Result	Units	Reference Interval
<u>CLINICAL PATHOLOGY</u>			
URINE SUGAR (F)	Nil		
URINE SUGAR (PP)	Nil		
URINE ROUTINE			
COLOUR	Pale yellow		
APPEARANCE	Clear		
REACTION	Acidic		
SUGAR	Nil		
ALBUMIN	Nil		
DEPOSITES			
PUS CELLS	2 - 3	/ HPF	
EPI CELLS	1 - 2	/ HPF	
RBC COUNT	Nil	/ HPF	
CAST	Nil		
CRYSTALS	Nil		
OTHERS	Nil		
<u>ENDOCRINOLOGY</u>			
T3	1.091	ng/ml	0.52-1.85
T4	10.351	ug/dl	5.0 -13.0 ug/dl
TSH	0.978	uIU/ml	0.39 - 6.16 uiu/ml

Healing Hearts and Lives

264/125, Kilpauk Garden Road, Kilpauk, Chennai - 600 010.
Phone : +91 44 4644 8989 / 75500 53335 | Email : muruganhosp@gmail.com
Website : www.muruganhospitals.in



MURUGAN HOSPITALS

HEALING HANDS



LAB REPORT

Patient Name : Mr. BALASUBRAMANI.V
Age / Gender : 29-Years / Male
UHID ID : MH20230046917
Doctor Name : Dr. ARUN PRAKASH

OP Report No. : INVA2110200
Bill No. : INV2301523
Sample Date : 28/05/2023 - 10:00 AM
Report Date : 28/05/2023 - 03:07 PM

Test Name	Result	Units	Reference Interval
-----------	--------	-------	--------------------

HAEMATOLOGY

Complete Blood Cell Count(CBC)

HAEMOGLOBIN	15.2	gms/dl	male :13.0 - 17.0 female :12.0 - 15.0
PACKED CELL VOLUME	43.8	%	male : 40 - 50 female : 36 - 46
RBC COUNT	5.07	millions cells/cu.mm	female: 3.8 - 4.8 male : 4.5 - 5.5
TOTAL WBC	8,150	Cells/Cumm	4,000 - 11,000
Differential Count			
NEUTROPHILS	57.7	%	40 - 65
LYMPHOCYTES	<u>29.8</u>	%	30-50
EOSINOPHILS	3.3	%	01-06
MONOCYTES	9.2	%	1-10
BASOPHILS	0.0	%	0-2
ESR 60 MTS	<u>02</u>	mm	5 - 20
PLATELET COUNT	2.13	Lakhs/cumm	1.5 - 4.5
MCV	86.4	fL	76 - 96
MCH	29.9	pg	27 - 32
MCHC	34.6	gms/dl	30 - 36
BLOOD GROUPING & RH TYPING	" O " POSITIVE		

Page 1 of 3

Healing Hearts and Lives

264/125, Kilpauk Garden Road, Kilpauk, Chennai - 600 010.
Phone : +91 44 4644 8989 / 75500 53335 | Email : muruganhosp@gmail.com
Website : www.muruganhospitals.in



MURUGAN HOSPITALS

HEALING HANDS



LAB REPORT

Patient Name : Mr. BALASUBRAMANI.V
 Age / Gender : 29-Years / Male
 UHID ID : MH20230046917
 Doctor Name : Dr. ARUN PRAKASH

OP Report No. : INVA2110200
 Bill No. : INV2301523
 Sample Date : 28/05/2023 - 10:00 AM
 Report Date : 28/05/2023 - 03:07 PM

Test Name	Result	Units	Reference Interval
BIO CHEMISTRY			
BLOOD SUGAR FASTING	86	mgs/dl	70-110
BLOOD SUGAR POST PRANDIAL	92	mgs/dl	80- 160
SERUM URIC ACID	6.7	mg/dl	male 3.1-7.0 , female 2.5-5.6
SERUM CREATININE	1.3	mg/dl	0.6-1.4
LIPID PROFILE			
TOTALCHOLESTEROL	198	mg/dl	< 200
TRIGLYCERIDE	113	mg/dl	< 150
HDL	40	mg/dl	35 - 80
VLDL	23	mg/dl	2 to 30
LDL	135	mg/dl	<130
CHOLESTEROL/ HDL RATIO	4.9	mg/dl	
GAMMA G T	32.0	U/L	male<49 female<32
BLOOD UREA NITROGEN	14.9	mg/dl	7-21

Healing Hearts and Lives

264/125, Kilpauk Garden Road, Kilpauk, Chennai - 600 010.
 Phone : +91 44 4644 8989 / 75500 53335 | Email : muruganhosp@gmail.com
 Website : www.muruganhospitals.in



MURUGAN HOSPITALS

HEALING HANDS



LAB REPORT

Patient Name : Mr. BALASUBRAMANI.V

Age / Gender : 29-Years / Male

UHID ID : MH20230046917

Doctor Name : Dr. ARUN PRAKASH

OP Report No. : INVA2110200

Bill No. : INV2301523

Sample Date : 28/05/2023 - 10:00 AM

Report Date : 28/05/2023 - 03:07 PM

Test Name	Result	Units	Reference Interval
HBA1C	6.0	%	normal: <6.0 good control: 6.1-7.0 fair control: 7.1- 8.0 poor control:8.1 -10.0 unsatisfactory: >10.0

MALATHI

Verified by

*** End of Report ***

Authorized Signature



PAATHRA
Pathologist
Reg No. 78258

Healing Hearts and Lives



MURUGAN HOSPITALS

HEALING HANDS



SCAN REPORT

NAME : MR. BALASUBRAMANI.V
AGE / SEX : 29YRS/MALE
CONSULTANT : DR. ARUN PRAKASH

UHID NO : MH20230046917
IP / NO : OP
DATE : 28.05.2023

ULTRA SOUND SCAN OF ABDOMEN

LIVER: Normal in size and normal in echotexture. No focal lesions are seen. No dilatation of intra-hepatic biliary radicals present. Hepatic veins and IVC appear normal. Portal vein is normal in caliber. Common bile duct is normal in caliber.

GALL BLADDER: Normal in size and wall thickness. No evidence of any calculus or mass present. No evidence of pericholecystic collections.

PANCREAS: Normal in size and echotexture. No focal lesions are seen. No evidence of calculi or calcifications. No evidence of pancreatic duct dilation.

PARA AORTIC AREAS: Aorta and IVC appear normal. No evidence of para aortic lymphadenopathy.

SPLEEN: Normal in size and measures 8.7 cm. Normal in echotexture. No evidence of focal lesions.

RIGHT KIDNEY: Measures 8.1 x 3.9 cm and is normal in size and echotexture. Cortico medullary differentiation is well maintained.

LEFT KIDNEY: Measures 8.1 X 3.8 cm and is normal in size and echotexture. Cortico medullary differentiation is well maintained.

Healing Hearts and Lives

264/125, Kilpauk Garden Road, Kilpauk, Chennai - 600 010. Phone : +91 44 4644 8989 / 75500 53335
Email : muruganhosp@gmail.com | Website : www.muruganhospitals.in

URINARY BLADDER: Normal in size, contour and wall thickness. There is no evidence of calculus or mass. No vesical diverticulum present.

PROSTATE: Is normal in size and echotexture. Measures 2.9 x 3.0 x 2.8cm and approximate volume being 13.9cc. Seminal vesicles appear normal.

No ascites present. No retroperitoneal lymphadenopathy present.

Both iliac fossas appear normal and there is no obvious evidence of bowel mass or bowel wall thickening present.

IMPRESSION:

- **No significant abnormality detected seen in the visualized organs.**



Dr. SAKTHI MDRD.
Consultant Radiologist.



MURUGAN HOSPITALS

HEALING HANDS



ECHO CARDIOGRAM REPORT

NAME : MR.BALASUBRAMANI

UHID NO: MH20230046917

AGE&SEX : 29Y/MALE

IP/OP : OUTPATIENT

CONSULTANT: DR. ARUN PRAKASH

DATE : 28-05-2023

2D PLAX (mm)

RV - 29 mm
AO - 34 mm
LA - 34 mm

COLOR DOPPLER

Normal

M-Mode (mm)

IVS - 07 mm
PW - 09 mm
LVD - 43 mm
LVS - 27 mm
EF - 68 %
FS - 37 %

DOPPLER (m/sec)

MITRAL E - 0.7 m/s
MITRAL A - 0.9 m/s
PULMONARY - 1.0 m/s
AORTIC - 1.2 m/s
TRICUSPID - 0.4 m/s

IMPRESSION:

No RWMA
Normal LV Systolic function
Grade I left ventricular diastolic dysfunction
Normal RV function
No pulmonary hypertension
No pericardial effusion
No clot/ Vegetation.



DR. ARUN PRAKASH MD.,DM.,
CONSULTANT CARDIOLOGIST

Healing Hearts and Lives

264/125, Kilpauk Garden Road, Kilpauk, Chennai - 600 010.
Phone : +91 44 4644 8989 / 75500 53335 | Email : muruganhosp@gmail.com
Website : www.muruganhospitals.in



MURUGAN HOSPITALS

HEALING HANDS

NAME :MR.BALASUBRAMANIV UHID : MH202300466917
AGE&SEX :29Y/MALE DATE : 28.05.2023
REF.BY : DR. ARUN PRAKASH OP/IP NO : OP

X-RAY CHEST (PA VIEW)

- The cardio thoracic ratio is normal
- The heart size and configuration are within normal limits
- The aortic arch is normal
- The lung fields show normal broncho- Vascular markings
- Both the pulmonary hila are normal in size
- The costophrenic and cardiophrenic recesses and the domes of diaphragm are normal
- The bones and soft tissues of the chest wall show no abnormality

IMPRESSION:

Normal Study



MEDICAL OFFICER

264/125, Kilpauk Garden Road, Kilpauk, Chennai - 600 010.

☎ : +91 44 4644 8989 / 75500 53335 email : muruganhosp@gmail.com

Website : www.muruganhospitals.in

R

MR. BALASUBRAMANI.V 29YRS 46917 CHEST-PA 28-05-2023

AMERICAN HOSPITALS, KILPAUK, CHENNAI 10 PH. NO. 2650053335 46448909



MURUGAN HOSPITALS

HEALING HANDS



LAB REPORT

NAME	: MR. BALASUBRAMANI (1828)	SAMPLE NO	: 382330065
PIN	: AND23380049936	COLLECTED ON	: 28/05/2023 10:21 PM
AGE/GENDER	: 29 Year(s)/Male	RECEIVED ON	: 28/05/2023 10:21 PM
REFERRED BY	: Dr.ARUN PRAKASH MS ORTHO.,MCH ORTHO.,	REPORTED ON	: 29/05/2023 11:11 AM
CLIENT NAME	: MURUGAN HOSPITAL	REPRINT DATE	: 29/05/2023 11:11 AM

Test	Obtained Value	Units	Bio.Ref.Intervals
CLINICAL PATHOLOGY			
Stool Routine			
General Examination (Stool)			
Colour	Brown		Yellow to Brown
Form & Consistency	Semi solid		Semi solid
Mucus	Absent		Absent
Blood	Absent		Absent
Chemical Examination (Stool)			
pH(pH strip test)	ACIDIC		Variable depending on food
Microscopy (Saline and Iodine mount) (Stool)			
Cyst	Not Present		Absent
Ova	Not Present		Absent
Trophozoites	Not Present		
Red Blood Cells	Not Present	/hpf	Absent
Pus Cells	1-2/hpf	/hpf	0-5
Epithelial Cells	Not Present	/hpf	0-4
OTHER	Not present		

-- End of Report --

Karthika

DR. KARTHIKA RAMANAM M.B.B.S., M.D.
CLINICAL PATHOLOGY
Reg. No. 2507

Healing Hearts and Lives

264/125, Kilpauk Garden Road, Kilpauk, Chennai - 600 010.

Phone : +91 44 4644 8989 / 75500 53335 | Email : muruganhosp@gmail.com

Website : www.muruganhospitals.in

