Patient Name: SWEETY YADAV

Patient ID: 2208525787

Date and Time: 26th Mar 22 1:46 PM



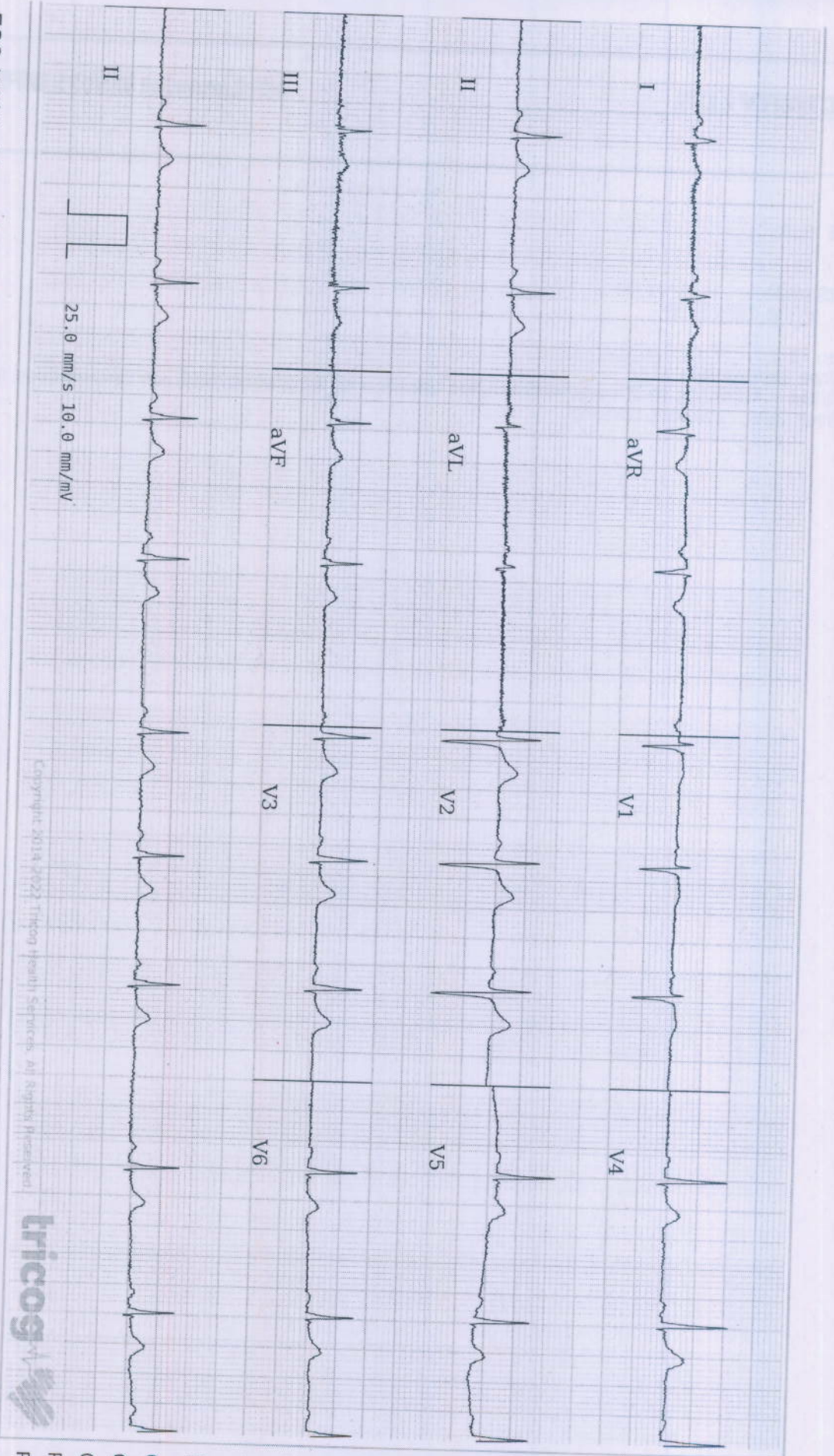

ECG Within Normal Limits: Sinus Rhythm, Normal Axis, with Marked Sinus Arrhythmia. Please correlate clinically.

Age **36** **2** **7**
years months days

Gender **Female**

Heart Rate **61bpm**

Patient Vitals

BP: NA
Weight: NA
Height: NA
Pulse: NA
SpO2: NA
Resp: NA
Others:

Measurements

QSRD: 68ms
QT: 350ms
QTc: 352ms
PR: 138ms
P-R-T: 35° 71° 62°

REPORTED BY

DR SHAILAJA PILLAI
MBBS, MD Physician
MD Physician
49972