

Patient Name : Ms. RAJSHREE JOSHI
UHID/MR No. : FCHA.0000178838
Visit Date : 20-03-2023 08:42
Sample Collected on : 20-03-2023 14:30
Ref Doctor : Corporate
Emp/Auth/TPA ID : ahc
Sponsor Name : ARCOFEMI HEALTHCARE LIMITED

Age / Gender : 31 Y / F
OP Visit No : FCHAOPV114415
Reported on : 20-03-2023 14:31
Specimen : EDTA Blood
Doctor: :

DEPARTMENT OF LABORATORY MEDICINE

<u>TEST NAME</u>	<u>RESULT</u>	<u>BIOLOGICAL REFERENCE INTERVALS</u>	<u>UNITS</u>
BLOOD GROUP AND RH TYPE			
RH	Positive		
PERIPHERAL SMEAR			
TEST NAME	RESULT	BIOLOGICAL REFERENCE INTERVALS	UNITS
GLYCOSYLATED HEMOGLOBIN (HBA1C)			
GLYCOSYLATED HEMOGLOBIN (HBA1C) - WHOLE BLOOD Method: Boronate	.	% HBA1C Interpretation of Results < 5.6 % Normal 5.7-6.4 % Pre-diabetes >6.5 % Diabetes * ADA (American Diabetes Association) target for diabetes patients : 7%	%
LIPID PROFILE TEST (PACKAGE)			
Cholesterol Method: Cholesterol oxidase	.	Desirable: <200 mg/dL Borderline high: 200-239 mg/dL High: >240mg/dL	mg/dL
KFT - RENAL PROFILE-SERUM			
UREA Method: Spectrophotometric	.	Women <50 yrs 13 - 40 mg/dl Women >50 yrs 21- 43 mg/dl Men <50 yrs 19 - 45 mg/dl Men >50 yrs 18 - 55 mg/dl	mg/dl
LIVER FUNCTION TEST (PACKAGE)			
S.Total Bilirubin Method: Spectrophotometric	.	0 - 2.0	mg/dl
GGTP: GAMMA GLUTAMYL TRANSPEPTIDASE	.		
GGTP: GAMMA GLUTAMYL TRANSPEPTIDASE - SERUM Method: IFCC	.	9 - 55	U/L
GLUCOSE - (FASTING)			
FASTING BLOOD GLUCOSE Method: GLUCOSE OXIDASE	.	Normal: 70-100 Pre-Diabetes: 100-125 Diabetes: >=126	mg/dL
GLUCOSE - (POST PRANDIAL)			
POST PRANDIAL BLOOD GLUCOSE Method: GLUCOSE OXIDASE	.	Normal : <140	mg/dL
URINE ROUTINE EXAMINATION			

End of the report

Patient Name : Ms. RAJSHREE JOSHI
UHID/MR No. : FCHA.0000178838
Visit Date : 20-03-2023 08:42
Sample Collected on : 20-03-2023 14:30
Ref Doctor : Corporate
Emp/Auth/TPA ID : ahc
Sponsor Name : ARCOFEMI HEALTHCARE LIMITED

Age / Gender : 31 Y / F
OP Visit No : FCHAOPV114415
Reported on : 20-03-2023 14:31
Specimen : EDTA Blood
Doctor: :

Results are to be correlated clinically

Patient Name : Ms. RAJSHREE JOSHI

Age/Sex : 31 Y/F

Ref.by : Corporate

MR No : FCHA.0000178838

Visit No : FCHAOPV114415

Bill Date :20-03-2023 08:42

Report Date : 20-03-2023 09:17

X-RAY CHEST - (PA VIEW)

Trachea is central.

Apices are normal.

Lung fields are clear.

Bilateral hila are normal.

Bilateral CP angles are Normal.

Cardiac size is normal .

Both domes of diaphragm are normally placed with normal contours.

Bony cage and visualized soft tissues appear normal.

IMPRESSION:- Normal study.

(Please correlate clinically and with other relevant Investigations.)

Dr Anila Sharma
Consultant Radiologist

Patient Name : Ms. RAJSHREE JOSHI

Age/Sex : 31 Y/F

Ref.by : Corporate

MR No : FCHA.0000178838

Visit No : FCHAOPV114415

Bill Date :20-03-2023 08:42

Report Date : 20-03-2023 09:17

Technician

ANNUAL MEDICAL EXAMINATION

Name: **RAJSHREE JOSHI**

Date: **20/03/2023**

Age/Gender: **31 F**

UHID: **178838**

Bill No: **OCR 42644**

MEDICAL CERTIFICATE

Based upon the history reported by the candidate, physical examination and other investigations done, the candidate:

Medically Fit

1. requires no health Accommodation and is medically fit for the intended Job profile

2. requires following health accommodation

*Pre diabetic sugars
Hypertension
Urine - epithelial cells +*

3. is unable to perform essential job functions without extensive accommodations as per the following details

*Adv
Low carb / diet
Rpt Urine R/E after
15 days
Exercise 30-40 min/day*

Signature of Doctor

Dr. Lissie Palathingal

Name of Doctor

MBBS, Regd. No. 8627 (HMC)

Date: **20/3/2023**

Medical Superintendent (MS)

Apollo Clinic, Chandigarh (U.T.)



MEDICAL EXAMINATION

NAME: RAJSHREE JOSHI AGE/GENDER: 31 / F DATE: 20/03/2023

REFD: ARCOPREM UHID: 178938 BILL NO: 42644
MEDIWHEEL

General Examination					
General Appearance	<u>good</u>		Skin	<u>N</u>	
Throat	<u>N</u>	Tonsils	<u>N</u>	Thyroid	<u>N</u>
Teeth & Gums	<u>N</u>	Cervical Glands	<u>N</u>	Tongue	<u>N</u>
Ears Hearing	Rt. <u>N</u>	Lt. <u>N</u>	Nose	<u>N</u>	
Distant Vision	Right Eye	6 / <u>6</u>	Left Eye	6 / <u>6</u>	<u>laser correction done 2022</u>
Distant Vision corrected	Right Eye	6 / <u>-</u>	Left Eye	6 / <u>-</u>	
Color Vision	Right Eye	<u>N</u>	Left Eye	<u>N</u>	
Eye Disease	<u>no</u>				
Height	<u>166</u> cm	Weight	<u>62</u> kg		
Chest in Exp.	<u>29</u> cm	Chest in Insp.	<u>84</u> cm	Girth at Navel	<u>74</u> cm
Cardiovascular System					
Pulse Rate	<u>80</u> /minute	Rhythm	<u>N</u>	Character	<u>N</u>
Blood Pressure	<u>110 / 70</u> mm of Hg				
Heart sounds	<u>NO</u>	Murmurs	<u>NO</u>	Arteries	<u>N</u>
Respiratory System					
Lungs	<u>N</u>				
Abdomen					
Liver	<u>ZZ</u>	Hernia	<u>NO</u>	Spleen	<u>N</u>
Abdomen	<u>ZZ</u>				
Nervous System Examination					
Motor System	<u>N</u>	Sensory System	<u>N</u>	Knee Jerk	<u>N</u>
Pupillary Reaction	<u>N</u>	Plantar	<u>N</u>	Romberg	<u>N</u>
Musculoskeletal System					
Flat feet	<u>NO</u>	Varicose Veins	<u>NO</u>	Deformities	<u>NO</u>

PERSONAL HISTORY (including smoking and alcohol): no Diets veg

FAMILY HISTORY: NAN

LMP: (in case of female) 14.3.2023 regular

Other findings (if any) Tubercular

Date of examination 20/3/2023

Dr. Lissie Palathingal
 Signature of Doctor. No. 8627 (M.C.)
 Medical Superintendent (MS)
 Apollo Clinic, Chandigarh (U.T.)

178839
31 Years

RAJSHREE JOSHI
Female

3/20/2023 9:19:34 AM

Rate 77 . Sinus rhythm.....normal P axis, V-rate 50- 99

PR 132
QRSD 90
QT 367
QTc 416

--AXIS--
P 79
QRS 71
T 56

12 Lead; Standard Placement

Dr. Lissie Palathingal

MBBS, Regd. No. 8627 (HMC)
Medical Superintendent (MS)
Apollo Clinic, Chandigarh(U.T.)

- NORMAL ECG -

Unconfirmed Diagnosis



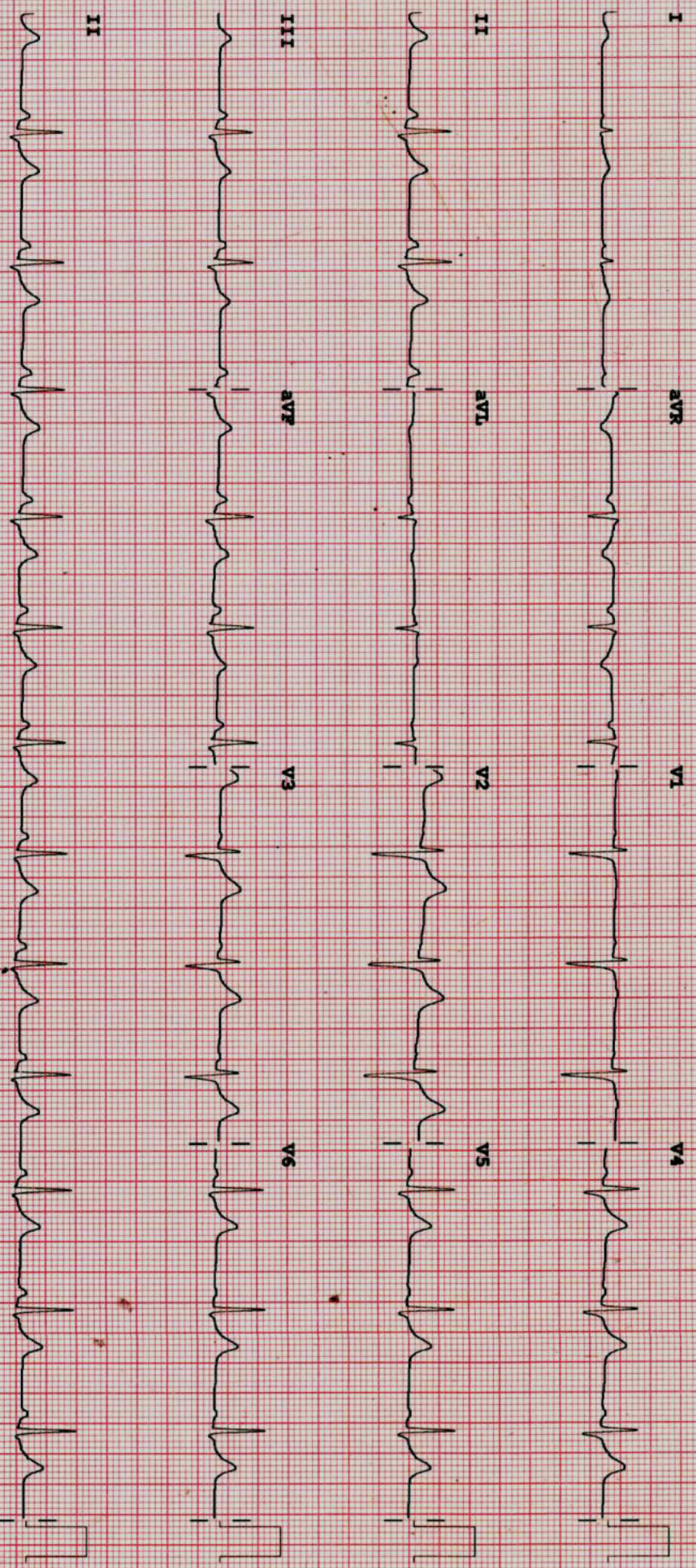

Device:

Speed: 25 mm/sec

Limbs: 10 mm/mV

Chest: 10.0 mm/mV

F 60~ 0.15-100 Hz

100B CL

P?

NAME:- Rajshree Joshi AGE/GENDER:- 31/F

DATE:- 20/03/2023

UHID: 178838

DR. HEENA CHAWLA
M.B.B.S MD(Obs&Gynae)
(Gynaec Cancer & Laparoscopic Surgeon)
MOBILE NO: 9099028167

Height: <u>166</u>	Weight: <u>62</u>	B.P: <u>110/70</u>	Pulse: <u>80</u>
Temp:	SPO2 <u>98</u>	Mob.	Address:

No of vaginal discharge

No of urinary cl

No of constipation (+) if on
for Pap smear (never screened
64)

MFA 5 months
LMP - 14/3/23
G P A --
M F =

MF 24 / 27-30 regular
no menorrhagia
mild dysmenorrhoea

on 2/1x

Pls - receive grossly @
Pap smear taken

Med H/O - NAD
Sx H/O - No visit

Adv

- check smear report

Husband's semen analysis
(3 days abstinence)

USG pelvis (TVS)

- S. AMH Doctor Signature

NAME: Rajshree Jbalo AGE/GENDER: 31/F DATE: 20/03/2021

REFD: Ascofcmi Mediwheel UHID: 178838 BILL NO: OR 42844

OPHTHAL UNIT

RE [OD]

LE [OS]

Lids:

Conj. / Sclera

Pupil:

Spectacle Lens:

Vision (with glasses):

Vision (without glasses):

Color Vision:

Fundus:

Eye Disease:

Diagnosis:

Advise:

ocular motility - Full M.O.S

nm

nm

NS NR

NP

1/6 M.O.S

nm

nm

nm

nm

nm

nm



DR. MANJIT SINGH

Ophthalmologist

M.B.B.S, MD (OPHTHALM)
Reg 24924

DR. MANJIT SINGH (MD)

APOLLO CLINIC

S.C.O No. 10-11, Sector 8-C Chandigarh SENIOR EYE SURGEON

(PMC : 24924)

Name of Candidate: RAJ SHREE JOSHI Age/Sex: 31 F
 UHID: AD11: 178838 Date: 20/3/2017

AUDIOGRAM



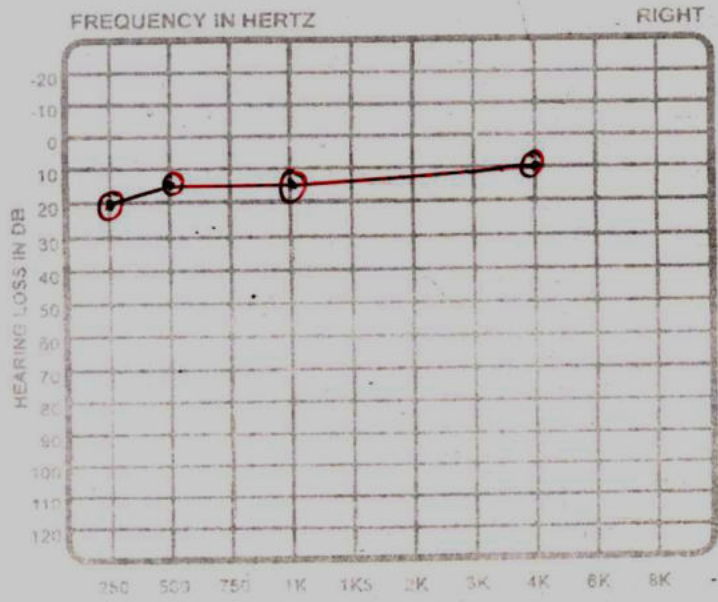

15 dB



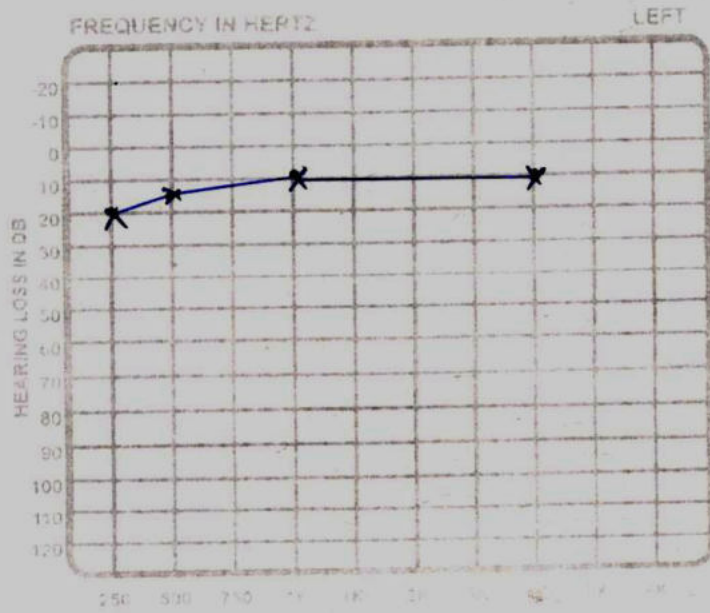

13.75 dB

Conclusion:

Dr. Lissie Palathingal
 Signature of Doctor
 MBBS, Regd No. 6027 (HMC)
 Medical Superintendent (MS)
 Apollo Clinic, Chandigarh (U.T.)

Name: Ms. Rajshree Joshi
Date: 20.03.2023

Age / Sex: 31Y/F
Referred By: Arcofemi Mediwheel

HIGH RESOLUTION HARMONIC ECHOCARDIOGRAPHY

ECHO WINDOW: 2D, M-MODE, PULSE WAVE, CONTINUOUS WAVE, COLOR FLOW IMAGING

PARAMETERS

		(NORMAL VALUES)
Aortic root diameter	2.52cm	(2.0-3.7 cm)
Left atrial diameter	3.11cm	(1.9-4.0 cm)
Inter vent, septum thickness (d)	0.96cm	(0.6-1.1 cm)
Inter vent, septum thickness (s)	1.24cm	(1.5-1.6 cm)
LV posterior wall thickness (d)	0.91cm	(0.6 - 1.1cm)
LV posterior wall thickness (s)	1.42cm	(1.5-1.6 cm)
Left ventricular ED Dimension	4.26cm	(3.7-5.6 cm)
Left ventricular ES Dimension	2.93cm	(2.2- 4.0 cm)

INDICES OF LEFT VENTRICULAR FUNCTION

		(NORMAL VALUES)
Ejection fraction	59.4%	(54-76%)
Fractional shortening	31.2%	(25-46%)

MITRAL VALVE	Thin, No calcific, no sub. valvular pathology , No flutter, No B-Bump, No Prolapse / Mac, No sam
TRICUSPID VALVE	Thin, Opening Well, No Prolapse.
AORTIC VALVE	Thin, No calcific, Opening Fully, No systolic Flutter, No Sub Valvular Pathology.
PULMONARY VALVE	Thin, Opening Well, Pulmonary Artery not Dilated.
LEFT VENTRICLE	NORMAL CHAMBER DIMENSIONS. No RWMA.



PULSE & CONTINUOUS WAVE DOPPLER	Mitral velocity trace flow: E-Vel.102 cm/sec, A-Vel. : 58.7cm/ sec. Aortic forward velocity: 114cm/sec. Pulmonary forward velocity: 59.7cm/sec, TR velocity: 248cm/ sec. RVSP: 25mm/ hg + RAP
--	--

COLOR FLOW IMAGING	No Mitral regurgitation No Aortic regurgitation No Tricuspid regurgitation No Pulmonary regurgitation
---------------------------	--

COMMENTS	No LA clot, No LV clot. No vegetation on valve No intra cardiac mass. No pericardial effusion. IAS / IVS intact
-----------------	---

	NORMAL CHAMBER DIMENSIONS. Normal left ventricular systolic function. Normal Diastolic Function (E > A). No RWMA. LVEF – 59.4% IVC: 1.53cm collapsing more than 50%.
--	--

Please correlate clinically.


Dr. Pawan Kumar Kansal
MBBS, MD (Medicine), FEAC
Non-Invasive Cardiology & Critical Care
PMC No. : 12703





NAME: Rajshree Jorh.

AGE/GENDER: 31

Height:	Weight:	B.P:	Pulse:
Temp:			

DENTAL

C/C - Routine Checkup

O/E - stain + , calculus +

- pit fissure caries = $\frac{1}{7}$

Adv - Complete scaling

& polishing

- Restoration = $\frac{1}{7}$

For, Dr. Bimal deep Singh
Aarti



Rajshree Zohi
31/11

166 cm
62 kg.

DEPARTMENT OF DIETETICS

Dietary Goals-

- 1-maintain a state of positive health by maintaining ideal body weight.
- 2-Achievement of adequacy in all nutrients.
- 3-prevention of chronic diet related disorders.

Dietary Guidelines-

- 1-Eat variety of foods to ensure balanced diet.
- 2-Ensure moderate use of edible oils and animal foods and very less use of butter/vanaspati.
(3-4tsp/day oil should be used for cooking) deep fried X
- 3-Overeating should be avoided to prevent overweight and obesity.
- 4-Use salt in moderation/restrict salt intake to minimum. (Salt=5gm/day or 1tsp/day)
- 5-Exercise regularly and be physically active to maintain body weight. (30-35mints/day)
- 6-Ensure the use of safe and clean foods.
- 7-Practice right cooking methods and healthy eating habits.
- 8-Drink plenty of water. (10-12glass/day) coconut water ✓
lemon water ✓ lemon juice ✓
- 9-Minimize the use of processed foods or junk food as they are rich in salt, sugars and fats.
- 10-Milk= cow ✓ (500-700ml/day)
- 11-Fruits= 2-3 times/day ✓ citrus ✓ kiwi ✓
- 12-Pulses/dals= 2 ✓ ajda ✓ paneer ✓ nutri ✓
- 13-Eggs= X
- 14-Chicken/fish= X
- 15-Almonds/walnuts= 6-7 ✓ 1-2 ✓ peaked ✓
- 16-smoking/alcohol= X

Salad = 30 mints ✓

✓ Dt. Roohi
CHD City Hospital,
Apollo clinic Sec-8C, Chandigarh
6283042675

=====

NAME: Mrs. Rajshree Joshi

AGE/SEX: 31 Yrs/Female

DATE: 20.03.2023

REF. BY: Acrofemi Mediwheel

UHID: 178838

=====

INVESTIGATION: ULTRASOUND WHOLE ABDOMEN

=====

Liver: It is normal in size, shape and echotexture. No focal lesion is seen. IHBR are not dilated. Portal vein is normal in caliber.

Gall Bladder: Wall thickness is normal. No stone/growth is seen. CBD is normal in caliber.

Pancreas: It is normal in size, shape and echotexture. No focal lesion is seen.

Spleen: It is normal in size, shape and echotexture. No focal lesion is seen.

Kidneys: Both kidneys are normal in size, shape and echotexture. Renal parenchymal thickness is normal. No stone/growth is seen. Renal sinuses are compact.

Right kidney measures: 10.5cm in long axis. **Left kidney measures:** 10.6 cm in long axis.

Urinary Bladder: It is well distended and shows anechoic lumen. Wall thickness is normal.

Uterus: It is normal in size and shape. Myometrial echotexture is normal. No focal lesion is seen.

Endometrium is thin and linear measures 3.0mm in thickness.

Bilateral ovaries are normal in size and appearance:

The right ovary measures 2.4 x 1.3cm


The left ovary measures 2.0 x 1.1cm

Bilateral adnexa are clear.

No e/o free fluid seen in pelvis/POD.

IMPRESSION: Normal Study.

Please correlate clinically and with other relevant investigations.



Dr. Anila Sharma
(Consultant Radiologist)

=====

NAME: Mrs. Rajshree Joshi

AGE/SEX: 31 Yrs/Female

DATE: 20.03.2023

REF. BY: Acrofemi Mediwheel

UHID: 178838

=====


INVESTIGATION: USG BOTH BREASTS

=====

- Both breasts are showing normal fibroglandular architecture with predominance of glandular tissue.
- No focal lesion/Calcification seen within the breast.
- No evidence of skin thickening.
- No evidence of duct dilatation seen.
- Nipple areola complex appear normal.

IMPRESSION: Normal study.

USG breast is not the screening modality for breast cancer.



Dr. Anila Sharma
(Consultant Radiologist)

U81M-PP-SMR

Patient Name : Ms. RAJSHREE JOSHI
UHID/MR No. : FCHA.0000178838
Visit Date : 20-03-2023 08:33
Sample Collected on : 20-03-2023 08:55
Ref Doctor : Corporate

Age / Gender : 31Y/Female
OP Visit No : FCHAOPV114412
Reported on : 20-03-2023 14:25
Specimen : Whole Blood (Edta)
Pres Doctor: :

DEPARTMENT OF LABORATORY MEDICINE

TEST NAME	RESULT	BIOLOGICAL REFERENCE INTERVALS	UNITS
COMPLETE BLOOD COUNT			
Hb (Haemoglobin) Method: Automated	12.2	12 - 15	
PCV / Haematocrit Method: Automated	34.7*	40-50	gm/dl
MCV Method: Automated	82.6	80-100	%
MCH Method: Automated	29.0	26-34	fl
MCHC Method: Automated	35.2*	31.5 - 35	pg
RBC Method: Automated	4.20*	4.5-6.5	gm/dl
RDW - SD Method: Automated	12.2	11 - 14	Million/Cumm
WBC Count Method: Automated	5100	4000 - 11000	%
Neutrophil Method: Automated	67	40-75	/Cumm
Lymphocyte Method: Automated	29	20 - 40	%
Monocyte Method: Automated	02	2 - 8	%
Eosinophil Method: Automated	02	1 - 7	%
Basophil Method: Automated	00	0 - 2	%
Platelet Count Method: Automated	2.39	1.5 - 4.5	Lakhs/cmm

End of the report

Results are to be correlated clinically


Lab Technician / Technologist
AC0009


Dr. Gurmeen Garg
M.B.B.S, MD(Pathology)
Pathologist



Name : Ms. RAJSHREE JOSHI

Gender : Female

Age : 31/Years

Date : 20-03-2023

UHID : FCHA.0000178838

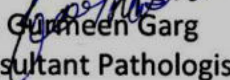
Peripheral Blood Smear Examination

RBC's- Normocytic normochromic red blood cell picture.

WBC's- TLC and DLC are within normal limits.

PLATELET's - Platelets are adequate in the smear.

OPINION - Normal study.


Dr. Gunveen Garg
Consultant Pathologist

NOT FOR MEDICO LEGAL PURPOSE



Patient Name : Ms. RAJSHREE JOSHI
UHID/MR No. : FCHA.0000178838
Visit Date : 20-03-2023 08:33
Sample Collected on : 20-03-2023 08:55
Ref Doctor : Corporate

Age / Gender : 31Y/Female
OP Visit No : FCHAOPV114412
Reported on : 20-03-2023 14:38
Specimen : EDTA Blood
Pres Doctor: :

DEPARTMENT OF LABORATORY MEDICINE

TEST NAME	RESULT	BIOLOGICAL REFERENCE INTERVALS	UNITS
BLOOD GROUP AND RH TYPE			
ABO Group	A		
RH	Positive		

End of the report

Results are to be correlated clinically


Lab Technician / Technologist
AC0009


Dr. Gurmeen Garg
M.B.B.S, MD(Pathology)
Pathologist

Patient Name : Ms. RAJSHREE JOSHI
 UHID/MR No. : FCHA.0000178838
 Visit Date : 20-03-2023 08:33
 Sample Collected on : 20-03-2023 08:55
 Ref Doctor : Corporate

Age / Gender : 31Y/Female
 OP Visit No : FCHAOPV114412
 Reported on : 20-03-2023 14:27
 Specimen : Whole Blood (Edta)
 Pres Doctor:

DEPARTMENT OF LABORATORY MEDICINE

TEST NAME	RESULT	BIOLOGICAL REFERENCE INTERVALS	UNITS
GLYCOSYLATED HEMOGLOBIN (HBA1C)			
GLYCOSYLATED HEMOGLOBIN (HBA1C) - WHOLE BLOOD Method: Boronate	5.3	% HBA1C Interpretation of Results < 5.6 % Normal 5.7-6.4 % Pre-diabetes >6.5 % Diabetes * ADA (American Diabetes Association) target for diabetes patients : 7%	%

End of the report

Results are to be correlated clinically


 Lab Technician / Technologist
 AC0009


 Dr. Gurmeen Garg
 M.B.B.S, MD(Pathology)
 Pathologist

Patient Name : Ms. RAJSHREE JOSHI
UHID/MR No. : FCHA.0000178838
Visit Date : 20-03-2023 08:33
Sample Collected on : 20-03-2023 08:55
Ref Doctor : Corporate

Age / Gender : 31Y/Female
OP Visit No : FCHAOPV114412
Reported on : 20-03-2023 14:24
Specimen : Plasma(Fluoride)
Pres Doctor :

DEPARTMENT OF LABORATORY MEDICINE

TEST NAME	RESULT	BIOLOGICAL REFERENCE INTERVALS	UNITS
GLUCOSE - (FASTING)			
FASTING BLOOD GLUCOSE Method: GLUCOSE OXIDASE	106.8*	Normal: 70-100 Pre-Diabetes: 100-125 Diabetes: >=126	mg/dL
LIVER FUNCTION TEST (PACKAGE)			
S.Total Bilirubin Method: Spectrophotometric	0.62	0 - 2.0	mg/dl
S.Direct Bilirubin Method: Spectrophotometric	0.33	0 - 0.4	mg/dl
S.Indirect Bilirubin Method: Spectrophotometric	0.29	0.2 - 0.6	mg/dl
S.SGOT(AST) Method: Spectrophotometric	18.0	Women upto 31 U/L	U/l
S.SGPT(ALT) Method: Spectrophotometric	20.4	Women upto 34 U/L	U/l
S.Alkaline Phosphate Method: Spectrophotometric	82	15 - 59 yrs 42 - 98 U/l	U/l
S.Total Protein Method: Spectrophotometric	8.77*	6 - 8.3	g/dl
S.Albumin Method: Spectrophotometric	4.51	3.5 - 5.2	g/dl
S.Globulin Method: Spectrophotometric	4.26*	2.3 - 3.5	g/dl
S.A/G Ratio Method: Spectrophotometric	1.00*	1.3 - 2	
KFT - RENAL PROFILE-SERUM			
UREA Method: Spectrophotometric	21.0	Women <50 yrs 13 - 40 mg/dl Women >50 yrs 21- 43 mg/dl Men <50 yrs 19 - 45 mg/dl Men >50 yrs 18 - 55 mg/dl	mg/dl
BUN Method: Spectrophotometric	9.81	8.4 - 31.1	mg/dl
Creatinine Method: Spectrophotometric	0.59*	0.6 - 1.1	mg/dl
Uric acid Method: Spectrophotometric	4.7	Female: 2.6 - 6.0	mg/dl
LIPID PROFILE TEST (PACKAGE)			
Cholesterol Method: Cholesterol oxidase	140	Desirable: <200 mg/dL Borderline high: 200-239 mg/dL High: >240mg/dL	mg/dL
Triglycerides Method: Glycerol Phosphate Oxidase	104.8	Desirable: <161 mg/dL Borderline high: 161 - 199 mg/dL	mg/dL

Patient Name : Ms. RAJSHREE JOSHI
 UHID/MR No. : FCHA.0000178838
 Visit Date : 20-03-2023 08:33
 Sample Collected on : 20-03-2023 08:55
 Ref Doctor : Corporate

Age / Gender : 31Y/Female
 OP Visit No : FCHAOPV114412
 Reported on : 20-03-2023 14:24
 Specimen : Plasma(Fluoride)
 Pres Doctor: :

LDL Method: Calculated	67.30	High : 200 - 499 mg/dL Very high: >500 mg/dL	
HDL Method: Calculated	51.7	Desirable : <130 mg/dL Borderline high: 130-159 mg/dL High : >160 mg/dL	mg/dL
Cholesterol:HDL ratio Method: Calculated	2.70	Female 42.0 - 88.0 mg/dl	mg/dL
VLDL Method: Calculated	20.96	Desirable: < 4.0 High: >6	
CALCIUM - SERUM			mg/dl
CALCIUM - SERUM Method: Arsenazo III	8.6	8.6 - 10.3	mg/dL

End of the report

Results are to be correlated clinically


 Lab Technician / Technologist
 AC0009


 Dr. Gurmeen Garg
 M.B.B.S, MD(Pathology)
 Pathologist

Patient Name : Ms. RAJSHREE JOSHI
UHID/MR No. : FCHA.0000178838
Visit Date : 20-03-2023 08:33
Sample Collected on : 20-03-2023 08:55
Ref Doctor : Corporate

Age / Gender : 31Y/Female
OP Visit No : FCHAOPV114412
Reported on : 20-03-2023 17:33
Specimen : Plasma(PP)
Pres Doctor: :

DEPARTMENT OF LABORATORY MEDICINE

TEST NAME	RESULT	BIOLOGICAL REFERENCE INTERVALS	UNITS
GLUCOSE - (POST PRANDIAL) POST PRANDIAL BLOOD GLUCOSE Method: GLUCOSE OXIDASE	74.0	Normal : <140	mg/dL

End of the report

Results are to be correlated clinically


Lab Technician/Technologist
AC0009


Dr. Gurmeen Garg
M.B.B.S, MD(Pathology)
Pathologist

NOT FOR MEDICO LEGAL PURPOSE



Patient Name : Ms. RAJSHREE JOSHI
 UHID/MR No. : FCHA.0000178838
 Visit Date : 20-03-2023 08:33
 Sample Collected on : 20-03-2023 08:55
 Ref Doctor : Corporate

Age / Gender : 31Y/Female
 OP Visit No : FCHAOPV114412
 Reported on : 20-03-2023 14:26
 Specimen : Citrated Blood
 Pres Doctor :

DEPARTMENT OF LABORATORY MEDICINE

TEST NAME	RESULT	BIOLOGICAL REFERENCE INTERVALS	UNITS
ERYTHROCYTE SEDIMENTATION RATE (ESR) ESR-WINTROBE'S Method: MANUAL	25*	0 - 20	mm 1st hour
TEST NAME	RESULT	BIOLOGICAL REFERENCE INTERVALS	UNITS
TSH: THYROID STIMULATING HORMONE - SERUM TSH Method: CLIA	3.10	0.3-4.5 Pregnant women: First trimester: 0.25-4.33 Second trimester: 0.43-6.61 Third trimester: 0.38-6.22 Children: 1-3 years : 0.76-10.0 3-6 years : 0.79-5.54 6-12 years 0.49-5.83 12-18 years : 0.59-6.93	IU/mL
GGTP: GAMMA GLUTAMYL TRANSPEPTIDASE GGTP: GAMMA GLUTAMYL TRANSPEPTIDASE - SERUM Method: IFCC	34.8	9 - 55	U/L
ELECTROLYTES SERUM			
SODIUM Method: ISE	142.6	135 - 150	mmol/L
POTASSIUM Method: ISE	4.25	3.5 - 5.5	mmol/L
CHLORIDE Method: ISE	102.5	98 - 107	mmol/L

End of the report

Results are to be correlated clinically


 Lab Technician / Technologist
 AC0009


 Dr. Gurmeen Garg
 M.B.B.S, MD(Pathology)
 Pathologist

Patient Name	: Ms. RAJSHREE JOSHI	Age / Gender	: 31Y/Female
UHID/MR No.	: FCHA.0000178838	OP Visit No	: FCHAOPV114412
Visit Date	: 20-03-2023 08:33	Reported on	: 20-03-2023 14:29
Sample Collected on	: 20-03-2023 08:55	Specimen	: Urine
Ref Doctor	: Corporate	Pres Doctor:	:

DEPARTMENT OF LABORATORY MEDICINE

URINE ROUTINE EXAMINATION

CLINICAL PATHOLOGY

Tests	Result	Units
URINE ROUTINE MICROSCOPY EXAMINATION		
Colour	: Pale Yellow	
Quantity	: 50	CC
Transparency		
Deposits	: S.Turbid	
	: Absent	
Chemical Examination		
Urine Specific Gravity		
pH	: 1.030	
	: 5.0	
Proteins		
Sugar	: Nil	
Ketone Bodies	: Nil	
Blood	: Negative	
Leucocytes	: Nil	
Bilirubin	: +	
Urobilinogen	: Nil	
Nitrite	: Normal	
	: Nil	
Microscopic Examination		
Pus Cells		
RED BLOOD CELLS	: 3-5	/HPF
Cast	: Nil	/HPF
Crystals	: Nil	/LPF
Epithelial Cells	: Nil	
Bacteria	: 8-10	/HPF
Yeast	: Nil	/HPF
Others	: Nil	/HPF

End of the report

Results are to be correlated clinically


Lab Technician / Technologist
AC0009


Dr. Gurmeen Garg
M.B.B.S, MD(Pathology)
Pathologist

Patient Name : Ms. RAJSHREE JOSHI
Age/Sex : 31 Y/F
Pres Doctor :
Ref.by : Corporate

MR No : FCHA.0000178838
Visit No : FCHAOPV114415
Bill Date : 20-03-2023 08:42
Report Date : 20-03-2023 09:17

X-RAY CHEST - (PA VIEW)

Trachea is central.

Apices are normal.

Lung fields are clear.

Bilateral hila are normal.

Bilateral CP angles are Normal.


Cardiac size is normal .

Both domes of diaphragm are normally placed with normal contours.

Bony cage and visualized soft tissues appear normal.

IMPRESSION:- Normal study.

(Please correlate clinically and with other relevant Investigations.)



Dr Anila Sharma
Consultant Radiologist