

2D ECHOCARDIOGRAPHY REPORT

NAME MR. VIKASH SHARMA
 ACC:- 0071WC000274

AGE/SEX/35/YEARS/M
 DATE : 11/03/2023

OBSERVATIONS BY M- MODE & 2D ECHOCARDIOGRAPHY.

	Ed	Es
LEFT Ventricle		
AO (mm)	28	
IVS (mm)	11	15
L V ID (mm)	38	25
Left Vent Post . Wall Thickness (mm)	11	13
LA (mm)	34	
LVEF	60 %	
Aortic Root Diameter	Normal	
RIGHT Ventricle	Normal	
MITRAL VALVE	Normal	
AROTIC VALVE	Normal	
TRICUSPID VALVE	Normal	
PULMONARY VALVE	Normal	
PERICARDIUM	Normal	
2D STUDY of wall motion		
RIGHT Ventricle	Normal	
LEFT Ventricle	No RWMA	

DOPLER STUDY

MITRAL	Grade 1 DRA
AORTIC	NORMAL
TRICUSPID	NORMAL
PULMONARY	• NORMAL

COLOUR FLOW MAPPING

No Valvular stenosis / Trace Mitral Regurgitation.
Trivial Tricuspid Regurgitation .

CONCLUSION

No Regional wall motion abnormality
Normal cardiac chamber dimension
Normal LV Systolic Function.
Grade 1 DRA
Normal RV Size and function
No Valvular stenosis./Trace Mitral Regurgitation.
Tracel Tricuspid Regurgitation.(PASP 16 mmHg)
No intra cardiac Mass/ clot
IVC collapsed
LVEF-60%

Please Correlate Clinically.

DR. SANDEEP KUMAR
MBBS, PGDCC, CCE
GENERAL PHYSICIAN
CONSULTANT CLINICAL CARDIOLOGY
SRL LIMITED, Sec-16, FAZLKA
Dr. Sandeep Kumar
M.B.B.S., PGDCC
General Physician, Consultant Clinical
Cardiology

Disclaimer:

The science of radiology is based upon interpretation of shadows of normal and abnormal tissue. This is neither complete nor accurate, hence findings should always be interpreted in to the light of clinico-pathological correlation. This a professional opinion, not a diagnosis. Not meant for medico legal purpose.

Patient : MR. VIKAS SHARMA	Age/sex/35/Years/M
Accession No:- 0071WC0000274	Date :11/03/2023

X-RAY CHEST PA VIEW

- ❖ Both lung fields are normal.
- ❖ Both costrophrenic angles are normal.
- ❖ Both domes of diaphragm normal.
- ❖ Both hilar shadow are normal.
- ❖ Cardiac size, is normal.
- ❖ Visualized soft tissues and thoracic cage are normal.

Impression:

Please correlate clinically.

Dr. D.R. CHUGH
(MBBS, DMRD)
SRL LIMITED
SCO-13, Sec.-16, FUDA Market,
Faridabad-121002
Tel. 0129-4179184/85

Dr. D.R. Chugh
(Consultant Radiologist)

Disclaimer:

The science of radiology is based upon interpretation of shadows of normal and abnormal tissue. This is neither complete nor accurate. Hence findings should always be interpreted in to the light of clinico-pathological correlation. This is a professional opinion, not a diagnosis. Not meant for medico-legal purpose.

Patient : MR. VIKAS SHARMA	Age/sex/35/Years/M
Accession No:- 0071WC0000274	Date :11/03/2023

ELECTROCARDIOGRAM

Result	Values	Normal Range
Rate	75	60-100 b/m
Rhythm	sin	Sinus
P Wave	0.11	Width<0.11Sec.Height<3mm
QRS Complex	0.08	<0.10Sec. In duration
T Wave	upright	Upright
U wave	absent	
P R Interval	0.15	0.12-0.20Sec
ST Segment	iso	Isoelectric

IMPRESSION:-

Normal

Please correlate clinically

Dr. MUKUL GOSWAMI
(MBBS) Regn.- 9208
SRL LIMITED
SCO-13, Sec-16 HUDA Market
Faridabad-121002
Tel.: 0129-4179184/85

DR. MUKUL GOSWAMI
CONSULTANT PHYSICIAN

Disclaimer :

The science of cardiology is based upon interpretation of normal and abnormal ECG graph. This is neither complete of accurate, hence findings should always be interpreted in tot he light of clinico-pathological correlation. This a professional opinion, not a diagnosis. Not meant for medico legal purpose.

Measurement Results:

QRS	:	88 ms
QT/QTcB	:	354 / 152 ms
PR	:	112 ms
P	:	796 ms
RR/PP	:	10 / 55 / 20 degrees
P/ORS/T	:	92 / 103 ms
QTd/QTcBD	:	2.3 mV
Sokolow	:	10



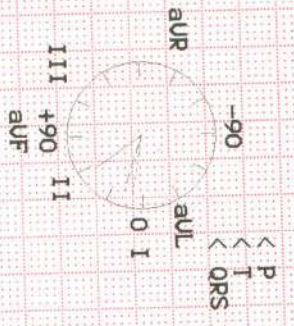

Interpretation:

R/S inversion area between V1 and V2
Probably normal ECG

Unconfirmed report.

