



Metro Hospital & Heart Institute, Haridwar

Health Check-up Certificate

COMPANY..... Medowheel / Bank of Baroda

EMPLOYEE NO..... 15 DEPTT..... BOB DATE..... 25/2/24

NAME..... Sushma Gupta AGE/SEX..... 35/F DOB..... 22/10/88

DESIGNATION..... Housewife MOBILE NO..... 730 9334650

CHEST (INSP)..... X cm. CHEST (EXP)..... X cm. CHEST EXPANSION..... X cm

HEIGHT..... 152.5 cm. WEIGHT..... 55 Kg. BMI..... X

P/R..... 72 per mt. BP..... 118/76 mmHg SIGN OF EMP..... Sushma

EXAMINATION/INVESTIGATIONS

No	Investigations	Room No	Result
<input checked="" type="checkbox"/>	LAB INVESTIGATIONS / <u>case / 25/2</u>	Path Lab	Hb <u>10.8 gm/l</u> TLC <u>11000</u> / DLC <u>74/25/2/2</u>
<input checked="" type="checkbox"/>	BLOOD SUGAR F/PP/RANDOM	Path Lab	F <u>84</u> / PP <u>102</u> / RBS <u>116</u> HbA1c <u>6.0 %</u>
<input checked="" type="checkbox"/>	BLOOD GROUP / HbA1c	Path Lab	<u>B+</u>
<input checked="" type="checkbox"/>	URINE	Path Lab	Alb <u>NIL</u> / Sugar <u>NIL</u>
<input checked="" type="checkbox"/>	STOOL	Path Lab	OBV <u>NIL</u> / Cyst <u>NIL</u>
<input checked="" type="checkbox"/>	X RAY CHEST PA	Radiology	<u>NAD</u>
<input checked="" type="checkbox"/>	ULTRASONOGRAPHY (Whole Abd)	Radiology	<u>Bilateral Renal Calculus</u>
<input checked="" type="checkbox"/>	ECG	Health check up	<u>WNL</u>
<input checked="" type="checkbox"/>	ECHO	Radiology	<u>Normal study</u>
8	TMT	Radiology	
9	PFT	Health check up	
10	AUDIOMETRY	25	
11	ENT EXAM	25	
12	DENTAL EXAMINATION	24	
<input checked="" type="checkbox"/>	ACUITY OF VISION/COLOUR VISION	13	<u>6/6</u> <u>6/6</u> <u>6/6</u> <u>6/6</u> <u>6/6</u> <u>6/6</u> <u>6/6</u> <u>6/6</u> <u>6/6</u> <u>6/6</u>
<input checked="" type="checkbox"/>	EXAMINATION BY PHYSICIAN	23	<u>6/6</u> <u>6/6</u> <u>6/6</u> <u>6/6</u> <u>6/6</u> <u>6/6</u> <u>6/6</u> <u>6/6</u> <u>6/6</u> <u>6/6</u>
<input checked="" type="checkbox"/>	Lipid profile		<u>WNL</u>
<input checked="" type="checkbox"/>	LFT		<u>WNL</u>

Observations - KFT
T2/Tu/TCIT
WNL
WNL
WNL

PAS smear - Negative for Malignancy.
H/O DM, HTN in family.
Adv to consult Surgeon for Renal Calculi

[Signature]

Dr. Anil Kumar, M.B.S., A.P.H., D.H.
Occupational Health Specialist
Reg. No. 2231/KMC



Metro Hospital & Heart Institute, Haridwar

Health Check-up Certificate

COMPANY... Medowheel / Bank of Baroda

EMPLOYEE NO. 1 DEPTT. BOB DATE 25/2/24

NAME Sushma Gupta AGE/SEX 35/F DOB 22/10/88

DESIGNATION Housewife MOBILE NO 730 9334650

CHEST (INSP)... X cm. CHEST (EXP)... X cm. CHEST EXPANSION... X cm

HEIGHT 152.5 cm. WEIGHT 55 Kg. BMI X

P/R 72 per mt. BP 118/76 mmHg SIGN OF EMP Sushma

EXAMINATION/INVESTIGATIONS

No	Investigations	Room No	Result
✓ 1	LAB INVESTIGATIONS <u>crs/25/2</u>	Path Lab	Hb <u>10.8 gm/l</u>
✓ 2	BLOOD SUGAR F/PP/RANDOM	Path Lab	TLC <u>C1700/DLC 74/25/1/2/2</u> F <u>84/PP102/RBS HbA1c 6.0 %</u>
✓ 3	BLOOD GROUP / HbA1c	Path Lab	<u>B+</u>
✓ 4	URINE	Path Lab	<u>Alb NIL / Sugar NIL</u>
✓ 5	STOOL	Path Lab	<u>GBR - NIL / Cyst - NIL</u>
✓ 6	X RAY CHEST PA	Radiology	<u>NAD</u>
✓ 7	ULTRASONOGRAPHY (Whole Abd)	Radiology	<u>Bilateral Renal Calculus</u>
✓ 8	ECG	Health check up	<u>WNL</u>
✓ 9	ECHO	Radiology	<u>Normal study</u>
8	TMT	Radiology	
9	PFT	Health check up	
10	AUDIOMETRY	25	
11	ENT EXAM	25	
12	DENTAL EXAMINATION	24	
✓ 13	ACUITY OF VISION/COLOUR VISION	13	<u>DV 6/6</u> <u>NV 6/6</u> <u>CV (N)</u>
✓ 14	EXAMINATION BY PHYSICIAN	23	<u>DV 6/6</u> <u>NV 6/6</u> <u>CV (N)</u>
✓ 15	Lipid Profile		<u>WNL</u>

Observations - KFT T2/Tu/CSH WNL WNL WNL

PAS smear - Negative for malignancy.
M/O DM, HTN in family.
Adv to consult Surgeon for Renal Calculi

[Signature]



To,

The Coordinator,
Mediwheel (Arcofemi Healthcare Limited)
Helpline number: 011- 41195959

Dear Sir / Madam,

Sub: Annual Health Checkup for the employees of Bank of Baroda

This is to inform you that the following spouse of our employee wishes to avail the facility of Cashless Annual Health Checkup provided by you in terms of our agreement.

PARTICULARS OF HEALTH CHECK UP BENEFICIARY	
NAME	SUSHMA GUPTA
DATE OF BIRTH	22-08-1987
PROPOSED DATE OF HEALTH CHECKUP FOR EMPLOYEE SPOUSE	25-02-2023
BOOKING REFERENCE NO.	22M76481100044198S
SPOUSE DETAILS	
EMPLOYEE NAME	MR. GUPTA PANKAJ KUMAR
EMPLOYEE EC NO.	76481
EMPLOYEE DESIGNATION	BRANCH HEAD
EMPLOYEE PLACE OF WORK	BAZPUR
EMPLOYEE BIRTHDATE	21-11-1981

This letter of approval / recommendation is valid if submitted along with copy of the Bank of Baroda employee id card. This approval is valid from **22-02-2023** till **31-03-2023**. The list of medical tests to be conducted is provided in the annexure to this letter. Please note that the said health checkup is a **cashless facility** as per our tie up arrangement. We request you to attend to the health checkup requirement of our employee's spouse and accord your top priority and best resources in this regard. The EC Number and the booking reference number as given in the above table shall be mentioned in the invoice, invariably.

We solicit your co-operation in this regard.

Yours faithfully,

Sd/-

Chief General Manager
HRM Department
Bank of Baroda

(Note: This is a computer generated letter. No Signature required. For any clarification, please contact Mediwheel (Arcofemi Healthcare Limited))

MS Sushma Gupta
35y/f
25-2-23

UP 69 bpm

Measurement Results:

QRS : 88 ms
 QT/QTcB : 384 / 413 ms
 PR : 112 ms
 P : 92 ms
 RR/PP : 866 / 840 ms
 P/QRS/T : 35/ 70/ 40 degrees
 QTd/QTcBD : 42 / 45 ms
 Sokolow : 1.2 mV
 NK : 10

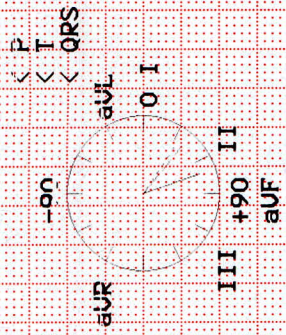

Interpretation:
 short PR Interval
 probably normal ECG



Unconfirmed report

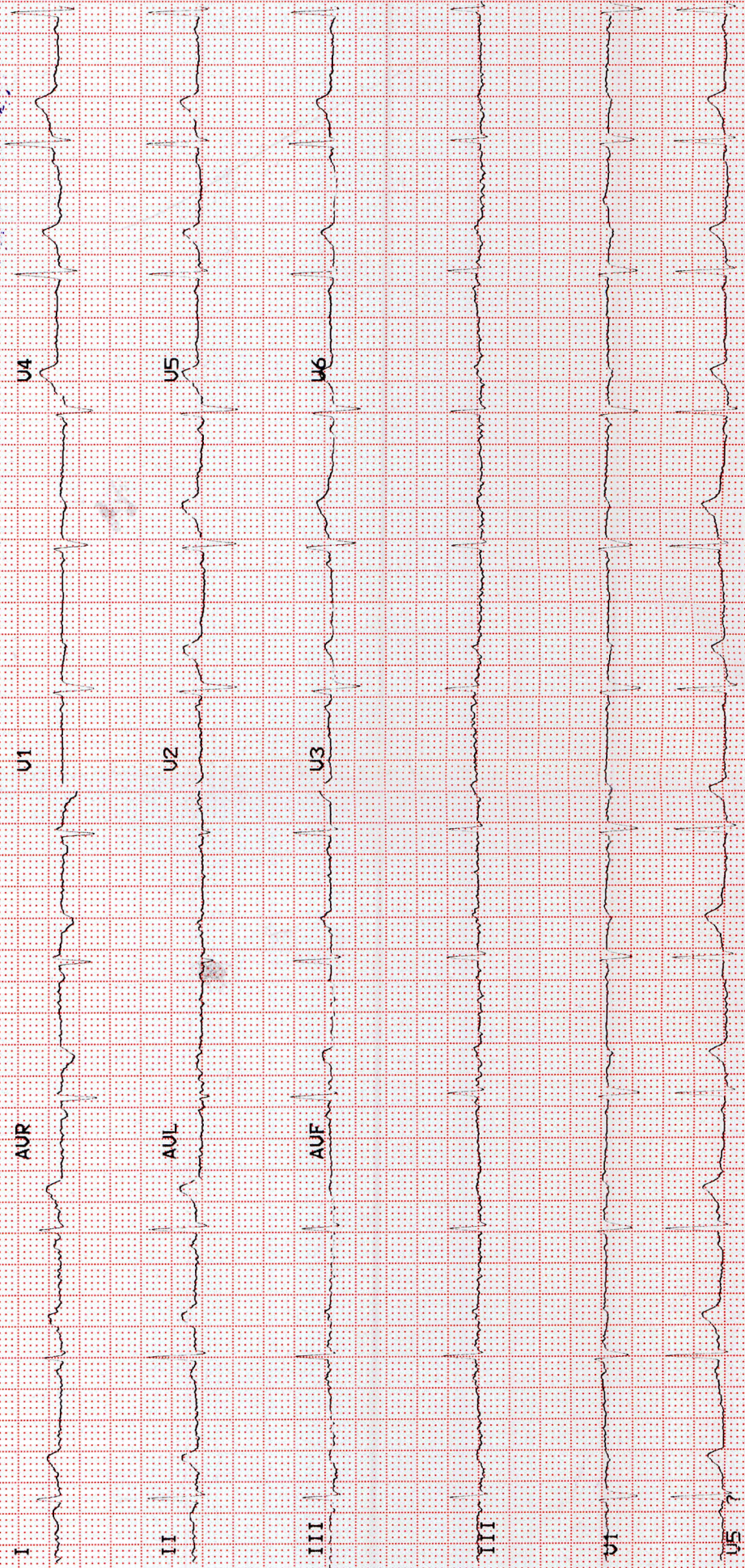

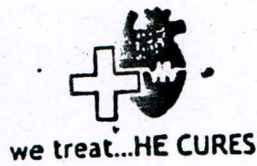

Metro Hospital & Heart Institute

(A unit of Sunhill Hospital Private Limited)

OPD CONSULTATION

Patient Name Mrs. Sushma Gupta Age/Sex 354/f Reg. No.

Doctor's Name Dr. Sushil Kumar

Date 25/2/23 Time 11.00

OPHTHALMIC EXAMINATION

VISION

DISTANCE VISION-

Rt 6/6

Lt 6/6

NEAR VISION-

Rt N/6

Lt N/6

COLOUR VISION

Normal

EYE EXAMINATION

Cornea

Ant Chamber

Pupil

Fundus Examination

Normal

ADVICE-





Pathology Report



METRO PATH LABS

Name : Mrs. Sushma Gupta
 Ref. By : Dr. ANIL SINGH
 IP/OP : OP/202228207
 Sample Date : 25/02/2023
 Reporting Date: 25/02/2023

Age/Sex : 35 Y/F
 (A unit of Sunhill Hospitals Private Limited)
 UHID : 2023003265
 (ISO & NABL Certified)
 Request No. CIN NO. 1034112006PTC156918
 Sample Time : 12:25
 Reporting Time: 20:52

Test	Result	Unit	Bio. Ref. Inter.	Test Method
Biochemistry				
HBIAC	6.0	%	4.5-6.3	
BLOOD SUGAR -FASTING	84.0	mg/dl	70.0-110.0	
BLOOD SUGAR -PP	102.0	mg/dl	70.0-140.0	
LIPID PROFILE				
TOTAL CHOLESTEROL	159.0	mg/dl	00-250.0	
HDL-CHOLESTEROL	45.0	mg/dl	00-50.0	
LDL	92.2	mg/dl	00-150.0	
TRIGLYCERIDES	110.0	md/dl	30-150	
VLDL	22.0	mg/dl	0-50	
CHOL/HDL Ratio	3.5		<4.5	
Hematology				
BLOOD GROUP				
ABO	B		-	
Rh	POSITIVE		-	
ESR	17	mm/hr	20	

*** End of Reports ***

Dr. Vishal Arora
 MBBS, DCP
 (Consultant Pathologist)



Checked By

Note:

1. These reports are mere estimation of values at that particular time and are liable to vary/change in different conditions in different laboratories.
2. The values are to be collaborated with clinical findings by qualified doctor and any alarming and unexpected results should be reported to Lab urgently for recheck and manual typing errors.
3. These reports are not valid for medicolegal purposes and all doctor unsigned reports should be considered provisional only.
4. All card based tests are screening test therefore need confirmation by other alternative test like (PCR, ELISA).

Plot No. F-1, Sector-6A, SIDCUL, Haridwar - 249 403

Emergency : +91 8191902600, Phone : 01334 - 239040 / 42 / 43, Fax : 01334 - 239043

E-mail : metroharidwar@metrohospitals.com, Website: www.metrohospitals.com

Pathology Report



**METRO
PATH LABS**

Name : Mrs. Sushma Gupta
 Ref. By : Dr. ANIL SINGH
 IP/OP : OP/202228207
 Sample Date : 25/02/2023
 Reporting Date: 25/02/2023

Age/Sex : 35 Y/F
 (A Unit of Sunhill Hospitals Private Limited)
 UHID : 2023003265
 Request No. CIN No.: 10321119006PTC156918
 Sample Time : 12:25
 Reporting Time: 20:52

Test	Result	Unit	Bio. Ref. Inter.	Test Method
------	--------	------	------------------	-------------

Biochemistry

LFT (LIVER FUNCTION TEST)

BILIRUBIN INDIRECT	0.30	mg/dl	0.2-0.8	
SGOT	28.0	U/L	10-42	
SGPT	29.0	U/L	10-42	
BIILIRUBIN TOTAL	0.61	mg/dl	0.2-1.0	
ALKALINE PHOSPHATASE	113.0	IU/L	28-111	
BILIRUBIN DIRECT	0.31	mg/dl	0.1-0.4	
TOTAL PROTEIN	6.4	gm/dl	6.4-8.2	
ALBUMIN	3.4	g/dl	3.5-5.0	
GLOBULIN	3.0	gm/dl	2.0-4.0	
AG RATIO	1.1	-	-	

KFT (KIDNEY FUNCTION TEST)

UREA	21.9	mg/dl	15-45	
SODIUM	139.0	mmol/L	135-155	
CREATININE	0.60	mg/dl	0.6-1.3	
URIC ACID	5.4	mg/dl	3.0-7.6	
BUN	10.4	mg/dl	05-20	
POTASSIUM	5.1	mmol/L	3.5-5.5	
CALCIUM	8.6	mg/dl	8.5-10.5	

Serology & Immunology

THYROID PROFILE

T3	2.14	nmol/L	1.70-3.10	
T4	6.19	µg/dl	5.95-15.4	
TSH	3.20	µIU/L	0.46-4.68	

*** End of Reports ***

Dr. Vishal Arora
 MBBS, DCP
 (Consultant Pathologist)



Note:

1. These reports are mere estimation of values at that particular time and are liable to vary/change in different conditions in different laboratories.
2. The values are to be collaborated with clinical findings by qualified doctor and any alarming and unexpected results should be reported to Lab urgently for recheck and manual typing errors.
3. These reports are not valid for medicolegal purposes and all doctor unsigned reports should be considered provisional only.
4. All card based tests are screening test therefore need confirmation by other alternative test like (PCR, ELISA).

Plot No. F-1, Sector-6A, SIDCUL, Haridwar - 249 403
 Emergency : +91 8191902600, Phone : 01334 - 239040 / 42 / 43, Fax : 01334 - 239043
 E-mail : metroharidwar@metrohospitals.com, Website: www.metrohospitals.com

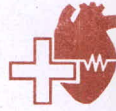

2D ECHOCARDIOGRAPHY

Name:	Mrs. Sushma Gupta	UHID No:	2023002265
Age/Sex:	35Y/F	Ward:	OPD
Referred by:	Dr. Anil Singh	Date:	25/02/2023

ACOUSTIC WINDOW: Normal

MEASUREMENTS AND CALCULATIONS

Measurements	Observed Value	Reference Value
IVS (ED)	0.9	(0.6 – 1.1 cm)
LVPW (ED)	0.8	(0.6 – 1.1 cm)
LVID (ED)	3.7	Male (3.7 – 5.5 cm) Female (3.7 – 5.2 cm)
Aortic root diameter	2.5	(2.0 – 3.7 cm)
LA dimension	2.5	Male (1.9 – 4.0 cm) Female (1.7 – 3.8 cm)
LV EF	60%	(55 – 75%)

MORPHOLOGICAL DATA

Mitral valve	Normal	Right Atrium	Normal
Aortic valve	Normal	Right Ventricle	Normal
Tricuspid valve	Normal	PA	Normal
Pulmonary valve	Normal	IVS	Intact
		IAS	Intact

DOPPLER STUDY

Valve	Regurges	Velocities (cm/s)	Gradients (mmHg)
Mitral	Trace	E – 79, A – 61, E/A>1	
Aortic	Nil	Vel – 146	
Tricuspid	Trace	Vel – 238	PASP – 27
Pulmonary	Nil	Vel – 108	

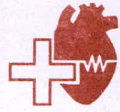

METRO

HOSPITAL & HEART INSTITUTE

(A unit of Sunhill Hospitals Private Limited)

(NABH & ISO 9001: 2008 Certified)

FINAL IMPRESSION

- Normal Acoustic Window
- Normal Chambers Dimensions
- No RWMA
- LVEF~60%
- No LVDD
- Trace MR, Trace TR, PASP 27 mmHg
- No pericardial effusion
- No Intracardiac clot



Dr. Krishna CK

MD, DNB (Medicine), DNB (Cardiology)
Consultant Interventional Cardiology
UKMC Reg. No: 12883

Dr. Ajit Kumar

MBBS, PGDCC
Associate Consultant, Cardiology
UKMC Reg. No: 7569

(Note: This document is not for medico-legal purpose)

Plot No. F-1, Sector-6A, SIDCUL, Haridwar - 249 403

Emergency : +91 8191902600, Phone : 01334 - 239040 / 42 / 43, Fax : 01334 - 239043

E-mail : metroharidwar@metrohospitals.com, Website: www.metrohospitals.com

Regd. Office : 21, Community Center, Preet Vihar, New Delhi-110092

CIN No.: U33201DL2006PTC156918

MHHI/CL/0115/Rev. No. 01

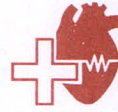

METRO

HOSPITAL & HEART INSTITUTE

(A unit of Sunhill Hospitals Private Limited)

(NABH & ISO 9001: 2008 Certified)

Radiology Investigation Report

Name : Mrs. Sushma Gupta
Ref. By : Dr. ANIL SINGH
IP/OP : OP/202228207
Date : 25/02/2023

Age/Sex : 35 Y/F
UHID NO : 2023003265
Request No : 70221183

USG WHOLE ABDOMEN

The diaphragm is normal in contour & respiratory excursion. There is no ascitis or lymph node mass.

Liver is normal in shape, outline & echotexture. No focal lesion of abnormal ecogenecity is seen. Intrahepat biliary radicles are not dilated. Portal vein & portal venous radicles are normal.

Gall bladder is well distended, its outlines are smooth & its wall are not thick. No calculus /mass lesion is see in its lumen. Common bile duct is normal in course & caliber. No calculus is seen in its lumen.

Spleen & pancreas appears normal in shape, size, outline & echotexture.

Both the kidneys are normal in shape, size, outline & echotexture. Renal parenchymal thickness is norma Corticomedullary junction is defined & is normal. There is no hydronephrosis. **There are B/L renal calculu measuring approx 3.6 mm seen in right kidney and 4.4 mm seen in left kidney.**

Urinary bladder is normal in contour & capacity. Bladder wall is not thick. No pathological filling defect / vesic: calculus is seen in bladder. Ureterovesical junctions appear normal.

Uterus is normal in size shape, outline & echotexture. Myometrial & endometrial echoes are normal. No uterin mass is seen. Both the ovaries appear normal. There is no free fluid seen in cul de sac.

IMPRESSION : B/L renal calculus.



DR. PRAKASH CHANDRA PANDEY
 MBBS, DMRD
 CONSULTANT RADIOLOGIST

Note:

- (1) Not Valid for medical-legal purposes.
- (2) This is a professional opinion based on imaging finding and not the diagnosis.
- (3) In case of any discrepancy due to machine error or typing error, please get it rectified immediately.

Plot No. F-1, Sector-6A, SIDCUL, Haridwar - 249 403

Emergency : +91 8191902600, Phone : 01334 - 239040 / 42 / 43, Fax : 01334 - 239043

E-mail : metroharidwar@metrohospitals.com, Website: www.metrohospitals.com

Regd. Office : 21, Community Center, Preet Vihar, New Delhi-110092

CIN No.: U33201DL2006PTC156918

MHHI/CL/0115/Rev. No. 01

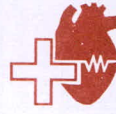**METRO****HOSPITAL & HEART INSTITUTE**

(A unit of Sunhill Hospitals Private Limited)

(NABH & ISO 9001: 2008 Certified)

Radiology Investigation Report

Name : Mrs. Sushma Gupta
Ref. By : Dr. ANIL SINGH
IP/OP : OP/202228207
Date : 25/02/2023

Age/Sex : 35 Y/F
UHID NO : 2023003265
Request No : 70221183

X-RAY CHEST PA View

Trachea is central.

Bilateral hila are normal in size & density.

Cardiac silhouette is normal.

Bilateral lung fields are clear.

Bilateral Costophrenic angles are normal.

Bilateral domes of diaphragm are normal in position & contour.

Bones and soft tissues are normal.

IMPRESSION : Normal skiagram



DR. PRAKASH CHANDRA PANDEY
MBBS, DMRD
CONSULTANT RADIOLOGIST

Note:

- (1) Not Valid for medical-legal purposes.
- (2) This is a professional opinion based on imaging finding and not the diagnosis.
- (3) In case of any discrepancy due to machine error or typing error, please get it rectified immediately.

Plot No. F-1, Sector-6A, SIDCUL, Haridwar - 249 403

Emergency : +91 8191902600, Phone : 01334 - 239040 / 42 / 43, Fax : 01334 - 239043

E-mail : metroharidwar@metrohospitals.com, Website: www.metrohospitals.com

Regd. Office : 21, Community Center, Preet Vihar, New Delhi-110092

CIN No.: U33201DL2006PTC156918

27-Feb-23 11:36 AM

MHHI/CL/0115/Rev. No. 01

Pathology Report



METRO PATH LABS

Name : Mrs. Sushma Gupta
 Ref. By : Dr. ANIL SINGH
 IP/OP : OP/202228207
 Sample Date : 25/02/2023
 Reporting Date: 25/02/2023

Age/Sex : 35 Y/F
 (A unit of Sunhill Hospitals Private Limited)
 UHD : 2023003263
 (ISO & NABH Certified)
 Request No. CIN 1034120112006PTC156918
 Sample Time : 12:25
 Reporting Time: 20:52

Test	Result	Unit	Bio. Ref. Inter.	Test Method
------	--------	------	------------------	-------------

Stool Examination

STOOL ROUTINE EXAMINATION

MACROSCOPIC EXAMINATION

COLOUR	YELLOWISH	-NA		
CONSISTENCY	SEMI SOLID	-NA		
BLOOD	ABSENT	-NIL		
MUCUS	NIL	-NIL		

MICROSCOPIC EXAMINATION

PUS CELLS	0-1	-NIL		
RBC	NIL	-NIL		
VEGETABLE CELLS	NIL	-NIL		
OVA	NIL	-NIL		
CYSTS	NIL	-NIL		
OTHERS	NIL	-NIL		

*** End of Reports ***

Dr. Vishal Arora
 MBBS, DCP
 (Consultant Pathologist)



Note:

1. These reports are mere estimation of values at that particular time and are liable to vary/change in different conditions in different laboratories.
2. The values are to be collaborated with clinical findings by qualified doctor and any alarming and unexpected results should be reported to Lab urgently for recheck and manual typing errors.
3. These reports are not valid for medicolegal purposes and all doctor unsigned reports should be considered provisional only.
4. All card based tests are screening test therefore need confirmation by other alternative test like (PCR, ELISA).

Plot No. F-1, Sector-6A, SIDCUL, Haridwar - 249 403

Emergency : +91 8191902600, Phone : 01334 - 239040 / 42 / 43, Fax : 01334 - 239043

E-mail : metroharidwar@metrohospitals.com, Website: www.metrohospitals.com

Regd. Office : 21, Community Center, Preet Vihar, New Delhi-110092

MHHI/CL/0115/Rev. No. 01

MHHI/CL/0116/Rev. No. 01

Pathology Report

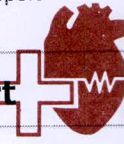

METRO PATH LABS

Name : Mrs. Sushma Gupta
 Ref. By : Dr. ANIL SINGH
 IP/OP : OP/202228207
 Sample Date : 25/02/2023
 Reporting Date: 25/02/2023

Age/Sex : 35 Y/F
 (A Unit of Sunhill Hospitals Private Limited)
 UHID : 2023003265
 Request No. : 0341304
 Sample Time : 12:25
 Reporting Time: 20:52

Test	Result	Unit	Bio. Ref. Inter.	Test Method
------	--------	------	------------------	-------------

Urine Examination

URINE SUGAR NIL

URINE ROUTINE ANALYSIS

PHYSICAL EXAMINATION

COLOUR PALE YELLOW -

TRANSPARENCY CLEAR -

S. GRAVITY 1.020 -

CHEMICAL EXAMINATION

ALBUMIN NIL -

SUGAR NIL -

pH 6.0 -

BLOOD NIL -

KETONE NIL -

MICROSCOPIC EXAMINATION

PUS CELLS 1-2 -

EPITHELIAL CELLS 2-3 -

RBC NIL -

CRYSTALS NIL -

CAST NIL -

BACTERIA NIL -

AMORPHOUS PHOSPHATE NIL -

AMORPHOUS URATES NIL -

*** End of Reports ***

Dr. Vishal Arora
 MBBS, DCP
 (Consultant Pathologist)



Note:

1. These reports are mere estimation of values at that particular time and are liable to vary/change in different conditions in different laboratories.
2. The values are to be collaborated with clinical findings by qualified doctor and any alarming and unexpected results should be reported to Lab urgently for recheck and manual typing errors.
3. These reports are not valid for medicolegal purposes and all doctor unsigned reports should be considered provisional only.
4. All card based tests are screening test therefore need confirmation by other alternative test like (PCR, ELISA).

Plot No. F-1, Sector-6A, SIDCUL, Haridwar - 249 403

Emergency : +91 8191902600, Phone : 01334 - 239040 / 42 / 43, Fax : 01334 - 239043

E-mail : metroharidwar@metrohospitals.com, Website: www.metrohospitals.com

Pathology Report



METRO PATH LABS

Name : Mrs. Sushma Gupta
 Ref. By : Dr. ANIL SINGH
 IP/OP : OP/202228207
 Sample Date : 25/02/2023
 Reporting Date: 25/02/2023

Age/Sex : 35 Y/F
 UHID : 2023003205
 Request No. : 1034832026
 Sample Time : 12:25
 Reporting Time : 20:52

(A unit of Sunhill Hospitals Private Limited)
 (ISO & NABH Certified)
 CIN No. U30822UP2006PTC156918

Test	Result	Unit	Bio. Ref. Inter. Test Method
------	--------	------	------------------------------

Hematology

CBC (COMPLETE BLOOD COUNT/HAEMOGRAM)

HB	10.8	gm/dl	F - 11.5-15
TLC	4190	/cumm	4000-11000
DLC (WBC DIFFERENTIAL)			
NEUTROPHILS	74	%	45-75
LYMPHOCYTES	22	%	25-45
EOSINOPHILS	02	%	1-6
MONOCYTES	02	%	2-8
BASOPHILS	00	%	<<2
RBC	3.88	million	3.5-5.5
PCV	37.2	%	36-52
MCV	84.7	fL	80-100
MCH	24.5	PG	27-32
MCHC	29.0	gm/dl	31-37
PLATELET COUNT	1.73	lakh/cumm	1.5-4.5
RDW	14.5	%	11.5-15

*** End of Reports ***

Dr. Vishal Arora
 MBBS, DCP
 (Consultant Pathologist)



Note:

1. These reports are mere estimation of values at that particular time and are liable to vary/change in different conditions in different laboratories.
2. The values are to be collaborated with clinical findings by qualified doctor and any alarming and unexpected results should be reported to Lab urgently for recheck and manual typing errors.
3. These reports are not valid for medicolegal purposes and all doctor unsigned reports should be considered provisional only.
4. All card based tests are screening test therefore need confirmation by other alternative test like (PCR, ELISA).

Plot No. F-1, Sector-6A, SIDCUL, Haridwar - 249 403

Emergency : +91 8191902600, Phone : 01334 - 239040 / 42 / 43, Fax : 01334 - 239043

E-mail : metroharidwar@metrohospitals.com, Website: www.metrohospitals.com

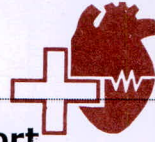

METRO PATH LABS

Pathology Report

(A unit of Sunhill Hospitals Private Limited)

Name : Mrs. Sushma Gupta
 Ref. By : Dr. ANIL SINGH
 IP/OP : OP/202228207
 Sample Date : 25/02/2023
 Reporting Date: 25/02/2023

Age/Sex : 35 Y/F (ISO & NABH Certified)
 UHID : 2023003265
 Request No. : 10341194
 Sample Time : 12:25
 Reporting Time: 20:52

Test	Result	Unit	Bio. Ref. Inter.	Test Method
------	--------	------	------------------	-------------

Cytology

PAP SMEAR


Smear are cellular and predominantly shows superficial and intermediate squamous epithelial cells and few parabasal cell.

Background shows RBC and few polymorphonuclear inflammatory cells.

No fungus, parasite, granuloma or atypical cell seen.

Imp:-PAP smear are negative for interaepithelial cell lesion or malignancy.

*** End of Reports ***


 Dr. Vishal Arora
 MBBS, DCP
 (Consultant Pathologist)



Checked By

Note:

1. These reports are mere estimation of values at that particular time and are liable to vary/change in different conditions in different laboratories.
2. The values are to be collaborated with clinical findings by qualified doctor and any alarming and unexpected results should be reported to Lab urgently for recheck and manual typing errors.
3. These reports are not valid for medicolegal purposes and all doctor unsigned reports should be considered provisional only.
4. All card based tests are screening test therefore need confirmation by other alternative test like (PCR, ELISA).

Plot No. F-1, Sector-6A, SIDCUL, Haridwar - 249 403

Emergency : +91 8191902600, Phone : 01334 - 239040 / 42 / 43, Fax : 01334 - 239043

E-mail : metroharidwar@metrohospitals.com, Website: www.metrohospitals.com