

PATIENT NAME:- KAVERI SATPUTE

AGE/SEX- 32 YRS / F

DATE :-14/04/2023

REF:- MEDIWHEEL HEALTH-CHECK UP

Normal LV Size & Function

No regional wall motion abnormality.

Normal LV & RV systolic function. LVEF-60%.

No S/o Diastolic Dysfunction.

Left atrium is normal.

Normal RA and RV size and shape.

Normal RV systolic function.

PASP - 20mmHg

No Pulmonary Hypertension.

IVC Collapsing with respiration. No Clot/Vegetation.

IVS and IAS are intact.

Normal pericardium. No effusion.

IMPRESSION:- Good LV Function with LVEF- 60%

DR. RAHUL SHEWALE

M.D. (Medicine)

D.M. (Cardiology)

Consultant Cardiologist

Regd. No. 2910041390

Opp. Bytco College, Nashik-Pune Road, Nashik Road, Nashik 422101.

Phone : 0253 2994030 / 9112291199. Email - Info.magnumphospital@gmail.com

NAME: MRS. KAVERI SATPUTE	DATE: 14/04/2023
AGE/ SEX: 32 YEARS/ FEMALE	REFERRED BY: HEALTH CHECKUP

ULTRASOUND ABDOMEN & PELVIS

Clinical profile- Health checkup

Liver: Normal in size (13.9 cm), shape and shows normal echotexture. No evidence of any space occupying lesion seen. Intrahepatic biliary radicals are not dilated. Portal vein is normal in caliber.

Gallbladder: GB is partially distended and appears normal with no calculi within. No wall thickening/pericholecystic fluid collection seen. CBD is normal in caliber.

Pancreas: Visualized in its entire extent and appears normal in bulk & echotexture.

Spleen: Appears normal in size (9.5 cm), shape and echotexture. No calcification or mass is seen.

Kidneys: Right kidney – 10.6 x 4.4 cm. Left kidney – 10.4 x 5.1 cm.

Both kidneys are normal in size, shape, positions and echotexture. Bilateral corticomedullary differentiation appears normal. No hydronephrosis seen. No evidence of any calculus or mass lesion seen.

Urinary Bladder: is well distended. No evidence of calculus/ wall thickening noted.

Uterus measures 7.8 x 5 x 3 cm appears normal in size, shape and echotexture. Endometrium appears normal measuring 2 mm. No evidence of adnexal abnormality.

Right ovary measures :- 1.8 x 2.9 x 2.3 cm (around 5.6 mm)

Left ovary measures :- 2.3 x 1.7 x 2.4 cm (around 5.3 mm)

Bilateral ovaries appear normal in size, shape and echotexture.

Free fluid: No evidence of any free fluid in peritoneal cavity.

IMPRESSION:

No significant abnormality seen.

Clinical correlation is suggested.

DR TRIPTI PAREEK
(DNB RADIODIAGNOSIS)

Opp. Bytco College, Nashik-Pune Road, Nashik Road, Nashik 422101.

Phone : 0253 2994030 / 9112291199. Email - info.magnumhospital@gmail.com

**MAGNUM MULTISPECIALITY HOSPITAL
NASIK ROAD, NASHIK**

Name SATPUTE, KAVERI

Sex Female

Age 32

Date 14/04/2023



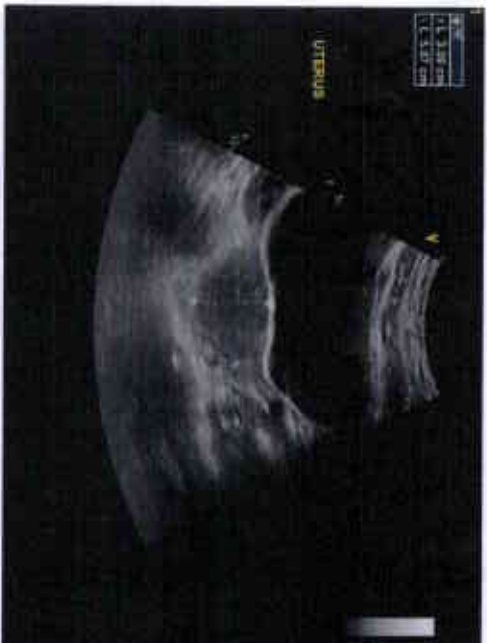

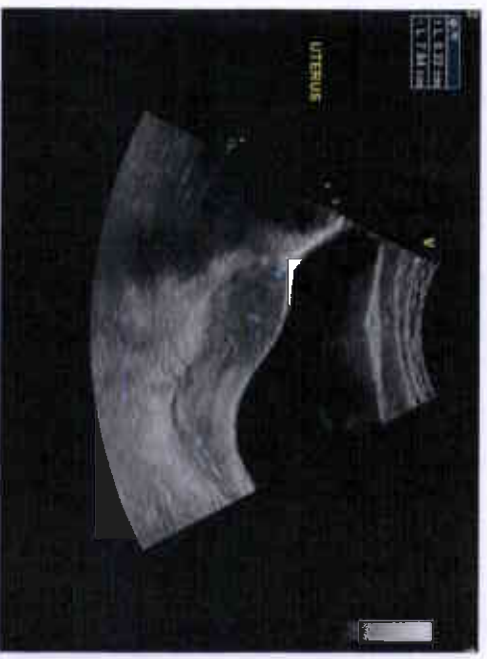

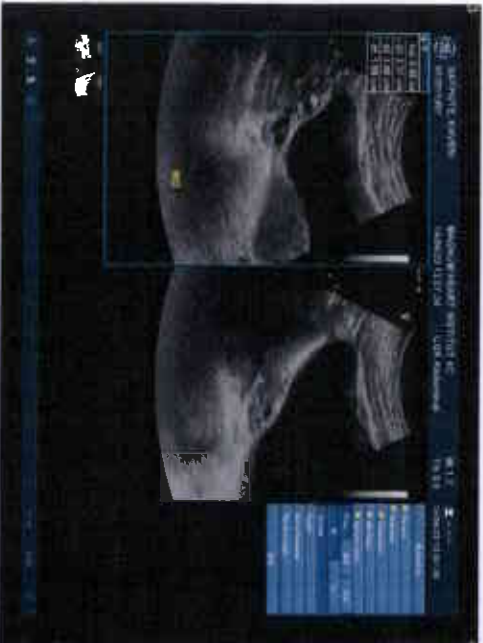

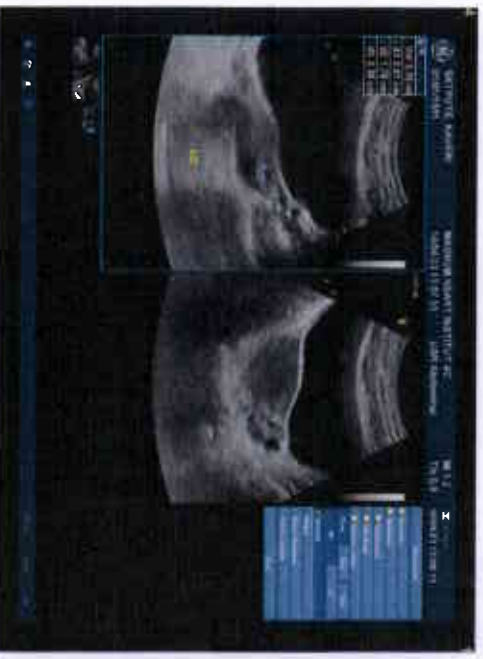

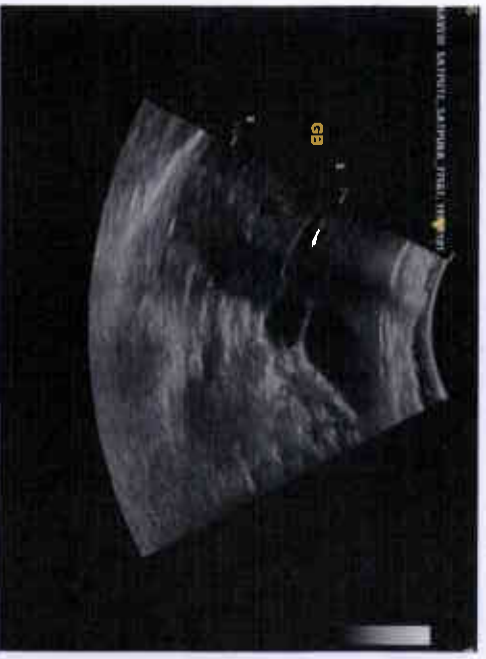

**MAGNUM MULTISPECIALITY HOSPITAL
NASIK ROAD, NASHIK**

Name SATPUTE, KAVERI

Sex Female

Age 32

Date 14/04/2023



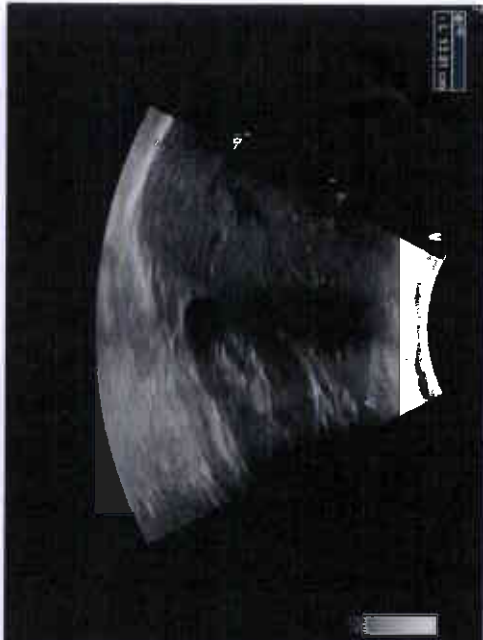

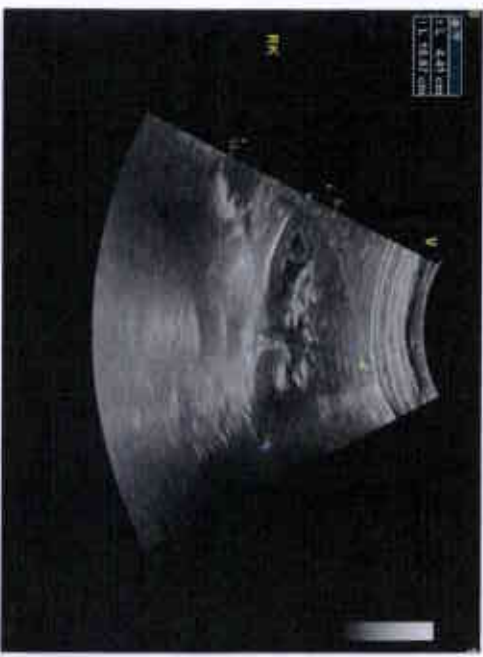

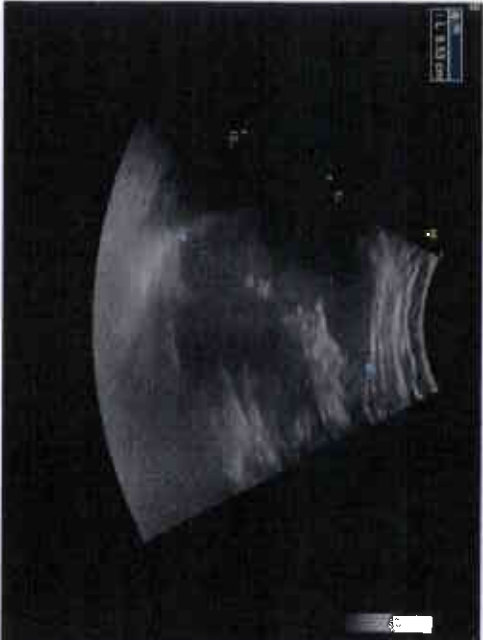

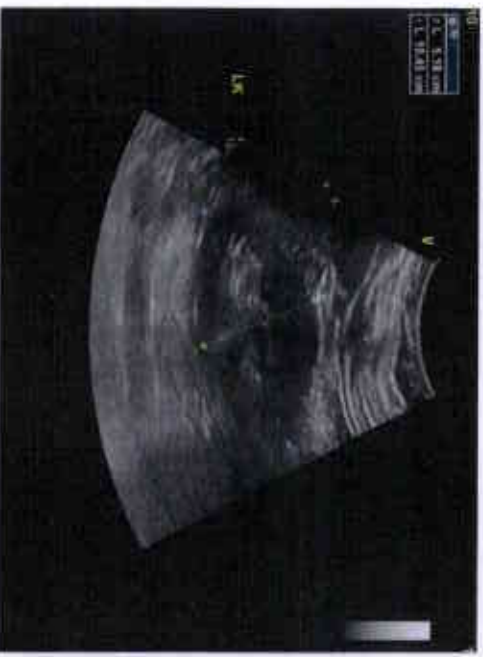

NAME: MRS. KAVERI SATPUTE	DATE: 14/04/2023
AGE/ SEX: 32 YEARS / FEMALE	REFERRED BY: HEALTH CHECKUP

XRAY CHEST PA (VIEW)

Both the lungs are clear and do not show any obvious focal lesion.

Bilateral costo-phrenic and cardio-phrenic angles appear clear.

There is no evidence of pleural effusion or pneumothorax on either side.

Both the hilum appear normal.

Domtes of diaphragm have normal contours and positions.

Visualised bones and soft tissues reveal no abnormality.

CONCLUSION:

- No significant abnormality is seen.

Advise clinical correlation.


DR TRIPTI PAREEK
(DNB RADIOLOGIST)