




Thanks for booking the following Health Check up.

Booking D
Health Che
Name
Health Che
Name of
Diagnostic
Address of
Diagnostic
Appointmen
Preferred Tit

भारत सरकार
GOVERNMENT OF INDIA

 कामिनी देवी
Kamini Devi
जन्म तिथि/ DOB: 20/08/1990
महिला / FEMALE

2844 3958 3586

आधार-आम आदमी का अधिकार

Member Information

Booked Member	Age	Gender	Cost(In INR)
---------------	-----	--------	--------------

Kamini Singh



Age / Gender: 30/Male
Patient ID: CDCA0139362122
Patient Name: Mr.KAMINI DEVI

Date and Time: 1st Aug 21 11:44 AM



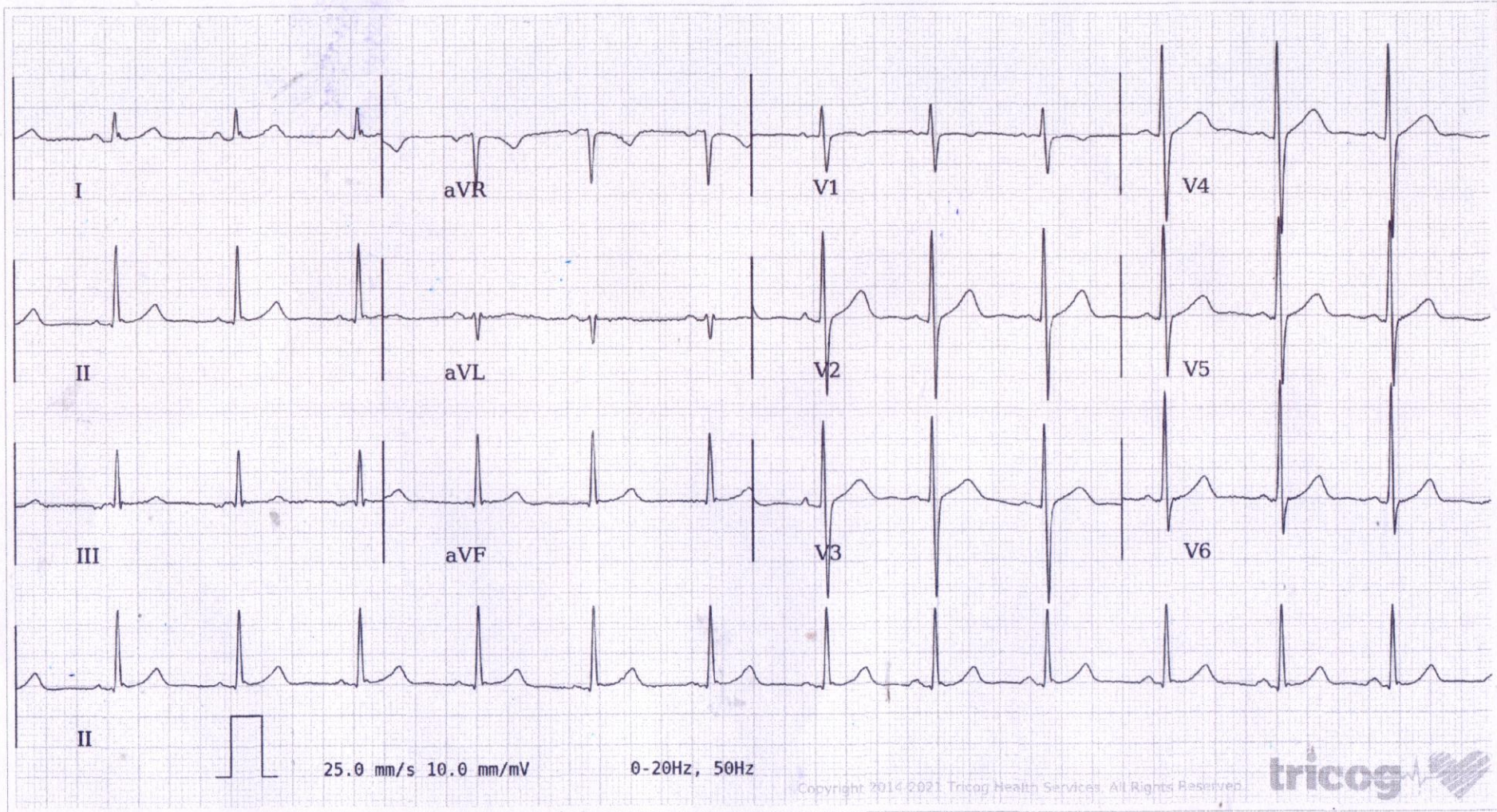

AR: 80 bpm VR: 80 bpm QRSD: 90 ms QT: 380 ms QTc: 438 ms PRI: 130 ms P-R-T: 32° 69° 47°

ECG Within Normal Limits: Sinus Rhythm, Normal Axis. Please correlate clinically.

AUTHORIZED BY

Dr. Charit
MD, DM: Cardiology

REPORTED BY

Dr Velmurugan. J