



LETTER OF APPROVAL / RECOMMENDATION

To,

The Coordinator,
Mediwheel (Arcofemi Healthcare Limited)
Helpline number: 011- 41195959

Dear Sir / Madam,

Sub: Annual Health Checkup for the employees of Bank of Baroda

This is to inform you that the following employee wishes to avail the facility of Cashless Annual Health Checkup provided by you in terms of our agreement.

PARTICULARS	EMPLOYEE DETAILS
NAME	MS. JOGADIA BHARTI JATIN
EC NO.	165316
DESIGNATION	CREDIT
PLACE OF WORK	AHMEDABAD,ANAND BAGH COLONY
BIRTHDATE	02-03-1981
PROPOSED DATE OF HEALTH CHECKUP	12-03-2022
BOOKING REFERENCE NO.	21M165316100013368E

This letter of approval / recommendation is valid if submitted along with copy of the Bank of Baroda employee id card. This approval is valid from **03-03-2022** till **31-03-2022**. The list of medical tests to be conducted is provided in the annexure to this letter. Please note that the said health checkup is a **cashless facility** as per our tie up arrangement. We request you to attend to the health checkup requirement of our employee and accord your top priority and best resources in this regard. The EC Number and the booking reference number as given in the above table shall be mentioned in the invoice, invariably.

We solicit your co-operation in this regard.

Yours faithfully,

Sd/-

Chief General Manager
HRM Department
Bank of Baroda



(Note: This is a computer generated letter. No Signature required. For any clarification, please contact Mediwheel (Arcofemi Healthcare Limited))

12275

अम - बैंक ऑफ बड़ोदा | NOW - BANK OF BARODA

DENA BANK
(A Government of India Enterprise)

नाम / Name : BHARTI JATIN JOGADIA
 DOB / जन्म तिथि : 02/03/1981
 पिता का नाम / *
 Father's Name : NAGJIBHAI VALA
 पी.आर.ए.एन. /
 PRAWEMPY/P.F.NO : 0009221
 रक्त समूह / BG : O+ve
 जारी करने की तिथि / Date Of Issue : 06/10/2018

कार्यवाही के हस्ताक्षर
 Signature of Staff

जातिवत प्रधिकारी के हस्ताक्षर
 Signature of Issuing Authority

Age - 42

B. Jogadia

9328129559



Dr. Jinesh M. Shah
 DNB (Medicine) FCCS (USA)
 Reg. No.: G-20693

Patient's name : BHARTI JATIN JAGADIA	Age/Sex : 42 Years/Female
Referred by : Self	Reg. No : 7732
Date : 12/03/2022	Mobile : 9328129559
Patient's Id : BJ40	Ref ID. :

Fitness Certificate

GENERAL EXAMINATION

Height (cms) : 151

Weight (kgs) : 51.4

Blood Pressure : 116/74mmHg

Pulse :63 /Min

No Clubbing/Cynosis/Pallor/Pedel Oedem

Systemic Examination:

Cardio vascular System - S1,S2 Normal, No Murmur

Respiratory system - AEBE

Central Nervous System - No FND

Abdomen - Soft, Non Tender, No Organomegaly

----- End of Report -----

This is an electronically authenticated report.
Note:((LL-Very Low, L-Low, HH-Very High)


Dr Jinen M Shah
DNB (Medicine)FCCS (USA)

Approved On : 12/03/2022 5:02:00 PM
Generated On : 12/03/2022 17:33



'B' Block, Mondeal Business Park, Near Gurudwara, Bodakdev, S.C. Highway, Ahmedabad-380054, Gujarat.

Patient's name : BHARTI JATIN JAGADIA Age/Sex : 42 Years/Female
 Referred by : Self Reg. No : 7732
 Date : 12/03/2022 Mobile : 9328129559
 Patient's Id : BJ40 Ref ID. :

HEMOGRAM REPORT

Performed on 5-Part Fully Auto Hematology Analyzer SIEMENS ADVIA 2120i)

Test	Result	Unit	Biological Reference Interval
Sample Type:	EDTA		
Haemoglobin:	10.9	gm/dL	12.5 - 16.0
Total WBC Count:	5560	/microlitre	4000 - 10500
Platelets Count:	403000	/microlitre	1,50,000 - 4,50,000
Differential Count:			
Neutrophils:	60	%	40-80
Lymphocytes:	30	%	20-40
Eosinophils:	04	%	Upto 6
Monocytes:	06	%	2-10
Basophils:	00	%	<1-2
RBC indices:			
RBC Count:	4.77	*10 ⁶ /microL	3.8 - 4.8
HCT:	34.9	%	36 - 46
MCV:	73.2	fL	83 - 101
MCH:	22.9	pg	27-32
MCHC:	31.2	%	31.5-34.5
RDW:	15.9	%	11.6 - 14.0
Erythrocytes Sedimentation Rate(ESR): (By AUTO ESR-10, USA)			
ESR 1st Hr:	08	mm	2 - 20 mm in 1Hr.
Thick Smear Preparation:			
Haemoparasite:	Malarial parasites are not seen.		
Peripheral Smear Examination:			
RBCs:	Mild Microcytic & Hypochromic.		
Platelet:	Platelet adequate & normal on smear.		

End of Report

Dr. KEYUR Patel
M.B.DCP

This is an electronically authenticated report.
 Note:((LL-Very Low, L-Low, HH-Very High)

Approved On : 12/03/2022 18:37:00
 Generated On : 14/03/2022 12:23



'B' Block, Mondeal Business Park, Near Gurudwara, Bodakdev, S.G. Highway, Ahmedabad-380054, Gujarat.

Patient's name : BHARTI JATIN JAGADIA Age/Sex : 42 Years/Female
 Referred by : Self Reg. No : 7732
 Date : 12/03/2022 Mobile : 9328129559
 Patient's Id : BJ40 Ref ID. :

LIPID PROFILE

(Performed on Semi Auto Chemistry Analyzer BeneSphera)

Test	Result	Unit	Biological Reference Interval
Sample Type: Fasting Serum			
S.Cholesterol (Oxidase Peroxidase)	158	mg/dL	< 200 Desirable 200-239 Boderline High > 240 High
S.HDLC (Direct) (Phosphotungsstic Acid)	63.7	mg/dL	< 40 Low > 60 High
S.Triglyceride (GPO-POD)	25.3	mg/dL	< 150 mg/dl Normal 150-199 Boderline High 200-499 High > 500 Very High
S.VLDL (Calculated)	5.06	mg/dL	10-40 Normal
S.LDLC (Calculated)	89.24	mg/dL	< 100 Optimal 100-129 Near to above optimal 130-159 Boderline high 160-189 High >190 Very High
S.Cholesterol / HDLC Ratio (Calculated)	2.48		< 4 Normal 4-6 Borderline 6-8 Risklevel > 8 High Risk
S.LDLC / HDLC Ratio (Calculated)	1.4		< 3 Normal 3-4 Borderline 4-6 Risk Level > 6 High Risk
Cholesterol / HDLC Ratio (Calculated)	2.48		< 3.5 Normal
Triglyceride / HDLC Ratio (Calculated)	0.4		< 2 Normal > 4 Risk Level > 6 High Risk
Non HDLC (Calculated)	94.3		< 130 Normal 130 - 159 Near Normal 160 - 189 Borderline 190 - 219 Risklevel > 220 High Risk

End of Report

Dr. KEYUR Patel
M.B.DCP

This is an electronically authenticated report.
Note:((LL-Very Low, L-Low, HH-Very High)

Approved On : 12/03/2022 19:30:00
Generated On : 14/03/2022 12:24



'B' Block, Mondeal Business Park, Near Gurudwara, Bodakdev, S.G. Highway, Ahmedabad-380054, Gujarat.

Patient's name : BHARTI JATIN JAGADIA Age/Sex : 42 Years/Female
 Referred by : Self Reg. No : 7732
 Date : 12/03/2022 Mobile : 9328129559
 Patient's Id : BJ40 Ref ID. :

LIVER FUNCTION TEST

(Performed on Fully Auto DRY Chemistry Analyzer VITROS-250)

Test	Result	Unit	Biological Reference Interval
Sample Type: Serum			
S.Bilirubin			
Total Bilirubin (Azobillirubin)	0.56	mg/dl	0 - 1.2
Conjugated Bilirubin (Dual Wavelength spectrophotometric)	0.15	mg/dl	0 - 0.4
Unconjugated Bilirubin (Dual Wavelength spectrophotometric)	0.41	mg/dl	0.0 - 1.1
S.G.P.T. (ALT) (Kinetic with Pyridoxal 5-Phosphate)	20.9	IU/L	0 - 49
S.G.O.T. (AST) (Kinetic with Pyridoxal 5-Phosphate)	31.3	IU/L	Up to 46
S.ALP (Alkaline Phosphatase) (4-Nitrophenyl phosphate)	97.6	U/L	64 - 306
S.Protein			
Total Protein (Biuret)	7.64	gm/dl	6.3 - 8.2
Albumin (BCG)	5.14	gm/dl	3.5 - 5.2
Globulin (Calculated)	2.5	gm/dl	1.9 - 3.5
Albumin Globulin Ratio	2.06		
S.GammaGT (L-Gamma Glutamyl-4-Nitroanalide)	42.5	IU/L	12-43

----- End of Report -----



Dr. KEYUR Patel
M.B.DCP

This is an electronically authenticated report.
 Note:((LL-Very Low, L-Low, HH-Very High)

Approved On : 12/03/2022 19:30:00
 Generated On : 14/03/2022 12:24



Patient's name : BHARTI JATIN JAGADIA	Age/Sex : 42 Years/Female
Referred by : Self	Reg. No : 7732
Date : 12/03/2022	Mobile : 9328129559
Patient's Id : BJ40	Ref ID. :

BLOOD GROUP

Sample Type: EDTA
ABO Group : "O"
Rh Type : Positive

RENAL FUNCTION TEST

(Performed on Fully Auto DRY Chemistry Analyzer VITROS-250)

Test	Result	Unit	Biological Reference Interval
Sample Type: Serum			
S.Urea (Urease with indicator dye)	9.3	mg/dl	Male: 19.6-43.6 Female: 15.2-37.0
S.Creatinine (Enzymatic)	0.51	mg/dL	0.55 - 1.30
S.Uric Acid (Uricase)	3.12	mg/dL	Male: 3.5-8.5 Female: 2.5-6.2

SERUM LDH LEVEL

Test	Result	Unit	Biological Reference Interval
Sample Type: Serum			
LDH Activity (Lactate Dehydrogenase): Pyruvate to lactate Kinetic Method	195.0	U/L	120 - 246

#Tests Performed on Fully Auto DRY Chemistry Analyzer VITROS-250

----- End of Report -----


Dr. KEYUR Patel
M.B.DCP

This is an electronically authenticated report.
Note:((LL-Very Low, L-Low, HH-Very High)

Approved On : 12/03/2022 19:30:00
Generated On : 14/03/2022 12:24



Patient's name : BHARTI JATIN JAGADIA Age/Sex : 42 Years/Female
Referred by : Self Reg. No : 7732
Date : 12/03/2022 Mobile : 9328129559
Patient's Id : BJ40 Ref ID. :

GLYCOSYLATED HAEMOGLOBIN (HbA1C) ESTIMATION

Test	Result	Unit	Biological Reference Interval
Sample Type: EDTA			
Glycosylated Haemoglobin (HbA1C)	5.50	%	Pre-Diabetic (Adult): 5.7 - 6.4 Diabetic (Adult): >6.5 Therapeutic goal for glycemic control: <7.0
Mean Blood Glucose Level (An average of 2 -3 Months)	111.15		

Method : HPLC on D-10, Bio-Rad,USA

INTERPRETATION:

- * Blood sample can be drawn at any time. Fasting is not required.
- * Reflects average blood sugar levels for the 2 to 3 months period before the test.
- * Provides information for evaluating diabetic treatment modalities and tracks control of blood glucose of particular value in diabetic children, diabetics in whom the renal threshold for glucose is abnormal, unstable insulin dependent diabetics where blood sugars vary markedly from day to day.
- * High value in poorly controlled DM and moves towards normal in patients with optimal control.

----- End of Report -----



Dr. KEYUR Patel
M.B.DCP

This is an electronically authenticated report.
Note:((LL-Very Low, L-Low, HH-Very High)

Approved On : 12/03/2022 19:30:00
Generated On : 14/03/2022 12:24



Patient's name : BHARTI JATIN JAGADIA	Age/Sex : 42 Years/Female
Referred by : Self	Reg. No : 7732
Date : 12/03/2022	Mobile : 9328129559
Patient's Id : BJ40	Ref ID. :

BLOOD GLUCOSE LEVEL

Test	Result	Unit	Biological Reference Interval
Sample Type:	Flouride		
Fasting Blood Glucose (Hexokinase)	80.8	mg/dl	70-110
Collection Time:			
Collection Time:			
Post Prandial Blood Glucose (2 Hrs) (Hexokinase)	84.9	mg/dl	80-140

Tests Performed on Fully Auto DRY Chemistry Analyzer VITROS-250

THYROID FUNCTION TEST
(by CLIA on SIEMENS ADVIA Centaur XP)

Test	Result	Unit	Biological Reference Interval
Sample Type: Serum			
S.T3 (Total Triiodothyronine by CLIA)	1.16	ng/mL	1 - 23 Months: 1.17 - 2.39 2 - 12 Years: 1.05 - 2.07 13 - 20 Years: 0.86 - 1.92 Adult: 0.6 - 1.81
S.T4 (Total Thyroxine by CLIA)	5.70	mcg/dL	3.2 - 12.6
S.TSH (Thyroid Stimulating Hormone by CLIA)	7.925	microU/mL	0 -12 Yrs: 0.77 - 5.64 12-19 Yrs: 0.75-3.69 19-100 Yrs: 0.35 -5.50

----- End of Report -----


Dr. KEYUR Patel
M.B.DCP

This is an electronically authenticated report.
Note:((LL-Very Low, L-Low, HH-Very High))

Approved On : 12/03/2022 19:30:00
Generated On : 14/03/2022 12:24



'B' Block, Mondeal Business Park, Near Gurudwara, Bodakdev, S.G. Highway, Ahmedabad-380054, Gujarat.

Patient's name : BHARTI JATIN JAGADIA
Referred by : Self
Date : 12/03/2022
Patient's Id : BJ40

Age/Sex : 42 Years/Female
Reg. No : 7732
Mobile : 9328129559
Ref ID. :

URINE ROUTINE ANALYSIS

Sample Type: Fresh Urine

Physical Examination

(Naked Eye Observation)

	Result	Biological Ref. Value
Amount	30 ml	>10 ml
Colour	Pale Yellow	Pale Yellow
Appearance	Clear	Clear

Chemical Examination

pH (Dip stick)	5.0	4.5-8.0
Specific Gravity (Bromothymol Blue)	1.000	1.002-1.030
Albumin (Tetrabromophenol)	Absent	Absent
Glucose (Specific Glucose Oxidase/Peroxidase)	Absent	Absent
Bilirubin (Azo-coupling reaction)	Absent	Absent
Acetone (Sodium Nitroprusside Reaction)	Absent	Absent
Urobilinogen (Modified Ehrlich Reaction)	Absent	Absent
Nitrites (Diazotization Reaction)	Absent	Absent

Microscopic Examination

(After centrifugation at 1500 RPM for 10min./hpf)

Pus Cells(WBCs)	1 - 2	Absent
Red Blood Cells(RBCs)	Absent	Absent
Epithelial cells	1 - 2	
T.Vaginals	Absent	Absent
Spermatozoa	Absent	Absent
Casts	Absent	Absent
Crystals	Absent	Absent
Amorphous Material	Absent	Absent

----- End of Report -----


Dr. KEYUR Patel
M.B.DCP

This is an electronically authenticated report.
Note:((LL-Very Low, L-Low, HH-Very High))

Approved On : 12/03/2022 19:30:00
Generated On : 14/03/2022 12:24



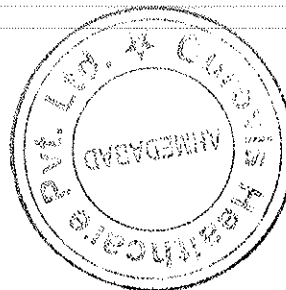

'B' Block, Mondeal Business Park, Near Gurudwara, Bodakdev, S.G. Highway, Ahmedabad-380054, Gujarat.

Patient's name : BHARTI JATIN JAGADIA
Referred by : Self
Date : 12/03/2022
Patient's Id : BJ40

Age/Sex : 42 Years/Female
Reg. No : 7732
Mobile : 9328129559
Ref ID. :

STOOL EXAMINATION

Sample Type: Stool
Physical Examination

(Naked Eye Observation)

Colour	Brownish
Consistency	Semisolid
Blood	Absent
Mucus	Absent
Pus	Absent
Worms	Absent

Biochemical Examination

Occult Blood (Non Benzidine Test)	Absent
pH (Strip Test)	7.5

Microscopic Examination

Pus Cells	Absent
Red Blood Cells	Absent
Macrophages	Absent
Epithelial Cells	Absent
Vegetable Cells	Absent
Starch	Absent
Fat Globules	Absent
Ova	Absent
Cyst	Absent
Trophozoites	Absent
Parasite	Absent
Organsim	Absent

End of Report

Dr. KEYUR Patel
M.B.DCP

This is an electronically authenticated report.
Note:((LL-Very Low, L-Low, HH-Very High)

Approved On : 12/03/2022 19:30:00
Generated On : 14/03/2022 12:24



'B' Block, Mondeal Business Park, Near Gurudwara, Bodakdev, S.G. Highway, Ahmedabad-380054, Gujarat.

Patient's name : BHARTI JATIN JAGADIA
Referred by : Self
Date : 12/03/2022
Patient's Id : BJ40

Age/Sex : 42 Years/Female
Reg. No : 7732
Mobile : 9328129559
Ref ID. :

Electrocardiogram

Findings

Normal Sinus Rhythm.

Within Normal Limit.

----- End of Report -----

This is an electronically authenticated report.
Note:((LL-Very Low, L-Low, HH-Very High)



Dr Jinen M Shah
DNB (Medicine)FCCS (USA)

Approved On : 12/03/2022 5:02:00 PM
Generated On : 12/03/2022 17:33



Bharti
Jagadiya

44

42 years

151 cm / 51 kg

Female

HR 63/min

P axis: 59°

Intervals:

RR 960 ms

P 104 ms

PR 172 ms

QR5 74 ms

QT 380 ms

QTc 392 ms

(Bazett)

10 mm/mV

QRS 66°

T 10°

P (II) 0.13 mV

S (VI) -0.52 mV

R (V5) 0.85 mV

Sokol. 2.19 mV

10 mm/mV



10 mm/mV

25 mm/s

SCHILLER 0.05-25 Hz FS0 S5E S85 12.03.2022 12:42:36

CURIOUS HEALTHCARE

Part No. 2.157017M
RT-102plus 1.24 C

[Handwritten signature]

Q88

Patient's name : BHARTI JATIN JAGADIA	Age/Sex : 42 Years/Female
Referred by : Self	Reg. No : 7732
Date : 12/03/2022	Mobile : 9328129559
Patient's Id : BJ40	Ref ID. :

2D Echo Colour Doppler

OBSERVATION:

2 D Echo and color flow studies were done in long and short axis, apical and Sub coastal views.

1. Normal LV size. No RWMA at rest.
2. Normal RV and RA. Mild Concentric LVH.
3. All Four valves are structurally normal.
4. Good LV systolic function. LVEF = 60%.
5. Reduced LV Compliance.
6. Trivial TR. Mild MR. No AR.
7. Mild PAH. RVSP = 40 mmHG.
8. Intact IAS and IVS.
9. No Clot, No Vegetation.
10. No pericardial effusion.

CONCLUSION

1. Normal LV size with Good LV systolic function.
2. Mild Concentric LVH . Reduced LV Compliance
3. Trivial TR with Mild PAH. Mild MR. No AR
4. No RWMA at rest.

This echo doesn't rule out any kind of congenital cardiac anomalies.

----- End of Report -----

This is an electronically authenticated report.
Note:((LL-Very Low, L-Low, HH-Very High)


Dr Jinen M Shah
DNB (Medicine)FCCS (USA)

Approved On : 12/03/2022 5:02:00 PM
Generated On : 12/03/2022 17:33



'B' Block, Mondeal Business Park, Near Gurudwara, Bodakdev, S.G. Highway, Ahmedabad-380054, Gujarat.

Patient's name	: BHARTI JATIN JAGADIA	Age/Sex	: 42 Years/Female
Referred by	: Self	Reg. No	: 7732
Date	: 12/03/2022	Mobile	: 9328129559
Patient's Id	: BJ40	Ref ID.	:

X RAY CHEST PA

Both lung fields appear clear.

No evidence of any active infiltrations or consolidation.

Cardiac size appears within normal limits.

Both costo-phrenic angles appear free of fluid.

Both domes of diaphragm appear normal.

COMMENT: No significant abnormality is detected.

----- End of Report -----

Atul Patel

Dr. Atul Patel

MD Radio-Dignosis

This is an electronically authenticated report.
Note:((LL-Very Low, L-Low, HH-Very High)

Approved On : 12/03/2022 6:07:00 PM
Generated On : 12/03/2022 18:07



Patient's name : BHARTI JATIN JAGADIA	Age/Sex : 42 Years/Female
Referred by : Self	Reg. No : 7732
Date : 12/03/2022	Mobile : 9328129559
Patient's Id : BJ40	Ref ID. :

USG ABDOMEN

Liver appears normal in size , show homogenous parenchymal echo. No evidence of focal solid or cystic lesion seen. No evidence of dilatation of intra-hepatic biliary or portal radicals. PV is normal in caliber.

Gall bladder is normally distended. No evidence of calculus or mass seen. Gall bladder wall thickness appears normal.

Pancreas Visualized portion appears normal in size and echopattern. No evidence of focal lesions.

Spleen appears normal in size & echopattern. No evidence of focal lesions.

Both kidney are normal in size, shape and position. C.M. differentiation on both sides is maintained. No evidence of hydronephrosis, calculus or solid mass seen.

Urinary bladder contour is normal, no calculus or wall thickening seen.

Uterus appears normal. No adnexal mass is seen.

No evidence of free fluid in peritoneal cavity.
No evidence of para-aortic lymph adenopathy.
No evidence of dilated small bowel loops,

COMMENTS :
Normal study.

----- End of Report -----

Atul Patel
Dr. Atul Patel
MD Radio-Dignosis

This is an electronically authenticated report.
Note:((LL-Very Low, L-Low, HH-Very High)

Approved On : 12/03/2022 6:08:00 PM
Generated On : 12/03/2022 18:08



Patient's name	: BHARTI JATIN JAGADIA	Age/Sex	: 42 Years/Female
Referred by	: Self	Reg. No	: 7732
Date	: 12/03/2022	Mobile	: 9328129559
Patient's Id	: BJ40	Ref ID.	:

MAMMO-SONOGRAPHY

Dedicated lowdose digital mammography with Craniocaudal and media lateral oblique view was performed.

Normal dense and fibroglandular breast parenchyma is noted in breast on either side.
No evidence of mass or architectural distortion is seen.
No evidence of skin thickening or nipple retraction is seen.
No vascular calcification seen.
No axillary lymphnodes seen.

COMMENT :

- No significant abnormality detected. (BIRADS - I).
- No direct or indirect sign of malignancy seen.

BIRADS Categories :

- 0 Need imaging evaluation.
I **Negative**
II Benign finding
III probably benign finding.
IV Suspicious abnormality.
V Highly suggestive of malignancy.

The false negative mammography is approximately 10%. Management of a palpable abnormality must be based upon clinical grounds.

----- End of Report -----

Atul Patel
Dr. Atul Patel

MD Radio-Dignosis

This is an electronically authenticated report.
Note:(LL-Very Low, L-Low, HH-Very High)

Approved On : 12/03/2022 6:09:00 PM
Generated On : 12/03/2022 18:09



'B' Block, Mondeal Business Park, Near Gurudwara, Bodakdev, S.G. Highway, Ahmedabad-380054, Gujarat.

Patient's name : BHARTI JATIN JAGADIA
Referred by : Self
Date : 12/03/2022
Patient's Id : BJ40

Age/Sex : 42 Years/Female
Reg. No : 7732
Mobile : 9328129559
Ref ID. :

Eye Check - Up

RIGHT EYE

SP: -5.00
CY: -0.50
AX: 26

LEFT EYE

SP: -4.75
CY: -1.00
AX: 161

	Without Glasses	With Glasses
Right Eye	6/60	6/5
Left Eye	6/60	6/5

Near Vision: Right Eye -N/6, Left Eye - N/6

Fundus Examination: Within Normal Limits.

Colour Vision: Normal

Comments: Normal

Dr.Kejal Patel
MB,DO(Ophth)

Approved On : 12/03/2022 5:13:00 PM
Generated On : 12/03/2022 17:33

CLIENT NAME :- BHARTI JAGADIA.

AGE:- 42Y / F

DATE:- 12/03/2022.

AUDIOGRAM



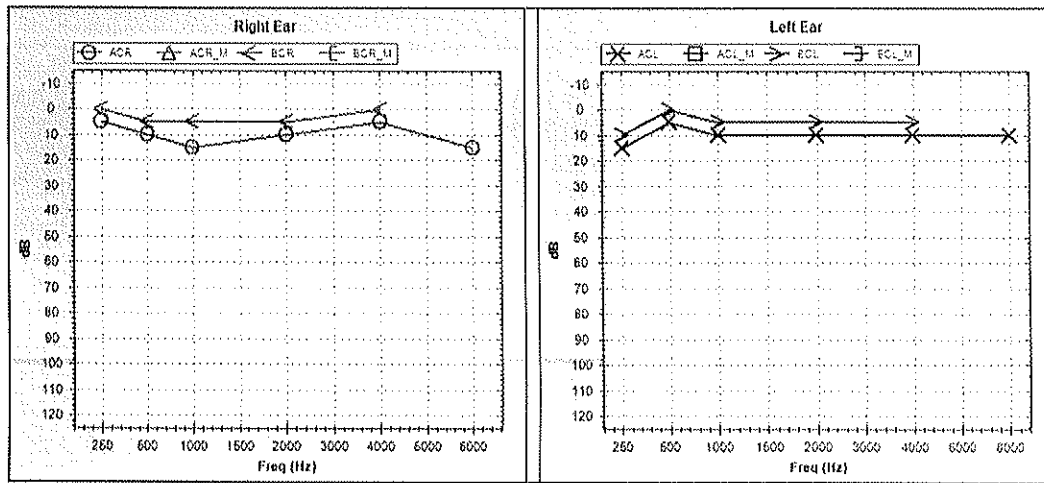

EAR	MODE	Air Conduction		Bone Conduction		Colour Code	Threshold In dB	
		Masked	UnMasked	Masked	UnMasked		RIGHT	LEFT
LEFT		<input type="checkbox"/>	<input checked="" type="checkbox"/>	<input type="checkbox"/>	<input checked="" type="checkbox"/>	Blue	AIR CONDUCTION	11.5
RIGHT		<input checked="" type="checkbox"/>	<input type="checkbox"/>	<input type="checkbox"/>	<input checked="" type="checkbox"/>	Red	BONE CONDUCTION	
NO RESPONSE : Add ↓ below the respective symbols							SPEECH	

Comments:-

Bilateral Hearing Sensitivity Within Normal Limits.

