

If the examinee is suffering from an acute life threatening situation, you may be obliged to disclose the result of the medical examination to the examinee.

1. Name of the examinee	:	Mr./Mrs./Ms. MANJUSHA MANMADHAN.M.
2. Mark of Identification	:	(Mole/Scar/any other (specify location)):
3. Age/Date of Birth	:	40 - 04/10/1981 Gender: F/M
4. Photo ID Checked	:	(Passport/Election Card/PAN Card/Driving Licence/Company ID)

PHYSICAL DETAILS:

a. Height 155 (cms)	b. Weight 50 (Kgs)	c. Girth of Abdomen 79 (cms)
d. Pulse Rate 76 (/Min)	e. Blood Pressure: 110/70	Systolic Diastolic
	1 st Reading	110 70
	2 nd Reading	110 70

FAMILY HISTORY:

Relation	Age if Living	Health Status	If deceased, age at the time and cause
Father	72		
Mother	70		
Brother(s)	-		
Sister(s)	-		

HABITS & ADDICTIONS: Does the examinee consume any of the following?

Tobacco in any form	Sedative	Alcohol
N	N	N.

PERSONAL HISTORY

- | | |
|-----------------------------------------------------------------------------------------------------------------------------------------------------|---------------------------------------------------------------------------------------------------------------------------------------|
| a. Are you presently in good health and entirely free from any mental or Physical impairment or deformity. If No, please attach details. Y/N | c. During the last 5 years have you been medically examined, received any advice or treatment or admitted to any hospital? Y/N |
| b. Have you undergone/been advised any surgical procedure? Y/N | d. Have you lost or gained weight in past 12 months? Y/N |

Have you ever suffered from any of the following?

- | | |
|--------------------------------------------------------------------------------------|-------------------------------------------------------------------------------------|
| • Psychological Disorders or any kind of disorders of the Nervous System? Y/N | • Any disorder of Gastrointestinal System? Y/N |
| • Any disorders of Respiratory system? Y/N | • Unexplained recurrent or persistent fever, and/or weight loss Y/N |
| • Any Cardiac or Circulatory Disorders? Y/N | • Have you been tested for HIV/HBsAg / HCV before? If yes attach reports Y/N |
| • Enlarged glands or any form of Cancer/Tumour? Y/N | • Are you presently taking medication of any kind? Y/N |
| • Any Musculoskeletal disorder? Y/N | |

DDRC SRL Diagnostics Private Limited

Corp. Office: DDRC SRL Tower, G- 131, Panampilly Nagar, Ernakulam - 682 036
Ph No. 0484-2318223, 2318222, e-mail: info@ddrcsrl.com, web: www.ddrcsrl.com

Corp. Office: DDRC SRL Tower, G- 131, Panampilly Nagar, Ernakulam - 682 036, Ph No: 2310688, 231822, web: www.ddrcsrl.com

• Any disorders of Urinary System?

Y/N

• Any disorder of the Eyes, Ears Nose, Throat or Mouth & Skin

Eye - shortsight

Y/N

FOR FEMALE CANDIDATES ONLY

a. Is there any history of diseases of breast/genital organs?

Y/N

d. Do you have any history of miscarriage/abortion or MTP

Y/N

b. Is there any history of abnormal PAP Smear/Mammogram/USG of Pelvis or any other tests? (If yes attach reports)

Y/N

e. For Parous Women, were there any complication during pregnancy such as gestational diabetes, hypertension etc

Y/N

c. Do you suspect any disease of Uterus, Cervix or Ovaries?

Y/N

f. Are you now pregnant? If yes, how many months?

Y/N

CONFIDENTIAL COMMENTS FROM MEDICAL EXAMINER

➤ Was the examinee co-operative?

Y/N

➤ Is there anything about the examine's health, lifestyle that might affect him/her in the near future with regard to his/her job?

Y/N

➤ Are there any points on which you suggest further information be obtained?

Y/N

➤ Based on your clinical impression, please provide your suggestions and recommendations below;

Raised TSH - do follow up; s/o Hypothyroidism

➤ Do you think he/she is MEDICALLY FIT or UNFIT for employment.

MEDICAL EXAMINER'S DECLARATION

I hereby confirm that I have examined the above individual after verification of his/her identity and the findings stated above are true and correct to the best of my knowledge.

Name & Signature of the Medical Examiner :

Ameena Muhammed

Seal of Medical Examiner :

Dr. Ameena Muhammed
MBBS
Reg. No: 81237

Name & Seal of DDRC SRL Branch

Date & Time

DDRC SRL Diagnostics Private Limited

Corp. Office: DDRC SRL Tower, G- 131, Panampilly Nagar, Ernakulam - 682 036
Ph No. 0484-2318223, 2318222, e-mail: info@ddrcsrl.com, web: www.ddrcsrl.com

Regd. Office: 4th Floor, Prime Square, Plot No.1, Gaiwadi Industrial Estate, S.V. Road, Goregaon (West), Mumbai - 400062.





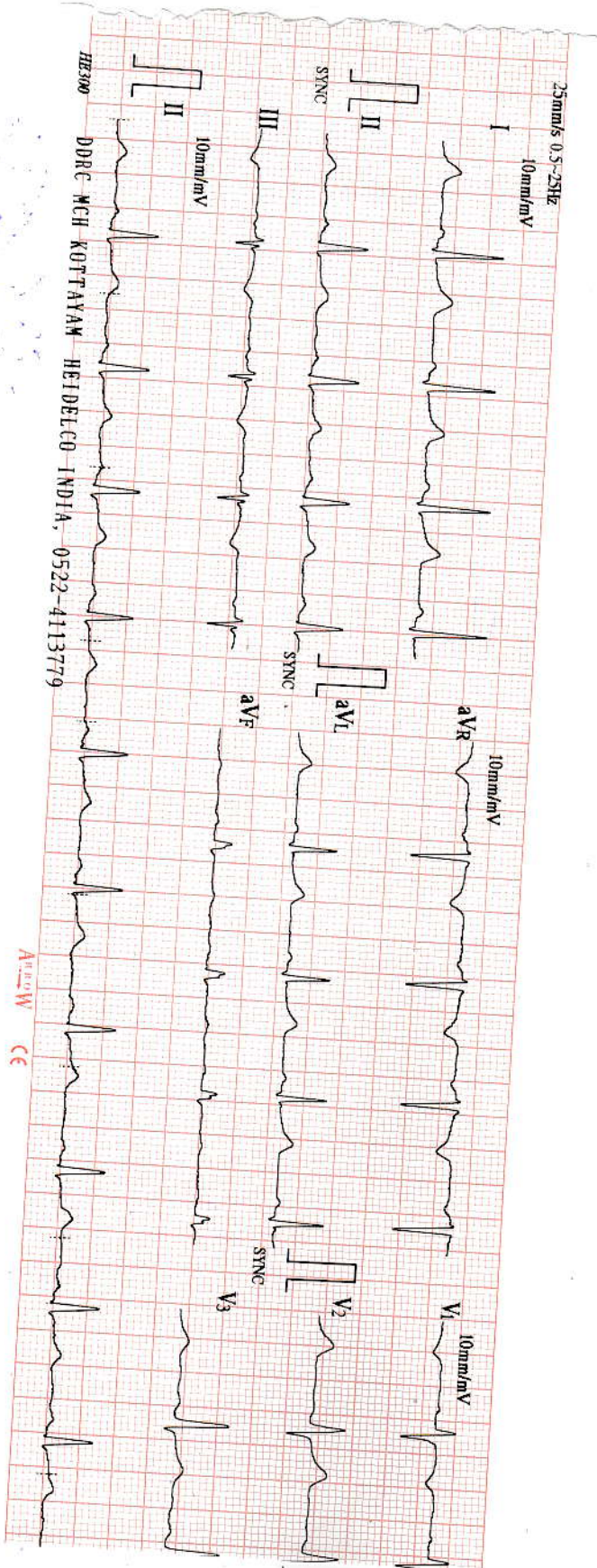

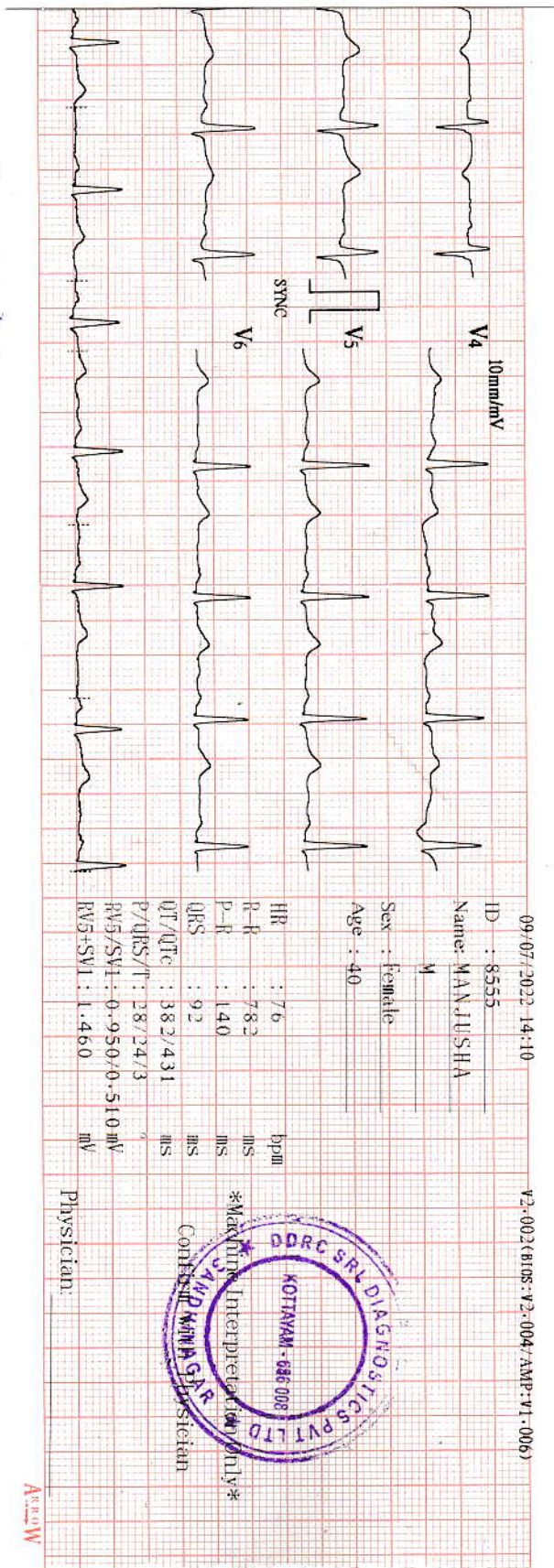

09/07/2022 14:10
 ID : 8555

Name: MANJUSHA

M

Sex : female

Age : 40

HR : 76 bpm
 R-R : 782 ms
 P-R : 140 ms
 QRS : 92 ms
 QT/QTc : 382/431 ms
 P/QRS/T : 28/24/3
 RV5/SV1 : 0.950/0.510 mV
 RV5+SV1 : 1.460 mV

V2-002(810S-V2-004/AMP-V1-006)



Maximum Interpretation Only

Consult Physician

Physician:

ARW



ECG REPORT

SRD NO : KG22903682
NAME : MANJUSHA MANMADHAN M
AGE : 40
SEX : FEMALE
DATE : 11.07.2022
COMPANY : MEDIWHEEL

RATE : 76/min
RHYTHM : Sinus rhythm
P. WAVE : Normal
P-R INTERVAL : Normal
Q,R,S,T. WAVES : Normal
AXIS : Normal
ARRHYTHMIAS : Nil
QT INTERVAL : Normal
OTHERS : -
OPINION : Normal ECG



Manjusha

Dr. Ameena Muhammed
MBBS
Reg. No: 81237

R



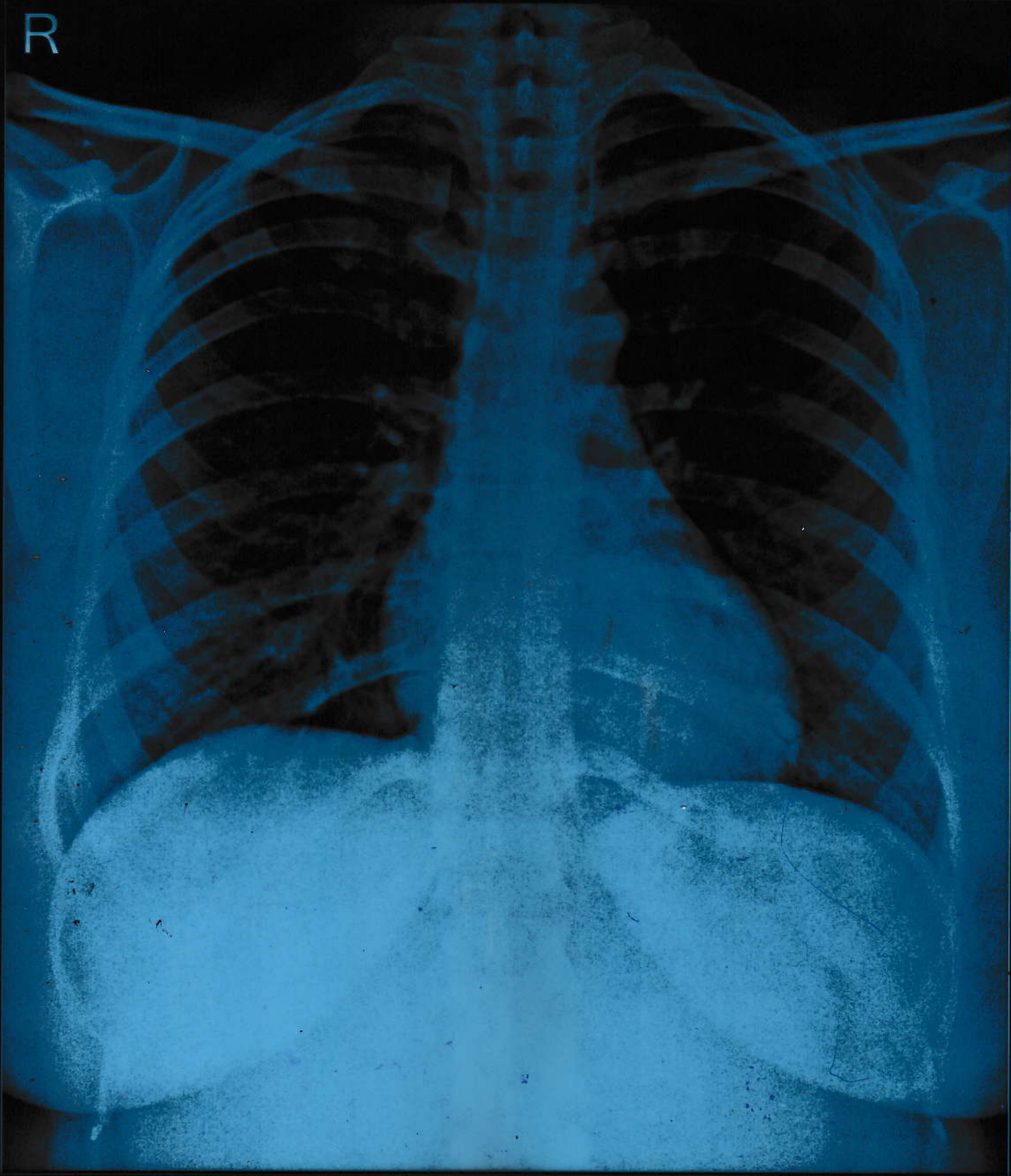

MANJUSHA MANMADHAN M 40/Y 2400 CHEST-PA 09-07-2022

DDRC SRL DIAGNOSTICS, GANDHI NAGAR, KOTTAYAM

DDRC



X - RAY CHEST - REPORT

SRD NO : KG22903682
NAME : MANJUSHA MANMADHAN M
AGE : 40
SEX : FEMALE
DATE : 11.07.2022

EXPOSURE : Adequate
POSITIONING : Normal
SOFT TISSUES : Normal
LUNG FIELDS : Normal
HEART SHADOW : Normal
CARDIOPHRENIC ANGLE : Normal
COSTOPHRENIC ANGLE : Normal
HILUM : Normal
OPINION : Normal Chest Xray



Manjusha

Dr. Ameena Muhammed
MBBS
Reg. No: 81237

Name: MANJUSHA MANMADAN
 Age/Sex: 40 yrs/F

Report Date: 09.07.2022
 Ref.by: Mediwheel

USG ABDOMEN & PELVIS


OBSERVATIONS:

- Liver:** Normal in size. Shows **increased parenchymal echotexture**. No focal parenchymal lesion noted. The biliary radicals appear normal. Portal vein is normal (10 mm).
- Gall bladder:** Distended. No calculus seen. No e/o of any wall thickening / edema. No e/o any pericholecystic collection.
- CBD:** Not dilated (5 mm).
- Spleen:** Normal in size (9.2 cm) and echotexture. No focal lesion.
- Pancreas:** Head (2.1 cm), body (1 cm) and tail (1.2 cm) appear normal. No focal lesion. No calcification or duct dilatation noted.
- Kidneys:** Right kidney length measures 10 cm. Parenchymal thickness 1.5 cm
 Normal in position & size. Cortical echogenicity is normal. There is good cortico-medullary differentiation. No calculus or mass lesion seen. No hydronephrosis.
 Left kidney length measures 10 cm. Parenchymal thickness 1.8 cm
 Normal in position & size. Cortical echogenicity is normal. There is good cortico-medullary differentiation. No calculus or mass lesion seen. No hydronephrosis.
- Ureters:** Not dilated.
- Urinary Bladder:** Distended, No luminal or wall abnormality noted.
- Uterus:** Is anteverted and normal in size measures 8.7 x 3.8 x 5.4 cm. **A subserosal fibroid measuring 1.9 x 1.9 cm is noted in the left posterolateral aspect.** Endometrial echo is normal. ET- 5 mm. Cavity is empty.
- Ovaries:** Right ovary: 1.9 x 1.1 cm Left ovary: 2.1 x 0.7 cm
 Normal in size and morphology on both sides.
- Adnexa:** No adnexal lesions.
- Others:** No evident lymphadenopathy. No evidence of bowel wall thickening/echogenic mesentery/dilated bowel loops. Normal peristalsis seen. No free fluid in the peritoneal cavity. No pleural effusion noted.

IMPRESSION:

- **Grade I fatty changes in liver.**
- **Small uterine fibroid.**




Dr. Deepak.V, MBBS, DMRD
 Radiologist

Note: Please correlate clinically and investigate further as needed.

Patient

Exam

ID 09-07-2022-0014
Name
Birth Date
Gender Other

Accession #
Exam Date 09072022
Description
Sonographer

[2D] G49/118dB/FA10/P90/HAR/FSI 1



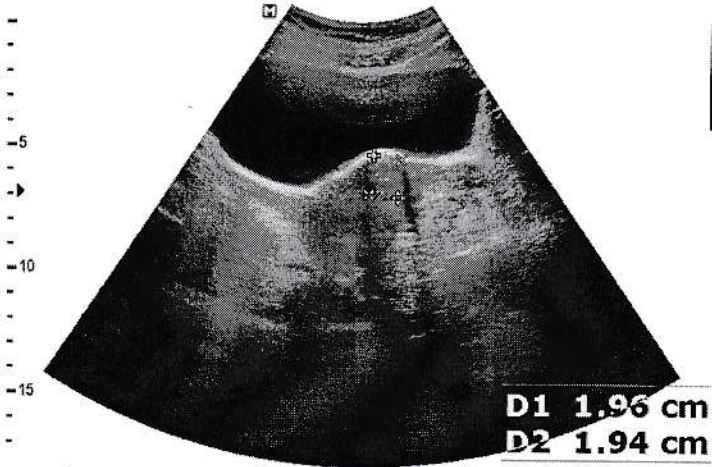

[2D] G49/118dB/FA10/P90/HAR/FSI 1



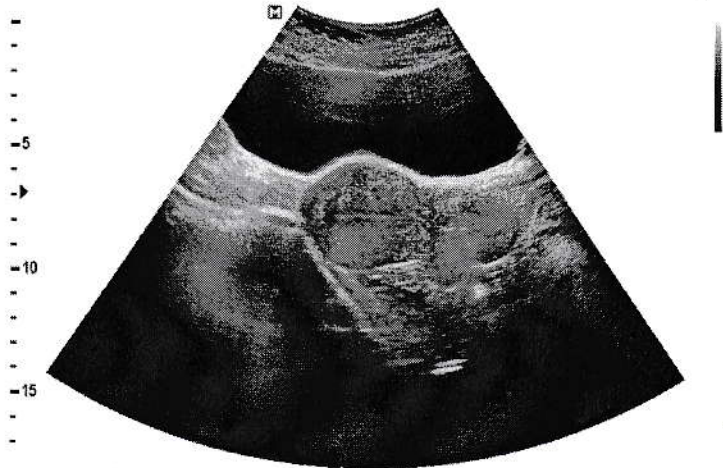

[2D] G40/118dB/FA10/P90/HAR/FSI 1



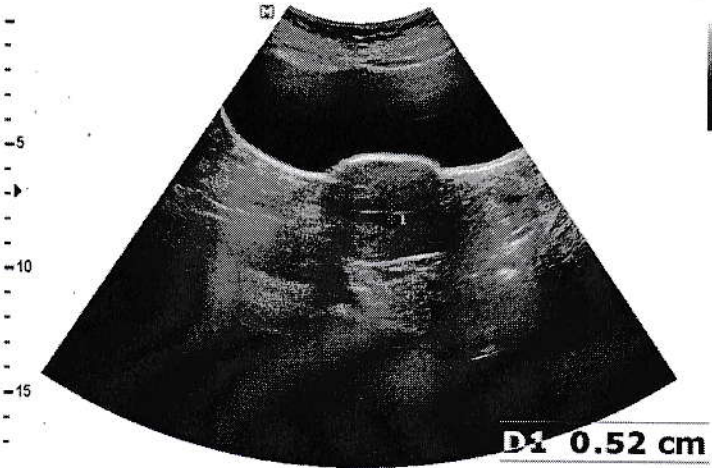

[2D] G51/118dB/FA10/P90/HAR/FSI 1



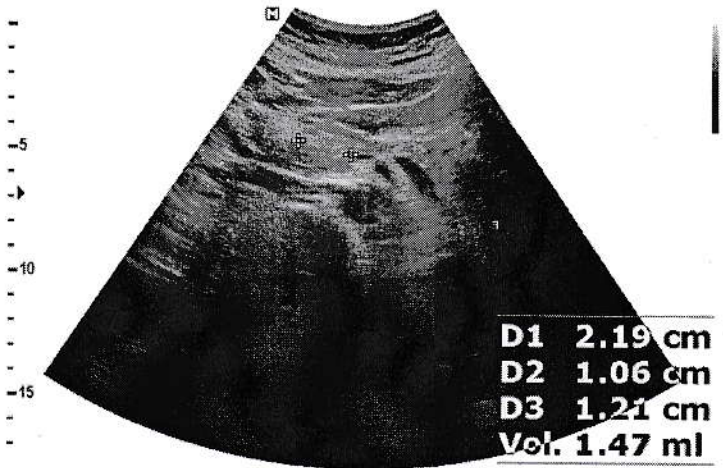

[2D] G55/118dB/FA10/P90/HAR/FSI 1



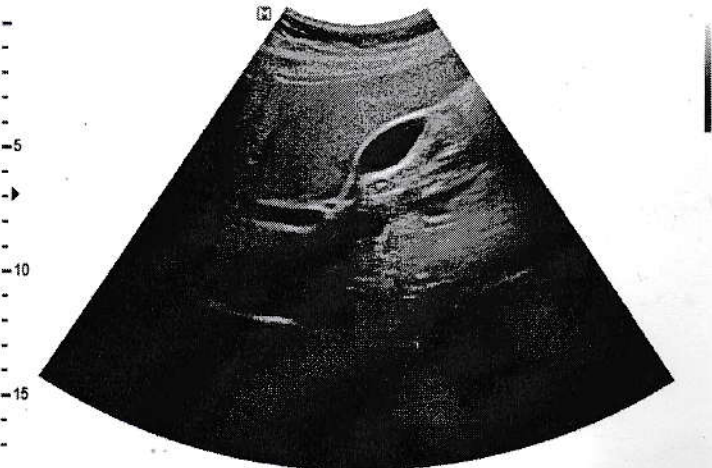

[2D] G59/118dB/FA10/P90/HAR/FSI 1



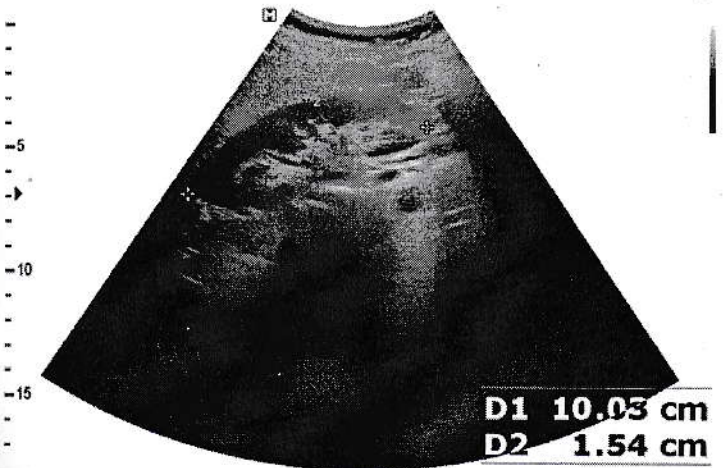

Patient

Exam

ID 09-07-2022-0014
Name
Birth Date
Gender Other

Accession #
Exam Date 09072022
Description
Sonographer

[2D] G65/118dB/FA10/P90/HAR/FS1 1



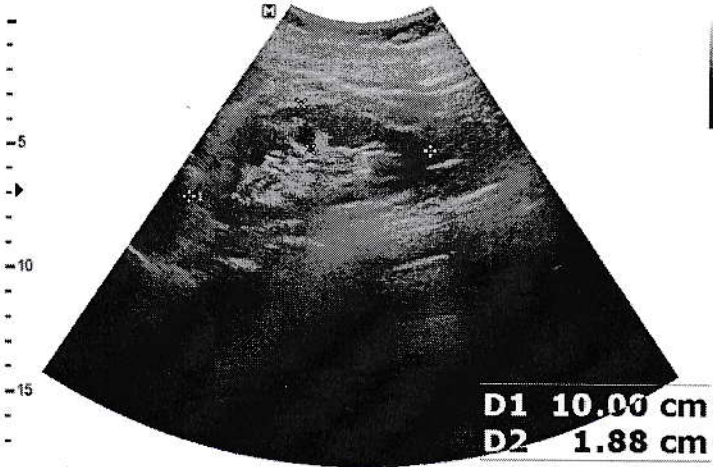

[2D] G65/118dB/FA10/P90/HAR/FS1 1



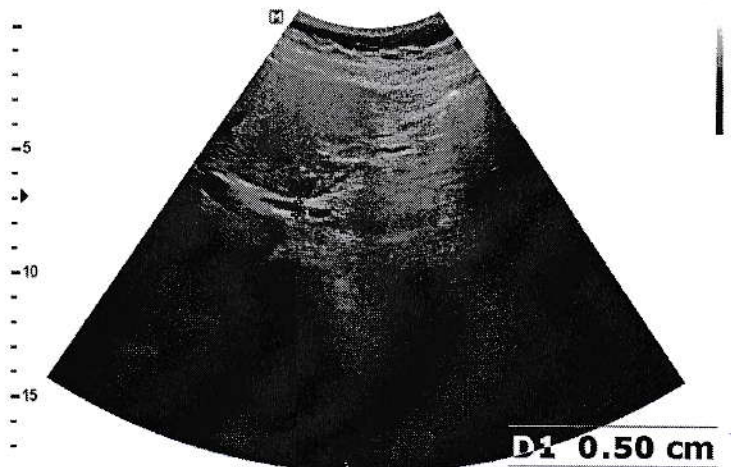

Manjusha Menonadham M.

- TMT not needed.
 - EYETEST & DENTAL not needed.
- Mh.







മുഖ്യ മന്ത്രിയുടെ ഏറ്റവും ഉയർന്ന സ്ഥാനം
Manjusha Mannadhan M
 മതേതര : എ. മുരളീകൃഷ്ണൻ
Husband : G MURALEEKRISHNAN
 ജനന തീയതി/Year of Birth: 1981
 ലിംഗം / Female

8523 5947 8118



ആധാർ - സാധാരണക്കാരന്റെ അവികാശം



M