



MC-3480

Name : Mr. ABHIJIT SARKAR

Age : 51Yr 11Mth 12Days Gender : Male

UHID : AHLG.0000715650 / APHCAH16253

W/BNo/RefNo : AHC

SIN \ LRN : 121465335 \ 121465582 \ 121465580 \ 121465581

Specimen : Serum

Ref Doctor : Dr. Prabin Kumar Saikia



Collected on : 28-JUN-2023 10:19:46 AM Received on : 28-JUN-2023 12:08:45 PM Reported on : 28-JUN-2023 02:15:45 PM

MediWheel Full Body Health Check up-Male Above 40Yrs

TEST NAME	RESULT	BIOLOGICAL REFERENCE INTERVALS	UNITS
ALT(SGPT) - SERUM / PLASMA (UV With P5P-IFCC)	44	Healthy Males:-16-63	U/L
ALBUMIN - SERUM (Brom Cresol Green)	4.2	Healthy Adults-3.5-5.2	g/dL
GLOBULIN-SERUM(Calculated)	3.8 *	Healthy Adults :1.8 - 3.6	
ALBUMIN:GLOBULIN-SERUM(RATIO)(Calculated)	1 *	0 - 0	
ALKALINE PHOSPHATASE - SERUM/PLASMA PNPP,AMP Buffer-IFCC	105	Healthy Adults:40-150	U/L
AST (SGOT) - SERUM (UV With P5P-IFCC)	28	Healthy Adults:15 - 37	U/L
BILIRUBIN, TOTAL - SERUM (Modified Doumas Ref. method/Jendrassik & Grof.)	0.8	Healthy Adults:<=1.0	mg/dL
CHOLESTEROL - SERUM / PLASMA (Cholesterol Oxidase)	199	Desirable:<200 Borderline:200 - 240 High Risk:>=240	mg/dL
GGTP: GAMMA GLUTAMYL TRANSPEPTIDASE - SERUM (L-gamma-glutamyl-3-carboxy-4-nitranilide)	36	Healthy Men:15 - 85	U/L

CONSULTANTS

Page 1 of 4

DR. I. KALITA, MD

DR. T. SARMA, DCP

DR. P. GOSWAMI, MD

DR. M. SAIKIA, MD(BIOCHEMISTRY)

DR. A. VERMA, DCP

DR. M. BARMAN, MD

DR. D.J. LAHON, MD (MICRO)

DR. M. SARMA, MD (MICRO)

* The results relate to sample tested only. Partial reproduction of reports is prohibited.



MC-3480

Name : Mr. ABHIJIT SARKAR
 UHID : AHLG.0000715650 / APHCAH16253
 SIN \ LRN : 121465335 \ 121465582 \ 121465580 \ 121465581
 Specimen : Serum
 Ref Doctor : Dr. Prabin Kumar Saikia

Age : 51Yr 11Mth 12Days Gender : Male
 W/BN/RefNo : AHC



Collected on : 28-JUN-2023 10:19:46 AM Received on : 28-JUN-2023 12:08:45 PM Reported on : 28-JUN-2023 02:15:45 PM

GLUCOSE -PLASMA (FASTING) (Hexokinase)	95	Non-Diabetic: <=100 Pre-Diabetic: 100-125 Diabetic: >=126	mg/dL
FASTING (Hexokinase)			
HDL CHOLESTEROL - SERUM / PLASMA (Direct Measurement)	37 *	Low: <40 High: >=60 Desirable :< 4.5	mg/dL
TOTAL CHOLESTEROL/HDL CHOLESTEROL RATIO(Calculated)	5.4 *		
LDL CHOLESTEROL - SERUM / PLASMA (DIRECT LDL) (Homogenous Method)	145 *	Optimal:<100 Near Optimal:100-129 Borderline High:130-159 High:160-189 Very High:>=190	mg/dL
PROTEIN, TOTAL - SERUM (Biuret)	8.0	Healthy Adults:6.4-8.3	mg/dl
TRIGLYCERIDES - SERUM (Glycerol Phosphate Oxidase)	194 *	Normal : <150 Borderline High :150-199 High : 200-499 Very High : >=500	mg/dL
UREA - SERUM (Enzymatic,Urease-GLDH) (Urease)	15 *	>50 years:18-55	mg/dL

CONSULTANTS
Page 2 of 4

DR. I. KALITA, MD

DR. T. SARMA, DCP

DR. P. GOSWAMI, MD

DR. M. SAIKIA, MD(BIOCHEMISTRY)

DR. A. VERMA, DCP

DR. M. BARMAN, MD

DR. D.J. LAHON, MD (MICRO)

DR. M. SARMA, MD (MICRO)

* The results relate to sample tested only. Partial reproduction of reports is prohibited.



MC-3480

Name : Mr. ABHIJIT SARKAR
 UHID : AHLG.0000715650 / APHCAH16253
 SIN \ LRN : 121465335 \ 121465582 \ 121465580 \ 121465581
 Specimen : Serum
 Ref Doctor : Dr. Prabin Kumar Saikia

Age : 51Yr 11Mth 12Days Gender : Male
 W/BNo/RefNo : AHC



Collected on : 28-JUN-2023 10:19:46 AM Received on : 28-JUN-2023 12:08:45 PM Reported on : 28-JUN-2023 02:15:45 PM

URIC ACID - SERUM (Modified Uricase)	6.4	Healthy Men: 3.5 - 7.2	mg/dL
VLDL CHOLESTEROL - SERUM CALCULATED.	39 *	Desirable:<30	
BILIRUBIN CONJUGATED (DIRECT) - SERUM (Jendrassik & Grof)	0.2	Healthy Adults:0.0-0.5	mg/dL
CREATININE - SERUM JAFTE METHOD	0.9	Healthy Men: 0.72 - 1.25	mg/dL
GLUCOSE - PLASMA (POST PRANDIAL) (Hexokinase)	149 *	Normal: <140 Pre-Diabetic: 140-199 Diabetic :->=200 Healthy Men: <=3.1	mg/dL
POST PRANDIAL (Hexokinase)			
PROSTATIC SPECIFIC ANTIGEN (PSA TOTAL) (Eclia)	1.06		ng/mL
TOTAL T3: TRI IODOTHYRONINE - SERUM (Eclia)	1.4	Healthy Adults Euthyroid: 1.2-3.1	nmol/L
TOTAL T4: THYROXINE - SERUM (Eclia)	85	Healthy Adults Euthyroid: 66-181	nmol/L
TSH: THYROID STIMULATING HORMONE - SERUM (Eclia)	0.2 *	Healthy Adults Euthyroid:0.270 - 4.20	uIU/mL

CONSULTANTS
Page 3 of 4

DR. I. KALITA, MD

DR. T. SARMA, DCP

DR. P. GOSWAMI, MD

DR. M. SAIKIA, MD(BIOCHEMISTRY)

DR. A. VERMA, DCP

DR. M. BARMAN, MD

DR. D.J. LAHON, MD (MICRO)

DR. M. SARMA, MD (MICRO)

* The results relate to sample tested only. Partial reproduction of reports is prohibited.



MC-3400

Name : Mr. ABHIJIT SARKAR

Age : 51Yr 11Mth 12Days Gender : Male

UHID : AHLG.0000715650 / APHCAH16253

W/BNo/RefNo : AHC

SIN \ LRN : 121465578 \ 9612016

Specimen : Whole blood

Ref Doctor : Dr. Prabin Kumar Saikia



Collected on : 28-JUN-2023 10:19:46 AM Received on : 28-JUN-2023 11:57:39 AM Reported on : 28-JUN-2023 12:53:37 PM

MediWheel Full Body Health Check up-Male Above 40Yrs

TEST NAME	RESULT	BIOLOGICAL REFERENCE INTERVALS	UNITS
GLYCOSYLATED HEMOGLOBIN (HBA1C) - WHOLE BLOOD	5.2	GOAL:<6.5% Prediabetic:5.7-6.4%	%
GLYCOSYLATED HEMOGLOBIN (HbA1C) - WHOLE BLOOD		Diabetic:>6.5% Non-diabetic:<5.7%	
Mean Plasma Glucose (MPG) Estimate:	102.5400	Uncontrolled-diabetics>8%	mg/dL

Report Status:Final

KINDLY CORRELATE RESULTS WITH CLINICAL FINDINGS.

* END OF REPORT *



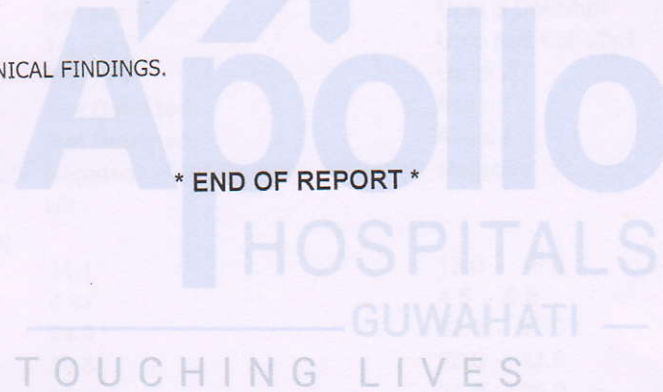

CHECKED BY 1078443
1078553

Signature

Printed On : 28-JUN-2023 05:57:42 PM

DR. TRIDIB SARMA, D.C.P
CONSULTANT PATHOLOGIST

CONSULTANTS
Page 1 of 1

DR. I. KALITA, MD

DR. T. SARMA, DCP

DR. P. GOSWAMI, MD

DR. M. SAIKIA, MD(BIOCHEMISTRY)

DR. A. VERMA, DCP

DR. M. BARMAN, MD

DR. D.J. LAHON, MD (MICRO)

DR. M. SARMA, MD (MICRO)

* The results relate to sample tested only. Partial reproduction of reports is prohibited.



MC-3480

Name : Mr. ABHIJIT SARKAR Age : 51Yr 11Mth 12Days Gender : Male
UHID : AHLG.0000715650 / APHCAH16253 W/BN0/RefNo : AHC
SIN \LRN : 121465576 \ 121465577 \ 9612016
Specimen : Urine
Ref Doctor : Dr. Prabin Kumar Saikia



Collected on : 28-JUN-2023 10:19:46 AM Received on : 28-JUN-2023 12:55:46 PM Reported on : 28-JUN-2023 01:03:53 PM

MediWheel Full Body Health Check up-Male Above 40Yrs

TEST NAME	RESULT	BIOLOGICAL REFERENCE INTERVALS	UNITS
URINE- BENCE JONES PROTEINS	Negative	Negative	
URINE ROUTINE (CUE)			
Color,:	Pale yellow	Pale Yellow/amber	
Transparency:	Clear	Clear	
Specific Gravity(Strip Method)	1.010 *	1.016 - 1.026	
pH(Strip Method+ Ph Paper)	6.0	4.6 - 8	
Glucose:(Benedicts+Strip Method)	Nil	Negative	
Protein :(Strip+Heat Method)	Nil	Negative	
DEPOSITS:(Microscopy)			
RBC	Not seen	Upto 3 Cells/hpf	
WBC/Pus Cells	1-2 /HPF	Upto to 5 Cells/hpf	
Squamous epithelial cells	0-1 /HPF	Up to 20	
Casts:(Microscopy)	Not Detected	Absent	/lpf
Crystals:	Not Detected	Absent	/lpf
Nitrite	Negative	Negative	
URINE SUGAR	Nil		
HEMOGRAM(CBC+ESR+RECTIC+PS)			
Hemoglobin	14.1	13.0 - 18.0	g/dl
RBC COUNT	4.62	4.5 - 5.5	Million/ul
MCV	94.4 *	82.0 - 92.0	fl
MCH	30.5	26.0 - 32.0	pg
MCHC	32.3	31.0 - 36.0	g/dl
RDW-CV	13	11.6 - 14	%
RETICULOCYTE COUNT	0.69	Healthy Adult -0.5-2.5%	%

CONSULTANTS

DR. I. KALITA, MD

DR. T. SARMA, DCP

Page 1 of 2

DR. P. GOSWAMI, MD

DR. M. SAIKIA, MD(BIOCHEMISTRY)

DR. A. VERMA, DCP

DR. M. BARMAN, MD

DR. D.J. LAHON, MD (MICRO)

DR. M. SARMA, MD (MICRO)

* The results relate to sample tested only. Partial reproduction of reports is prohibited.



MC-3486

Name : Mr. ABHIJIT SARKAR
 Age : 51Yr 11Mth 12Days Gender : Male
 UHID : AHLG.0000715650 / APHCAH16253 W/BNo/RefNo : AHC
 SIN \LRN : 121465576 \ 121465577 \ 9612016
 Specimen : Whole Blood (EDTA)
 Ref Doctor : Dr. Prabin Kumar Saikia



Collected on : 28-JUN-2023 10:19:46 AM Received on : 28-JUN-2023 12:55:46 PM Reported on : 28-JUN-2023 01:03:53 PM

Corrected TLC/WBC Count	4.58	150 - 400	10 ³ /mm ³
Platelet Count	126 *	0 - 10	mm/1st hr
ERYTHROCYTE SEDIMENTATION RATE (ESR)	6		
Differential Count			
Neutrophils	63.6	45 - 75	%
Lymphocytes	32.3	20 - 40	%
Eosinophils	1.5	1 - 6	%
Monocytes	2.2	2 - 10	%
Basophils	0.4	0 - 2	%
PERIPHERAL SMEAR			
RBC:	Normocytic & normochromic		
WBC:	Total and Differential counts are within normal limits		
Platelets:	Adequate on the smear		
Hemoparasites	No hemoparasites		
PACKED CELL VOLUME [PCV]	43.6	40 - 50	%
Report Status:Final			

KINDLY CORRELATE RESULTS WITH CLINICAL FINDINGS.

* END OF REPORT *

ApollO
HOSPITALS
GUWAHATI -
TOUCHING LIVES

CHECKED BY : 1078444

DR. TRIDIB SARMA, D.C.P
CONSULTANT PATHOLOGIST

Printed On : 28-JUN-2023 05:58:07 PM

CONSULTANTS

DR. I. KALITA, MD

DR. T. SARMA, DCP

Page 2 of 2

DR. P. GOSWAMI, MD

DR. M. SAIKIA, MD(BIOCHEMISTRY)

DR. A. VERMA, DCP

DR. M. BARMAN, MD

DR. D.J. LAHON, MD (MICRO)

DR. M. SARMA, MD (MICRO)

* The results relate to sample tested only. Partial reproduction of reports is prohibited.

DEPARTMENT OF RADIOLOGY & IMAGING
Division of Colour Doppler & Ultrasonography

Patient ID:	0000715650	Patient Name:	ABHIJIT SARKAR
Age:	51 Years	Sex:	M
Accession Number:		Modality:	US
Study Date:	28-Jun-2023	Study:	W/A
Referring Physician:	DR P KR SAIKIA		

USG OF WHOLE ABDOMEN

LIVER

The liver is normal in size with homogenous midlevel parenchymal echotexture. No focal lesion is seen. The intrahepatic portal and hepatic venous system are normal. The intrahepatic bile ducts are not dilated.

GALL BLADDER

The gall bladder is normally distended and shows smooth contour. There is no obvious echoreflective calculus in the gall-bladder. GB wall thickness is within normal limit.

CBD

The CBD is normal in course and calibre. No obvious luminal pathology in visualized portion.

SPLEEN

The spleen is normal in size and echotexture. No focal lesion is noted.

PANCREAS

The pancreas is normal in size and echotexture. No focal lesion is seen. Pancreatic duct is not dilated.

KIDNEYS

Both the kidneys are normal in size, shape, position and echotexture. Cortico-medullary differentiation is maintained. No evidence of calculi or calyceal dilatation on either side. Ureters are not dilated.

Right kidney measures – 103 mm Left kidney measures – 109 mm

URINARY BLADDER

The urinary bladder is normal in capacity and contour. The wall is not thickened. No intraluminal calculus or mass is seen. Post void residual urine volume is 66 ml.

PROSTATE

The prostate gland is mildly enlarged in size. It measures 42 x 35 x 28 mm in size and weighs 22 gms.

SEMINAL VESICLE

Both the seminal vesicles appear normal.

No ascites or lymphadenopathy is seen.

Impression:

- **Grade – I enlarged prostate**
- **Post void residual urine: 66 ml**



Dr. Saurabh Choudhury, MD
Consultant Radiology

Date: 28-Jun-2023 11:03:09

S Hazarika, MD R. Baruah, DMRD P. Hatimota, MD R. Sarmah, MD A. Agarwal, MD M. Gohain, MD, S. Choudhury, MD
Discrepancy or transcription error if detected should be sent for correction

APOLLO HOSPITALS GUWAHATI
 LOTUS TOWER GUWAHATI
 GUWAHATI

Station
 Telephone:

EXERCISE STRESS TEST REPORT

Patient Name: MR. ABHIJIT SARKAR,
 Patient ID: 33701
 Height:
 Weight:

DOB: 01.01.1972
 Age: 51yrs
 Gender: Male
 Race: Indian

Study Date: 28.06.2023
 Test Type: --
 Protocol: BRUCE

Referring Physician: --
 Attending Physician: --
 Technician: --

Medications:
 --

Medical History:
 --

Reason for Exercise Test:
 --

Exercise Test Summary

Phase Name	Stage Name	Time in Stage	Speed (mph)	Grade (%)	HR (bpm)	BP (mmHg)	Comment
PRETEST	SUPINE	01:24	0.00	0.00	92	120/80	
	STANDING	00:39	0.50	0.00	90		
EXERCISE	STAGE 1	03:00	1.70	10.00	99	120/80	
	STAGE 2	03:00	2.50	12.00	115	120/80	
	STAGE 3	03:00	3.40	14.00	134	140/80	
	STAGE 4	01:04	4.20	16.00	148	160/86	
RECOVERY		05:33	0.00	0.00	97	120/80	

The patient exercised according to the BRUCE for 10:03 min:s, achieving a work level of Max. METS: 13.40. The resting heart rate of 81 bpm rose to a maximal heart rate of 148 bpm. This value represents 87 % of the maximal, age-predicted heart rate. The resting blood pressure of 120/80 mmHg, rose to a maximum blood pressure of 160/86 mmHg. The exercise test was stopped due to Target heart rate achieved.

Interpretation

Summary: Resting ECG: normal.
 Functional Capacity: normal.
 HR Response to Exercise: appropriate.
 BP Response to Exercise: normal resting BP - appropriate response.
 Chest Pain: none.
 Arrhythmias: none.
 ST Changes: none.
 Overall impression: TMT is Negative for inducible myocardial ischaemia.

Conclusions

--

Dr. SIBA PRASAD PURKAYASTHA
 MBBS, PGDCC
 Jr. Consultant-Cardiology
 Reg. No.-18872 (AMC)

DEPARTMENT OF RADIOLOGY & IMAGING

• Division of Colour Doppler & Ultrasonography

Patient ID:	AHLG0000715650	Patient Name:	ABHIJIT SARKAR
Age:	51 Years	Sex:	M
Accession Number:	2862023104413906	Modality:	DX
Study Date:	28-Jun-2023	Study:	Chest PA
Referring Physician:	Dr.PRABIN KUMAR SAIKIA		

CHEST PA VIEW

- No active parenchymal lesion is seen in the lung fields.
- Hilar shadows are normal.
- Cardiac size is normal.
- Hemidiaphragms are normal. CP angles are normal.
- Bony thorax is intact.

Saurabh

Dr. Saurabh Choudhury, MD
Consultant Radiology

Date: 28-Jun-2023 10:51:22



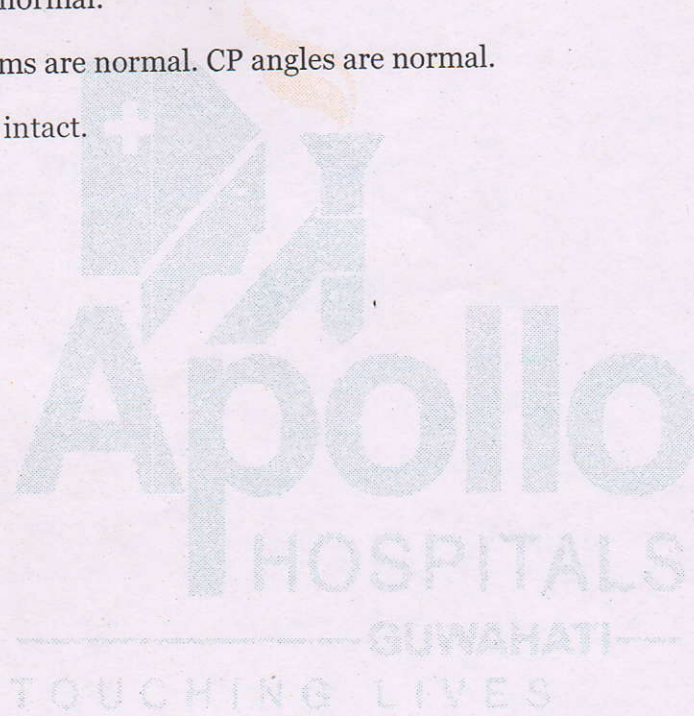

S Hazarika, MD R. Baruah, DMRD P. Hatimota, MD R. Sarmah, MD A. Agarwal, MD M. Gohain, MD, S. Choudhury, MD
Discrepancy or transcription error if detected should be sent for correction