

Patient Name: VERMA RAVI

Date and Time: 28th May 22 8:44 AM

Patient ID: 2214821256

Age **29** **5** **1**
years months days

Gender **Male**

Heart Rate **74bpm**

Patient Vitals

BP: NA

Weight: NA

Height: NA

Pulse: NA

Spo2: NA

Resp: NA

Others: _____

Measurements

QSRD: 74ms

QT: 358ms

QTc: 397ms

PR: 130ms

P-R-T: 44° 41° 22°



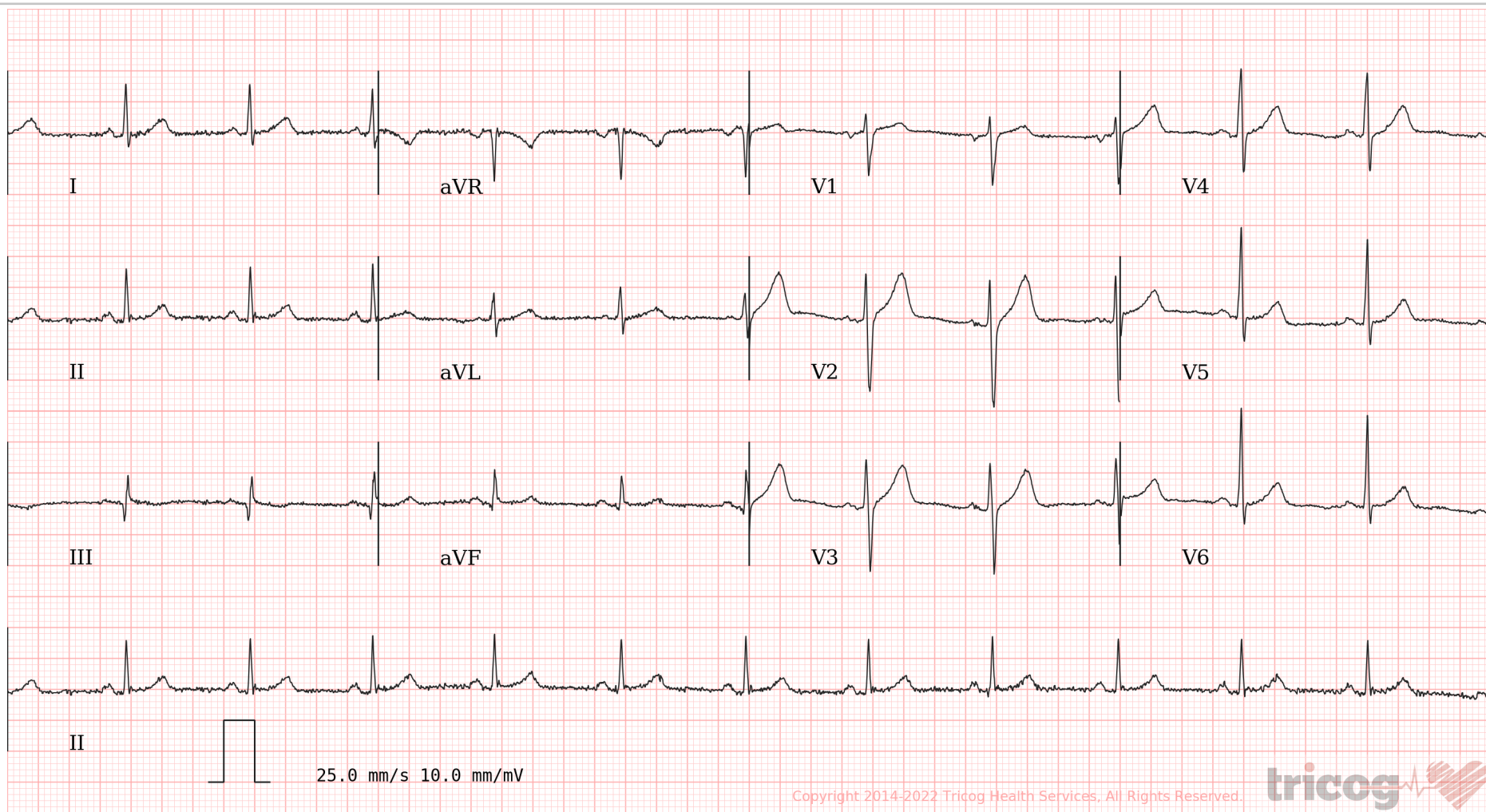

Copyright 2014-2022 Tricog Health Services, All Rights Reserved.



ECG Within Normal Limits: Sinus Rhythm, Normal Axis. Please correlate clinically.

REPORTED BY

Dr Naveed Sheikh
PGDCC

2016/11/4694