



## APOLLO CLINIC @ OM TOWER Opp. of Rabindra Bharati University

	Opp. of Habiliara Briarati Office.		
NAME:MRS. ARPITA DUTTA	AGE: 36YRS	SEX:FEMALE	
REF BY. SELF(CORPORATE)	MR NO:FSIN-0000	DATE:20/08/2021	

## **ULTRASOUND OF WHOLE ABDOMEN**

**LIVER:** Liver is normal in size (13.36cm) shape outline and echotexture. The intrahepatic tubular structures are normal. No focal area of alterea echogenicity is noted. The porta hepatis is normal. The common bile duct measures **4mm** in diameter. The portal vein measures **9mm** at porta.

GALL BLADDER: Gall bladder is normal .Wall is normal limits. No calculus or mass is seen within the gall bladder.

**SPLEEN:** It is normal in size **10.06cm**, Shape, Outline and echotexture. No parenchymal lesion is noted.

PANCREAS: It is normal in size, Shape, Outline and echotexture. Pancreatic duct is not dilated.

<u>RIGHT KIDNEY</u>: kidney are normal in position, size, shape, outline and echotexture. The cortico medullary differentiation is maintained. No calculus or hydronephrosis is seen.

RIGHT KIDNEY: measures – 10.72cm.

<u>LEFT KIDNEY:</u> kidney are normal in position, size, shape, outline and echotexture. The cortico medullary differentiation is maintained. No calculus or hydronephrosis is seen. **LEFT KIDNEY:** measures –10.48cm.

**URINARY BLADDER:** It is well distended with normal wall thickness. No calculus or mass is seen within the urinary bladder.

<u>UTERUS</u>: It is normal size, shape and echotexture. It is anteverted. No sol is seen in the myometrium. Uterine cavity is empty. Uterus measures- (4.50cmX8.12cmX3.01cm). Endometrial thickness is normal measures- 0.40cm.

<u>RIGHT OVARIES</u>-They are normal in size, shape ,outline and echotexture. **Cyst (2.27cmX1.43cm)** measures-(3.10cmX2.80cm).

<u>LEFT OVARIES</u>- They are normal in size, shape ,outline and echotexture. measures-(2.41cmX1.90cm).

APOLLO CLINIC @ OM TOWER
Opp. of Rabindra Bharati University
Licensee: Satyam Credit Pvt. Ltd.

36C, B.T. Road, Kolkata - 700 002

E-mail:sinthimor@theapolloclinic.com satyamcreditpvtltd@gmail.com













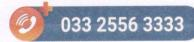

## **APOLLO CLINIC @ OM TOWER**

Opp. of Rabindra Bharati University

NAME:MRS. ARPITA DUTTA	AGE: 36YRS	SEX:FEMALE
REF BY. SELF(CORPORATE)	MR NO:FSIN-0000	DATE:20/08/2021

## IMPRESSION:

CYST CHANGES RIGHT OVARY.

DR.A.K.ROY

M.B.B.S, Dip BMSc, DTM&H (Cal)

Certificate on CEBT Abdomino Pelvic, USG(WBHSU)

APOLLO CLINIC @ OM TOWER Opp. of Rabindra Bharati University

Licensee: Satyam Credit Pvt. Ltd. 36C, B.T. Road, Kolkata - 700 002

E-mail:sinthimor@theapolloclinic.com satyamcreditpvtltd@gmail.com 033 2556 3333





