



Info Department <info@aakashhospital.com>

**Health Check up Booking Confirmed Request(bobE1815),Package Code-
PKG10000250, Beneficiary Code-4766**

Customercare : MediWheel <customercare@mediwheel.in>
To: info@aakashhospital.com

Wed, Jul 21, 2021 at 10.34 AM



Mediwheel
...Your wellness partner



011-41195959

Email:wellness@mediwheel.in

Hi Aakash Hospital,

Diagnostic/Hospital Location :90/43 Malviya Nagar New Delhi, City:Delhi

We have received the confirmation for the following booking .

Beneficiary Name : PKG10000250

Beneficiary Name : MR. SINGH MADAN

Member Age : 54

Member Gender : Male

Member Relation : Employee

Package Name : Mediwheel Metro Bob Full Body Health Checkup Male Above 40

Location : NEW DELHI, Delhi-110057

Contact Details : 9910868607



Aakash Hospital™

Care with concern

(A unit of Dr. Gaba & Associates Medicare Pvt. Ltd.)



90/43, Malviya Nagar, New Delhi-110017
#011 40501000 (100 Lines), 9871027922
info@aakashhospital.com, www.aakashhospital.com

Name	Mr. MADAN SINGH	Srl No.	38	Sample Coll.	21/07/202121:56:32
Ref. By	MEDIWHEEL	Age	55 Yrs. Male	Report printing	22/07/202110:02:00
UHID	3	Dep.	OPD	Patient Id	2107210038

Test Name	Result	Unit	Normal Value
<u>COMPLETE HAEMOGRAM</u>			
HAEMOGLOBIN (Hb)	17.0	gm/dl	13.5 - 18.0
TOTAL LEUCOCYTE COUNT (TLC)	5,000	/cumm	4000 - 11000
DIFFERENTIAL LEUCOCYTE COUNT (DLC)			
NEUTROPHIL	47.8	%	40 - 75
LYMPHOCYTE	43.7	%	20 - 45
EOSINOPHIL	3.2	%	01 - 06
MONOCYTE	4.4	%	02 - 10
BASOPHIL	0.9	%	0.0 - 1.0
ESR (WESTEGREN's METHOD)	40	mm/1st hr.	0 - 15
R B C COUNT	4.96	Millions/cmm	4.5 - 5.5
P.C.V / HAEMATOCRIT	49.0	%	40 - 54
M C V	98.7	fl.	80 - 100
M C H	34.3	Picogram	27.0 - 31.0
M C H C	34.8	gm/dl	33 - 37
PLATELET COUNT	1.18	Lakh/cmm	1.50 - 4.00
RDW	12.2	FL	11.6 - 14.0

**** End Of Report ****

Page 1

Dr. MEENA METRE
MBBS, MD
CONSULTANT PATHOLOGIST



90/43, Malviya Nagar, New Delhi-110017
#011 40501000 (100 Lines), 9871027922
info@aakashhospital.com, www.aakashhospital.com

Name	Mr. MADAN SINGH	Srl No.	38	Sample Coll.	21/07/2021 21:56:32
Ref. By	MEDIWHEEL	Age	55 Yrs. Male	Report printing	22/07/2021 10:02:00
UHID	3	Dep.	OPD	Patient Id	2107210038

Test Name	Result	Unit	Normal Value
-----------	--------	------	--------------

HAEMATOLOGY

BLOOD GROUP ABO	"B"		
RH TYPING	POSITIVE		
<u>LIPID PROFILE</u>			
TRIGLYCERIDES GPO-Method	128	mg/dL	40.0 - 165.0
TOTAL CHOLESTEROL	204	mg/dL	123.0 - 199.0
H D L CHOLESTEROL DIRECT	46.8	mg/dL	40.0 - 79.4
V L D L	25.6	mg/dL	4.7 - 22.1
L D L CHOLESTEROL DIRECT	131.6	mg/dL	63.0 - 129.0
TOTAL CHOLESTEROL/HDL RATIO	4.35		0.0 - 4.97
LDL / HDL CHOLESTEROL RATIO	2.81		0.00 - 3.55

INTERPRETATION

TRIGLYCERIDE:- Level > 250mg/dL is associated with an approximately 2-fold greater risk of coronary vascular disease. Elevation of triglycerides can be seen with obesity, medication, fast less than 12 hrs., alcohol intake, diabetes melitus, and pancreatitis.

CHOLESTEROL:- Its fractions and triglycerides are the important plasma lipids in defining cardiovascular risk factors and in the management of cardiovascular disease. Highest acceptable and optimum values of cholesterol values of cholesterol vary with age. Values above 220 mgm/dl are associated with increased risk of CHD regardless of HDL & LDL values.

HDL-CHOLESTEROL:- Level <35 mg/dL is associated with an increased risk of coronary vascular disease even in the face of desirable levels of cholesterol and LDL - cholesterol.



Aakash Hospital™

Care with concern

(A unit of Dr. Gaba & Associates Medicare Pvt. Ltd.)



90/43, Malviya Nagar, New Delhi-110017

#011 40501000 (100 Lines), 9871027922

info@aakashhospital.com, www.aakashhospital.com

Name	Mr. MADAN SINGH	Srl No.	38	Sample Coll.	21/07/2021 21:56:32
Ref. By	MEDIWHEEL	Age	55 Yrs. Male	Report printing	22/07/2021 10:02:00
UHID	3	Dep.	OPD	Patient Id	2107210038

Test Name	Result	Unit	Normal Value
LDL - CHOLESTEROL & TOTAL CHOLESTEROL :- Levels can be strikingly altered by thyroid, renal and liver disease as well as hereditary factors. Based on total cholesterol, LDL- cholesterol, and total cholesterol/HDL - cholesterol ratio, patients may be divided into the three risk categories :-			

	CHOLESTEROL	LDL-CHOLESTEROL	CHO/HDL RATIO
Acceptable/Low Risk	< 200 mg/dL	< 130 mg/dL	< 4.5
Borderline High Risk	200-239 mg/dL	130-159 mg/dl	4.5 - 6.0
High Risk	> 240 mg /dL	> 160 mg/dL	> 6.0

APO A1 & APO B:- Recent studies have shown that Apolipoproteins A1 & B might be the best indicators of Coronary Artery Disease risk in an individual. Patients who have normal lipid profile ma have abnormal Apo A1 & Apo B values. Ratio of Apo B : Apo A1 is >1 in cases of increased CHD risk.

LIVER FUNCTION TEST (LFT)

BILIRUBIN TOTAL	0.7	mg/dl	0 - 1.0
Diazo Method			
CONJUGATED (D. Bilirubin)	0.3	mg/dl	0.00 - 0.25
Diazo Method			
UNCONJUGATED (I.D. Bilirubin)	0.4	mg/dl	0.00 - 0.70
	6.6	gm/dl	6.6 - 8.3
TOTAL PROTEIN			
Biuret Method	3.9	gm/dl	3.4 - 4.8
ALBUMIN			
BCG Method	2.7	gm/dl	2.3 - 3.5
GLOBULIN	1.4		
A/G RATIO	81	IU/L	0 - 40
SGOT			
IFCC Method			

Aakash Hospital™

Care with concern

(A unit of Dr. Gaba & Associates Medicare Pvt. Ltd.)



90/43, Malviya Nagar, New Delhi-110017
#011 40501000 (100 Lines), 9871027922
info@aakashhospital.com, www.aakashhospital.com

Name	Mr. MADAN SINGH	Srl No.	38	Sample Coll.	21/07/202121:56:32
Ref. By	MEDIWHEEL	Age	55 Yrs. Male	Report printing	22/07/202110:02:00
UHID	3	Dep.	OPD	Patient Id	2107210038

Test Name	Result	Unit	Normal Value
SGPT IFCC Method	116	IU/L	0.0 - 41.0
ALKALINE PHOSPHATASE IFCC Method	96	U/L	40.0 - 130.0
GAMMA GT Glupa C Method	163	IU/L	8.0 - 71.0
LFT INTERPRET			

**** End Of Report ****

Dr. MEENA METRE
MBBS, MD
CONSULTANT PATHOLOGIST

Aakash Hospital™

Care with concern

(A unit of Dr. Gaba & Associates Medicare Pvt. Ltd.)



90/43, Malviya Nagar, New Delhi-110017

#011 40501000 (100 Lines), 9871027922

info@aakashhospital.com, www.aakashhospital.com

Name Mr. MADAN SINGH
Ref. By MEDIWHEEL
UHID 3

Srl No. 38
Age 55 Yrs. Male
Dep. OPD

Sample Coll. 21/07/2021 21:56:32
Report printing 22/07/2021 10:02:00
Patient Id 2107210038

Test Name	Result	Unit	Normal Value
-----------	--------	------	--------------

BIOCHEMISTRY

BLOOD UREA
Urease GLDH Method

32.0 mg/dl

15.0 - 45.0

SERUM CREATININE
ENZYMATIC Method

0.5 mg%

0.7 - 1.2

BLOOD SUGAR FASTING
GOD-POD Method

189 mg/dl

70 - 110

BLOOD SUGAR PP
GOD-POD Method

276 mg/dl

80 - 140

URINE EXAMINATION TEST

PHYSICAL EXAMINATION

QUANTITY

20 ml.

Pale yellow

COLOUR

PALE YELLOW

TRANSPARENCY

SLIGHTLY TURBID

1.005-1.030

SPECIFIC GRAVITY

1.025

6.0-7.5

PH

6.0

Nil

CHEMICAL EXAMINATION

TRACE

Nil

ALBUMIN

NIL

REDUCING SUGAR

NIL

KETON

NIL

LEUCOCYTE

NEGATIVE

NITRITES

Aakash Hospital™

Care with concern

(A unit of Dr. Gaba & Associates Medicare Pvt. Ltd.)



90/43, Malviya Nagar, New Delhi-110017

#011 40501000 (100 Lines), 9871027922

info@aakashhospital.com, www.aakashhospital.com

Name Mr. MADAN SINGH
Ref. By MEDIWHEEL
UHID 3


Srl No. 38
Age 55 Yrs. Male
Dep. OPD

Sample Coll. 21/07/2021 21:56:32
Report printing 22/07/2021 10:02:00
Patient Id 2107210038

Test Name	Result	Unit	Normal Value
BLOOD	NIL		
MICROSCOPIC EXAMINATION			
PUS CELLS	2-3	/HPF	0-5
RBC'S	NIL	/HPF	0-2
CASTS	NIL		Occasional
CRYSTALS	AMORPHUS URATES (+++)		
EPITHELIAL CELLS	OCCASIONAL	/HPF	0-3
BACTERIA	NIL		Nil
SERUM URIC ACID Uricase-POD Method	5.2	mg%	3.4 - 7.0
URINE SUGAR FASTING	NIL		
URINE SUGAR PP :	NIL		

**** End Of Report ****

Page 6 of 6


Dr. MEENA METRE
MBBS, MD
CONSULTANT PATHOLOGIST

Aakash Hospital™

Care with concern

(A unit of Dr. Gaba & Associates Medicare Pvt. Ltd.)



90/43, Malviya Nagar, New Delhi-110017
#011 40501000 (100 Lines), 9871027922
info@aakashhospital.com, www.aakashhospital.com

PATIENT NAME : MR. MADAN SINGH
REG No : 20217382
UID No : 101426784
REF. BY Dr. : SELF

AGE / SEX : 55 Years / M
REG.DATE/TIME : 21/07/2021
PRINT DATE : 03/08/2021
AREA : SAKET



BIOCHEMISTRY

<u>Investigation</u>	<u>Result</u>	<u>Unit</u>	<u>Biological Reference Interval</u>
HbA1c WHOLE BLOOD (HPLC)	9.90	%	4.8 - 5.9

CLINICAL EVALUATION:

RECOMMENDED DCCT NGSP GUIDELINES FOR HbA1C LEVELS :

- Normal 4.8 % - 5.9 %
- Target for diabetics : < 7 %
- Therapeutic action required > 8 %

.....END OF REPORT.....



Sherry Khanna

Dr. Sherry Khanna
DNB(Pathology)
Head-Lab

Aakash Hospital™

Care with concern

(A unit of Dr. Gaba & Associates Medicare Pvt. Ltd.)



90/43, Malviya Nagar, New Delhi-110017
#011 40501000 (100 Lines), 9871027922
info@akashhospital.com, www.akashhospital.com

PATIENT NAME : MR. MADAN SINGH AGE / SEX : 55 Years / M
REG No : 20217382 REG.DATE/TIME : 21/07/2021
UID No : 101426784 PRINT DATE : 03/08/2021
REF. BY Dr. : SELF AREA : SAKET



<u>Investigation</u>	<u>Result</u>	<u>Unit</u>	<u>Biological Reference Interval</u>
T3 SERUM (CLIA)	1.44	nmol/L	0.92 - 2.79
T4 SERUM (CLIA)	112.68	nmol/L	58.1 - 140.6
TSH SERUM (CLIA)	1.50	uIU/ml	0.35 - 5.5

Remarks :

(1) 4.2 to 15 μ IU/mL - Correlate clinically as physiological and other factors may falsely elevate TSH level. (2) TSH Values may be transiently altered because of non thyroidal illness. (3) Some drugs may decrease TSH values, e.g., L-dopa, Glucocorticoids. (4) Some drugs may increase TSH values, e.g., Iodine, Lithium, Amiodarone. Abbreviations.

PROSTATIC SPECIFIC ANTIGEN CLIA (TOTAL), SERUM 0.44 ng/ml 0 - 4

NOTE: The prostate-specific antigen (PSA) values should be interpreted in accordance with current clinical guidelines for defining biochemical recurrence following radical prostatectomy (e.g., The 2013 American Urological Association (AUA) Guidelines or the 2015 European Association of Urology (EAU)). These guidelines define biochemical recurrence of prostate cancer as a detectable or rising PSA value post-radical prostatectomy that is ≥ 0.2 ng/mL (μ g/L) with a second confirmatory level of ≥ 0.2 ng/mL (μ g/L).



Sherry Khanna

Dr. Sherry Khanna
DNB(Pathology)
Head-Lab



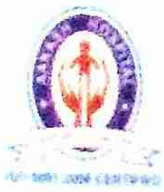

Aakash Hospital

(A unit of Dr. Gaba & Associates)



Phone: +91-11-40501000

90/43, Malviya Nagar, New Delhi-110017
+91-11-40501000 (100 Lines), 9871027922
info@aakashhospital.com, www.aakashhospital.com

ECHOCARDIOGRAM REPORT

NAME : MR MADAN SINGH
AGE/SEX : 55/M
DATE : 21.07.21

ECHOCARDIOGRAPHY & COLOR DOPPLER REPORT

MEASUREMENT	VALUE	NORMAL RANGE
AORTIC ROOT DIAMETER	23	20 - 37 mm
AORTIC VALVE OPENING	16	15 - 26 mm
LEFT ATRIAL DIMENSION	35	19 - 40 mm
RV DIMENSION	N	07 - 26 mm
RV THICKNESS	N	03 - 09 mm
LV ED DIMENSION	43	37 - 56 mm
LV ES DIMENSION	28	22 - 40 mm
IVS THICKNESS	ED - 08 ES - 11	06 - 12 mm
LVPW THICKNESS	ED - 05 ES - 07	05 - 11 mm
IVS/LVPW RATION	N	
MITRAL VALVE	DE-N EF - N	
INDICES OF LV FUNCTION		
LVEF	60%	60 +/- 5 %
FS	32%	24 - 42 %

AREA OF EXPERTISE

• Interventions
(Vascular & Nonvascular)

• Biopsy
• Drainages

• 3D & 4D Scans
• Varicose Vein
Laser Treatment





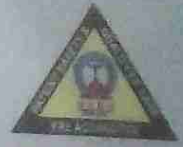

90/43, Malviya Nagar, New Delhi-110017
+91-11-40501000 (100 Lines), 9871027922
info@aakashhospital.com, www.aakashhospital.com

IMAGING

- ❖ LV normal size. Good contractility. RWMA absent. No thrombus.
- ❖ LA normal in size. No clot.
- ❖ RV & RA normal size. RV contractility.
- ❖ Mitral valve leaflets normal. PML motion normal. No annular calcification present.
- ❖ Normal tricuspid & pulmonic valves.
- ❖ Aortic valve- tricuspid.
- ❖ Pericardium normal.

RWMA: ABSENT

DOPPLER:-

MV	E 1.01 m/sec	A 0.89 m/sec	MR	0.4
TV	0.40	m/sec	TR	0.4
AV	1.10	m/sec	AR	0.4
PV	0.85	m/sec	PR	0.4

COLOUR FLOW MAPPING: NORMAL.

FINAL IMPRESSION:-

- ❖ Normal LV wall motion and systolic function.
- ❖ Normal flow across valves.
- ❖ No LV clot, Vegetation, pericardial effusion.

DR. Rahul Trehan
MD, Medicine
Consultant Physician & Cardiologist

AREA OF EXPERTISE

- Interventions (Vascular & Nonvascular)
- FNAC
- Biopsy
- Drainages
- Doppler Scans
- 3D & 4D Scans
- Varicose Vein Laser Treatment





90/43, Malviya Nagar, New Delhi-110017
+91-11-40501000 (100 Lines), 9871027922
info@aakashhospital.com, www.aakashhospital.com

NAME: MR MADAN SINGH AGE: 55 YRS SEX: MALE

REF. BY: MEDICAL DATE: 21.07.21

ULTRASOUND WHOLE ABDOMEN

LIVER: - Normal sized, with homogeneously increased echotexture with areas of focal fat sparing. Intra hepatic biliary system not dilated. Intra hepatic veins radicles are normal.

GALL BLADDER: - Partial distension. Walls are normal. No calculus or mass lesion seen. Extra hepatic biliary system is not dilated.

PANCREAS: - Obscured by bowel gas shadows.

SPLEEN: - Normal size and echotexture. No focal lesion seen. Spleno-portal axis is normal.

KIDNEYS: - Both kidneys normally identified in the respective renal fossae. They demonstrate normal size and cortical echotexture. Corticomedullary differentiation well made out with a normal renal parenchymal thickness. No evidence of calculus or hydronephrosis seen on both side.

Right kidney measures approx. 9.7 cm in the long axis.

Left kidney measures approx. 10.2 cm in the long axis.

URINARY BLADDER: - Moderately distended. No calculus or diverticulum is seen. Walls are normal. Both UV Junctions are normal.

SEMINAL VESICLES: - Shows normal sonographic appearances.

PROSTATE:- Is normal in size (21.3 cc). Echotexture is normal with no focal lesion. Outline is distinct with no contour bulge

Retroperitoneum does not show any abnormally enlarged lymph nodes. No free peritoneal fluid or pleural effusion seen. Bowel loops are unremarkable. Both iliac fossae are normal.

IMPRESSION: Grade I Fatty infiltration of Liver.

Kindly correlate clinically.

DR. SALSABEEL.S
DMRD.DNB(RADIOLOGY)
DMC-35954

AREA OF EXPERTISE

- Interventions (Vascular & Nonvascular)
- FNAC

- Biopsy
- Drainages
- Doppler Scans

- 3D & 4D Scans
- Varicose Vein Laser Treatment





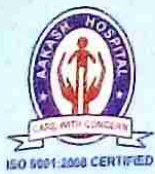

Aakash Hospital™

Care with concern

(A unit of Dr. Gaba & Associates Medicare Pvt. Ltd.)



CIN No. U85110DL2004PTC125538

90/43, Malviya Nagar, New Delhi-110017
+91-11-40501000 (100 Lines), 9871027922
info@aakashhospital.com, www.aakashhospital.com

NAME: MR MADAN SINGH	AGE: 55 Y	SEX: MALE
REF. BY: MEDICAL	DATE: 21.07.21	X RAY NO: 22743

CHEST (PA VIEW)

The diaphragmatic domes have smooth contours, a normal arched shape and occupy a normal position.

Both costophrenic angles are clear.

Generalized prominence of pulmonary markings.

Both lungs are otherwise normally aerated and are applied to the chest wall on all sides.


The mediastinum is centered and of normal width.

The cardiac and vascular shadows show a normal configuration.

The thoracic skeleton is symmetrically shaped and the spine is unremarkable.

The soft tissue envelope of chest shows no abnormalities.

Correlate clinically.


DR. R. DUGGAL
MD (RADIOLOGY)
DMC-2595

AREA OF EXPERTISE

- Interventions (Vascular & Nonvascular)
- FNAC

- Biopsy
- Drainages
- Doppler Scans

- 3D & 4D Scans
- Varicose Vein Laser Treatment



DMR



90/43, Malviya Nagar, New Delhi-110017
+91-11-40501000 (100 Lines), 9871027922
info@aakashhospital.com, www.aakashhospital.com

NAME: MR MADAN SINGH AGE: 55 YRS SEX: MALE
REF. BY: MEDICAL DATE: 21.07.21

ULTRASOUND WHOLE ABDOMEN

LIVER: - Normal sized, with homogeneously increased echotexture with areas of focal fat sparing. Intra hepatic biliary system not dilated. Intra hepatic veins radicles are normal.

GALL BLADDER: - Partial distension. Walls are normal. No calculus or mass lesion seen. Extra hepatic biliary system is not dilated.

PANCREAS: - Obscured by bowel gas shadows.

SPLEEN: - Normal size and echotexture. No focal lesion seen. Spleno-portal axis is normal.

KIDNEYS: - Both kidneys normally identified in the respective renal fossae. They demonstrate normal size and cortical echotexture. Corticomedullary differentiation well made out with a normal renal parenchymal thickness. No evidence of calculus or hydronephrosis seen on both side.
Right kidney measures approx. 9.7 cm in the long axis.
Left kidney measures approx. 10.2 cm in the long axis.

URINARY BLADDER: - Moderately distended. No calculus or diverticulum is seen. Walls are normal. Both UV Junctions are normal.

SEMINAL VESICLES: - Shows normal sonographic appearances.

PROSTATE:- Is normal in size (21.3 cc). Echotexture is normal with no focal lesion. Outline is distinct with no contour bulge

Retroperitoneum does not show any abnormally enlarged lymph nodes. No free peritoneal fluid or pleural effusion seen. Bowel loops are unremarkable. Both iliac fossae are normal.

IMPRESSION: Grade I Fatty infiltration of Liver.

Kindly correlate clinically.

DR. SALSABEEL S
DMRD.DNB(RADIOLOGY)
DMC-35954

AREA OF EXPERTISE

- Interventions (Vascular & Nonvascular)
- FNAC
- Biopsy
- Drainages
- Doppler Scans
- 3D & 4D Scans
- Varicose Vein Laser Treatment

