

# DENTAL SCRIPT



080-41103111

Date: 22/10/22

Patient ID: AHB.0001049357 MHC

Patient Name: Bhanuprakash Age: 30 Sex: Male  Female

Main Complaint: AHC

Medical History: NRH

Drug Allergy: Not known.

Medication currently taken by the Guest :

Initial Screenign Findings :

Dental Caries :

Missing Teeth :

Impacted Teeth :

Attrition / Abrasion: 

321	123
-----	-----

Bleeding :

Pockets / Recession :

Calculus / Stains: ++/+

Mobility :

Restored Teeth :

Non - restorable Teeth for extraction / Root Stumps :

Malocclusion :

Fractured Crown 1/1

Others :

Advice :-

Oral prophylaxis  
Replacement of crown 1/1  
RCT 1/1 (after evaluation of OPG)

Doctor

Name & Signature: Dr. Nidhi Chandra 22/10/22

**Dr. Shalini Shetty**  
 MBBS, MS (Oph), FRCS (UK)  
 Sr. Consultant - Ophthalmology

Place Label Here  
 Mr. K. Bhanu prakesh  
 30 M 1069357  
 If label not available, write Pt. Name, UHID No.,  
 Age, Sex, Date, Name of Treating Physician



Allergies :	<b>Fall Risk Assessment</b>		Wt: _____ Ht: _____ T: _____ P: _____ BP: _____
	H/o fall (within 1 year)	Yes No	Pain _____ /10 <input type="checkbox"/> Psychological & Social Assessment done
Mobility Aid	Yes No		
Gait	Dep. Indep		

Routine Eye Test

R L  
 6/6 6/6  
 Without glass  
 NG NG

Medicine Reconciliation Dose & Frequency  
 Advice & Plan

Colour Vision  
 17  
 17

*Clinically Normal*

Kindly get this document scanned at the counter for the record purpose

For Dr. Shalini  
 Signature and Date

**Dr. MEHTA .Y**MBBS, DNB (Family Medicine)  
Senior Consultant Physician  
Reg. No. : ANP20010000845KTKPlace Label Here  
Mr K. BHANU. Prakash  
AHB.0001049357  
301  
If label not available, write Pt. Name, UHID No.,  
Age, Sex, Date, Name of Treating Physician

**Apollo**  
HOSPITALS  
TOUCHING LIVES

Allergies : NKDA	<b>Fall Risk Assessment</b>		Wt: 81.2	Ht: 159	T: _____	P: 84	BP: 121/81
	H/o fall (within 1 year)	Yes <input type="checkbox"/> No <input checked="" type="checkbox"/>	Dep. <input checked="" type="checkbox"/>	Indep. <input type="checkbox"/>	Pain 0 /10	<input checked="" type="checkbox"/> Psychological & Social Assessment done	
Mobility Aid	Yes <input type="checkbox"/> No <input checked="" type="checkbox"/>						
Gait	Yes <input type="checkbox"/> No <input checked="" type="checkbox"/>						

- Routine HC

- (1) TMT- negative
- (2) Prediabetes - HbA1c - 6.1%
- (3) Inc LDL-C - 161 mg/dl ; TG - 239 mg/dl
- (4) Grade 2 fatty liver

Adv

Repeat lipid profile after 3 months

- Diabetic, Hydr from diet
- Regular exercise
- weight reduction

Kindly get this document scanned at the counter for the record purpose

  
Signature and Date

DEPT. OF APOLLO HEALTH CHECK



CASE RECORD

AHB.0001048357  
MR. K BHANU PRAKESH  
Age: 30 Year(s) Year(s)/Male  
22 Oct 2022 10:18:15 AM



Age :

Sex : M/F

UHID :

Physical Examination

General :

Build

Height

189cm

Weight

81.2kg

BMI :

Anaemia

Icterus

Cyanosis

Clubbing

Oedema

Glands

HEAD & NECK :

ENT :

CVS :

Heart Rate & Rhythm

84 bpm

B.P. : Supine

121/81

Sitting

Standing

SpO2 97%

mm/Hg

Chest shape

Heart Sounds

Murmurs

Thrills

S :

Rate & Type

Breath Sounds

Screening Echo  
Normal w/ functions  
EF - 60%  
No murmur  
Resp - 23+10 mmHg  
Abdomen - 99cm

APOLLO HOSPITALS  
BANNERGATTA ROAD  
BANGALORE

Station  
Telephone:

## EXERCISE STRESS TEST REPORT

Patient Name: BHANU PRAKESH K,  
Patient ID: AHB/1049357  
Height: 159 cm  
Weight: 81 kg

DOB: 20.05.1992  
Age: 30yrs  
Gender: Male  
Race: Indian

Study Date: 22.10.2022  
Test Type: Treadmill Stress Test  
Protocol: BRUCE

Referring Physician: AHC  
Attending Physician: DR K M NAIR  
Technician: Grace

Medications:  
--

Medical History:  
--

Reason for Exercise Test:  
Screening for CAD

### Exercise Test Summary

Phase Name	Stage Name	Time in Stage	Speed (mph)	Grade (%)	HR (bpm)	BP (mmHg)	Comment
PRETEST	SUPINE	00:37	0.00	0.00	84	120/80	
	STANDING	00:02	0.00	0.00	83	120/80	
	HYPERV.	00:02	0.00	0.00	83		
EXERCISE	WARM-UP	00:10	0.60	0.00	84	120/80	
	STAGE 1	03:00	1.70	10.00	110	135/80	
	STAGE 2	03:00	2.50	12.00	118	140/80	
	STAGE 3	03:00	3.30	14.00	146	140/80	
	STAGE 4	00:28	0.60	16.00	162	146/80	
RECOVERY	STAGE 4	03:14	0.00	0.00	106	150/80	

The patient exercised according to the BRUCE for 9:28 min:s, achieving a work level of Max. METS: 11.00. The resting heart rate of 88 bpm rose to a maximal heart rate of 185 bpm. This value represents 97 % of the maximal, age-predicted heart rate. The resting blood pressure of 120/80 mmHg, rose to a maximum blood pressure of 180/80 mmHg. The exercise test was stopped due to Target heart rate achieved.

### Interpretation

Summary: Functional Capacity: normal.  
HR Response to Exercise: appropriate.  
BP Response to Exercise: normal resting BP - appropriate response.  
Chest Pain: none.  
Arrhythmias: none.  
ST Changes: none.

### Conclusions

IMP:- STRESS TEST IS NEGATIVE FOR INDUCIBLE ISCHEMIA

Physician



Technician



# YOUR CLINICAL TEST RESULTS

**Mr. K BHANU PRAKESH**  
 MALE / 30 Yrs / AHB.0001049357 / AHBHC110486  
 2022 MEDIWHEEL FULL BODY HEALTH CHECK UP MALE BELOW 40 YEARS  
 Date : 22/10/2022

## HEMOGRAM

Test Name	Result	Unit	Level	Range
Hemoglobin :Oxyhemoglobin method(Photometric measurement)	16.8	g/dL	●	13-17
RBC Count (Impedance)	6.1 *	x(10) <sup>12</sup> /l	●	4.5 - 5.5
Packed cell volume (Calculated)	49	%	●	40 - 50
MCV (Derived from RBC histogram)	80 *	fl	●	83 - 101
MCH (Calculated)	28	pg	●	27 - 32
MCHC (Calculated)	35 *	g/dl	●	31.5 - 34.5
RDW (Calculated)	13.1	%	●	11.60-14.00
Platelet Count (Impedance)	205	x(10) <sup>9</sup> /l	●	150 - 450
WBC Count (Impedance)	5.01	x(10) <sup>9</sup> /l	●	4 - 11
Neutrophils	44	%	●	40 - 80
Lymphocytes	49 *	%	●	8.6 -23.8
Monocytes	6	%	●	2 - 10
Eosinophils	1	%	●	1 - 6
Basophils	0	%	●	0 - 2
ERYTHROCYTE SEDIMENTATION RATE (ESR) (Teflon Capillary Photometry)	8	mm/1st hr	●	Adult Male- 0 - 10

## URINE ROUTINE (CUE)

Test Name	Result	Unit	Level	Range
Color :	Yellow		●	Yellow

Within Normal Range    
  Boderline High/Low    
  Outside Range

## YOUR CLINICAL TEST RESULTS

**Mr. K BHANU PRAKESH**

MALE / 30 Yrs / AHB.0001049357 / AHBHC110486

2022 MEDIWHEEL FULL BODY HEALTH CHECK UP MALE BELOW 40 YEARS

Date : 22/10/2022

Volume :	30	ml	
Appearance	Clear		Clear
pH	6.0		
Specific Gravity	>=1.030		1.016 - 1.022
Protein :	NEGATIVE		NEGATIVE
Glucose:	NEGATIVE		NEGATIVE
Ketone	NEGATIVE		NEGATIVE
Bile Salts :	NEGATIVE		NEGATIVE
Bile Pigments:	NEGATIVE		NEGATIVE
Urobilinogen	0.2	E.U./dL	0.2 - 1.0
Blood :	TRACE-INTACT		NEGATIVE
Nitrate:	NEGATIVE		NEGATIVE
Leucocyte Esterases	NEGATIVE		NEGATIVE
BC	1-2 /h.p.f	Cells/hpf	0 - 2
Pus Cells	1-2 /h.p.f	/HPF	0 - 5
Epithelial Cells	Occasional		Occasional - Few

### BLOOD GROUPING AND TYPING (ABO and Rh)

Test Name	Result	Unit	Level	Range
Blood Group:	B			
Rh (D) Type:	POSITIVE			

● Within Normal Range    ● Boderline High/Low    ● Outside Range

## YOUR CLINICAL TEST RESULTS

**Mr. K BHANU PRAKESH**

MALE / 30 Yrs / AHB.0001049357 / AHBHC110486

2022 MEDIWHEEL FULL BODY HEALTH CHECK UP MALE BELOW 40 YEARS

Date : 22/10/2022

Method: COLUMN AGGLUTINATION

### LIVER FUNCTION TEST (PACKAGE)

Test Name	Result	Unit	Level	Range
ALT(SGPT) - SERUM	36	U/L	●	<= 50

Test Name	Result	Unit	Level	Range
GLOBULIN - SERUM - CALCULATED	2.8	g/dL	●	Adult 2.0 - 4.0
ALBUMIN:GLOBULIN (RATIO) - CALCULATED	1.7		●	0.8 - 2.0
ALBUMIN - SERUM	4.7	g/dL	●	Adult- 3.5-5.2

Test Name	Result	Unit	Level	Range
ALKALINE PHOSPHATASE - SERUM	83	U/L	●	Adult: 30 - 120

Test Name	Result	Unit	Level	Range
AST (SGOT) - SERUM	24	U/L	●	<= 50

Test Name	Result	Unit	Level	Range
BILIRUBIN, TOTAL - SERUM	0.76	mg/dL	●	0.30-1.20

### NEPHROLOGY RENAL PROFILE (RANDOM)

● Within Normal Range    ● Boderline High/Low    ● Outside Range



## YOUR CLINICAL TEST RESULTS

**Mr. K BHANU PRAKESH**

MALE / 30 Yrs / AHB.0001049357 / AHBHC110486

2022 MEDIWHEEL FULL BODY HEALTH CHECK UP MALE BELOW 40 YEARS

Date : 22/10/2022

Test Name	Result	Unit	Level	Range
CHLORIDE - SERUM	102	mmol/L	●	98 - 107

### LIPID PROFILE TEST (PACKAGE)

Test Name	Result	Unit	Level	Range
Total Cholesterol	208 *	mg/dL	●	"Desirable : <200 Borderline : 200 – 239 High Risk : >239 "

### NEPHROLOGY RENAL PROFILE (RANDOM)

Test Name	Result	Unit	Level	Range
CREATININE - SERUM	1.19	mg/dL	●	Male : 0.9 -1.3

### LIVER FUNCTION TEST (PACKAGE)

Test Name	Result	Unit	Level	Range
GGTP: GAMMA GLUTAMYL TRANSPEPTIDASE - SERUM	45	U/L	●	<= 55

### GLUCOSE - SERUM / PLASMA (FASTING)

Test Name	Result	Unit	Level	Range
Glucose - Plasma (Fasting)	101 *	mg/dL	●	"Non-Diabetic :<= 100 Impaired Fasting Glucose:100-125 Diabetic :>= 126 "

### GLUCOSE - SERUM / PLASMA (POST PRANDIAL)

Test Name	Result	Unit	Level	Range
	● Within Normal Range		● Boderline High/Low	● Outside Range

## YOUR CLINICAL TEST RESULTS

**Mr. K BHANU PRAKESH**

MALE / 30 Yrs / AHB.0001049357 / AHBHC110486

2022 MEDIWHEEL FULL BODY HEALTH CHECK UP MALE BELOW 40 YEARS

Date : 22/10/2022

Glucose - Plasma (POST PRANDIAL)	90	mg/dL	●	"Non-Diabetic : <=140 Glucose Tolerance : 140-199Diabeic : >=200 "	Impaired
----------------------------------	----	-------	---	--	----------

### GLYCOSYLATED HEMOGLOBIN (HBA1C) - WHOLE BLOOD

Test Name	Result	Unit	Level	Range
Glycosylated Hemoglobin (HbA1c)	6.1	%	●	"NON-DIABETICS <=5.6 PRE-DIABETIC: 5.7-6.4 DIABETIC >=6.5"

### LIPID PROFILE TEST (PACKAGE)

Test Name	Result	Unit	Level	Range
HDL CHOLESTEROL - SERUM	38 *	mg/dL	●	"Low : <40 High: >59"

Test Name	Result	Unit	Level	Range
LDL Cholesterol (Direct LDL)	161 *	mg/dL	●	"Optimal : <100 Near/Above Optimal: 100 - 129 Borderline High: 130 - 159 High: 160 - 189 Very High: > 189"

### NEPHROLOGY RENAL PROFILE (RANDOM)

Test Name	Result	Unit	Level	Range
POTASSIUM - SERUM	4.3	mmol/L	●	3.5-5.1

### LIVER FUNCTION TEST (PACKAGE)

Test Name	Result	Unit	Level	Range
PROTEIN TOTAL - SERUM	7.5	g/dL	●	ADULT: 6.0 - 8.5

● Within Normal Range    ● Boderline High/Low    ● Outside Range

## YOUR CLINICAL TEST RESULTS

**Mr. K BHANU PRAKESH**

MALE / 30 Yrs / AHB.0001049357 / AHBHC110486

2022 MEDIWHEEL FULL BODY HEALTH CHECK UP MALE BELOW 40 YEARS

Date : 22/10/2022

### NEPHROLOGY RENAL PROFILE (RANDOM)

Test Name	Result	Unit	Level	Range
SODIUM - SERUM	137	mmol/L	●	135 - 145

### THYROID PROFILE - I(T3,T4 AND TSH)

Test Name	Result	Unit	Level	Range
TOTAL T3: TRI IODOTHYRONINE - SERUM	155.88	ng/dL	●	Adults: 87 - 178

Test Name	Result	Unit	Level	Range
TOTAL T4: THYROXINE - SERUM	11.1	µg/dL	●	5.93 - 13.29

### LIPID PROFILE TEST (PACKAGE)

Test Name	Result	Unit	Level	Range
Triglycerides - Serum	239 *	mg/dL	●	"Normal: < 150 Borderline High: 150 - 199 High: 200 - 499 Very High: > 499"
TOTAL CHOLESTEROL/HDL CHOLESTEROL RATIO(Calculated)	5.5 *		●	< 5.0

### THYROID PROFILE - I(T3,T4 AND TSH)

Test Name	Result	Unit	Level	Range
THYROID STIMULATING HORMONE [TSH]	2.93	µIU/mL	●	0.34 - 5.6

● Within Normal Range    ● Boderline High/Low    ● Outside Range

## YOUR CLINICAL TEST RESULTS

**Mr. K BHANU PRAKESH**

MALE / 30 Yrs / AHB.0001049357 / AHBHC110486

2022 MEDIWHEEL FULL BODY HEALTH CHECK UP MALE BELOW 40 YEARS

Date : 22/10/2022

### NEPHROLOGY RENAL PROFILE (RANDOM)

Test Name	Result	Unit	Level	Range
UREA - SERUM	24	mg/dL	●	15 - 45

Test Name	Result	Unit	Level	Range
URIC ACID - SERUM	5.2	mg/dL	●	Adult Male: 3.0 - 7.0

### LIPID PROFILE TEST (PACKAGE)

Test Name	Result	Unit	Level	Range
VLDL CHOLESTEROL - SERUM	48 *	mg/dl	●	Desirable: <30

### LIVER FUNCTION TEST (PACKAGE)

Test Name	Result	Unit	Level	Range
BILIRUBIN DIRECT - SERUM	0.12	mg/dL	●	upto 0.4
BILIRUBIN INDIRECT - SERUM - CALCULATED	0.64	mg/dL	●	0.1 - 1.0

### NEPHROLOGY RENAL PROFILE (RANDOM)

Test Name	Result	Unit	Level	Range
BICARBONATE (HCO <sub>3</sub> ) - SERUM	30		●	Healthy Adults: 22 - 29

● Within Normal Range    ● Boderline High/Low    ● Outside Range

## YOUR CLINICAL TEST RESULTS

**Mr. K BHANU PRAKESH**

MALE / 30 Yrs / AHB.0001049357 / AHBHC110486

2022 MEDIWHEEL FULL BODY HEALTH CHECK UP MALE BELOW 40 YEARS

Date : 22/10/2022

**INVESTIGATIONS NOT DONE / NOT YET REPORTED / NOT PART OF PACKAGE(LAB,RADIOLOGY & CARDIOLOGY)**

**Haematology**

STOOL ROUTINE

**Biochemistry**

GLUCOSE - SERUM / PLASMA (RANDOM)

**CARDIOLOGY**

ECHO/TMT - OPTIONAL

**Ultrasound Radiology**

ULTRASOUND - WHOLE ABDOMEN

**CARDIOLOGY**

ECG

**X Ray**

X-RAY CHEST PA

● Within Normal Range      ● Boderline High/Low      ● Outside Range

**DEPARTMENT OF RADIOLOGY**

<b>Patient's Details</b> :	Mr. K BHANU PRAKESH	M	030Y
<b>UHID</b> :	AHB.0001049357	<b>Ward/Bed No.</b> :	AHC /
<b>I.P.No./Bill No.</b> :	AHBHC110486	<b>Scanned on</b> :	22-Oct-2022
<b>Accession Number</b> :	10601.122113027	<b>Reported On</b> :	11:19
<b>Referring Doctor</b> :	Dr. MHC		22-Oct-2022

**X-RAY CHEST PA VIEW**

**Clinical Information: health check up**

*Positional rotation present.*

Lung fields appear clear bilaterally with normal bronchovascular markings.

Cardiac silhouette and cardiothoracic ratio appear normal.

Costophrenic angles appear normal on both sides.

Domes of the diaphragm appear normal.

Underlying bony and soft tissue shadows appear normal.

**IMPRESSION:**

*No definite abnormality noted on the chest radiograph.*

*Suggested clinical correlation.*

Dr Salim Shaikh  
Sr Resident

---END OF THE REPORT---

N.B. : This is only a professional opinion and not the final diagnosis. Radiological investigations are subject to variations due to technical limitations. Hence, correlation with clinical findings and other investigations should be carried out to know true nature of illness.

**DEPARTMENT OF RADIOLOGY**

<b>Patient's Details</b>	: Mr. K BHANU PRAKESH	M   030Y
<b>UHID</b>	: AHB.0001049357	<b>Ward/Bed No.</b> : AHC /
<b>I.P.No./Bill No.</b>	: AHBHC110486	<b>Scanned on</b> : 22-Oct-2022 11:28
<b>Accession Number</b>	: 10601.222092558	<b>Reported On</b> :
<b>Referring Doctor</b>	: Dr. MHC	

**ULTRASOUND WHOLE ABDOMEN**

**Clinical Information: General health checkup**

*Liver appears normal in size, shows diffuse increase in parenchymal echogenicity. No focal parenchymal lesions identified. No evidence of intra/extrahepatic biliary tree dilatation noted. Portal vein appears to be of normal size.*

Gall bladder moderately distended. No definite calculi identified. No evidence of abnormal wall thickening noted.

Spleen appears normal in size, shape and echopattern. No focal parenchymal lesions identified.

Pancreas appears normal in size, shape and echopattern. No definite calcification or ductal dilatation noted.

Both kidneys appear normal in size, shape and echopattern. Corticomedullary differentiation appears maintained. No evidence of calculi / hydronephrosis seen on either side.

Urinary bladder moderately distended and appears normal. No evidence of abnormal wall thickening noted. Clear contents noted.

Prostate appears normal in size. Normal parenchymal echopattern within the gland

No evidence of ascites or pleural effusion seen.

**IMPRESSION:**

*Grade I fatty liver.*

*(Enclose reports) Mn*

  
**DR. APURVA A J**  
**RESIDENT**

**DR. SHRIVALLI N**  
**MBBS, DMRD, DNB**  
**CONSULTANT RADIOLOGIST**

N.B. : This is only a professional opinion and not the final diagnosis. Radiological investigations are subject to variations due to technical limitations. Hence, correlation with clinical findings and other investigations should be carried out to know true nature of illness.

AHB.0001049357

K BANU PRAKESH

Male

22-Oct-22 10:47:39 AM

Rate 77

PR 150  
QRSD 104  
QT 360  
QTc 408

--AXIS--

P 24  
QRS 70  
T 6

12 Lead; Standard Placement

AHB.0001049357  
MR. K BANU PRAKESH  
Age: 30Year(s) Year(s)/Male  
22 Oct 2022 10:18:14 AM



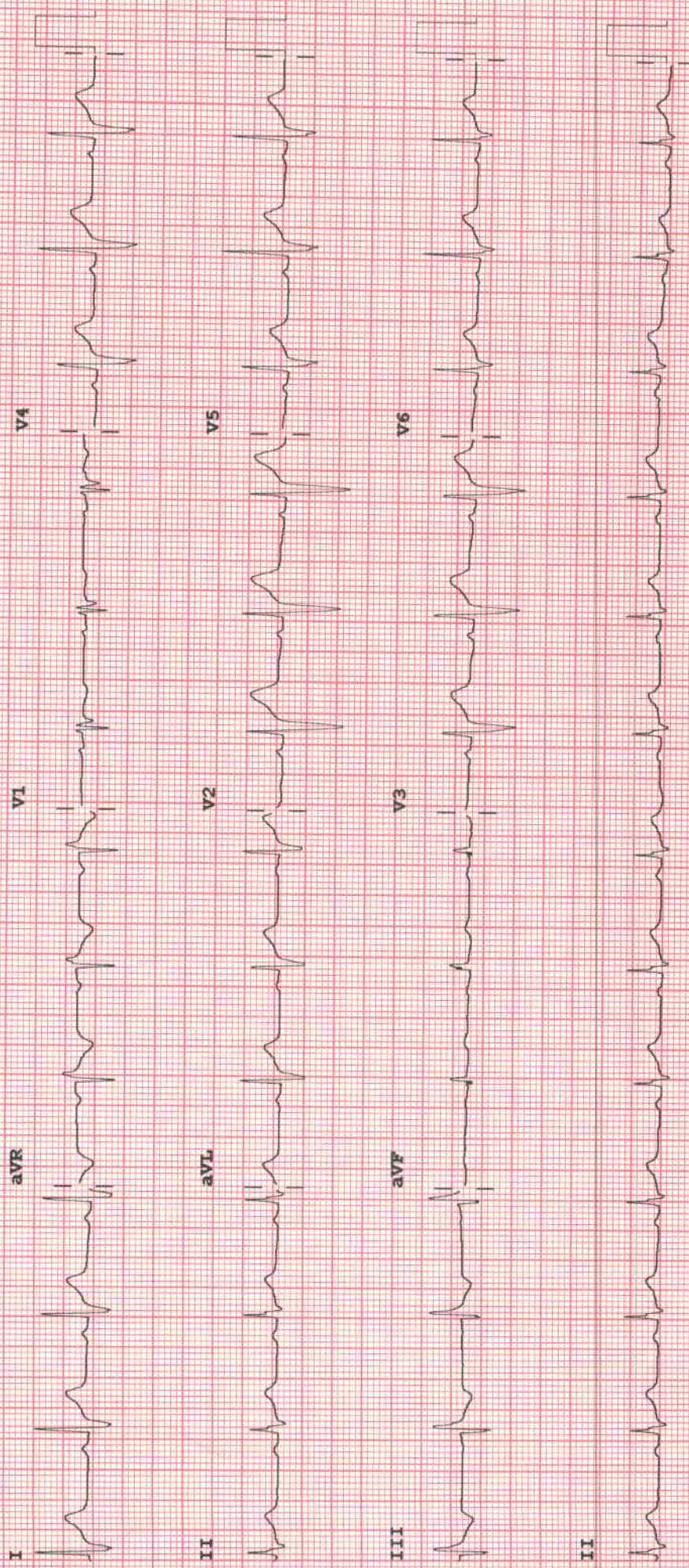

Device:

Speed: 25 mm/sec

Limb: 10 mm/mV

Chest: 10.0 mm/mV

F 50~ 0.15-100 Hz

100B

CL

P?